

Accessory Ossicles of the Foot and Ankle: Disorders and a Review of the Literature

Nigar Keles-Celik ¹, Ozkan Kose ², Rahime Sekerci ¹, Gunes Aytac ¹, Adil Turan ², Ferhat Güler ²

1. Department of Anatomy, Akdeniz University Faculty of Medicine 2. Department of Orthopaedics and Traumatology, University of Health Sciences, Medical Faculty, Antalya Education and Research Hospital, Antalya, Turkey

✉ **Corresponding author:** Nigar Keles-Celik, nigarkelescelik@gmail.com

Disclosures can be found in Additional Information at the end of the article

Abstract

Accessory ossicles of the foot and ankle are normal variants of bone development that usually remain asymptomatic. However, they may be involved in various disorders and become a source of pain such as in fractures, dislocations, degenerative changes, osteonecrosis, osteoarthritis, osteochondral lesions, avascular necrosis, and irritation or impingement of adjacent soft tissues. Hence, during the assessment of the situations above, knowledge about these little-known ossicles could be very important to reach the correct diagnosis. Recent studies in the literature have mostly focused on the most frequent 9-12 accessory bones. In this review, 24 types of accessory ossicle are described. These ossicles are accessory navicular bone, os peroneum, os trigonum, os intermetatarsale, os vesalianum, os subfibulare, os subtibiale, os calcaneus secundarius, os calcanei accessorium, os supratalare, os sustentaculi, os talotibiale, os tali accessorium, talus secundarius, os subcalcis, os cuboideum secundarium, os supranaviculare, os infranaviculare, os paracuneiforme, os intercuneiforme, os cuneometatarsale I tibiale, os cuneometatarsale plantare, os cuneo-I metatarsale-II dorsale, and os aponeurosis plantaris. The clinical importance of these bones should be known thoroughly to reduce unnecessary orthopedic consultations and misdiagnosis. This article describes the clinical importance of the accessory ossicles and their possible pathological conditions. Understanding the possible disorders of the accessory ossicles of the foot and ankle can provide a more accurate diagnostic process.

Categories: Orthopedics

Keywords: accessory ossicles, accessory navicular bone, os peroneum, os trigonum, os vesalianum

Introduction And Background

Accessory ossicles around the foot and ankle are common skeletal variations. They are usually derived from the failure of union of secondary ossification centers adjacent to the main bony mass. They might be either adjacent to the main bone or separate. These ossicles are mostly detected incidentally and might be unilateral or bilateral. There are various skeletal variations of the foot and ankle, including different accessory ossicles, bipartitions, and coalitions [1]. Numerous accessory ossicles of the foot and ankle are described in the current literature. Some of these bones are under-recognized accessory ossicles; therefore, different authors have named these bones differently, which causes confusion in the literature. For e.g., the accessory navicular bone is also known as tibiale externum, prehallux, os supranaviculare, talonaviculare ossicle, and Pirie's bone [2]. Accessory ossicles usually remain asymptomatic, but can become painful due to fractures, dislocations, degenerative changes, osteonecrosis, osteoarthritis, osteochondral lesions, avascular necrosis, tumors, and irritation or impingement of adjacent

Received 06/21/2017

Review began 07/05/2017

Review ended 11/19/2017

Published 11/26/2017

© Copyright 2017

Keles-Celik et al. This is an open access article distributed under the terms of the Creative Commons Attribution License CC-BY 3.0., which permits unrestricted use, distribution, and reproduction in any medium, provided the original author and source are credited.

How to cite this article

Keles-celik N, Kose O, Sekerci R, et al. (November 26, 2017) Accessory Ossicles of the Foot and Ankle: Disorders and a Review of the Literature. Cureus 9(11): e1881. DOI 10.7759/cureus.1881

soft tissues. Fractures (acute and stress) and dislocations are the most commonly reported causes of accessory ossicle disorders [3-5]. They are often confused with avulsion fractures. As a result of fractures, these bones may be infected or dislocated [1-2,6-9]. They may also simulate fractures and restrict the range of motion [2,6,10]. More recently, computed tomography (CT) and magnetic resonance imaging (MRI) scans have provided a clear understanding of their clinical relevance and helped to distinguish them from fractures [9]. Summers emphasized that accessory ossicles can be confused with fractures [11]. Therefore, the interpretation of X-rays could be difficult for emergency practitioners. It has been suggested that physicians should be confident in recognizing these ossicles and they should relate the patient's clinical findings, symptoms, and past medical history with the concerned areas that are seen on the X-rays [12]. Recent studies have reported 9-12 accessory bones (Figure 1) [9,11,13].

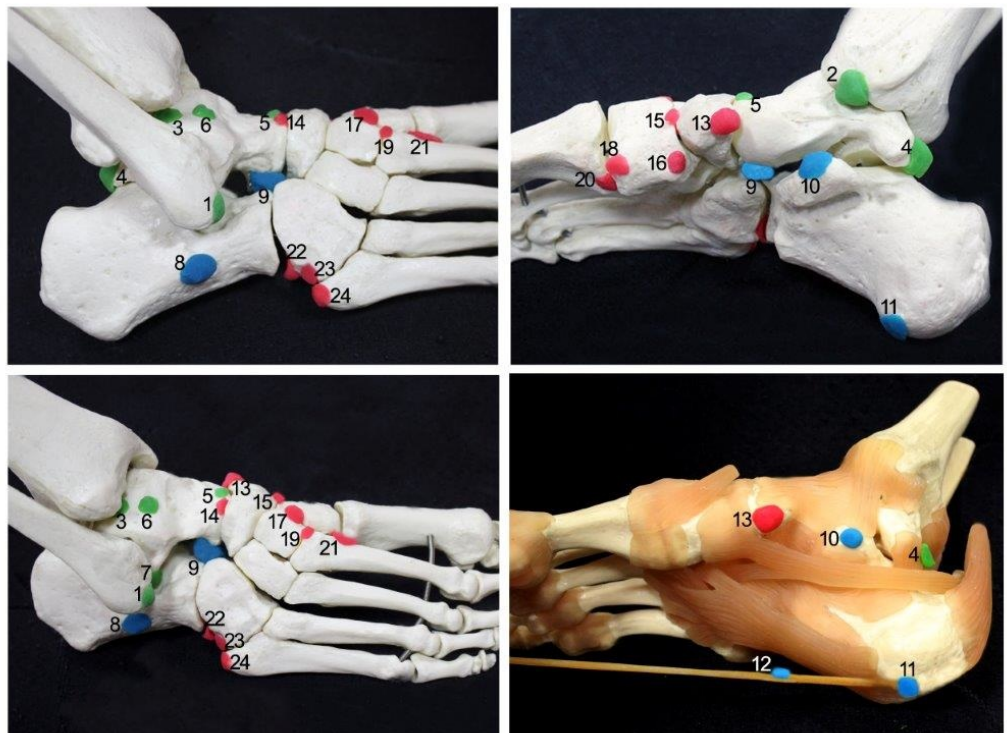

FIGURE 1: Schematic illustration showing the accessory ossicles defined regionally

1 - os subfibulare; 2 - os subtibiale; 3 - os talotibiale; 4 - os trigonum; 5 - os supratolare; 6 - os talus accessories; 7 - os talus secundarius; 8 - os calcanei accessorium; 9 - os calcanei secundarium; 10 - os sustentaculi; 11 - os subcalcis; 12 - os aponeurosis plantaris; 13 - accessory navicular bone; 14 - os supranaviculare; 15 - os infranaviculare; 16 - os paracuneiforme; 17 - os intercuneiforme; 18 - os cuneometatarsale I tibiale; 19 - os cuneo-I metatarsale-II dorsale; 20 - os cuneometatarsale plantare; 21 - os intermetatarsium; 22 - os peroneum; 23 - os cuboideum secundarium; 24 - os vesalianum.

A thorough knowledge of all accessory ossicles and their clinical significance is important to reduce unnecessary orthopedic consultations and misdiagnosis [14]. Therefore, in the present review, 24 types of accessory ossicle are described.

Review

The accessory navicular bone is also known as os naviculare secundarium, os tibiale externum, prehallux, and os scaphoideum accessorium. The incidence of the accessory navicular bone has been reported to be 4%-21% [9-10,15]. Three types of accessory navicular bones have been described. Type I is a 2.6-mm round shape within the posterior tibialis tendon, located up to 5 mm proximal to the navicular tuberosity (Figure 2).

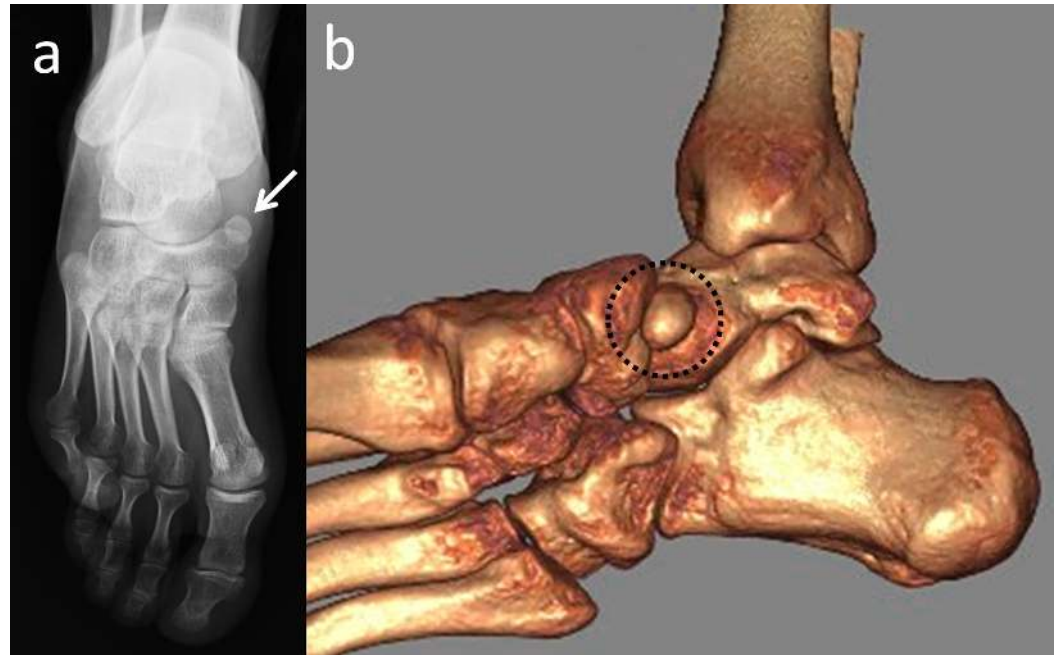

FIGURE 2: A 47-year-old male patient with an asymptomatic accessory navicular bone

(a) Anteroposterior foot radiograph; (b) 3D computed tomography (CT) appearance of the inferomedial view.

This bone is also named as the os tibiale externum and naviculare secundarium. Type II originates from the secondary ossification center of the navicular bone and this type is also referred to as 'prehallux or bifurcate hallux'. Type II accessory ossicles are triangular or heart-shaped and its base is situated 1.2 mm from the medial and posterior aspects of the navicular bone. It is connected to the navicular tuberosity by a fibrocartilage or a hyaline cartilage layer. The accessory navicular may unite with the navicular tuberosity, thus forming the type, and is also known as the cornuate navicular bone. The cornuate navicular bone may occasionally be associated with painful conditions, adventitial bursa formation, or flatfoot deformity [9,16]. Type II accessory navicular bone symptoms are mostly seen because of traumatic or arthritic changes of the synchondrosis [9]. The symptoms are exacerbated during exercise or walking, affecting the sporting performance of adolescent athletes [17]. The accessory navicular bone usually co-exists with pes planus [2]. These bones should be differentiated from degenerative arthritic spurs, avulsion fractures, or traumatic conditions. When acute pain develops in this region, a bone scan may help to differentiate one of these accessory ossicles from an acute injury [10-11].

Os peroneum is a round or oval-shaped sesamoid bone that is embedded in the peroneus longus tendon. It is located at the lateral plantar aspect of the cuboid and has a reported prevalence of 4.7%-30% (Figure 3) [9,13,18].

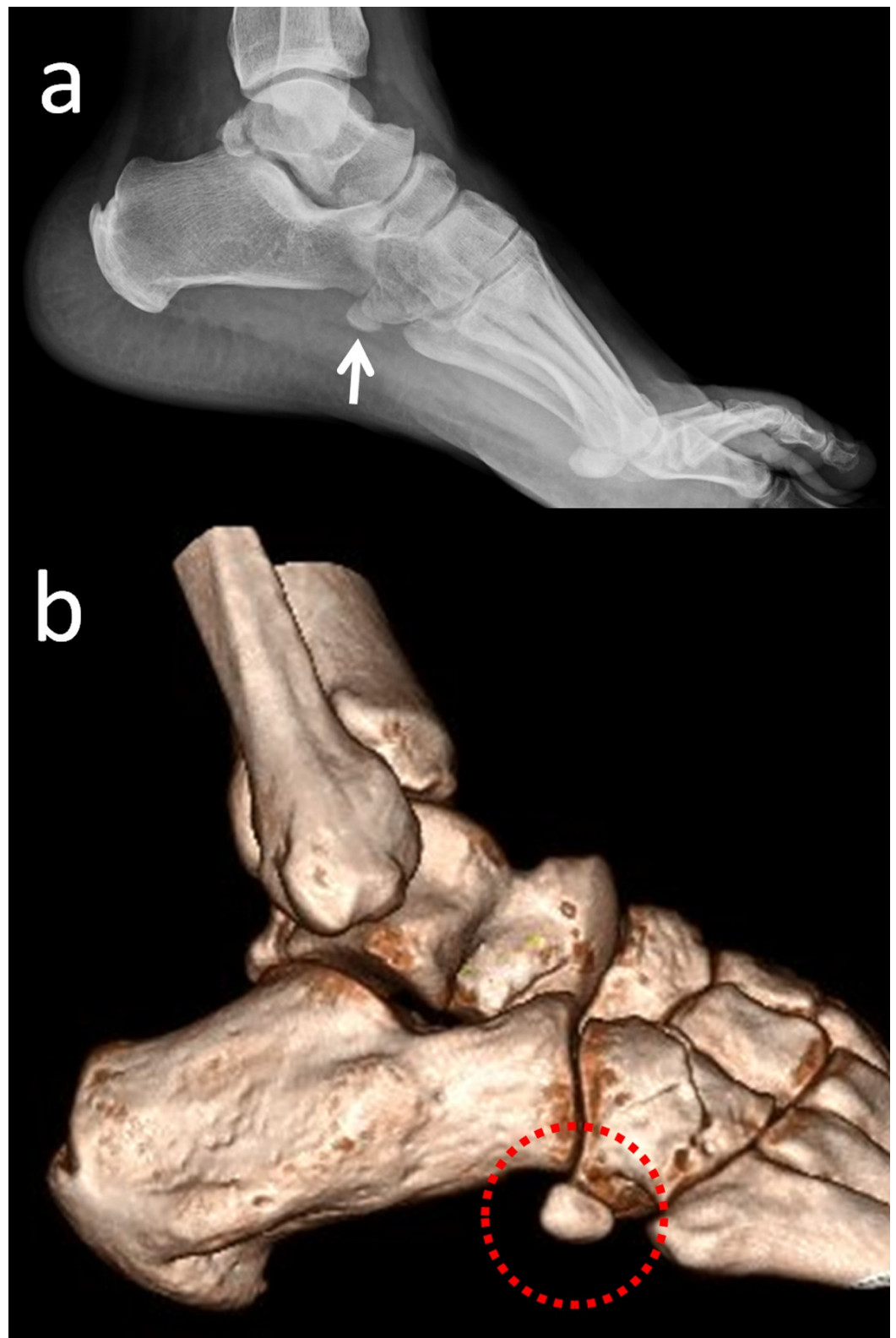

FIGURE 3: Appearance of os peroneum in a patient with cuboid fracture

(a) Lateral foot radiograph; (b) 3D computed tomography (CT) appearance.

It can be easily misinterpreted as an avulsion fracture[3,5,9]. On radiographs, it is best

seen in an oblique view of the foot. It is bipartite in approximately 30% of cases and bilateral in approximately 60% [5]. Os peroneum syndrome can cause lateral foot pain, tenderness, and swelling along the peroneus longus tendon as well as lateral pain with restricted plantar flexion of the foot. Displacement or fracture of the os peroneum can be indicative of a tear in the peroneus longus tendon [18]. There are different cases of os peroneum such as degenerative arthritis of the pseudo-articulation between the os peroneum and the cuboid, degenerative change between the os peroneum and the cuboid, osteonecrosis of the os peroneum, and aseptic osteonecrosis [5,19].

Os trigonum is one of the most common accessory ossicles in the ankle region and usually presents as an incidental radiographic finding. It is located in the posterolateral aspect of the talus and rarely, may be bipartite (Figure 4) [9,20].

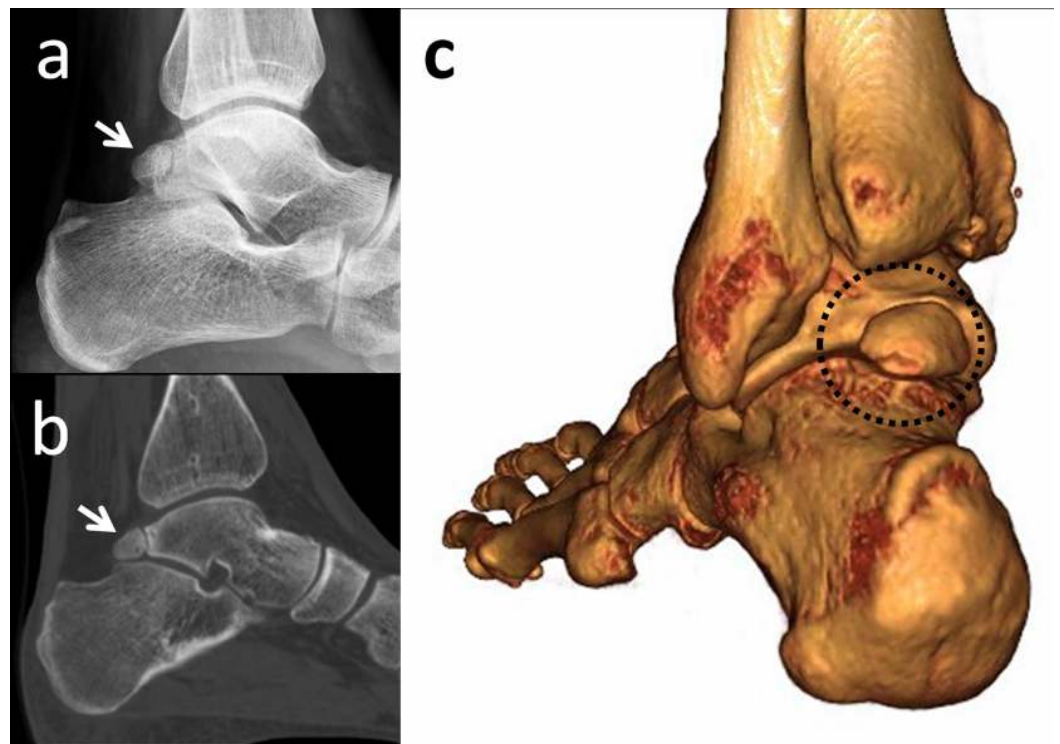

FIGURE 4: An os trigonum is best seen on lateral foot radiographs

(a) Lateral foot radiograph; (b) 2D computed tomography (CT) appearance; (c) 3D CT.

The prevalence of this ossicle varies between 1%-25%. Os trigonum may be responsible for chronic ankle pain in children, adolescents, and adults. The most common pathology of the talus and os trigonum is subchondral edema along the synchondrosis [20]. Oestreich reported that a large os trigonum may be associated with flexor hallucis longus tenosynovitis or entrapment [21]. He reported a mega os trigonum and revealed that large and early ossification of an os trigonum helps in the differentiation of progressive pseudo-rheumatoid dysplasia from juvenile rheumatoid arthritis. Richards, et al. presented a study in which athletes were successfully treated with arthroscopic os trigonum resection using posteromedial and posterolateral portals [22].

Os intermetatarsium is found between the medial cuneiform and the base of the first and

second metatarsals (Figure 5).

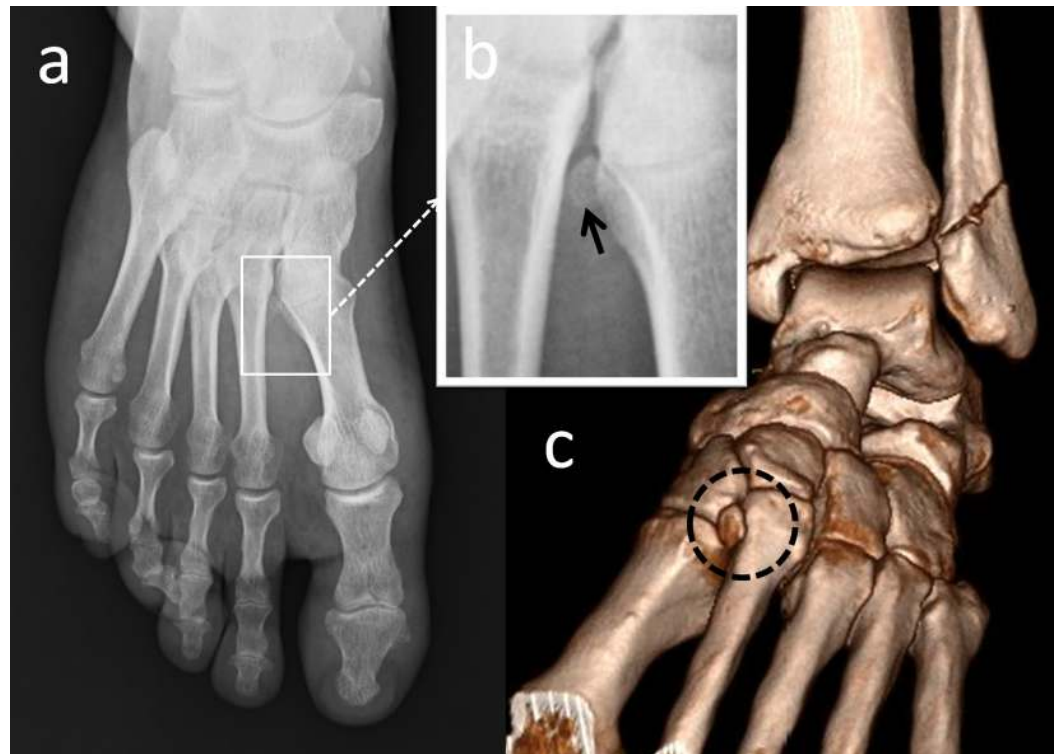

FIGURE 5: An os intermetatarseum

(a) Anteroposterior foot radiograph; (b) Magnified view of the intermetatarsal space, the black arrow is os intermetatarseum; (c) 3D computed tomography (CT) appearance.

The os intermetatarseum is less common than the os tibiale externum, os trigonum, and os peroneum. The estimated prevalence is 1.2%-10% [2,9]. Reichmister, et al. reported three cases of painful os intermetatarseum, and described compression of the deep peroneal nerve by the os intermetatarseum [23]. Repeated impact on the instep when kicking the ball might have led to a minor trauma of the deep peroneal nerve above the os intermetatarseum [24]. The os intermetatarseum should be differentiated from fractures of the base of the second metatarsal, which often occur in Lisfranc dislocations. If there is no fracture site, no soft tissue swelling, and no mechanism of injury, Lisfranc dislocation can be ruled out. In addition, os intermetatarseum may be seen together with hallux valgus deformity and should be differentiated from a calcified dorsalis pedis artery. When evaluating dorsal midfoot pain, os intermetatarseum should be taken into consideration.

Os vesalianum pedis is a small accessory ossicle adjacent to the tip of the well-developed tuberosity of the fifth metatarsal (Figure 6).



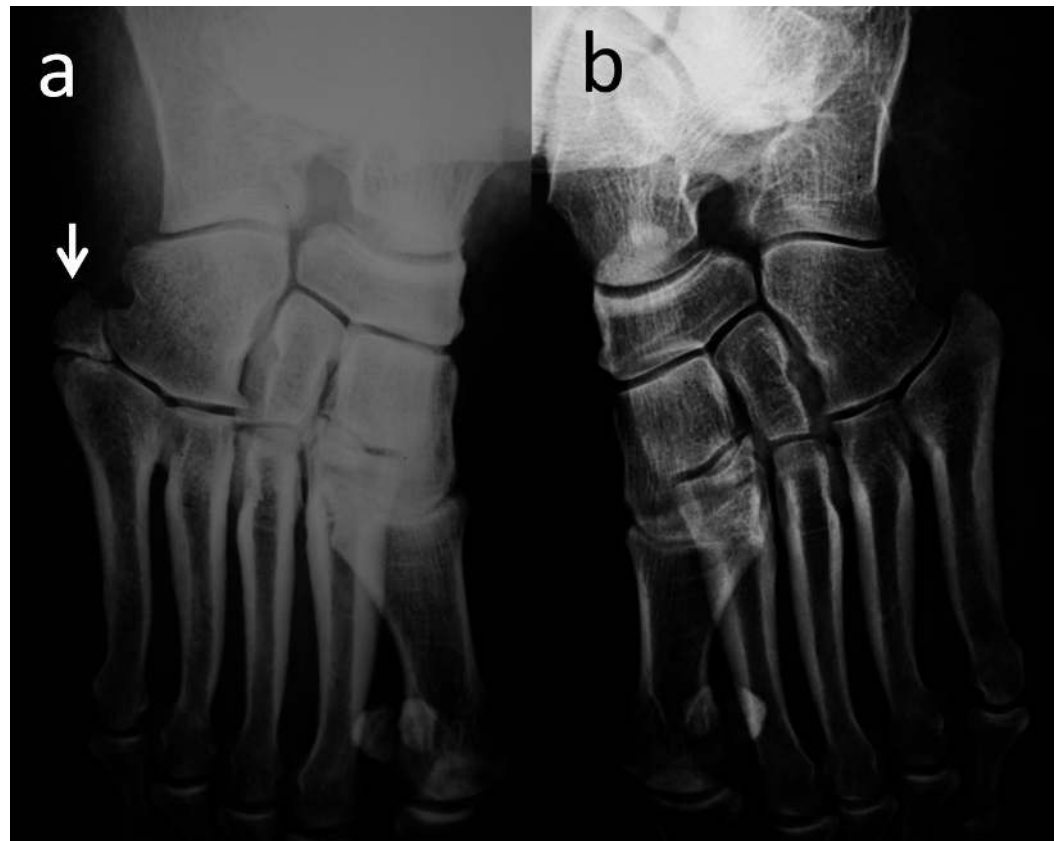

FIGURE 6: Bilateral anteroposterior foot radiograph of a patient with unilateral os vesalianum pedis

(a) Right foot (white arrow) is os vesalianum pedis; (b) Normal left foot.

It is a very rare accessory bone, with 0.1%-5.9% prevalence. A lateral oblique radiograph is the best method for demonstrating accessory ossicles and its articulations. It is mostly asymptomatic and incidentally recognized, but may sometimes cause lateral foot pain. The major objective in diagnosis is to differentiate os vesalianum pedis from acute avulsion fractures of the fifth metatarsal, Jones fracture, Iselin's disease, stress fractures, non-union of the fifth metatarsal base, non-united apophysis of the fifth metatarsal base, and os peroneum. Clinically, there is edema, tenderness, and sometimes ecchymosis around the base of the fifth metatarsal. In avulsion fractures, the fragment is a sharply delineated piece of bone that lacks cortication at the fracture line. Conversely, os vesalianum pedis is surrounded by a bony cortex and the margins are rounded [25].

Os subfibulare is located beneath the lateral malleolus. It is a round or comma-shaped bone which is rarely seen (Figure 7).

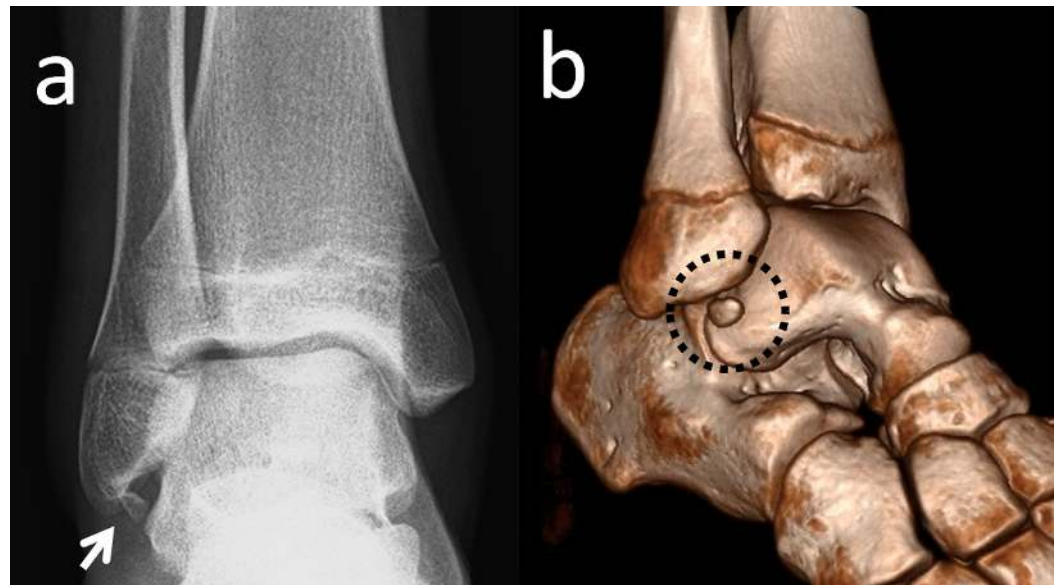

FIGURE 7: An os subfibulare

(a) Anteroposterior foot radiograph, the white arrow is os subfibulare (b) 3D computed tomography (CT) appearance.

It might be 5-10 mm in size and is seen quite easily on anteroposterior radiographs of the ankle joint. The incidence of os subfibulare has been reported between 0.2%-6.6% in the literature [13]. There are conflicting opinions whether the os subfibulare is a true accessory ossicle or an old non-united avulsion fracture of the anterior talofibular ligament (Figure 8) [26-29].

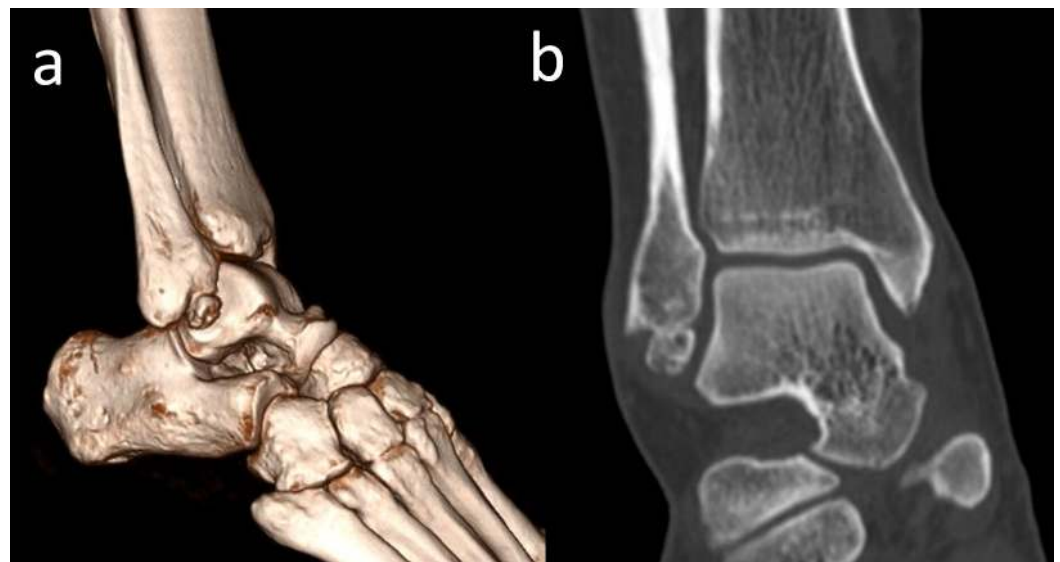

FIGURE 8: A 42-year-old male patient with a united anterior talofibular ligament avulsion fracture

(a) Union is seen on coronal computed tomography (CT); (b) 2D CT appearance.

Os subfibulare could be confused with an acute avulsion fracture of the lateral malleolus

(Figure 9).



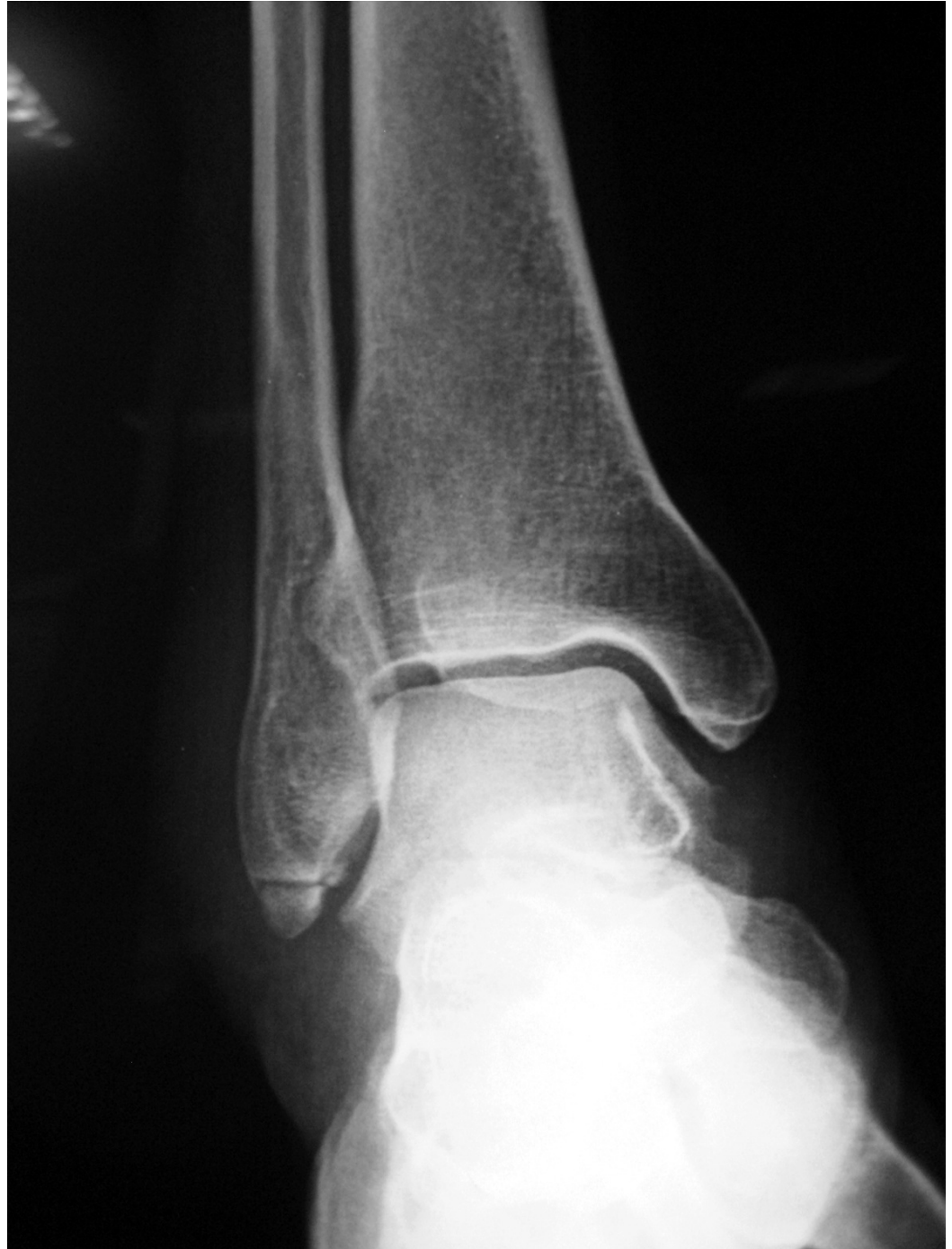

FIGURE 9: A patient with an avulsion fracture of the tip of the lateral malleolus

Please note the similarity between an avulsion and a true ossicle.

As the pain, swelling, and localization of the tenderness are similar, distinguishing an acute ankle sprain from a fracture might be difficult. Although differentiation is not easy, radiographic findings which are peculiar to os subfibulare may help. Tenderness over the distal fibula, a missing part of the lateral malleolus, and a sharp uncorticated fracture line

without sclerosis are important findings for acute avulsion fractures [10]. Pill, et al. suggested that in children with chronic pain and instability associated with an os subfibulare, surgical excision of the os subfibulare combined with reconstruction of the anterior talofibular ligament was effective in restoring ankle stability [30].

Os subtibiale is located at the posterior aspect of the medial malleolus (Figure 10).

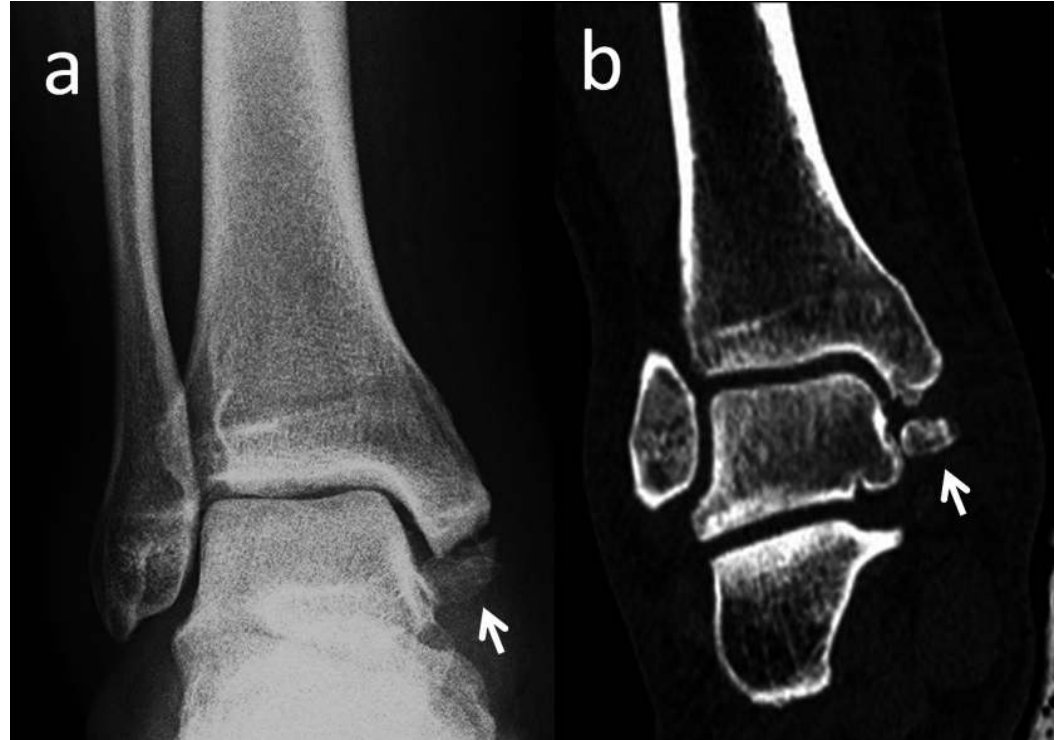

FIGURE 10: A 36-year-old patient with an os subtibiale

Note the sclerotic edges of the ossicle and completely normal appearance of the medial malleolus.

It is a rare incidental accessory bone, 4-15 mm in size with an estimated prevalence of 0.7%-1.2% [31]. Os subtibiale might seem like an abnormal ossification in ankle radiographs and it could be confused with accessory ossification centers, posttraumatic ossification, or avulsion fractures [32]. The differentiation of an os subtibiale from an acute fracture is the major diagnostic goal, although it may be necessary to differentiate it from an unfused ossification center. The relationship to an anterior or posterior colliculus may help to differentiate an unfused ossification center from an os subtibiale [11]. When a patient presents with ankle trauma, there are some features that help differentiate the os subtibiale from a fracture. First, the edges of the accessory ossicles are smooth and rounded on the radiographs but a fractured malleolus is mostly irregular. Secondly, the os subtibiale is often bilateral and is present just below the region of the medial malleolus [31]. Surgical excision of this bone is rarely necessary. Even in the case of acute trauma overlying such an accessory bone, conservative treatment is usually adequate [2]. In addition to the confusion with acute fractures, os subtibiale could also lead to posterior tibial tendon dysfunction [33].

Os calcanei secundarium is located dorsal to the calcaneus in an interval between the anteromedial aspect of the os calcaneus, the proximal aspect of the cuboid and navicular, and the head of the talus (Figure 11).

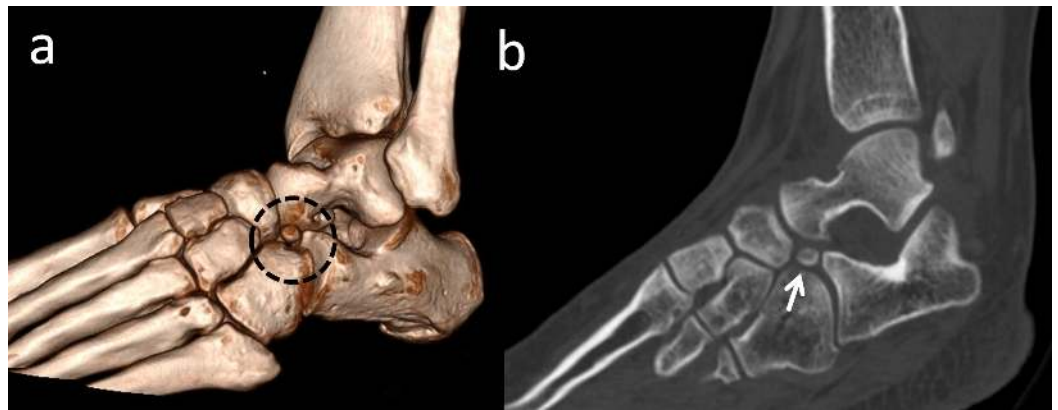

FIGURE 11: Os calcanei secundarium

(a) 3D computed tomography (CT) appearance in the black dotted circle; (b) 2D CT appearance, the white arrow is os calcanei secundarium.

Moreover, it may form a set of articulations with the cuboid and the talus. It is a rare accessory ossicle with a 0.4%-11% incidence [2]. It may be round or triangular shaped. It is a large-sized accessory bone (8/12/22 mm) and is visible on a lateral oblique radiograph of the hindfoot [34]. Sometimes, patients may complain of restricted subtalar motion and pain. Wagner, et al. reported excision of the anterior tuberosity of the calcaneus for treatment of chronic pain [35]. Calcaneus secundarius should be differentiated from an anterior process fracture of the calcaneus, fracture of the tuberosity of the calcaneus, calcaneus accessorius, cuboideum secundarium, and os sustentaculi (Figure 12).

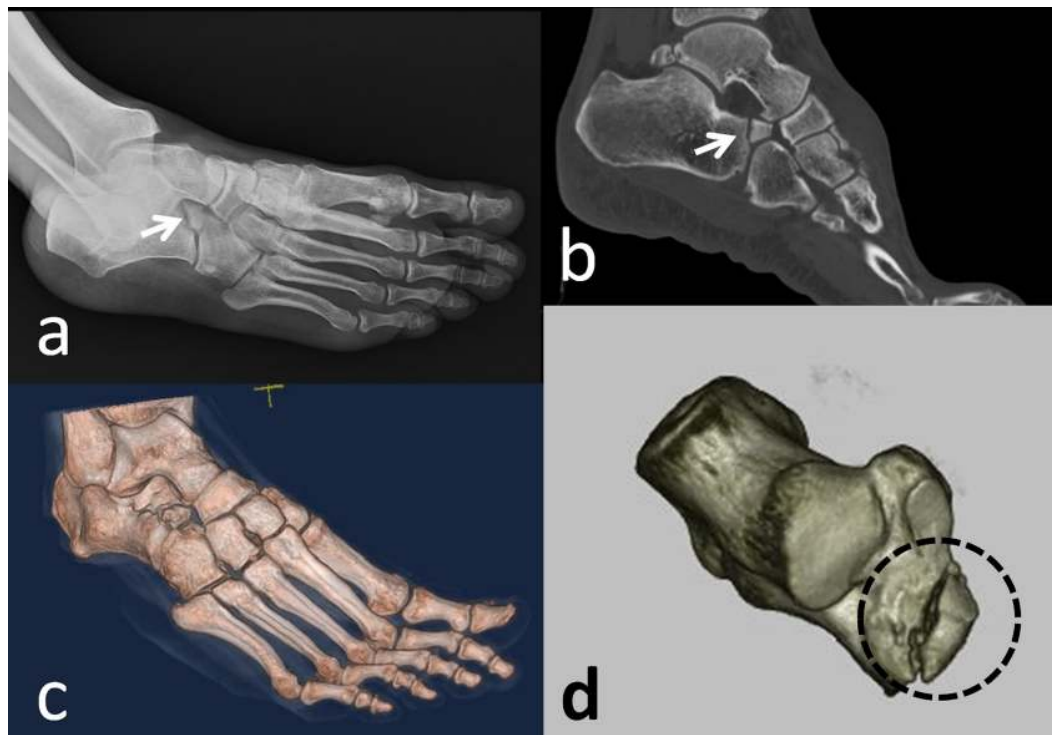

FIGURE 12: A patient with an anterior process fracture of the calcaneus

(a) Foot radiograph; (b) 2D computed tomography (CT) appearance; (c) 3D appearance; (d) 3D

appearance - note the sharp edges, comminution, and jigsaw puzzle relationship between the fragment and the calcaneus.

Os calcanei accessorium (os trochleare, os talocalcaneale laterale) is located near the trochlear process of the calcaneus on the fibular aspect just distal to the fibular malleolus. This bone is approximately 5 mm and can be seen on a dorsoplantar radiograph of the foot. The calcaneus accessorius should be differentiated from an os subfibulare or an avulsion fracture [36].

Os supratalare is located on the dorsum of the talus between the ankle and the talonavicular joint and typically over the ridge along the talar head/neck, but may also be seen distally over the head (Figure 13).



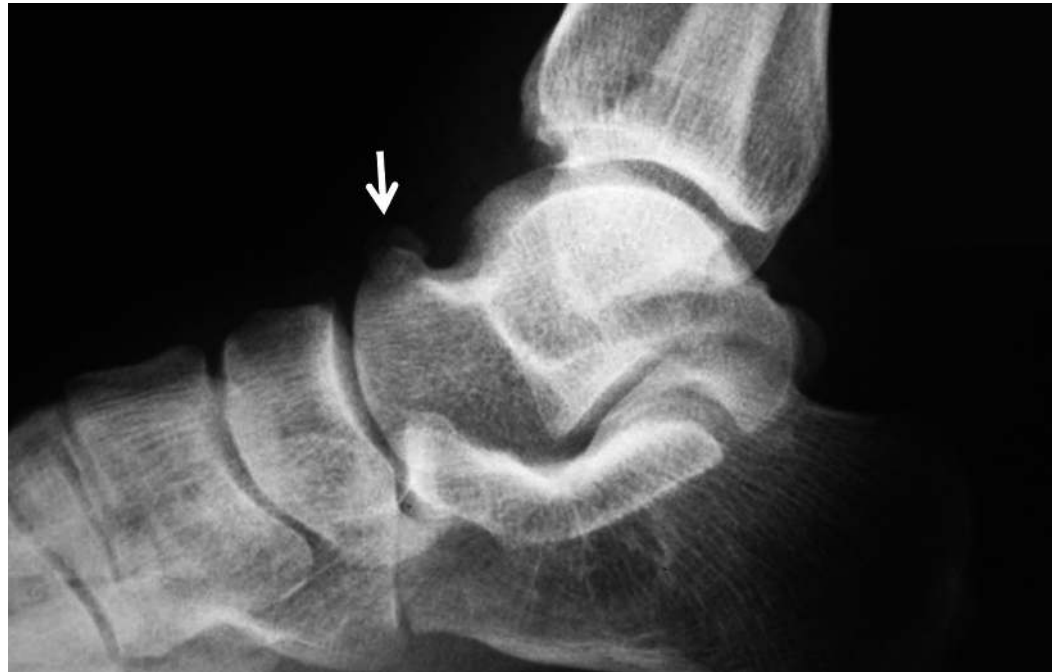

FIGURE 13: Radiographic appearance of the os supratalare located over the head of the talus (white arrow)

It may be fused with the talus or remain as a free accessory bone. It is a rare skeletal variant up to 4 mm in size and 0.2%-2.4% prevalence. It can easily simulate an old, non-united avulsion fracture and can only be identified in the lateral view. A few studies focusing on os supratalare have been published [2]. Although os supratalare is usually asymptomatic, Kim, et al. reported a symptomatic case with a hard bump and dorsal hind foot pain [37]. **It can also cause pain or degenerative changes in response to over use and trauma.**

Os sustentaculi is located on the posterior aspect of the sustentaculum tali with 0%.3-1% prevalence and it can be seen on anteroposterior radiographs and lateral projection view of the hindfoot. This bone may be joined to an accessory joint between the sustentaculum tali and the talus. Os sustentaculi is a rare entity, which may be depicted on axial or coronal MRI, and could be confused with a bone tumor, fracture, or an exostosis. Surgical excision is rarely required [38,39].

Os talotibiale is a very rare ossicle located anterior to the tibiotalar joint with a 0.5% incidence. However, there is insufficient knowledge in the literature and no available published case reports about this bone. This bone may cause anterior ankle impingement syndrome (Figure 14) [13].

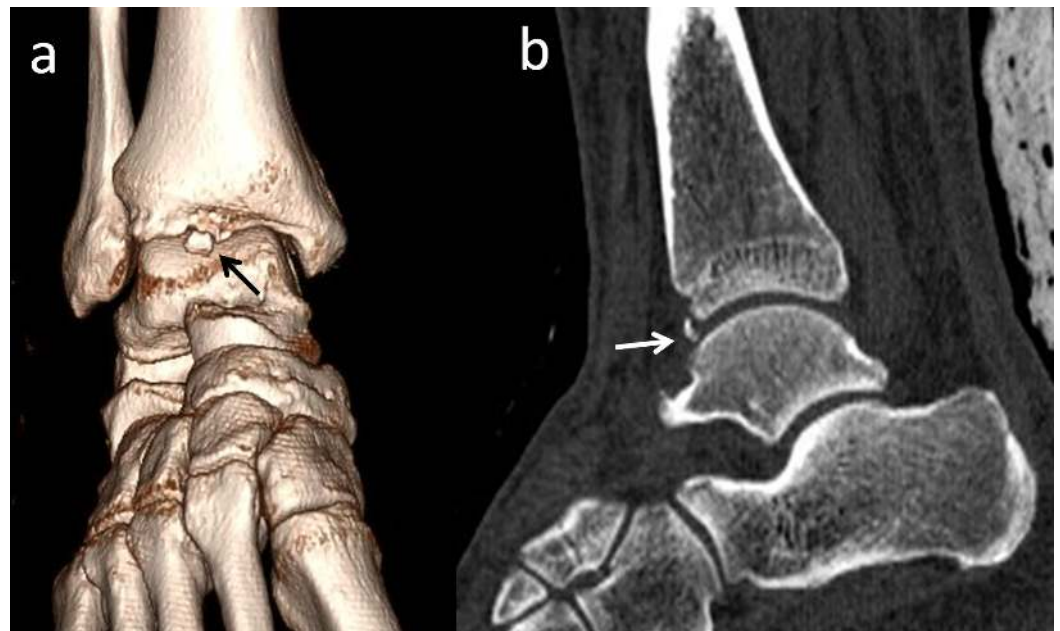

FIGURE 14: A patient with anterior ankle impingement syndrome

(a) 3D computed tomography (CT) appearance, the black arrow shows the os talotibiale; (b) 2D CT appearance, the white arrow shows the os talotibiale.

Os tali accessorium and os talus secundarius are often confused with each other. The os tali accessorium, with an incidence of 0.02%, is situated beside the trochlea tali [13]. The talus accessorius is usually on the medial side of the talus and may form in the deltoid ligament. Talus accessorius is similar to the intercalary sesamoid bone between the external malleolus and the talus. To the best of our knowledge, there are no case reports about these bones in the literature. Os talus secundarius is characteristically located along the lateral aspect of the talus. It is a very rare accessory bone with a 0.1 % prevalence [13]. Oliveria, et al. reported that if this ossicle is large, it limits the subtalar range of motion, causing pain and restriction mainly during sportive activities and during intense daily life activities. They suggested that the current standard treatment is surgical excision which will provide pain relief and a greater range of motion [40]. Viana, et al. stated that CT and MRI may be useful in its diagnosis, characterization, and in operative planning [41]. **Differential diagnosis between talus secundarius and talus accessorius can usually be made radiographically. It may be confused with the more common os subfibulare or os tali accessorium, but the latter is located on the medial side of the talus and the former represents an accessory ossification centre just under the tip of the lateral malleolus [40].**

Os subcalcis is found on the plantar aspect of the calcaneus slightly posterior to the insertion of the plantar fascia. This bone may have a reach of up to 10 mm in diameter. Knowledge of this bone is insufficient because there are no reported cases in the literature [2].

Os cuboideum secundarium is a rare accessory ossicle that is located adjacent to the cuboid and

calcaneus. The exact prevalence is unknown, as there are only a few case reports in the literature. It has been reported that surgical removal of this bone in a child is successful in the alleviation of pain [42]. In two reported cases, the bone was 'free' and situated adjacent to the cuboid and calcaneus without osseous coalition to any neighboring bone. In another case, the bone was associated with scalloping of the inferior margins of the calcaneus and cuboid bones at their articulation, without the involvement of the navicular. Knowledge of this rare accessory ossicle, together with the foresight to obtain radiographs before MRI, could prevent this type of confusions [43].

Os supranaviculare, also known as os talonaviculare dorsale, talonavicular ossicle, and Pirie's bone, is located on the dorsal aspect of the talonavicular joint, close to the midpoint (Figure 15).



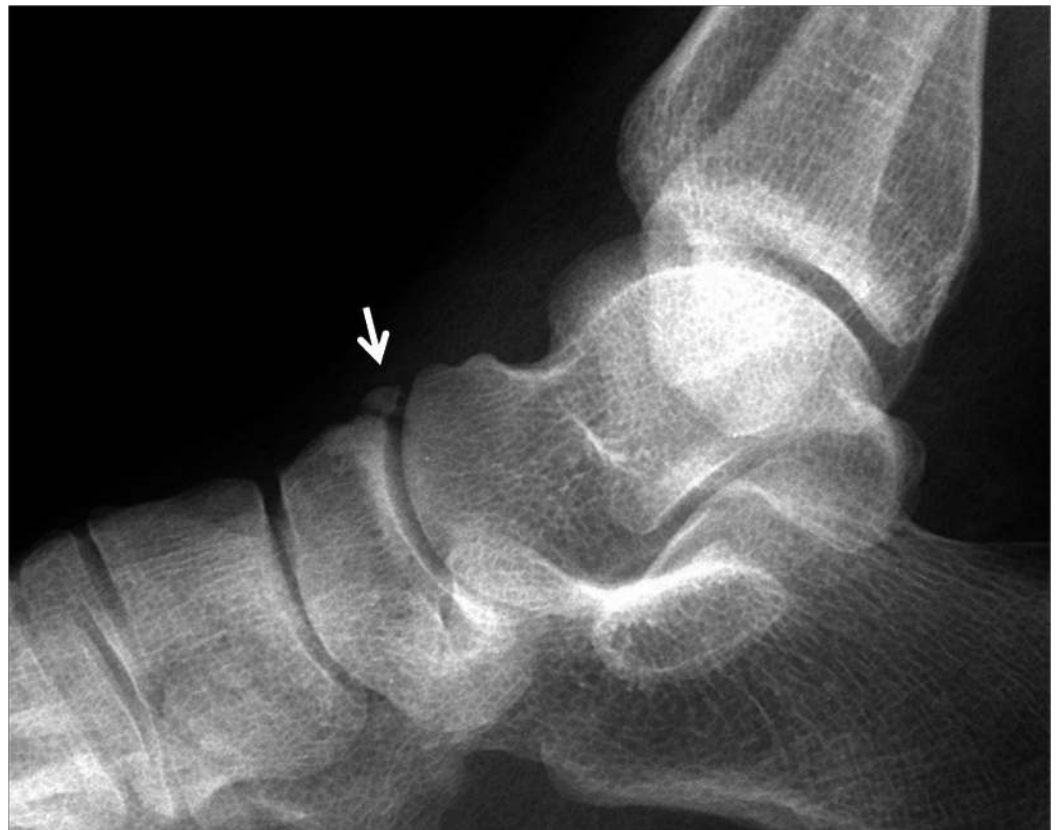

FIGURE 15: Lateral radiograph of the foot that demonstrates os supranaviculare (white arrow)

Its prevalence has been reported as 1%-3.5 % [13,24,44]. The ossicle may be fused with the talus or with the navicular bone [2]. Pavlov, et al. reported a series of 23 navicular stress fractures, 22% of which involved an os supranaviculare [13,19]. The exact cause of this association is not clear, but it is possible that a pre-existing dorsal cortical notch accompanying an os supranaviculare may contribute to it. Avulsion fractures can be differentiated from os supranaviculare, os supratolare, or os talotibiale by its irregular surface and lack of cortication, and by the patient's history of trauma (Figure 76) [19,45].

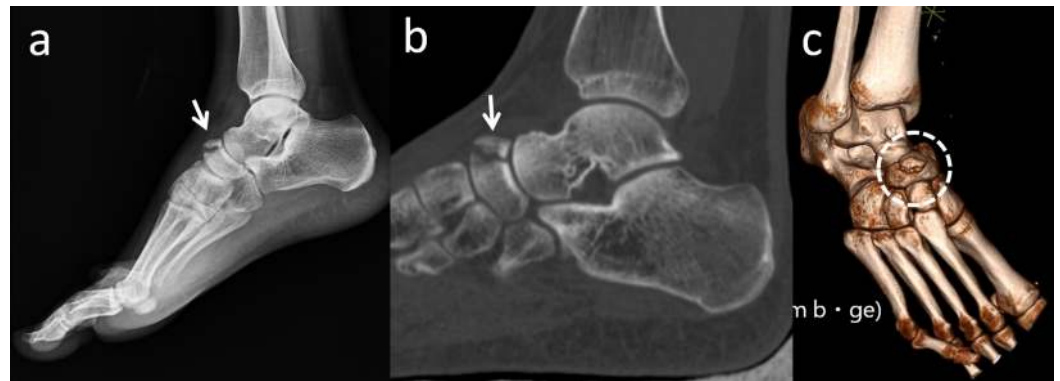

FIGURE 16: A 51-year-old female patient with an avulsion fracture of the navicular bone

(a) Foot radiograph; (b) Sagittal 2D appearance (c) 3D computed tomography (CT) of the fracture - note the similarity between an os supranaviculare and an avulsion fracture.

In addition, osteoarthritic degeneration of the talonavicular joint should be differentiated from this accessory bone. Miller and Black reported a case with impingement of the deep peroneal nerve because of an os supranaviculare [44]. During operations of these bones, the deep peroneal nerve, and dorsalis pedis artery and vein must be protected.

Os infranaviculare (cuneonavicular ossicle) is situated dorsally between the navicular and the first cuneiform, usually overriding the latter [46]. The literature about this bone is restricted. Sizensky and Marks suggested that it might be confused with avulsion fractures, degenerative arthrosis of the perinavicular joints, or Mueller-Weiss syndrome, but, if the morphology of the navicular bone is normal, it can help in the differentiation of these accessory ossicles from the other cases [47]. Kim and Roh described a case with painful os infranaviculare; advanced degenerative change between the navicular and accessory bone was considered as the main cause of the foot pain [48].

Os paracuneiforme is an ossicle lying in a hollow on the medial side of the foot between the navicular and medial cuneiform bones. The incidence of this bone is unclear. Although it is always included in the lists of accessory ossicles, there have been few reported cases of this bone. Most of the descriptions are based on radiographic findings. Morrison described a case with os paracuneiforme where surgery was required because of bony swelling accompanied by foot pain [49]. It was emphasized that although such bones are rarely seen, they could cause symptoms requiring surgical intervention.

Os intercuneiforme is located in an interval between the first and second cuneiforms just distal to the navicular. It is typically triangular shaped. It is a rare incidental skeletal variant with 1%-2% prevalence. Prescher reported that with rare occurrence and its small dimensions, the os intercuneiforme is not expected to be of any practical or clinical significance [50].

Os cuneometatarsale I tibiale is an accessory bone which occurs near the medial aspect of the first metatarsocuneiform joint. This bone should be differentiated from the os paracuneiforme and the accessory navicular bone [2].

Os cuneo-I metatarsale-I plantare occurs on the plantar aspect of the first metatarsocuneiform joint. It articulates with the plantar base of the first metatarsal and the first cuneiform. It is not often seen on a dorsoplantar radiograph but may be seen on a lateral oblique view [2].

Os cuneo-I metatarsale-II dorsale lies on the dorsal aspect of the articulation of the second metatarsal and second cuneiform. It is wedge-shaped with the base oriented dorsally and characterized as 'pepper corn' in size. This is also difficult to identify on a radiograph but may be seen on a lateral or lateral oblique view [2]. There is insufficient information in the literature about the three above-mentioned bones.

Os aponeurosis plantaris lies enclosed in the plantar aponeurosis and may vary significantly in size. It is usually oblong and flat and best seen on a lateral radiograph. It should be differentiated from a calcaneal spur or a fracture of the calcaneal spur [2]. However, knowledge about this bone is inadequate.

Conclusions

In the present paper, all accessory ossicles defined in the available literature have been reviewed. Understanding the possible disorders of these ossicles can provide a more accurate diagnostic process. Diagnosing and reporting might be helpful to find real incidence and clinical importance of these bones. This article describes the normal anatomy, morphological variations, abnormal variations, differential diagnosis, and the clinical importance of the accessory ossicles as well as the management of pathological conditions. In this context, this review can be considered a good guide for physicians in this field.

Additional Information

Disclosures

Conflicts of interest: In compliance with the ICMJE uniform disclosure form, all authors declare the following: **Payment/services info:** All authors have declared that no financial support was received from any organization for the submitted work. **Financial relationships:** All authors have declared that they have no financial relationships at present or within the previous three years with any organizations that might have an interest in the submitted work. **Other relationships:** All authors have declared that there are no other relationships or activities that could appear to have influenced the submitted work.

Acknowledgements

The authors have no conflict of interest to declare, nor any financial affiliations related to this study or its sponsors.

References

1. Sarraffian SK: Osteology. Sarraffian's Anatomy of the Foot and Ankle. A. S. Kelikian, S. Sarraffian (ed): Lippincott Williams & Wilkins, Philadelphia; 1993. 89–112.
2. Coughlin MJ: Surgery of the Foot and Ankle in Sesamoid and Accessory Bones of the Foot . Mann's Surgery of the Foot and Ankle. Coughlin MJ (ed): Saunders/Elsevier, Philadelphia; 2006. 2:438–494.
3. Miller TT: Painful accessory bones of the foot . Semin Musculoskelet Radiol. 2002, 6:153–161. [10.1055/s-2002-32361](https://doi.org/10.1055/s-2002-32361)
4. Smith AD, Carter JR, Marcus RE: The os vesalianum: an unusual cause of lateral foot pain a case report and review of the literature. Orthopedics. 1984, 7:86–89. [10.3928/0147-7447-19840101-12](https://doi.org/10.3928/0147-7447-19840101-12)
5. Sobel M, Pavlov H, Geppert MJ, Thompson FM, DiCarlo EF, Davis WH: Painful os peroneum syndrome: a spectrum of conditions responsible for plantar lateral foot pain. Foot Ankle Int. 1994, 15:112–124. [10.1177/107110079401500306](https://doi.org/10.1177/107110079401500306)
6. Kruse RW, Chen J: Accessory ossicles of the foot: clinical significance . Mil Med. 1995, 160:464–467.
7. Lawson JP: International Skeletal Society Lecture in honor of Howard D. Dorfman. Clinically

- significant radiologic anatomic variants of the skeleton. *AJR Am J Roentgenol.* 1994, 163:249–255. [10.2214/ajr.163.2.8037009](https://doi.org/10.2214/ajr.163.2.8037009)
8. Lawson JP, Ogden JA, Sella E, Barwick KW: The painful accessory navicular. *Skeletal radiology.* 1984, 12:250–262.
 9. Mellado JM, Ramos A, Salvado E, Camins A, Danus M, Sauri A: Accessory ossicles and sesamoid bones of the ankle and foot: imaging findings, clinical significance and differential diagnosis. *Eur Radiol.* 2003, 13:164–177. [10.1007/s00330-003-2011-8](https://doi.org/10.1007/s00330-003-2011-8)
 10. Kose O: The accessory ossicles of the foot and ankle; a diagnostic pitfall in emergency department in context of foot and ankle trauma. *J Emerg Med.* 2012, 11:106–114.
 11. Summers A: Accessory ossicles and sesamoid bones: recognition and treatment. *Emerg Nurse.* 2015, 22:27–32. [10.7748/en.22.10.27.e1404](https://doi.org/10.7748/en.22.10.27.e1404)
 12. Maffulli N, Lepore L, Francobandiera C: Traumatic lesions of some accessory bones of the foot in sports activity. *J Am Podiatr Med Assoc.* 1990, 80:86–90. [10.7547/87507315-80-2-86](https://doi.org/10.7547/87507315-80-2-86)
 13. Tsuruta T, Shiokawa Y, Kato A, et al.: Radiological study of the accessory skeletal elements in the foot and ankle (author's transl). *Nihon Seikeigeka Gakkai zasshi.* 1981, 55:357–370.
 14. Le Minor JM: Comparative anatomy and significance of the sesamoid bone of the peroneus longus muscle (os peroneum). *Journal of anatomy.* 1987, 151:85–99.
 15. Huang J, Zhang Y, Ma X, Wang X, Zhang C, Chen L: Accessory navicular bone incidence in Chinese patients: a retrospective analysis of X-rays following trauma or progressive pain onset. *Surg Radiol Anat.* 2014, 36:167–172. [10.1007/s00276-013-1158-5](https://doi.org/10.1007/s00276-013-1158-5)
 16. Keles Coskun N, Arican RY, Utuk A, Ozcanli H, Sindel T: The incidence of accessory navicular bone types in Turkish subjects. *Surg Radiol Anat.* 2009, 31:675–679. [10.1007/s00276-009-0502-2](https://doi.org/10.1007/s00276-009-0502-2)
 17. Nakayama S, Sugimoto K, Takakura Y, Tanaka Y, Kasanami R: Percutaneous drilling of symptomatic accessory navicular in young athletes. *Am J Sports Med.* 2005, 33:531–535. [10.1177/0363546504270564](https://doi.org/10.1177/0363546504270564)
 18. Muehleman C, Williams J, Bareither ML: A radiologic and histologic study of the os peroneum: prevalence, morphology, and relationship to degenerative joint disease of the foot and ankle in a cadaveric sample. *Clin Anat.* 2009, 22:747–754. [10.1002/ca.20830](https://doi.org/10.1002/ca.20830)
 19. Pavlov H, Torg JS, Freiburger RH: Tarsal navicular stress fractures: radiographic evaluation. *Radiology.* 1983, 148:641–645. [10.1148/radiology.148.3.6224230](https://doi.org/10.1148/radiology.148.3.6224230)
 20. Kose O, Okan AN, Durakbasa MO, Emrem K, Islam NC: Fracture of the os trigonum: a case report. *J Orthop Surg.* 2006, 14:354–356. [10.1177/230949900601400326](https://doi.org/10.1177/230949900601400326)
 21. Oestreich AE: Mega os trigonum in progressive pseudorheumatoid dysplasia. *Pediatr Radiol.* 2002, 32:46–48. [10.1007/s00247-001-0576-4](https://doi.org/10.1007/s00247-001-0576-4)
 22. Richards DT, Guerra JJ, Council D: Arthroscopic excision of the os trigonum: using the posteromedial portal safely. *Am J Orthop.* 2010, 39:379–381.
 23. Reichmister JP: The painful os intermetatarsium: a brief review and case reports. *Curr Orthop Pract.* 1980, 201–203.
 24. Nakasa T, Fukuhara K, Adachi N, Ochi M: Painful os intermetatarsium in athletes: report of four cases and review of the literature. *Arch Orthop Trauma Surg.* 2007, 127:261–264. [10.1007/s00402-006-0195-5](https://doi.org/10.1007/s00402-006-0195-5)
 25. Inoue T, Yoshimura I, Ogata K, Emoto G: Os vesalianum as a cause of lateral foot pain: a familial case and its treatment. *J Pediatr Orthop B.* 1999, 8:56–58.
 26. Berg EE: The symptomatic os subfibulare. Avulsion fracture of the fibula associated with recurrent instability of the ankle. *JBJS.* 1991, 73:1251–1254.
 27. Champagne IM, Cook DL, Kestner SC, Pontisso JA, Siesel KJ: Os subfibulare. Investigation of an accessory bone. *J Am Podiatr Med Assoc.* 1999, 89:520–524. [10.7547/87507315-89-10-520](https://doi.org/10.7547/87507315-89-10-520)
 28. Ferran J, Blanc T: Os subfibulare in children secondary to an osteochondral fracture. *J Radiol.* 2001, 82:577–579.
 29. Kono T, Ochi M, Takao M, Naito K, Uchio Y, Oae K: Symptomatic os subfibulare caused by accessory ossification: a case report. *Curr Orthop Pract.* 2002, 339:197–200.
 30. Pill SG, Hatch M, Linton JM, Davidson RS: Chronic symptomatic os subfibulare in children. *JBJS.* 2013, 95:115–111. [10.2106/JBJS.L.00847](https://doi.org/10.2106/JBJS.L.00847)
 31. Madhuri V, Poonnoose P, Lurstep W: Accessory os subtibiale: a case report of misdiagnosed fracture. *Foot Ankle Online J.* 2009, 2:3. [10.3827/faoj.2009.0206.0003](https://doi.org/10.3827/faoj.2009.0206.0003)
 32. Bellapianta JM, Andrews JR, Ostrander RV: Bilateral os subtibiale and talocalcaneal coalitions in a college soccer player: a case report. *J Foot Ankle Surg.* 2011, 50:462–465.

- [10.1053/j.jfas.2011.03.016](https://doi.org/10.1053/j.jfas.2011.03.016)
33. Park HG, Sim JA, Koh YH: Posterior tibial tendon dysfunction secondary to os subtibiale impingement: a case report. *Foot Ankle Int.* 2005, 26:184–186. [10.1177/107110070502600212](https://doi.org/10.1177/107110070502600212)
 34. Krapf D, Krapf S, Wyss C: Calcaneus secundarius--a relevant differential diagnosis in ankle pain: a case report and review of the literature. *J Med Case Rep.* 2015, 9:127. [10.1186/s13256-015-0595-7](https://doi.org/10.1186/s13256-015-0595-7)
 35. Wagner A, Venbrocks RA, Fuhrmann RA: Chondrosarcoma of the calcaneus: amputation or resection with limb preservation: a case report. *Foot Ankle Int.* 2007, 28:1090–1094. [10.3113/FAI.2007.1090](https://doi.org/10.3113/FAI.2007.1090)
 36. Baghla DP, Shariff S, Bashir WA: Acquired cavo-varus deformity caused by an accessory calcaneus: a case report and literature review. *Skeletal Radiol.* 2010, 39:193–197. [10.1007/s00256-009-0804-9](https://doi.org/10.1007/s00256-009-0804-9)
 37. Kim SJ, Kim O: Imaging findings of CT and MRI of os supratolare: a case report . *J Korean Soc Radiol.* 2013, 69:317–320. [10.3348/jksr.2013.69.4.317](https://doi.org/10.3348/jksr.2013.69.4.317)
 38. Bencardino J, Rosenberg ZS, Beltran J, Sheskier S: Os sustentaculi: depiction on MR images . *Skeletal Radiol.* 1997, 26:505–506. [10.1007/s002560050275](https://doi.org/10.1007/s002560050275)
 39. Mellado JM, Salvado E, Camins A, Ramos A, Sauri A: Painful os sustentaculi: imaging findings of another symptomatic skeletal variant. *Skeletal Radiol.* 2002, 31:53–56. [10.1007/s002560100431](https://doi.org/10.1007/s002560100431)
 40. Oliveira F, Serrano P, Faisca J, Mariano J: Symptomatic os talus secundarius: a case report . *Eur Orthop Traumatol.* 2012, 3:261–262. [10.1007/s12570-012-0135-5](https://doi.org/10.1007/s12570-012-0135-5)
 41. Viana SL, Fernandes JL, Mendonca JL, Freitas FM: Painful os talus secundarius: a case report and imaging findings. *Foot Ankle Int.* 2007, 28:624–625. [10.3113/FAI.2007.0624](https://doi.org/10.3113/FAI.2007.0624)
 42. Gaulke R, Schmitz HG: Free os cuboideum secundarium: a case report . *J Foot Ankle Surg.* 2003, 42:230–234. [10.1016/S1067-2516\(03\)70034-9](https://doi.org/10.1016/S1067-2516(03)70034-9)
 43. Kauffmann G, Stacy GS: Os cuboideum secundarium: a rare accessory ossicle with the potential to mimic a mass on magnetic resonance imaging. *Skeletal Radiol.* 2014, 43:95–98. [10.1007/s00256-013-1709-1](https://doi.org/10.1007/s00256-013-1709-1)
 44. Miller G, Black J: Symptomatic os supranaviculare: a case report . *J Am Podiatr Med Assoc.* 1990, 80:248–250. [10.7547/87507315-80-5-248](https://doi.org/10.7547/87507315-80-5-248)
 45. Ingalls J, Wissman R: The os supranaviculare and navicular stress fractures . *Skeletal Radiol.* 2011, 40:937–941. [10.1007/s00256-011-1154-y](https://doi.org/10.1007/s00256-011-1154-y)
 46. Tuthill HL, Finkelstein ER, Sanchez AM, Clifford PD, Subhawong TK, Jose J: Imaging of tarsal navicular disorders: a pictorial review. *Foot Ankle Spec.* 2014, 7:211–225. [10.1177/1938640014528042](https://doi.org/10.1177/1938640014528042)
 47. Sizensky JA, Marks RM: Imaging of the navicular. *Foot Ankle Clin.* 2004, 9:181–209. [10.1016/S1083-7515\(03\)00177-3](https://doi.org/10.1016/S1083-7515(03)00177-3)
 48. Kim JK, Roh KJ: Symptomatic os infranaviculare. *Clin Orthop Surg.* 2013, 5:152–154. [10.4055/cios.2013.5.2.152](https://doi.org/10.4055/cios.2013.5.2.152)
 49. Morrison AB: The os paracuneiforme; some observations on an example removed at operation. *J Bone Joint Surg Br.* 1953, 35:254–255.
 50. Prescher A: Some remarks on, and a new case of the rare os intercuneiforme (Dwight) . *Ann Anat.* 1997, 179:317–320. [10.1016/S0940-9602\(97\)80066-0](https://doi.org/10.1016/S0940-9602(97)80066-0)