



Original Article

Acute appendicitis: a 2- year review of clinical presentation and histopathology

Subedi N¹, Dangol US¹, Adhikary MB¹, Pudasaini S², Baral R²

¹Department of Surgery, Helping hands community hospital, Kathmandu, Nepal

²Department of Pathology, Helping hands community hospital, Kathmandu, Nepal

Keywords:

Acute appendicitis;
Appendectomy;
Appendicular perforation;
Histopathology

ABSTRACT

Background: Acute appendicitis is the most common surgical emergency. Obstruction of the lumen by fecolith is the usual cause of acute appendicitis. The aim of the study was to analyze clinical presentation of acute appendicitis and its histopathological correlation.

Materials and Methods: A retrospective study of acute appendicitis was done in the Department of Surgery of Helping Hands Community Hospital from January 2009 to December 2010. Three hundred forty five patients out of 415 patients with clinical diagnosis of appendicitis underwent operative treatment. The histopathological reports were reviewed and correlated with clinical diagnosis.

Results: Out of 345 patients who underwent operative procedure 98% (n= 338) came with chief complaint of pain in the periumbilical region migrating to the right iliac fossa. The mean age of presentation was 42 years. Increased leucocyte count was seen in only 65% cases. Acute appendicitis was more commonly seen in male patients (214 cases, 62%). The most common per operative finding was acutely inflamed appendix (84%) followed by perforated appendix (7.5%), gangrenous appendix (3.5%) and appendicular lump (1.5%). However, histopathological diagnoses were acute appendicitis (91.9%), resolving appendicitis (3.5%), lymphoid hyperplasia (2.6%), mucocele (0.3%) and carcinoid (0.3%). Normal histology was seen in 1.4% cases.

Conclusion:

Though there are other causes of acute abdomen, acute appendicitis still stands first amongst all the emergencies. Histopathological examination of appendectomy specimen should not be omitted in order to see the incidence negative appendectomy rate and to avoid complications relating to malignant conditions.

INTRODUCTION

Acute appendicitis is the most common acute surgical condition of the abdomen.¹⁻⁴ Obstruction of the lumen is the dominant factor for acute appendicitis and fecoliths are

the usual cause of obstruction. Other causes of obstruction could be lymphoid hyperplasia, intestinal worms, tumors, or other conditions.²

Correspondence:

Dr. Neeraj Subedi, MS

Department of Surgery, Nepal Medical College Teaching Hospital,
Kathmandu, Nepal

E-mail: neerajsubedi@yahoo.com

Accurate preoperative diagnosis is always not possible. Delay in the treatment can cause certain complications. On the other hand, prompt diagnosis and early operation can result in a number of negative appendectomies.³ Many surgeons will accept a certain rate of negative laparotomy

in order to avoid missing an inflamed appendix and its complications like perforation.⁵

This study was carried out to analyze the clinical presentation, rate of negative appendectomy and histopathological correlation.

MATERIALS AND METHODS

A retrospective study of acute appendicitis was done in the Department of Surgery of Helping Hands Community Hospital during two years period (January 2009 to December 2010). There were a total of 415 patients with clinical diagnosis of appendicitis were admitted during the period. Out of these, 345 patients underwent operative treatment.

Detailed clinical history of the patient was recorded from the patient's file. The different parameters like age, gender, clinical features, lab investigations and operative findings were analyzed. The histopathological reports were reviewed and correlated with clinical diagnosis. Statistical analysis was done by SPSS 10 for windows.

RESULTS

Out of 415 cases of clinical diagnosis of acute appendicitis, 345 patients underwent appendectomy. The age range was from 7 years to 77 years with mean age of presentation of 42 years. The youngest patient was 7 years old and the oldest patient was 77 years old.

Chief complaint of the patient was pain in the periumbilical region migrating to the right iliac fossa. Increased leucocyte count was seen in 74% cases with neutrophilia in 65% cases. Acute appendicitis was more commonly seen in male patients (214 cases, 62 %) than females (131 cases, 38%).

The results of operative findings are tabulated in Table 1.

Histopathological reports are tabulated in Table 2.

DISCUSSION

The diagnosis of acute appendicitis remains mostly on the basis of clinical manifestation.⁴

Being the most common problem requiring emergency surgery, the accuracy of the clinical diagnosis has been estimated between 76 % and 92% because of which accurate diagnosis of acute appendicitis is still difficult. However delay in diagnosis leads to increased rates of morbidity and mortality. On the other hand, the negative rate of appendectomy varies from 15 to 30%.¹ The problem in making a clinical diagnosis of appendicitis is because of other possible surgical and nonsurgical causes of lower abdominal pain.⁴

In this study, age of the patient ranged from 7 to 77 years. Similar findings were observed in other studies.^{2,6,7} Our study showed that acute appendicitis was more commonly seen in male patients (220 cases, 63.8%). Similar finding was reported in other literature.^{1-4,6-8}

The characteristic abdominal pain starting at periumbilical region and migrating to right iliac fossa with increased neutrophil count has been considered to be a useful finding in the diagnosis of acute appendicitis. This is seen in 65% cases in our study which showed concordance with other studies.^{1,4,9}

In our study, appendectomies with histological feature of acute appendicitis were observed in 91.9% cases. Many other studies confirmed the clinical diagnosis of acute appendicitis which correlated well with histopathological study.^{3,4,6,8,10} Perforated appendix was seen in 26 cases (7.5%). Other studies showed similar rate of perforation.¹¹⁻¹³ However studies done by Nabipour et al⁶ and Makaju et al showed lower rate of perforated appendicitis as 0.8% and 2.12% respectively.^{6,14}

Gangrenous appendicitis was seen in 3.5% cases in our study which was lower than the rate seen in a study done in Kerman- Iran, where the rate was 8%.⁶ Eshy et al⁵ found 0.7% of gangrenous appendicitis in their series. In another study done in Nepal, 16.99% cases were of gangrenous appendicitis.¹⁴

Appendicular lump is a common complication of acute appendicitis who have been treated conservatively. Appendicular lump was seen in 1.5% cases in our study.

Table 1: Operative findings

Per operative findings	No. of cases (%)
Acutely inflamed appendix	290 (84%)
Perforated appendix	26 (7.5%)
Gangrenous appendix	12 (3.5%)
Appendicular mass	5 (1.5%)
Normal looking appendix	12 (3.5%)
Total	345

Table 2: Histopathological findings

Histopathological diagnosis	No of cases (%)
Acute appendicitis	317 (91.9%)
Resolving appendicitis	12 (3.5%)
Lymphoid hyperplasia	9 (2.6%)
Normal appendix	5 (1.4%)
Mucocele	1 (0.3%)
Carcinoid tumor	1 (0.3%)
Total	345 (100%)

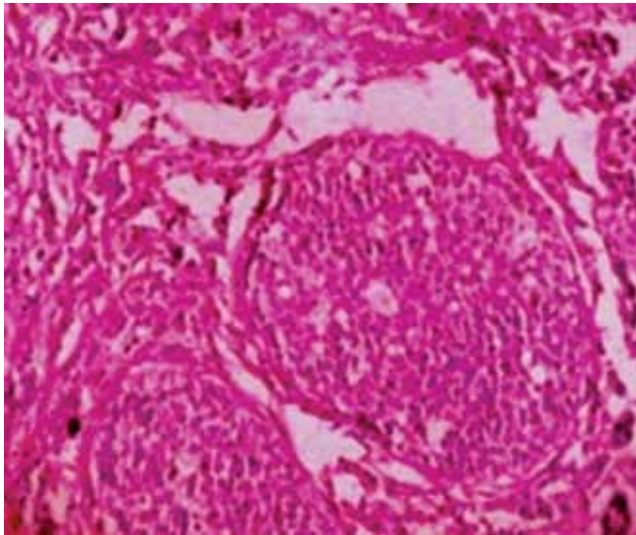

Figure 1: Photomicrograph showing tumor cells arranged in nest (HE stain, X20)

In contrast to our study, Al samarraï et al¹⁵ showed 18.4% cases of appendicular mass diagnosed clinically in his study. Dominquez et al¹⁶ showed 6.49% of appendicular mass.

Resolving appendicitis was seen in 3.5% cases in our study. 7.9% and 6.5% was seen in studies done by Ojo et al and Barber et al respectively.^{10,17} Likewise, lymphoid hyperplasia was seen in 2.6% cases. However in a study done by Khan et al, lymphoid hyperplasia was seen in 0.2% cases.⁸ In contrast, 16.1% cases of lymphoid hyperplasia was seen in a study done by Malloy et al¹⁸ study has shown that lymphoid hyperplasia is frequently the precursor of acute appendicitis.¹⁹

Histopathological examination showed 1.4% cases of normal appendix in our study. But in another study, the rate of normal appendectomy was 14.1%.³ In a study done by Nabipour et al⁶ normal appendix was seen in 34.2%. In another study done by Khan et al normal appendix were seen in 11.5% cases.⁸ Ojo et al showed 11.7% cases of normal appendix.¹⁰ 17.8% and 20% cases of normal appendix was seen in a study done by Hobler et al and Morrison et al respectively.^{9,11}

Mucocele of the appendix is the descriptive term for an appendix distended by mucus secondary to mucinous cystadenoma or mucinous cystadenocarcinoma. It can also occur due to occlusion of lumen by endometriosis or carcinoid tumor.²⁰ However in our study, there was no such pathology and it was diagnosed as a simple appendiceal mucocele (0.3%). Khan et al showed 0.06% cases of mucocele of appendix in his study.⁸

Carcinoids are the commonest tumor of the appendix. Our study showed 0.3% of the case which was diagnosed by histopathological examination (fig.1), the size of the tumor being less than 1 cm (0.6 cm). Khan et al showed 0.08%

cases of carcinoid in his study.⁸ Makaju et al showed 0.19% cases of carcinoid in his study.¹⁴ Another series showed the rate of 0.95% and 1.05% of carcinoids respectively.^{10,21}

CONCLUSION

The diagnosis of acute appendicitis is primarily established by the surgeon's evaluation based on clinical features and physical examination. But the causes of acute appendicitis vary. Hence all appendectomy specimens should be sent for routine histopathological examination in order to determine the surgeon's rate of negative appendectomy with clinical correlation and to determine the etiological factors.

REFERENCES

1. Kim-Choy Ng, Shih-Wei L. Clinical analysis of the related factors in acute appendicitis. *Yale J bio med* 2002;75:41-5.
2. Duzgan AP, Moram M, Uzun S et al. Unusual findings in appendectomy specimens: Evaluation of 2458 cases and review of the literature *Indian J Surg* 2004;66:221-6.
3. Edino ST, Mohammed AZ, Ochicha O, Anumah M. Appendicitis in Kano, Nigeria: a 5 year review of pattern, morbidity and mortality. *Ann Afr Med* 2004;3:38-41.
4. Ngodngamthaweesuk N, Tunthangtham A, Sakonya D. Acute Appendicitis: a 5-year review of histopathology and clinical presentation. *The Thai Journal of Surgery* 2003; 24:81-4.
5. Abu-Eshy SA, Ibn Ouf MA, Malatani TS et al. Acute appendicitis in females- a clinical study of 366 cases. *Afr J med sci* 1995;24:227-30.
6. Nabipour F. Histopathological feature of acute appendicitis in Kerman Iran from 1997 to 2003. *Am J Environ Sci* 2005;1:130-2.
7. Chang SKY, Chan P. Recurrent appendicitis as a cause of recurrent right iliac fossa pain. *Singapore Med J* 2004;45:6-8.
8. Khan G, Grillo IA, Abu-Eshy SA, Khan AR, Mubarak J, Jastaniah S. Pathology of the appendix. *J Natl Med Assoc.* 2000;92:533-5.
9. Hobler KE. Acute and suppurative appendicitis: disease duration and its implications for quality improvement. *Permanente journal spring* 1998;2:5-8.
10. Ojo OS, Udeh SC, Odesanmi Wo. Review of the histopathological findings in appendices removed for acute appendicitis in Nigerians. *J R Coll Surg Edinb* 1991;36:245-8.
11. Morrison CA, Greco DL, Torrengron KG. Patterns of appendicitis at forward deployed United State army hospital: The Korean experience. *Curr Surg* 2000;57:603-9.
12. Temple CL, Hucherfort SH, Temple WJ. The natural history of appendicitis in adults- a prospective study. *Ann Surg* 1995;221:278-81.
13. Dian A, Ali A, Azam UF, Khan MM. Perforated appendix-our local experience. *Rawal Med J* 2011;36:97-9.
14. Makaju R, Mohammad A, Shakya A. Acute appendicitis: analysis of 518 histopathologically diagnosed cases at the Kathmandu university Hospital, Nepal. *KUMJ* 2010;8:227-30.
15. Al-Samarraï a. Surgery for appendicular mass. *Saudi J Gastroenterol* 1995;1:43-6.
16. Domínguez JA, Planchar RM, Rocabert JI, Ortiz PL, Gil AC. Medical and/or surgical treatment of appendicular mass and appendicular abscess in children. *Cir Pediat* 2008;21:43-5
17. Barber MD; McLaren J; Rainey JB. Recurrent appendicitis. *Br J Surg* 1997;84:110-12.

18. Malloy HR, Jason RS, Drew CR. The role of lymphoid hyperplasia in acute appendicitis. *The Am J Surg* 1945;67:81-6.
19. Nathans AA, Merenstein H, Brown SS. Lymphoid hyperplasia of the appendix. *Pediatrics* 1953;12:516-24.
20. Yakan S, Caliskan C, Uguz A, Korkut MA, Coker A. A retrospective study on mucocele of the appendix presented with acute abdomen or acute appendicitis. *Hong Kong j.emerg. med.* 2011;18:144-9.
21. Jones AE, Phillips Aw, Jarvis JR, Sargen K. The value of routine histopathological examination of appendicectomy specimens. *BMC Surgery* 2007;7:17.