Hindawi Publishing Corporation Case Reports in Medicine Volume 2014, Article ID 190149, 3 pages http://dx.doi.org/10.1155/2014/190149



### Case Report

# Acute Serious Thrombocytopenia Associated with Intracoronary Tirofiban Use for Primary Angioplasty

## Mustafa Yurtdaş,¹ Yalin Tolga Yaylali,² Nesim Aladağ,¹ Mahmut Özdemir,¹ and Memiş Hilmi Atay³

<sup>1</sup> Department of Cardiology, Van Region Training and Research Hospital, 65100 Van, Turkey

Correspondence should be addressed to Mustafa Yurtdaş; mustafayurtdas21@gmail.com

Received 13 December 2013; Revised 20 January 2014; Accepted 5 February 2014; Published 10 March 2014

Academic Editor: Michael S. Firstenberg

Copyright © 2014 Mustafa Yurtdaş et al. This is an open access article distributed under the Creative Commons Attribution License, which permits unrestricted use, distribution, and reproduction in any medium, provided the original work is properly cited.

Tirofiban, a specific glycoprotein IIb/IIIa inhibitor, may cause extensive thrombocytopenia with an incidence of 0.2% to 0.5%. We report the case of a 50-year-old man who developed thrombocytopenia after tirofiban use (both intracoronary and peripheral) over hours and the successful management of this complication after primary percutaneous coronary intervention for acute ST-segment elevation myocardial infarction.

#### 1. Introduction

Glycoprotein IIb/IIIa inhibitors (GPIs) are commonly employed in treating patients who have unstable angina, non-ST, and ST-segment elevation myocardial infarction (STEMI), as well as in combination with angioplasty with or without stent placement [1]. Tirofiban, a specific and nonpeptide GPI, competitively inhibits the platelet fibrinogen receptor and may lead to severe thrombocytopenia with an incidence of 0.2% to 0.5% [2]. In this report, we describe a case of acute serious thrombocytopenia after 4 h of tirofiban administration in a patient in whom primary percutaneous coronary intervention (PCI) was performed for acute anterior STEMI.

#### 2. Case Report

A 50-year-old man presented with an acute anterior STEMI. Initial laboratory tests showed a normal complete blood count (CBC) including platelet count ( $265 \times 10^9/L$ ) at the emergency department. He reports no history of bleeding

disorders, hematologic and renal problems, or heparin exposure. He immediately underwent PCI after pretreatment with 300 mg of aspirin and 600 mg of clopidogrel and 10.000 IU of intravenous unfractionated heparin. Coronary angiography showed the totally occluded left anterior descending artery (LAD). After predilatation, a large and fresh thrombus was seen. We first administered tirofiban via intracoronary route at a dose of  $10 \,\mu\text{g/kg}$  followed by peripheral intravenous infusion at 0.15  $\mu$ g/kg/min and then implanted a coronary 4.5 × 18 mm bare metal stent into LAD. A combination therapy of aspirin, clopidogrel, enoxaparin, and tirofiban infusion was given to the patient. Approximately 4 h after the PCI, areas of petechiae and ecchymoses were observed around the sternum and on both legs. The patient's platelet count was detected to be  $5 \times 10^9 / L$  (Table 1). Checkup on the peripheral smear of a blood sample validated the extensive lack of platelets with no clustering. All antiplatelet drugs including tirofiban were immediately discontinued, and the patient was treated with Ig G infusion in order to achieve a quick recovery. There was a very slight rise on day 1, with improvement beginning after day 2 and counts surpassing 100 × 10<sup>9</sup>/L on day 4 (Table 1). During this time, the patient was supported with

<sup>&</sup>lt;sup>2</sup> Department of Cardiology, Pamukkale University, 20070 Denizli, Turkey

<sup>&</sup>lt;sup>3</sup> Department of Hematology, Van Region Training and Research Hospital, 65100 Van, Turkey

Case Reports in Medicine

TABLE 1: Platelet counts at baseline and after the percutaneous coronary intervention.

Sample time	Platelet count (×10 <sup>9</sup> /L)
Baseline	265
4 h	5
12 h	5.7
24 h	11
32 h	14
48 h	25
64 h	34
72 h	62
86 h	110
96 h	153

Ig G infusion. Clopidogrel and aspirin were restarted when the platelet count surpassed  $50 \times 10^9$ /L. In the meantime, the patient did demonstrate neither any evidence of bleeding related adverse events nor hemodynamic instability.

#### 3. Discussion

2

Thrombocytopenia is defined as a platelet count below the normal range for the population [3]. An accumulating evidence suggests that there is a clear association between GPI use and thrombocytopenia [4-8]. Five pictures of thrombocytopenia caused by GPIs have been described: (i) acute severe thrombocytopenia within 12 h of first exposure (platelets  $<10 \times 10^9/L$ ), (ii) acute thrombocytopenia within 12 h of second exposure, (iii) delayed thrombocytopenia (five to seven days after treatment), (iv) anaphylaxis after first or second exposure, and (v) pseudothrombocytopenia [7]. The main mechanism responsible for GPI-induced thrombocytopenia has been proposed to be drug-dependent antibodies that are naturally taking place or induced by previous exposure to the drug [2, 7, 8]. The differential diagnosis for some other drug-induced thrombocytopenias should be punctiliously made. Heparin-induced thrombocytopenia (HIT) type I tends to occur within minutes to hours of postexposure in those who have received heparin therapy within the past 6 months and is usually mild and asymptomatic [9]. In HIT type II, the mechanism is immunologic in origin, and thrombocytopenia typically occurs approximately 5 days after initiation of treatment in patients without prior exposure to heparin [9]. Although we did not search for heparin-dependent antibodies, we consider that the acute severe thrombocytopenia observed in our case was very unlikely to be heparin induced, because our patient had no prior exposure to heparin. Aspirin and clopidogrel very seldom give rise to isolated acute severe thrombocytopenia [10]. This patient had no prior history of the use of these drugs and received aspirin and clopidogrel immediately before primary PCI and these drugs were resumed 2 days after thrombocytopenia was resolved without further drop in platelet counts. Clopidogrel may cause thrombotic thrombocytopenic purpura (TTP), which is characterized

by microangiopathic hemolytic anemia, thrombocytopenia, neurologic abnormalities, fever, and renal dysfunction [10, 11]. In our case, we observed the thrombocytopenia only, not the other clinical findings of TTP. In addition, clopidogrel-associated TTP usually develops in the first 2 weeks after initiation of treatment. Tirofiban was given 4 h prior to the development of thrombocytopenia. The recovery was completed and sustained after tirofiban was discontinued. Tirofiban was the only drug which was discontinued and never resumed, whereas aspirin and clopidogrel were resumed without any problems. The patient sustained a normal platelet count. Thus, we excluded aspirin and clopidogrel as a cause for isolated thrombocytopenia. The patient never had re-exposure to tirofiban later. Therefore, our case had most probably tirofiban-induced thrombocytopenia. When thrombocytopenia is diagnosed, it is necessary to interrupt tirofiban therapy. With termination of tirofiban infusion, platelet counts usually return to normal levels over a period of 2 to 5 days (as in our case). During this time, treatment with steroids, Ig infusion, and platelet transfusion may be life saving [2-7]. In pseudothrombocytopenia, there is neither in vivo thrombocytopenia nor increased aggregation. This artifactual clumping of platelets should be ruled out by manually testing peripheral blood smears or repeating the platelet count in blood samples anticoagulated with citrate [2, 3]. To our knowledge, there is no report in which tirofiban was found to be related to pseudothrombocytopenia.

In conclusion, our report illustrates the importance of awareness of the life threatening thrombocytopenia associated with intracoronary tirofiban use. The measurement of platelet count before and early after the initiation of tirofiban treatment is very important because the tirofiban-induced thrombocytopenia can be resolved by the interruption of tirofiban infusion and early supportive treatment.

#### **Disclosure**

This case has been recently presented as a poster presentation at the IV International Eurasian Hematology Congress, which was held at Antalya, Turkey, on October 9-13, 2013.

#### Disclaimer

The authors alone are responsible for the content and writing of the paper.

#### **Conflict of Interests**

The authors report no conflict of interests.

#### References

 P. T. O'Gara, F. G. Kushner, D. D. Ascheim et al., "2013 ACCF/AHA guideline for the management of patients with STelevation myocardial infarction: executive summary: a report of the American College of Cardiology Foundation/American Heart Association Task Force on Practice Guidelines," *Circulation*, vol. 127, no. 4, pp. 529–555, 2013.

- [2] L. M. Huxtable, M. J. Tafreshi, and A. N. S. Rakkar, "Frequency and management of thrombocytopenia with the glycoprotein IIb/IIIa receptor antagonists," *The American Journal of Cardiology*, vol. 97, no. 3, pp. 426–429, 2006.
- [3] S. S. Sekhon and V. Roy, "Thrombocytopenia in adults: a practical approach to evaluation and management," *Southern Medical Journal*, vol. 99, no. 5, pp. 491–498, 2006.
- [4] N. Rahman and F. H. Jafary, "Vanishing platelets: rapid and extreme tirofiban-induced thrombocytopenia after percutaneous coronary intervention for acute myocardial infarction," *Texas Heart Institute Journal*, vol. 37, no. 1, pp. 109–112, 2010.
- [5] D. Dursunoglu, Ö. Tasköylü, Ş. Gür et al., "Tirofiban-induced acute profound thrombocytopenia after primary angioplasty," *Asian Cardiovascular and Thoracic Annals*, vol. 21, no. 1, pp. 74– 76, 2013.
- [6] P. Panduranga and K. Sulaiman, "Severe thrombocytopenia following tirofiban infusion," *Indian Journal of Pharmacology*, vol. 43, no. 6, pp. 726–728, 2011.
- [7] R. H. Aster, B. R. Curtis, D. W. Bougie et al., "Thrombocytopenia associated with the use of GPIIb/IIIa inhibitors: position paper of the ISTH working group on thrombocytopenia and GPIIb/IIIa inhibitors," *Journal of Thrombosis and Haemostasis*, vol. 4, no. 3, pp. 678–679, 2006.
- [8] D. W. Bougie, P. R. Wilker, E. D. Wuitschick et al., "Acute thrombocytopenia after treatment with tirofiban or eptifibatide is associated with antibodies specific for ligand-occupied GPIIb/IIIa," *Blood*, vol. 100, no. 6, pp. 2071–2076, 2002.
- [9] T. E. Warkentin and A. Greinacher, "Heparin-induced throm-bocytopenia: recognition, treatment, and prevention—the Seventh ACCP Conference on Antithrombotic and Thrombolytic Therapy," *Chest*, vol. 126, supplement 3, pp. 311S–337S, 2004.
- [10] Y. L. Guo, J. J. Li, J. Q. Yuan et al., "Profound thrombocytopenia induced by clopidogrel with a prior history of long-term safe administration," World Journal of Cardiology, vol. 2, no. 6, pp. 160–162, 2010.
- [11] C. L. Bennett, J. M. Connors, J. M. Carwile et al., "Thrombotic thrombocytopenic purpura associated with clopidogrel," *The New England Journal of Medicine*, vol. 342, no. 24, pp. 1773–1777, 2000.



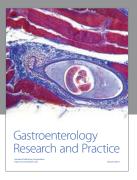

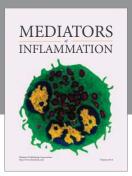





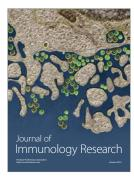





Submit your manuscripts at http://www.hindawi.com























