



Published in final edited form as:

J Pathol. 2017 February ; 241(3): 316–323. doi:10.1002/path.4836.

ALK oncoproteins in atypical inflammatory myofibroblastic tumours: novel RRBP1-ALK fusions in epithelioid inflammatory myofibroblastic sarcoma

Jen-Chieh Lee^{1,8,*}, Chien-Feng Li^{#2,8}, Hsuan-Ying Huang^{#3,8}, Mei-Jun Zhu^{#4}, Adrián Mariño-Enríquez⁴, Chung-Ta Lee⁵, Wen-Bin Ou^{4,6,7}, Jason L. Hornick⁴, and Jonathan A. Fletcher^{4,*}

¹Department and Graduate Institute of Pathology, National Taiwan University Hospital, National Taiwan University College of Medicine, Taipei, Taiwan

²Department of Pathology, Chi-Mei Medical Center, Tainan, Taiwan.

³Department of Pathology, Kaohsiung Chang Gung Memorial Hospital and Chang Gung University College of Medicine, Kaohsiung, Taiwan

⁴Department of Pathology, Brigham and Women's Hospital and Harvard Medical School, Boston, MA, the United States

⁵Department of Pathology, National Cheng Kung University Hospital, Tainan City, Taiwan

⁶Zhejiang Provincial Key Laboratory of Silkworm Bioreactor and Biomedicine, College of Life Sciences, Zhejiang Sci-Tech University, Hangzhou, China.

⁷Zhejiang Provincial Key Laboratory of Applied Enzymology, Yangtze Delta Region Institute of Tsinghua University, Jiaxing, Zhejiang, China.

⁸Bone and soft tissue study group, Taiwan Society of Pathology

These authors contributed equally to this work.

Abstract

ALK oncogenic activation mechanisms were characterized in four conventional spindle-cell inflammatory myofibroblastic tumours (IMT) and five atypical IMT, each of which had *ALK* genomic perturbations. Constitutively activated ALK oncoproteins were purified by ALK immunoprecipitation and electrophoresis, and were characterized by mass spectrometry. The four conventional IMT had TPM3/4-ALK fusions (two cases) or DCTN1-ALK fusions (two cases), whereas two atypical spindle-cell IMT had TFG-ALK and TPM3-ALK fusion in one case each,

*Correspondence to: Jen-Chieh Lee, M.D., Ph.D., Department and Graduate Institute of Pathology, National Taiwan University Hospital, National Taiwan University College of Medicine, 7 Chung-Shan South Road, Taipei, 10002, Taiwan, Tel: 886-2-23123456 ext. 65863, Fax: 886-2-23934172, leejenchieh@ntuh.gov.tw, Jonathan A. Fletcher, M.D., 20 Shattuck Street, Thorn 528, Brigham and Women's Hospital, Boston, MA, 02115, Tel: 617-732-5152, Fax: 617-278-6921, jfletcher@partners.org.

Author contributions:

J.C.L conceived and implemented the experiments and acquired and analysed the data; C.F.L, H.Y.H, M.J.Z., A.M.E, C.T.L., and W.B.O. acquired the data; J.L.H. and J.A.F. supervised the study. All authors were involved in writing the paper and had final approval of the submitted and published versions.

Conflict of interest: The authors declare no conflict of interest.

and three epithelioid inflammatory myofibroblastic sarcomas had RANBP2-ALK fusions in two cases, and a novel RRBPI-ALK fusion in one case. The epithelioid inflammatory myofibroblastic sarcoma with RRBPI-ALK fusion had cytoplasmic ALK expression with perinuclear accentuation, different from the nuclear membranous ALK localization in epithelioid inflammatory myofibroblastic sarcomas with RANBP2-ALK fusions. Evaluation of three additional uncharacterized epithelioid inflammatory myofibroblastic sarcomas with ALK cytoplasmic/perinuclear- accentuation expression demonstrated *RRBPI-ALK* fusion in two cases. These studies show that atypical spindle-cell IMT can utilize the same ALK fusion mechanisms described previously in conventional IMT, whereas in clinically aggressive epithelioid inflammatory myofibroblastic sarcoma we identify a novel recurrent ALK oncogenic mechanism, resulting from fusion with the *RRBPI* gene.

Keywords

inflammatory myofibroblastic tumour; epithelioid inflammatory myofibroblastic sarcoma; RRBPI; ALK; fusion gene; mass spectrometry

Introduction

Most inflammatory myofibroblastic tumours (IMT) arise in abdominopelvic locations and are composed of spindled neoplastic myofibroblasts admixed with reactive lymphoplasmacytic cells. Whereas conventional spindle-cell IMT are neoplasms of intermediate biologic potential that recur or metastasize infrequently [1-3], the epithelioid variant of IMT, known as epithelioid inflammatory myofibroblastic sarcoma (EIMS) [4,5], is clinically aggressive and has a dismal prognosis. Conventional spindle-cell IMT contain various ALK fusion oncoproteins, often involving constitutive dimerization and activation of the ALK kinase by fusion with tropomyosin (TPM3 or TPM4) coiled-coil proteins [6,7]. By contrast, EIMS typically have RANBP2-ALK fusion oncoproteins with distinctive nuclear membranous localization, due to RANBP2 roles in the nuclear pore complex [4,5]. Nonetheless, some EIMS have cytoplasmic ALK expression, implicating ALK fusion partners other than RANBP2. In this study, we used proteomic strategies to characterize novel ALK fusion oncoproteins in atypical IMT. These analyses focused on the EIMS variant, but also interrogated atypical spindled IMT with nuclear atypia or ganglion-like tumour cells, which is an IMT variant in which ALK perturbations have not been evaluated previously.

Materials and Methods

Tumour samples

IMT specimens and other ALK-positive tumours were identified from the pathology archives of the investigators' hospitals, and the histology and immunostains for each IMT were reviewed by two soft tissue pathologists (J.L.H. and J.C.L.). The study was approved by the research ethics committees of each institution.

Immunoprecipitation and immunoblotting

Immunoprecipitations and immunoblotting were performed according to methods described previously [8]. Immunoprecipitations were performed with 1 mg of IMT protein lysate and 2µg monoclonal anti-ALK antibody (Dako, Denmark; clone ALK1). Immunoblotting was with antibodies to ALK (Invitrogen – Thermo Fisher Scientific, Carlsbad, CA; 51-3900), phospho-tyrosine (Santa Cruz Biotechnologies, Santa Cruz, CA; pY99, sc-7020), DCTN1 (Santa Cruz Biotechnologies), and RRBPI (Novus Biologicals, Littleton, CO, USA).

Analysis of ALK fusion proteins by mass spectrometry

Aberrant-sized ALK proteins were identified by phosphotyrosine and ALK immunoblot stains, then excised from gels stained with Coomassie blue and subjected to in gel trypsin digestion, extraction, reverse-phase HPLC elution, electrospray ionization, and analysis by ion-trap mass spectrometry [8]. Peptide fragmentation patterns were matched against protein databases using SEQUEST algorithms.

RT-PCR and Sanger sequencing

Total RNA was extracted from IMT using TRIZOL LS reagent (Invitrogen, Carlsbad, CA, USA). Reverse transcription was by iScript cDNA Synthesis kit (Bio-Rad, Hercules, CA, USA). Primer sequences for PCR and Sanger sequencing are shown in Supplementary Table 1.

Fluorescence *in situ* hybridization

Fluorescence *in situ* hybridization (FISH) analysis was performed on 4 µm paraffin sections as described previously [9]. Flanking sequences upstream of *RRBPI* and downstream of *ALK* were detected with bacterial artificial chromosomes RP11-588F17 and RP11-373D23, respectively.

Results

Clinicopathological features

Of the 15 IMT analysed in this study (Table 1), snap-frozen materials were available for 9, which could therefore be used in the proteomic screens. Formalin-fixed paraffin-embedded (FFPE) materials were available for all IMT, and all cases were known to have *ALK* rearrangements, by previously-performed *ALK* break-apart FISH. Histological features (Table 1, Supplementary Figure S1) demonstrated three IMT subtypes: 1) conventional spindle cell low-grade IMT with lymphoplasmacytic infiltrate and ALK cytoplasmic staining (N = 4); 2) atypical spindle-cell hypercellular IMT with conspicuous ganglion-like tumour cells and nuclear atypia, along with lymphoplasmacytic infiltrate and cytoplasmic ALK expression (N = 2); and 3) EIMS (N = 9) with large round vesicular nuclei and prominent nucleoli, neutrophil-predominant inflammatory cells in a fibromyxoid stroma, and either ALK nuclear membrane staining (N = 4) or ALK cytoplasmic staining (N = 5; 4 with perinuclear accentuation).

Characterization of ALK fusion proteins

Each of the 9 snap-frozen IMT expressed tyrosine phosphorylated ALK proteins of aberrant sizes (Figure 1). Two conventional IMT (C1 and C2) and 1 atypical spindle-cell IMT (A5) expressed ALK proteins consistent in size with the TPM3/4-ALK oncoproteins reported previously by our group [10]. *TPM3/4-ALK* fusions were confirmed (Table 1, Figure 2) in each of these cases by RT-PCR. The remaining IMT expressed phosphorylated ALK proteins of 75-95 kDa (A2), 140-180 kDa (A4), 185 kDa (A1 and A3), and 240 kDa (C3 and C4). ALK proteins of each size (A1, A2, A4, and C3) were purified from Coomassie blue-stained gels, and characterized by mass spectrometry, revealing RANBP2-ALK, TFG-ALK, DCTN1-ALK, and RRBPI-ALK fusions in IMT A1, A2, C3 and A4, respectively (Figure 2 and Supplementary Figure S2). Each of the ALK fusion partners contributed a coiled coil domain that was retained in the ALK fusion protein (Figure 2). The protein sequences were consistent with fusions of *RANBP2* exon 18, *TFG* exon 5, and *DCTN1* exon 26 to *ALK* exon 20. RANBP2-ALK, TFG-ALK, and DCTN1-ALK are previously reported ALK fusions in IMT,[5,11,12] whereas RRBPI-ALK is a novel ALK fusion. RRBPI-ALK incorporates not only RRBPI coiled-coil domains but also an RRBPI endoplasmic reticulum transmembrane domain and a ribosome receptor domain (Figure 3).

Validation of mass spectrometry results

The N-terminal regions of DCTN1 (in IMTs C3 and C4) and RRBPI (in IMT A4) co-precipitated and co-localized with the ALK C-terminus in these tumours, corroborating the DCTN1-ALK and novel RRBPI-ALK fusions (Supplementary Figure S3). RT-PCR demonstrated *RANBP2-ALK*, *TFG-ALK*, *DCTN1-ALK*, and *RRBPI-ALK* fusion transcripts, as predicted by mass spectrometry (Figure 2B). Likewise, *TPM3-ALK* or *TPM4-ALK* fusions were corroborated by RT-PCR in cases A5, C1, and C2 (Figure 2B, Table 1). The *RRBPI-ALK* fusion resulted from use of an alternate splice acceptor site within *RRBPI* intron 20 (agACCCCGG...), such that the *RRBPI-ALK* open reading frame resulted from fusion of *RRBPI* exon 20 to a 33-nucleotide sequence from *RRBPI* intron 20 which was in turn fused to *ALK* exon 20 (Figure 2B).

RRBPI-ALK is a recurrent oncogenic mechanism in clinically aggressive EIMS

FFPE materials were studied from six additional unselected EIMS (cases different from the abovementioned IMT frozen-specimen series). Two of these (A6 and A7, Table 1) had nuclear membrane ALK expression consistent with RANBP2-ALK. RT-PCR demonstrated *RANBP2-ALK* in A6 and was unsuccessful in A7. The other four cases (A8, A9, A10 and A11, Table 1) had cytoplasmic ALK expression, with perinuclear accentuation in A8, A9, and A10 (Figure 4). Interphase FISH demonstrated *RRBPI-ALK* fusion in 34 of 51 cells (67%) from A8 and 59 of 100 cells (59%) from A9 (Figure 4). *RRBPI-ALK* cases A8 and A9, like A4, had fulminant clinical progression: patient A4 died of progressive EIMS 2 months after diagnosis, and patients A8 and A9 had EIMS recurrence with disseminated intra-abdominal metastases within 10 mo after resection of the primary tumour (Table 1).

RRBP1-ALK is not found in ALK-positive cancers other than EIMS

To evaluate the specificity of RRBPI-ALK, we evaluated ALK immunohistochemical expression patterns in 100 ALK-positive neoplasms including 20 lung adenocarcinomas, 25 anaplastic large-cell lymphomas, 25 epithelioid fibrous histiocytomas, and 30 conventional IMT. None of these showed the distinctive pattern of perinuclear accentuation of cytoplasmic staining exhibited by RRBPI-ALK EIMS (data not shown).

Discussion

We characterized tyrosine phosphorylated ALK oncoproteins in clinical IMT specimens (Table 1), leading to discovery of *RRBPI-ALK* as a novel and recurrent *ALK* fusion gene in clinically-aggressive EIMS. *RRBPI-ALK* has not been described previously in IMT, but in this study we demonstrated *RRBPI-ALK* in 3 of 4 EIMS in which ALK expression was cytoplasmic with perinuclear accentuation (Figure 4). The studies focused on atypical IMT, evaluating ALK fusion oncogenes in EIMS and in spindle-cell IMT with nuclear atypia and a ganglion-like component. Whereas all six IMT with RANBP2-ALK or RRBPI-ALK in this series were clinically aggressive EIMS, the TPM3-ALK and TFG-ALK fusions found in one atypical spindled IMT each have been reported previously in conventional IMT, and are therefore not specific for atypical IMT. Therefore, we hypothesize that the various ALK fusions in conventional IMT can sustain tumours that occasionally develop atypical histological features, although they remain fundamentally lower-grade and spindled entities. Acquired atypia in these IMT might result from additional genetic aberrations, as suggested by previous studies [2,13,14]. By contrast, EIMS with RANBP2-ALK or RRBPI-ALK appear to be a morphologically and clinically distinct subgroup of IMT that is of higher grade from the outset, rather than a transformation from conventional IMT. Similar to *RANBP2-ALK* fusions, which have been demonstrated only in EIMS and hematologic neoplasms, our studies suggest that *RRBPI-ALK* fusions are restricted mechanisms among human cancers. We did not find the characteristic immunohistochemical pattern of RRBPI-ALK expression in 100 ALK-positive lung adenocarcinomas, anaplastic large-cell lymphomas, epithelioid fibrous histiocytomas, and conventional IMT. Furthermore, Stransky, et al. did not find *RRBPI-ALK* in 6,893 human cancers from the TCGA program, using a kinase fusion-specific computational pipeline to screen RNAseq data: these cases included 102 sarcomas and included tumours in the differential diagnosis of EIMS, e.g., 33 dedifferentiated liposarcomas [15]. Similarly, Yoshihara, et al. did not find *RRBPI-ALK* in a partially overlapping set of 7,717 human cancers, using a different fusion caller, the Pipeline for RNA sequencing Data Analysis (PRADA) (<http://54.84.12.177/PanCanFusV2/>) [16], and neither did Giacomini, et al. find *RRBPI-ALK* in 974 human cancers studied by DNA Breakpoint or RNA Breakpoint analyses [17].

RRBP1 is a coiled-coil protein that functions in interactions between ribosomes and the endoplasmic reticulum, and also in microtubule binding [18]. These biologic roles likely account for the distinctive cytoplasmic and perinuclear ALK localization in EIMS with RRBPI-ALK fusions. RRBPI overexpression has been implicated as a marker of poor prognosis in breast and colorectal cancer [19,20], but the IMT studies reported here are the first demonstration of an RRBPI oncogenic mechanism. RRBPI-ALK retained the N-

terminal RRBP1 coiled-coil domain (Figure 2 and Figure 3), and hence is one of various ALK fusion oncoproteins, such as TPM3-ALK [21], in which a coiled-coil fusion partner dictates ALK oncogenic activation.

Notably, RRBP1-ALK and RANBP2-ALK are the only recurrent oncogenic mechanisms identified, to date, in EIMS. It is intriguing that RRBP1-ALK and RANBP2-ALK have not been found in conventional low-grade spindle cell IMT. These findings indicate that RRBP1-ALK and RANBP2-ALK are biologically relevant only in the very high-grade epithelioid subtype of IMT, or indeed that these particular ALK fusions are directly responsible for the high proliferative status and distinctive epithelioid morphology of EIMS. Because RRBP1 and RANBP2 both interact with cell microtubule apparatus through binding to KIF5B and other kinesins [22,23], it will be worthwhile to determine whether RRBP1 and RANBP2 have shared biological mechanisms in their respective ALK fusions, unique among the other various ALK fusion oncoproteins in IMT. Although mechanistic evaluations of RRBP1-ALK have not yet been performed, it is notable that forced RRBP1 overexpression has been shown to alter cell shape, possibly through microtubule interactions [18]. These observations suggest that RRBP1-ALK oncoproteins contribute to epithelioid morphology by dysregulating usual interactions between RRBP1 and microtubules. However, additional studies are needed to evaluate these hypotheses.

This study has limitations. First, although our studies and database reviews do not demonstrate evidence of RRBP1-ALK in common cancers or in IMT histological mimics, we cannot exclude that other uncommon cancer subtypes might have this novel oncogenic mechanism. Second, although the clinicopathological findings reported herein reveal an aggressive clinical course for each of three EIMS with RRBP1-ALK, additional studies are needed to determine whether this is invariably the case. Third, additional studies are needed to determine whether EIMS with RRBP1-ALK respond favourably to ALK inhibitor therapies, as do EIMS with RANBP2-ALK [24].

In conclusion, proteomic evaluations of ALK oncoproteins identified RRBP1-ALK as a novel and recurrent oncogenic mechanism in clinically aggressive EIMS. These methods were efficient in demonstrating ALK fusion identities and oncogenic functions (aberrant size and constitutive tyrosine phosphorylation) directly in the clinical specimens, rather than needing to create costly lab models which are often only approximations of the clinical entities. The novel RRBP1-ALK fusion led to cytoplasmic and perinuclear ALK expression, in contrast to the typical nuclear membranous ALK expression pattern in EIMS harbouring RANBP2-ALK fusion.

Supplementary Material

Refer to Web version on PubMed Central for supplementary material.

Acknowledgments

This study was supported in part by the National Cancer Institute of the National Institutes of Health under Award Numbers 1P50CA127003 and 1P50CA168512. We thank the Taplin Biological Mass Spectrometry Facility of Harvard Medical School, the sequencing core laboratory of Brigham and Women's Hospital in Boston, MA, and the Proteomics and Protein Function Core of National Taiwan University, Taipei, Taiwan.

References

1. Coffin CM, Watterson J, Priest JR, et al. Extrapulmonary inflammatory myofibroblastic tumor (inflammatory pseudotumor). A clinicopathologic and immunohistochemical study of 84 cases. *Am J Surg Pathol.* 1995; 19:859–872. [PubMed: 7611533]
2. Coffin CM, Hornick JL, Fletcher CD. Inflammatory myofibroblastic tumor: comparison of clinicopathologic, histologic, and immunohistochemical features including ALK expression in atypical and aggressive cases. *Am J Surg Pathol.* 2007; 31:509–520. [PubMed: 17414097]
3. Gleason BC, Hornick JL. Inflammatory myofibroblastic tumours: where are we now? *J Clin Pathol.* 2008; 61:428–437. [PubMed: 17938159]
4. Chen ST, Lee JC. An inflammatory myofibroblastic tumor in liver with ALK and RANBP2 gene rearrangement: combination of distinct morphologic, immunohistochemical, and genetic features. *Hum Pathol.* 2008; 39:1854–1858. [PubMed: 18701132]
5. Marino-Enriquez A, Wang WL, Roy A, et al. Epithelioid inflammatory myofibroblastic sarcoma: An aggressive intra-abdominal variant of inflammatory myofibroblastic tumor with nuclear membrane or perinuclear ALK. *Am J Surg Pathol.* 2011; 35:135–144. [PubMed: 21164297]
6. Griffin CA, Hawkins AL, Dvorak C, et al. Recurrent involvement of 2p23 in inflammatory myofibroblastic tumors. *Cancer Res.* 1999; 59:2776–2780. [PubMed: 10383129]
7. Marino-Enriquez A, Dal Cin P. ALK as a paradigm of oncogenic promiscuity: different mechanisms of activation and different fusion partners drive tumors of different lineages. *Cancer Genet.* 2013
8. Marino-Enriquez A, Ou WB, Weldon CB, et al. ALK rearrangement in sickle cell trait-associated renal medullary carcinoma. *Genes Chromosomes Cancer.* 2011; 50:146–153. [PubMed: 21213368]
9. Lee JC, Jeng YM, Su SY, et al. Identification of a novel FN1-FGFR1 genetic fusion as a frequent event in phosphaturic mesenchymal tumour. *J Pathol.* 2015; 235:539–545. [PubMed: 25319834]
10. Lawrence B, Perez-Atayde A, Hibbard MK, et al. TPM3-ALK and TPM4-ALK oncogenes in inflammatory myofibroblastic tumors. *Am J Pathol.* 2000; 157:377–384. [PubMed: 10934142]
11. Lovly CM, Gupta A, Lipson D, et al. Inflammatory myofibroblastic tumors harbor multiple potentially actionable kinase fusions. *Cancer Discov.* 2014; 4:889–895. [PubMed: 24875859]
12. Subbiah V, McMahon C, Patel S, et al. STUMP un"stumped": anti-tumor response to anaplastic lymphoma kinase (ALK) inhibitor based targeted therapy in uterine inflammatory myofibroblastic tumor with myxoid features harboring DCTN1-ALK fusion. *J Hematol Oncol.* 2015; 8:66. [PubMed: 26062823]
13. Biselli R, Ferlini C, Fattorossi A, et al. Inflammatory myofibroblastic tumor (inflammatory pseudotumor): DNA flow cytometric analysis of nine pediatric cases. *Cancer.* 1996; 77:778–784. [PubMed: 8616772]
14. Hussong JW, Brown M, Perkins SL, et al. Comparison of DNA ploidy, histologic, and immunohistochemical findings with clinical outcome in inflammatory myofibroblastic tumors. *Mod Pathol.* 1999; 12:279–286. [PubMed: 10102613]
15. Stransky N, Cerami E, Schalm S, et al. The landscape of kinase fusions in cancer. *Nat Commun.* 2014; 5:4846. [PubMed: 25204415]
16. Yoshihara K, Wang Q, Torres-Garcia W, et al. The landscape and therapeutic relevance of cancer-associated transcript fusions. *Oncogene.* 2015; 34:4845–4854. [PubMed: 25500544]
17. Giacomini CP, Sun S, Varma S, et al. Breakpoint analysis of transcriptional and genomic profiles uncovers novel gene fusions spanning multiple human cancer types. *PLoS Genet.* 2013; 9:e1003464. [PubMed: 23637631]
18. Ogawa-Goto K, Tanaka K, Ueno T, et al. p180 is involved in the interaction between the endoplasmic reticulum and microtubules through a novel microtubule-binding and bundling domain. *Mol Biol Cell.* 2007; 18:3741–3751. [PubMed: 17634287]
19. Liang X, Sun S, Zhang X, et al. Expression of ribosome-binding protein 1 correlates with shorter survival in Her-2 positive breast cancer. *Cancer Sci.* 2015; 106:740–746. [PubMed: 25845758]
20. Pan Y, Cao F, Guo A, et al. Endoplasmic reticulum ribosome-binding protein 1, RRBP1, promotes progression of colorectal cancer and predicts an unfavourable prognosis. *Br J Cancer.* 2015; 113:763–772. [PubMed: 26196185]

21. Amano Y, Ishikawa R, Sakatani T, et al. Oncogenic TPM3-ALK activation requires dimerization through the coiled-coil structure of TPM3. *Biochem Biophys Res Commun.* 2015; 457:457–460. [PubMed: 25596129]
22. Diefenbach RJ, Diefenbach E, Douglas MW, et al. The ribosome receptor, p180, interacts with kinesin heavy chain, KIF5B. *Biochem Biophys Res Commun.* 2004; 319:987–992. [PubMed: 15184079]
23. Cai Y, Singh BB, Aslanukov A, et al. The docking of kinesins, KIF5B and KIF5C, to Ran-binding protein 2 (RanBP2) is mediated via a novel RanBP2 domain. *J Biol Chem.* 2001; 276:41594–41602. [PubMed: 11553612]
24. Butrynski JE, D'Adamo DR, Hornick JL, et al. Crizotinib in ALK-rearranged inflammatory myofibroblastic tumor. *N Engl J Med.* 2010; 363:1727–1733. [PubMed: 20979472]

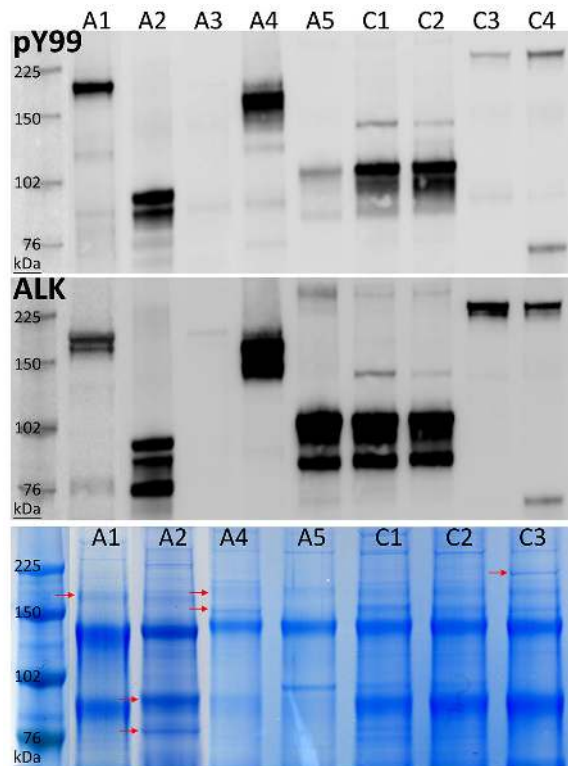

Figure 1. ALK immunoprecipitations were immunoblotted for phosphotyrosine (top) and ALK (middle) and were electrophoresed and stained with Coomassie blue (bottom). Coomassie blue bands indicated by arrows corresponded in size to the putative ALK fusion proteins and were excised and subjected to mass spectrometry analyses.

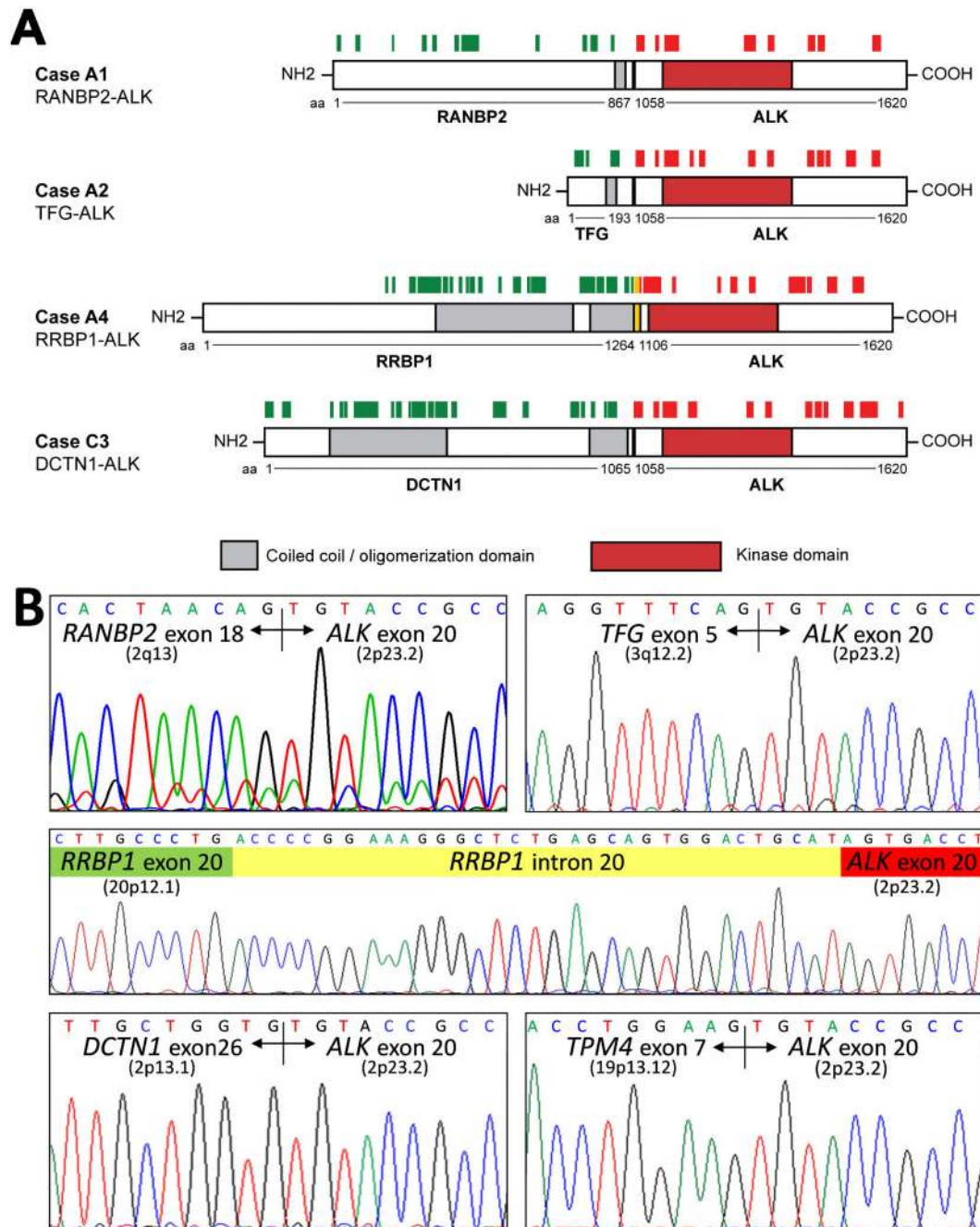

Figure 2.

A: Each of four aberrant ALK proteins characterized by mass spectrometry was a fusion protein in which the ALK fusion partner juxtaposed coiled coil oligomerization domains to the ALK tyrosine kinase domain. Peptides mapping to ALK and the fusion partners are indicated by red and green bars, respectively. **B:** The fusions were confirmed by RT-PCR and Sanger sequencing. Chromosomal cytoband locations of the *ALK*-fusion partner genes are as indicated in parentheses (for *TPM3*: 1q21.3). The *RRBP1-ALK* fusion incorporates

an alternate splicing 33-bp intronic sequence fused to intra-exonic sequence from *ALK* exon 20, maintaining the open reading frame.

Author Manuscript

Author Manuscript

Author Manuscript

Author Manuscript

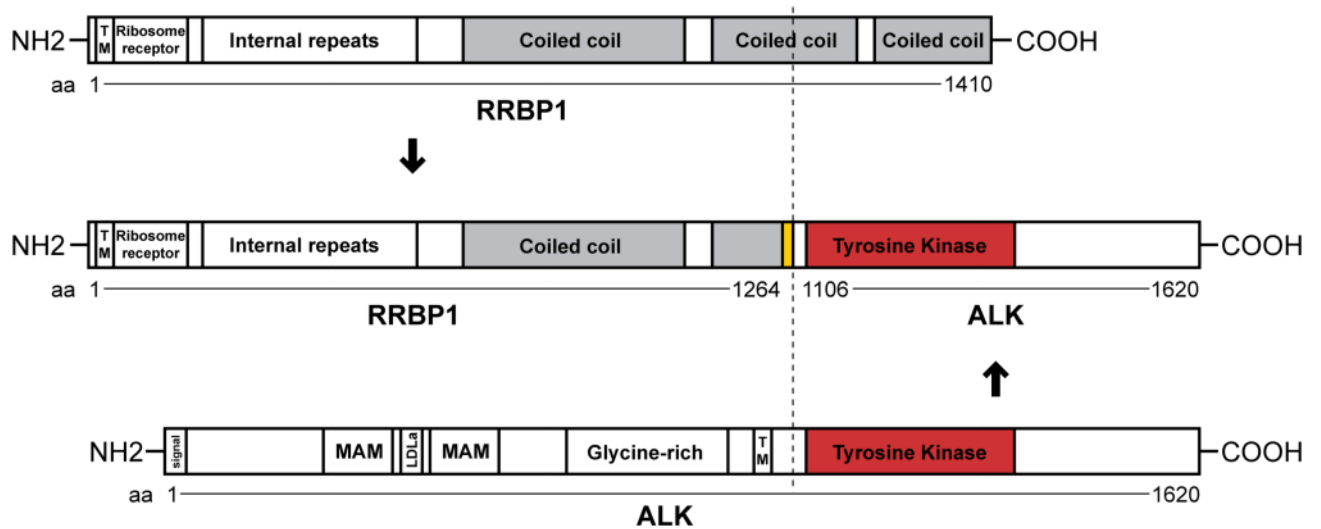

Figure 3.

Schematic of RRBP1-ALK domains. The dashed line indicates the breakpoints. This model is predicted using the Simple Modular Architecture Research Tool (SMART; <http://smart.embl-heidelberg.de/>) and the Human Protein Reference Database (<http://www.hprd.org/>). The ALK transmembrane domain (TM) is a cell membrane transmembrane whereas the RRBP1 TM is an organelle (most likely endoplasmic reticulum) domain.

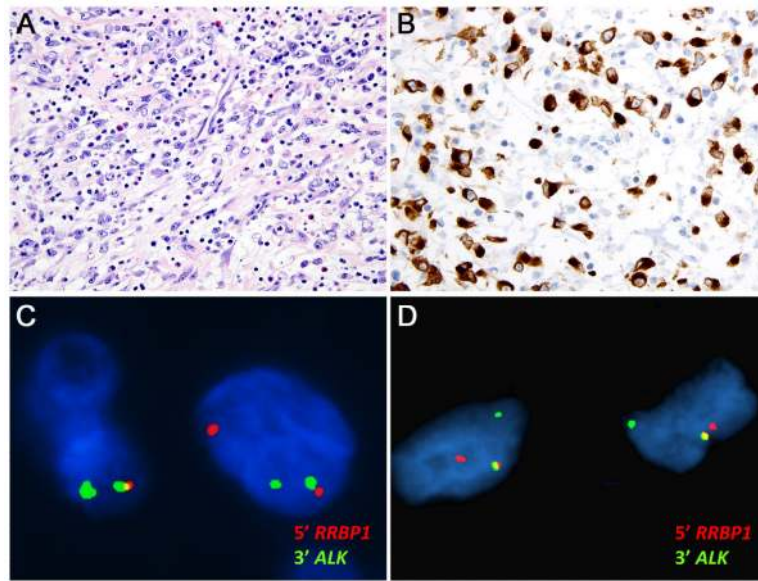

Figure 4. Cases A8 and A9 show histological features of EIMS, with mixed lymphocyte, neutrophil, and eosinophil infiltration (A), while expressing cytoplasmic ALK protein with perinuclear accentuation by immunohistochemistry (B). FISH demonstrated *RRBP1-ALK* fusion in both cases (C: A8 & D: A9).

Table 1
The clinical, pathological, and molecular information of inflammatory myofibroblastic tumours in the current series

Case #	Histology Type	Age	Sex	Location	ALK IHC pattern	ALK rearrangement (by FISH)	Fusion size (by ALK IP)	Putative partner suggested by MS	Fusion confirmed by RT-PCR or RRBPI-ALK FISH	Follow-up
A1	Atypical (epithelioid)	42 y	M	Abdominal cavity	NM	+	185 kDa	RANBP2	RANBP2-ALK	Recurred at 8 months; AWD at 40 months; [†]
A2	Atypical (spindle)	10 y	F	Abdominal cavity	Cytoplasmic	+	75, 85, 95 kDa	TFG	TFG-ALK	ANED at 81 months
A3	Atypical (epithelioid)	34 y	M	Liver	NM	+	185 kDa	N.P.	RANBP2-ALK	Recurred & DOD at 5 months
A4	Atypical (epithelioid)	62 y	M	Abdominal cavity	Cytoplasmic, PN	+	140~180 kDa	RRBP1	RRBP1-ALK	DOD at 2 months
A5	Atypical (spindle)	14 y	M	Pelvis	Cytoplasmic	+	80~105 kDa	N.P.	TPM3-ALK	DOD at 3 months
A6	Atypical (epithelioid)	76 y	F	Abdominal cavity	NM	+	N.P.	N.P.	RANBP2-ALK	DOD at 4 months
A7	Atypical (epithelioid)	30 y	M	Abdominal cavity	NM	+	N.P.	N.P.	N.P.	DOD at 8 months
A8	Atypical (epithelioid)	26 y	M	Abdominal cavity	Cytoplasmic, PN	+	N.P.	N.P.	RRBP1-ALK	Recurred at 7 & 16 months; AWD at 16 months, with intra-abdominal dissemination
A9	Atypical (epithelioid)	39 y	F	Abdominal cavity	Cytoplasmic, PN	+	N.P.	N.P.	RRBP1-ALK	Recurred & AWD at 10 months, with intra-abdominal and pleural dissemination
A10	Atypical (epithelioid)	7 mo	M	Abdominal cavity	Cytoplasmic, PN	+	N.P.	N.P.	RRBP1-ALK negative	DOD at 36 months
A11	Atypical (epithelioid)	16	F	Lung	Cytoplasmic	+	N.P.	N.P.	RRBP1-ALK negative	Recurred at 1 month; AWD at 48 months; [†]
C1	Conventional	23 y	F	Abdominal cavity	Cytoplasmic	+	80~105 kDa	N.P.	TPM3-ALK	ANED at 36 months
C2	Conventional	20 y	F	Abdominal cavity	Cytoplasmic	+	80~105 kDa	N.P.	TPM4-ALK	N.P.
C3	Conventional	31 y	F	Liver	Cytoplasmic	+	240 kDa	DCTN1	DCTN1-ALK	ANED at 22 months
C4	Conventional	27 y	M	Lung	Cytoplasmic	+	240 kDa	N.P.	DCTN1-ALK	ANED at 24 months

Notes and annotations: IP, immunoprecipitation; MS, mass spectrometry; N.P., not provided/performed (including uninformative analyses). **ALK IHC (immunohistochemistry) pattern:** NM, nuclear membranous; PN, perinuclear accentuation. **Follow-up:** ANED, alive with no evidence of disease; AWD, alive with disease; DOD, died of disease;

received crizotinib treatment.

Author Manuscript

Author Manuscript

Author Manuscript

Author Manuscript