

RESEARCH

Open Access



# Arsenic and smokeless tobacco induce genotoxicity, sperm abnormality as well as oxidative stress in mice *in vivo*

Samrat Das, Puja Upadhaya and Sarbani Giri\*

## Abstract

**Background:** Arsenic, a naturally occurring metalloid is a well-known water contaminant which causes a wide range of serious adverse health effects including cancer upon long-term exposure. Recent studies have shown high arsenic contamination in the ground water of North Eastern states of India including Southern Assam. Smokeless tobacco consumption locally known as “*sadagura*” is one of the most prevalent life style habit in southern Assam. The present study was undertaken in mice test system *in vivo*. Mice were exposed to smokeless tobacco (5 mg/kg body weight /day) and sodium arsenite (0.2 mg/kg body weight /day, 2 mg/kg body weight/day) independently and in combination for 90 days.

**Results:** The results were compared with groups with only sodium arsenite exposure and groups which were exposed to only smokeless tobacco extract. Genotoxicity was evaluated by studying the incidence of micronucleated polychromatic erythrocytes from bone marrow. Both the tested doses of sodium arsenite induced statistically significant micronucleated polychromatic erythrocytes as compared to control group, however, sodium arsenite and smokeless tobacco extract could not increase the incidence of micronucleated polychromatic erythrocytes as compared to their individual counterparts when treated in combination in mice test system. Germ cell toxicity was evaluated by recording the sperm head abnormalities and total sperm count. Combined treatment of sodium arsenite and smokeless tobacco extract in lower dose induced a significant increase in sperm head abnormality as compared to only sodium arsenite and smokeless tobacco extract. Liver, kidney and intestine tissues were analyzed for various oxidative stress evaluations such as lipid peroxidation (MDA), Glutathione (GSH) and superoxide dismutase (SOD) assay. Sodium arsenite in combination with smokeless tobacco extract show higher genotoxic and germ cell toxic effects as compared to control but not when compared to their individual counterparts.

**Conclusion:** Impairment of the sperm head morphology by sodium arsenite and smokeless tobacco extract alone and in combination with lower dose of sodium arsenite could be oxidative stress mediated effects. Besides, combination treatment of both the agents may not produce additive effects related to micronucleated polychromatic erythrocytes induction and decline of total sperm count.

**Keywords:** Sodium arsenite, Smokeless tobacco, Micronucleus assay, Sperm head abnormality, Lipid peroxidation, Reduced glutathione, Superoxide dismutase

\* Correspondence: girisarbani@yahoo.com  
Department of Life Science and Bioinformatics, Molecular and Cell Biology  
Laboratory, Assam University, Silchar 788011, India

## Background

Arsenic contamination of drinking water is a public health problem in South East Asia [1]. Approximately one-third of the hand tube wells in West Bengal and Bangladesh contain arsenic contaminated water [2]. Chronic exposure to arsenic has the potential to cause a wide range of carcinogenic and non-carcinogenic health effects such as cancer of the skin and internal organs, diabetes mellitus, hypertension and respiratory conditions [3–6]. Study on human colon cancer cells has shown that exposure to arsenic trioxide affects DNA synthesis and induce genotoxic effects [7]. Tobacco consumption may lead to increased risk of arsenic related skin lesions [8].

It has been reported that exposure to arsenic may reduce human semen quality [9]. Long-term exposure to arsenic have been reported to induce oxidative damage in human lymphocytes [10]. Studies have shown that ground water in many North Eastern states including Assam has been contaminated with arsenic [11]. High arsenic concentration has also been detected in the ground water of Barak valley region of Assam [12]. There are many region specific tobacco habits that are prevalent in India. *Sadagura*, a smokeless tobacco preparation is highly popular in Southern Assam. It consists of sun dried and roasted tobacco leaves with small amounts of black cumin and aniseed seeds as flavoring agents. Consumption of SG with or without areca nut often leads to increased incidence of micronucleus and other nuclear abnormalities in the buccal epithelial cells [13]. *Sadagura* extract alone and in combination with areca nut have been shown to cause genotoxic effects in mouse bone marrow cells [13]. Human cohort study has shown that the risk of stillbirth increases if smokeless tobacco is consumed during pregnancy [14]. Consumption of tobacco in any form may increase the chances of having oral cancer. The highest incidence of oral cancer in India is reported in Assam and the North Eastern region of India, where it is the second leading cancer among men and third among women [15]. Therefore, in the present study we evaluated the genotoxic potential of long-term exposure to sodium arsenite (SA) and *sadagura* extract either as single agent or in combination. Besides, we measured the oxidative stress induced by both the test agents and their combination.

Micronucleus (MN) assay of bone marrow cells is one of the fundamental assays by which the genotoxicity of a test substance can be determined [16]. Sperm head abnormality assay (SHA) is a reliable and widely used technique to determine the germ cell toxicity potential of test substances and is often used for mutagenicity and toxicological studies in mice test system [17–20]. Because of their essential role in metabolizing various toxic compounds in the body, oxidative stress evaluation was

carried out in tissues of the liver, kidney and intestine. Lipid peroxidation assay relies on the measurement of level of malonaldehyde (MDA) in the tissue(s) which in turn is useful in estimating the extent of oxidative damage caused to the lipid integrity.

## Methods

### Test chemicals

Sodium arsenite solution (CAS No. 7784-46-5) was obtained from Sigma-Aldrich Laborchemikalien, Germany. NaCl, eosin (2 % w/v), Giemsa, EDTA, TCA, DTNB, 2-thiobarbituric acid and methanol were procured from HIMEDIA Laboratories, India. Tris HCl and pyragalol were purchased from Sisco Research Laboratories Pvt. Ltd, India. Stains and reagent solutions were prepared in double distilled water.

### Test animals, dosing and treatment

The study was approved by the Institutional Ethics Committee of Assam University, Silchar. Both male and female inbred strain of Balb/C mice (10–12 weeks; 20–25 g body weight) procured from Pasteur Institute, Shillong, Meghalaya, India were housed in laboratory conditions at room temperature of  $25 \pm 5$  °C in photoperiod-controlled environment (12 L:12D cycles). The animals were provided with food pellets (Amrut Laboratory Animal Feeds, New Delhi) and water *ad libitum*. The animals were divided into six groups randomly ( $n = 6$ , 3 males and 3 females in each group). All the groups were exposed to their respective treatments for a period of 90 days. LD<sub>50</sub> of sodium arsenite in mice is 15–22 mg /kg body weight. [21] We selected approximately 1 and 10 % of the reported LD<sub>50</sub> doses for our study. A human equivalent dose was calculated for *sadagura* based on body surface area normalization method by Reagan-Shaw et al. [22]. The treatment groups consisted of (i) Group 1 (control), (ii) Group 2 (SA1, sodium arsenite- 0.2 mg/kg body weight/day), (iii) Group 3 (SA2, sodium arsenite- 2 mg/kg body weight/day), (iv) Group 4 (SG, *Sadagura* extract- 5gm/kg body weight/day), (v) Group 5 (SA1 + SG) and (vi) Group 6 (SA2 + SG). The test substances were given for a period of 90 days. The mode of administration of arsenic was through drinking water and aqueous extract of *sadagura* was given orally. Since *sadagura* is consumed orally as a chewing habit and arsenic exposure occurs through consumption of contaminated drinking water, the oral route was most relevant to assess toxicity of these agents.

### Preparation of *sadagura* extract

*Sadagura* extract was prepared as described earlier [23] with modifications. *Sadagura* was prepared as per the local formulation which consisted of dried tobacco

leaves, aniseed and black cumin seeds mixed in 2:4:1 ratio and all the ingredients were purchased from local market in Silchar (Assam, India). The above ingredients were dried, roasted and grinded in a blender separately to a fine powder. The ingredients were mixed in the appropriate ratio and the mixture was continuously stirred in a shaker at 4 °C for 72 hrs. Subsequently, the mixture was filtered with cheesecloth to remove debris. The filtrate was then passed through Whatman filter paper No. 1 until clear. The extract was freeze dried in a lyophilizer. The crude extract was preserved in refrigerator at -20 °C for not more than one month.

#### **Micronucleus assay**

MN test in femur bone marrow cells were carried according to the method of Schmid [24] with minor modifications. Briefly, both the femur bones were flushed with 0.9 % NaCl (pre-warmed at 37 °C) instead of fetal calf serum. Smears of bone marrow cells were prepared in clean grease free slides, air-dried and fixed in absolute methanol for 10 min. The slides were then stained in 5 % Giemsa and mounted with cover slip using DPX mountant. The polychromatic erythrocytes (PCEs) stain light blue to gray and normochromatic erythrocytes (NCEs) stain light orange to straw yellow. At least 2000 PCEs were analyzed for the presence of MN. Number of NCEs per 2000 count of PCEs was recorded and PCE/NCE ratio was determined to assess the rate of erythropoiesis and cytotoxicity.

#### **Sperm head abnormality assay**

The male germ cell toxicity study was carried out using sperm head abnormality (SHA) assay as described by Wyr-obek and Bruce [25] with minor modifications. Both the cauda epididymis were dissected out and placed in 1 mL NaCl (0.9 %). Tissue debris was removed by passing the suspension in two layers of muslin cloth. The sperms were released by mechanical disruption and washing of the epididymis. A drop of the cell suspension was smeared on clean and grease free slide, air dried and fixed in methanol for 10 min. The slides were stained in 2 % Eosin and 1000 sperms were scored per animal to estimate the frequency of sperms with abnormal head morphology. Various types of SHA such as amorphous, beaked, hooked, hook less, dwarf etc. were recorded. Epididymal sperm count was done using Neubauer's hemocytometer. The cell number was multiplied by  $\times 10^6$  and the sperm number was expressed as cells per epididymis.

#### **Biochemical estimations**

Estimation of lipid peroxidation in tissues of liver, kidney and intestine was done by measuring the thiobarbituric acid reacting substance (TBARS) and was expressed in terms of malonaldehyde (MDA) content [26]. Briefly, the tissue

homogenate (10 %) was prepared in ice-cold normal saline and centrifuged for 10 min at 3000 rpm. One milliliter of the supernatant was incubated at  $37 \pm 0.5$  °C for 2 hrs. To each sample 1 mL of trichloroacetic acid (10 %) was added, mixed properly and centrifuged at 2000 rpm for 5 min. at 4 °C. An equal volume of thiobarbituric acid (0.67 %) was added to the reaction mixture, mixed properly and kept in boiling water bath for 10 min. The samples were then cooled, diluted with 1 mL of distilled water and optical density was measured at 535 nm in a Genesys-20 (Thermo Scientific, USA) spectrophotometer. The final MDA values were expressed as nmol/g wet tissue.

GSH levels in the tissues were estimated using 5,5'-dithiobis-2-nitrobenzoic acid (DTNB) method [27]. Tissues were homogenized in 5-8 mL of EDTA (0.02 M). It was then diluted with 2 mL of ice-cold distilled water. Then 1 mL of trichloroacetic acid (50 %) was added and mixed properly followed by centrifugation at 6000 rpm for 15 min. The supernatant (1 mL) was mixed with 2 mL of Tris buffer (0.4 M; pH 8.9) and DTNB (0.1 M). The absorbance was read at 410 nm and results were expressed in terms of  $\mu\text{mol/g}$  wet tissue.

SOD activity in the tissues was evaluated following the method of Marklund and Marklund [28]. Tissue homogenate (10 %) was prepared and pyragallol was used for SOD estimation. Absorbance was read at 420 nm at 1 min intervals for 3 min. The final calculated SOD values were expressed as units/ gram wet tissue.

#### **Statistical analysis**

All the quantitative data were expressed as mean  $\pm$  SE and one-way analysis of variance (ANOVA) was used to determine the significance of the parameters and Post hoc analysis was performed for multiple comparisons among the treatment groups using Tukey's multiple comparison tests. Significance was accepted at 'P' value less than 0.05. The analyses were performed using GraphPad Prism version 4.0 for Windows, GraphPad Software, San Diego California USA.

## **Results**

#### **Micronucleus assay**

Genotoxicity of SA and SG extract alone or in combination were determined by using bone marrow MN assay. Percentage of micronucleated PCEs (Fig. 1) and PCE/NCE ratio (Table 1) were evaluated. It was observed that there was a statistically significant increase in micronucleated PCEs in all the treated groups as compared to the control group (Table 1). There was a dose dependent increase in percentage of MN in SA treated groups and groups receiving both SA and SG extract. However, any additive effect of SA + SG extract as compared to only SA or only SG was not observed in the tested dose range.



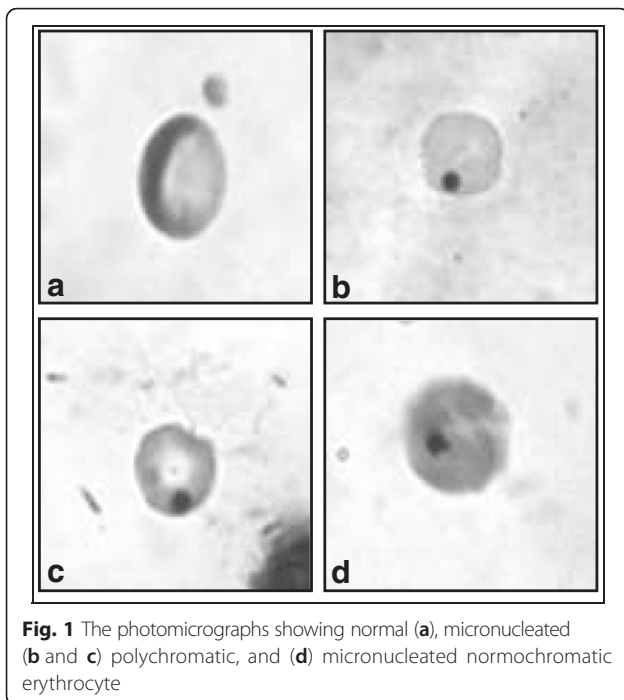

**Fig. 1** The photomicrographs showing normal (a), micronucleated (b and c) polychromatic, and (d) micronucleated normochromic erythrocyte

The treatments differentially affected the PCE/NCE ratios. Statistically significant decrease in PCE/NCE ratio ( $p < 0.05$ ) (Table 1) was observed only in highest combined dose of SA and SG as compared to control. Besides, there was statistically significant decrease in PCE/ NCE ratio between the highest combined dose and their individual counterparts SA  $p < 0.05$  (SA2 v/s SA2 + SG) and SG  $p < 0.01$  (SG v/s SA2 + SG) respectively (Table 1).

#### Sperm head abnormality assay and sperm count

After the exposure period, different types of sperm head morphology namely amorphous, beaked, hook less, pin-headed, double head, banana shaped, giant and dwarf were observed (Fig. 2a). There was a notable dose dependent increase in SHA in all the treated groups as compared to the control (Fig. 2b). Both SA and SG alone

and in combined showed statistically significant impairment of SHA ( $p < 0.001$ ) when compared to the control, suggesting role of the test substances in male germ cell toxicity. Sperms with 'amorphous' head morphology were the most frequently observed while 'giant' shaped sperm head morphology were the least observed. Statistically significant increase in SHA in SA1 + SG group was observed as compared to only SA1 or SG groups. There was no significant difference in SHA in SA2 + SG as compared to only SA2 or SG. A dose dependent decline in the total sperm count was observed in all the treatment groups as compared to the control (Fig. 2c). However, there was no significant difference in the sperm count among the treatment groups themselves.

#### Changes in lipid peroxidation level

There was a gradual increase in the hepatic MDA concentration from control group to the highest combined treated group. SG, SA1 + SG and SA2 + SG showed increased MDA levels which were  $11.97 \pm 1.23$ ,  $12.14 \pm 0.51$  and  $21.55 \pm 2.50$  nmol MDA/g wet tissue respectively as compared to control value of  $2.00 \pm 0.32$  nmol MDA/g wet tissue ( $p < 0.001$ ) (Fig. 3; Table 2). Both the tested doses of SA showed increase in the MDA level as compared to control, but this was not statistically significant. This observation indicates that SG alone and in combination with SA induces more lipid peroxidation in liver than only SA.

Compared to the control group ( $5.42 \pm 0.59$  nmol MDA/g wet tissue) the renal levels of MDA significantly increased in SG ( $p < 0.05$ ) as well as in both the combined treatment groups ( $p < 0.001$ ) (Table 2; Fig. 3). In SG, SA1 + SG and SA2 + SG groups, the MDA level was found to be  $8.99 \pm 0.86$ ,  $11.25 \pm 0.37$  and  $12.93 \pm 0.83$  nmol MDA/g wet tissue respectively. A similar observation like that of liver MDA was observed in the kidney tissue. In the intestinal tissue, MDA level was higher in both the combined groups ( $16.02 \pm 0.36$  and  $16.66 \pm 1.40$  nmol MDA/g wet tissue in SA1 + SG and SA2 + SG, respectively) when compared to the control ( $12.39 \pm$

**Table 1** Frequency of micronucleus (MN) in mice bone marrow PCEs cells and PCE/NCE ratio induced by arsenic and sadagura alone and in combination

Treatment groups	Total PCE /n	% PCE with MN (mean $\pm$ S.E)	Total NCE	PCE/NCE (mean $\pm$ S.E)
CON	12000/6	$0.06 \pm 0.03$	5098	$2.39 \pm 0.13$
SA1	12000/6	$0.23 \pm 0.04^a$	5044	$2.40 \pm 0.11$
SA2	12000/6	$0.43 \pm 0.04^{***}$	5160	$2.34 \pm 0.10^c$
SG	12000/6	$0.22 \pm 0.02^{b*}$	4760	$2.52 \pm 0.06^d$
SA1 + SG	12000/6	$0.33 \pm 0.01^{***}$	5334	$2.26 \pm 0.06$
SA2 + SG	12000/6	$0.45 \pm 0.02^{b***}$	6625	$1.86 \pm 0.13^{cd*}$

Description of treatment groups is given in methodology section. PCE Polychromatic erythrocyte, NCE Normochromic erythrocyte. Statistical analysis: ANOVA. Groups bearing the same superscript are significantly different from each other: a, b =  $p < 0.001$ ; d =  $p < 0.01$ ; c =  $p < 0.05$ . Values are significantly different from control: \* =  $p < 0.05$ ; \*\* =  $p < 0.01$ ; \*\*\* =  $p < 0.001$



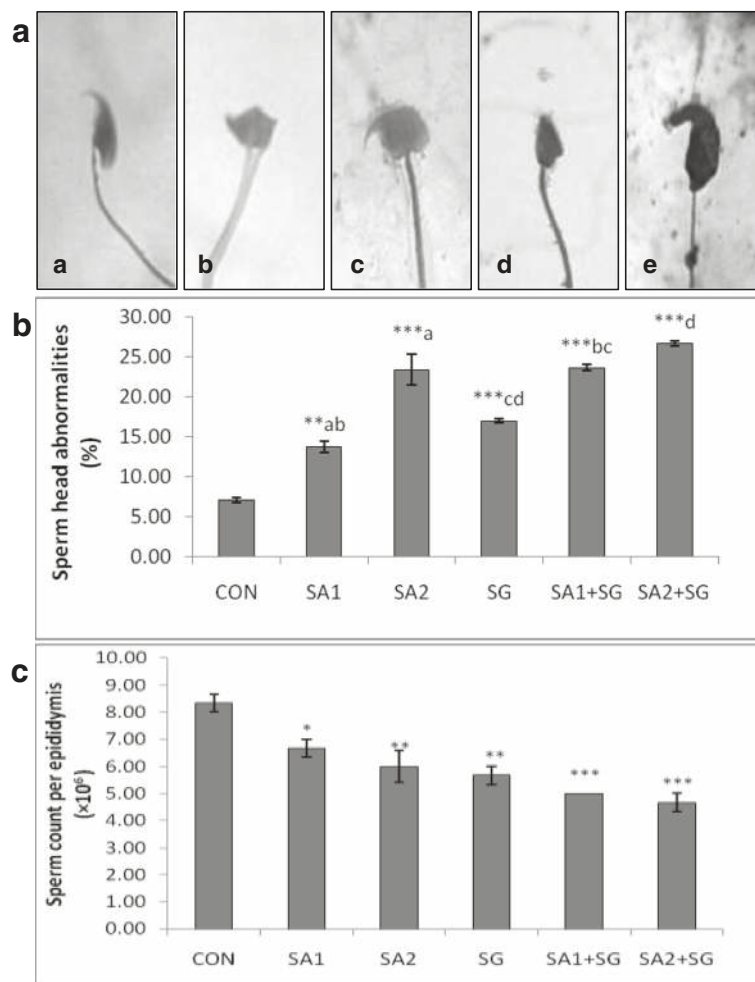

**Fig. 2 a:** Representative photomicrographs showing normal (a), and abnormal (b-e), sperm head morphologies observed, **b:** Histogram showing percentage of sperm head abnormalities and **c:** Histogram showing sperm count per epididymis following treatment in different experimental groups. Values are significantly different from the control group:  $p < 0.05$  (\*);  $p < 0.01$  (\*\*);  $p < 0.001$  (\*\*\*)). Values sharing similar letters are significantly different from each other:  $p < 0.001$  (a, b, d);  $p < 0.01$  (c). Description about the treatment groups is given in the methodology section

1.22); but these were not statistically significant suggesting minimal lipid peroxidation by the test chemicals on the intestinal tissue (Fig. 3).

**Changes in reduced glutathione levels**

When compared with the control ( $4.50 \pm 0.52 \mu\text{mol/g}$  wet tissue), both the combined ( $p < 0.001$ ) as well arsenic treated groups ( $p < 0.01$ ) showed a significant decrease in hepatic GSH levels (Fig. 3). In SA1, SA2, SA1 + SG and SA2 + SG the GSH values were  $2.50 \pm 0.06$ ,  $2.46 \pm 0.16$ ,  $1.61 \pm 0.29$  and  $1.55 \pm 0.21 \mu\text{mol/g}$  wet tissue respectively. Comparative analysis between the groups showed that the GSH content in SG treated group was significantly different from SA2 + SG ( $p < 0.05$ ) (Table 2).

In kidney tissues the highest combined treated group (SA2 + SG) showed a significant decrease ( $p < 0.01$ ) in GSH level as compared to the control group (Fig. 3).

Comparative analysis among the treatment groups showed that SG and SA in higher dose ( $p < 0.05$ ) and SA in lower dose ( $p < 0.01$ ) treated groups were significantly different when compared to higher combined treatment group of SA2 and SG (Table 2). There was a dose dependent decrease in intestinal GSH values from control to the higher combined treatment groups, although this was not statistically significant (Fig. 3). The GSH value in the control group was  $3.71 \pm 0.27 \mu\text{mol/g}$  wet of intestinal tissues.

**Changes in superoxide dismutase activity**

Hepatic SOD activity in both the combined groups were significantly lower ( $p < 0.05$ ) as compared to the control group. SA1, SA2 and SG showed lower SOD activity but were not statistically different from control (Fig. 3). The



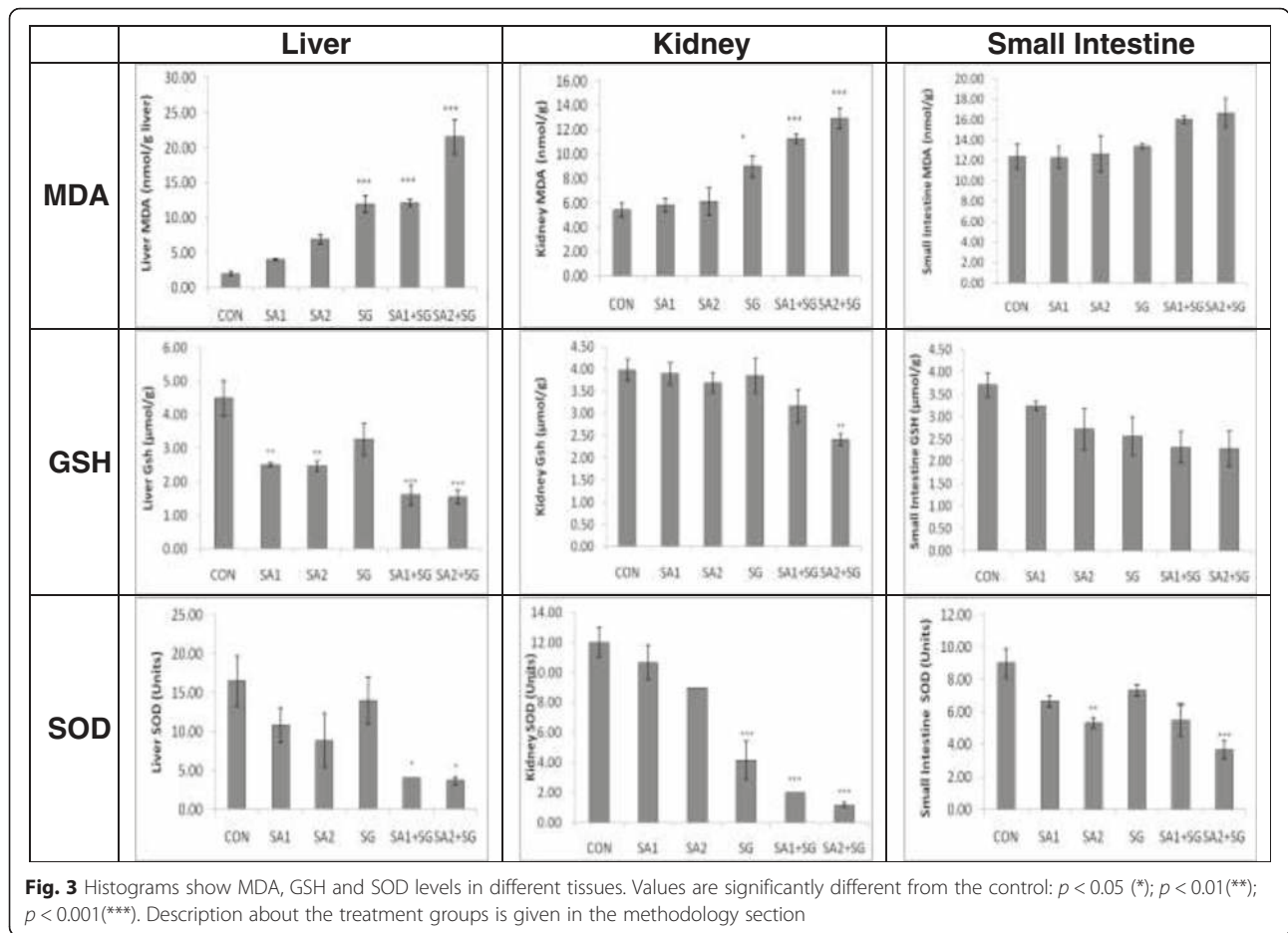

SOD values in control, SA1, SA2, SG, SA1 + SG and SA2 + SG were  $16.50 \pm 3.23$ ,  $10.83 \pm 2.21$ ,  $8.83 \pm 3.46$ ,  $14.00 \pm 3.03$ ,  $4.00 \pm 0.00$  and  $3.67 \pm 0.49$  units respectively. However, this decrease was not statistically significant compared to the control (Table 2).

The kidney tissue of mice treated with only SG and both the combined treatment groups had a significantly lower ( $p < 0.001$ ) SOD activity as compared to the

control group (Fig. 3). Post hoc analysis showed a significant decrease in SOD level in combination treatment groups as compared to their arsenic counterparts ( $p < 0.001$ ) ( Table 2). In intestinal samples, SA2 and SA1 + SG ( $p < 0.01$ ) as well as SA2 + SG ( $p < 0.001$ ) showed a significant lower SOD activity as compared to the control group (Fig. 3). Post hoc and Tukey’s multiple comparison test showed significant difference between SA1

**Table 2** Post hoc analysis showing p value at different treatment groups and tissues with respect to MDA, GSH and SOD levels following 90 days of treatment

	MDA			GSH			SOD		
	Liver	Kidney	Intestine	Liver	Kidney	Intestine	Liver	Kidney	Intestine
SA1 vs SA2	NS	NS	NS	NS	NS	NS	NS	NS	NS
SA1 vs SA1 + SG	$p < 0.001$	$p < 0.001$	NS	NS	NS	NS	NS	$p < 0.001$	$p < 0.05$
SA2 vs SA2 + SG	$p < 0.001$	$p < 0.001$	NS	NS	$p < 0.05$	NS	NS	$p < 0.001$	NS
SG vs SA1 + SG	NS	NS	NS	$p < 0.05$	NS	NS	NS	NS	NS
SG vs SA2 + SG	$p < 0.001$	$p < 0.05$	NS	$p < 0.05$	$p < 0.05$	NS	NS	NS	$p < 0.001$
SA1+ SG vs SA2 + SG	$p < 0.001$	NS	NS	NS	NS	NS	NS	NS	NS

SA1 Sodium arsenite 0.2 mg/kg body weight/day, SA2 Sodium arsenite 2 mg/kg body weight/day, SG *Sadagura* extract 5mg/kg body weight/day, n number of animals, MDA Malonaldehyde, GSH Glutathione, SOD Superoxide dismutase

and SA1 + SG as well as between SG and SA2 + SG ( $p < 0.001$ ) groups (Table 2).

## Discussion

Our study indicates that SA as well as SG has the potential to cause genotoxicity in mouse bone marrow cells. Long-term exposure to SA alone as well as in combination with SG induced significantly higher micronucleus formation as compared to the control. Previous studies have reported the genotoxic potential of arsenite [29, 30]. Hepatic methyl donor status may affect arsenic related genotoxicity [31]. There are reports of chromosomal aberrations and chromosomal rearrangements in bone marrow cells of mice induced by arsenic [32, 33]. However, there is no previous report on SA and SG or any form of smokeless tobacco combined genotoxicity in mice test system. SG is one of the most prevalent smokeless tobacco in Southern Assam and is often chewed with betel quid or areca nut. There are limited literature available on SG and its association with the DNA damage. There are many types of the tobacco-areca nut specific nitrosamines that have been detected in the saliva of chewers [34] and some of these are potent mutagens and carcinogens [35]. Nicotine, which is a major alkaloid present in the tobacco leaves, is a weak clastogen [36].

In our study, a significant increase in SHA and reduction in epididymal sperm count as compared to control group were among the other long-term effects of SA and SG exposure. Sperm head abnormal morphology may arise due to various mechanisms. There may be alteration in testicular DNA [37], chromosomal aberrations which may occur during the packaging of genetic material in the sperm head or due to incidence of point mutation in testicular DNA [38]. Exposure of chemicals could produce hormonal changes causing disturbances in normal spermatogenesis or could cause abnormalities in the seminal fluid leading to structural or functional impairment of the sperms. [39] Long-term SA treatment leads to decrease in absolute and relative testicular weight and decrease in the activity of 17  $\beta$ -HSD along with increase in LDH,  $\gamma$ GT activity [40]. Studies have shown that long-term exposure to sodium meta-arsenite leads to reduction in seminiferous tubular diameter and various gametogenic cell populations as well increase in leydig cell atrophy [41].

Our study indicates that long-term exposure to SA and SG for 90 days in mice leads to a substantial increase in oxidative stress in liver, kidney and intestine. Figure 3 shows the variations in the different oxidative stress parameters in different tissues studied. Liver is the primary detoxifying organ of the body. Long-term exposure to arsenic may lead to severe fibrosis in the liver cells. Histological studies have shown various alterations like inflammatory cell infiltration, hepatocyte

vacuolization and parenchyma disorganization in the liver, and tubular epithelium vacuolation and interstitial blood in the kidneys of arsenic treated mice and subsequent reversal of the toxicity and signs of protection by administration of antioxidants [42]. Chronic administration of arsenic has been variously reported to induce lipid peroxidation and inhibition of superoxide dismutase in different tissues in mice. Epithelial cells of the jejunum and the colon in mice are highly dependent on GSH, and GSH deficiency leads to marked cellular degeneration [43].

## Conclusion

The present findings suggest that induction of MN in the bone marrow cells and impairment of the sperm head morphology could possibly involve a common mechanism in the form of oxidative stress induced by SA and SG. Arsenic and SG have the potential to cross the testis-blood barrier and cause male germ cell toxicity. There was a progressive increase in MDA level and decline in the GSH and SOD levels in all the three tissue tested as compared to the control group. This indicates that ROS generation possibly plays a role in SA and tobacco mediated genotoxicity and male germ cell toxicity. However, in the combined treatment of SA and SG the lack of additive effects on micronucleated PCEs, SHA and total sperm count suggest that people consuming smokeless tobacco and residing in arsenic contaminated areas may not be at additional risk of genotoxicity and decline in sperm count apart from the risks arising out of the individual components separately. However, as they can individually induce MN and SHA and lower sperm count, consumption of SG should be avoided at all cost and arsenic mitigation strategy should be initiated in the affected areas.

## Competing interests

The authors declare that they have no competing interests.

## Authors' contribution

SG and SD jointly conceived and designed the experiments and wrote the paper. SD completed all the experiments. PU helped in designing the experiments and contributed in drafting the manuscript. All authors read and approved the final manuscript.

## Acknowledgements

The authors are thankful to UGC for Research fellowship to SD, DST-FIST for infrastructure facilities and Department of Life Science and Bioinformatics, Assam University, Silchar for laboratory support.

Received: 1 May 2015 Accepted: 14 January 2016

Published online: 19 February 2016

## References

- Smith AH, Lingas EO, Rahman M. Contamination of drinking-water by arsenic in Bangladesh: a public health emergency. *Bull World Health Organ.* 2000;78:1093–103.
- Kinniburgh DG, Smedley PL. Arsenic contamination of groundwater in Bangladesh. In: BGS Technical Report WC/00/19. 1st ed. Keyworth: British Geological Survey; 2001. <https://www.bgs.ac.uk/downloads/start.cfm?id=2221>. Accessed 01 Jan 2014.

3. International Agency for Research on Cancer. IARC monographs on the evaluation of the carcinogenic risk of chemicals to humans. In: Some metals and metallic compounds. 1980. <http://monographs.iarc.fr/ENG/Monographs/vol1-42/mono23.pdf>. Accessed 01 Jan 2014.
4. National Research Council (US). Subcommittee to Update the 1999 Arsenic in Drinking Water Report. Arsenic in Drinking Water: 2001 Update. Washington (DC): National Academies Press (US); 2001.
5. Milton AH, Hasan Z, Rahman A, Rahman M. Chronic arsenic poisoning and respiratory effects in Bangladesh. *J Occup Health*. 2001;43:136–40.
6. Mazumder DN, Haque R, Ghosh N, De BK, Santra A, Chakraborti D, et al. Arsenic in drinking water and the prevalence of respiratory effects in West Bengal, India. *Int J Epidemiol*. 2000;29:1047–52.
7. Stevens JJ, Graham B, Walker AM, Tchounwou PB, Rogers C. The effects of arsenic trioxide on DNA synthesis and genotoxicity in human colon cancer cells. *Int J Environ Res Public Health*. 2010;7:2018–32.
8. Lindberg AL, Sohnel N, Rahman M, Persson LA, Vahter M. Impact of smoking and chewing tobacco on arsenic-induced skin lesions. *Environ Health Perspect*. 2010;118:533–8.
9. Xu W, Bao H, Liu F, Liu L, Zhu YG, She J, et al. Environmental exposure to arsenic may reduce human semen quality: associations derived from a Chinese cross-sectional study. *Environ Health*. 2012; doi:10.1186/1476-069X-11-46
10. Escobar J, Varela-Nallar L, Coddou C, Nelson P, Maisey K, Valdes D, et al. Oxidative Damage in Lymphocytes of Copper Smelter Workers Correlated to Higher Levels of Excreted Arsenic. *Med Inflammation*. 2010; doi: 10.1155/2010/403830.
11. Singh AK. Arsenic contamination in groundwater of Northeastern India. In: Proceedings of 11<sup>th</sup> National Symposium on Hydrology with Focal Theme on Water Quality. Roorkee: National Institute of Hydrology; 2004. <http://users.physics.harvard.edu/~wilson/arsenic/references/singh.pdf>. Accessed 15 Jan 2014.
12. Thambidurai P, Chandrashekar AK, Chandrasekhar D. Geochemical signature of arsenic-contaminated groundwater in Barak Valley (Assam) and surrounding areas, northeastern India. *Proc Earth Planet Sci*. 2013; doi: 10.1016/j.proeps.2013.03.086
13. Kausar A, Giri S, Mazumdar M, Giri A, Roy P, Dhar P. Micronucleus and other abnormalities among betel quid chewers with or without sadagura, a unique smokeless tobacco preparation, in a population from North- East India. *Mutat Res*. 2009;677:72–5.
14. Gupta PC, Subramoney S. Smokeless Tobacco Use and Risk of Stillbirth A Cohort Study in Mumbai, India. *Epidemiology*. 2006;17:47–51.
15. Phukan RK, Ali MS, Chetia CK, Mahanta J. Betel nut and tobacco chewing; potential risk factors of cancer of oesophagus in Assam, India. *Br J Cancer*. 2001;85:661–7.
16. Mazumdar M, Giri S, Giri A. Role of quercetin on mitomycin C induced genotoxicity: Analysis of micronucleus and chromosome aberrations in vivo. *Mutat Res*. 2011;721:147–52.
17. Singh S, Giri A, Giri S. The antimalarial agent artesunate causes sperm DNA damage and hepatic antioxidant defense in mice. *Mutat Res*. 2015;777:1–6.
18. Giri S, Giri A, Sharma GD, Prasad SB. Mutagenic effects of carbosulfan, acarbamate pesticide. *Mutat Res*. 2002;519:75–82.
19. Giri S, Prasad SB, Giri A, Sharma GD. Genotoxic effects of malathion:an organophosphorus insecticide, using three mammalian bioassays in vivo. *Mutat Res*. 2002;514:223–31.
20. Joshi SC, Mathur R, Gajraj A, Sharma T. Influence of methyl parathion on reproductive parameters in male rats. *Environ Toxicol Pharmacol*. 2003;14:91–8.
21. Donohue JM, Abernathy CO. Exposure to inorganic arsenic from fish and shellfish. In: Chappell WR, Abernathy CO and Calderon RL (eds). Arsenic exposure and health effects. Chapman & Hall, London. 1999; pp 89-98
22. Reagan-Shaw S, Nihal M, Ahmad N. Dose translation from animal to human studies revisited. *FASEB J*. 2008;22:659–61.
23. Jeng JH, Kuo ML, Hahn LJ, Kuo MYP. Genotoxic and Non-genotoxic Effects of Betel Quid Ingredients on Oral Mucosal Fibroblasts in vitro. *J Dent Res*. 1994; doi: 10.1177/00220345940730050501.
24. Schmid W. The micronucleus test for cytogenetic analysis. In: Hollaender A, editor. Chemical mutagens: Principles and methods for their detection, vol. 4. New York: Plenum Press; 1976. p. 31–53.
25. Wyrobek AJ, Bruce WR. Induction of sperm shape abnormalities in mice and humans. In: Hollaender A, editor. Chemical Mutagens: Principles and Methods for Their Detection. New York: Plenum Press; 1978. p. 257–85.
26. Rehman SU. Lead induced regional lipid peroxidation in brain. *Toxicol Lett*. 1984;21:333–7.
27. Sedlak J, Lindsay RH. Estimation of total protein-bound and non-protein sulfhydryl groups in tissues with Ellman's reagent. *Anal Biochem*. 1968;24:192–205.
28. Marklund S, Marklund G. Involvement of the superoxide anion radical in the autoxidation of pyrogallol and a convenient assay for superoxide dismutase. *Eur J Biochem*. 1974;47:469–74.
29. Deknuddt GH, Leonard A, Arany J, Du Boisson GJ, Delavignette E. *In vivo* studies in male mice on the mutagenic effects of inorganic arsenic. *Mutagenesis*. 1986;1:33–4.
30. Tinwell H, Stephens SC, Ashby J. Arsenite as the probable active species in the human carcinogenicity of arsenic: mouse micronucleus assays on Na and K arsenite, orpiment, and Fowler's solution. *Environ Health Perspect*. 1991;95:205–10.
31. Tice RR, Yager JW, Andrews P, Crecelius E. Effect of hepatic methyl donor status on urinary excretion and DNA damage in B6C3F1 mice treated with sodium arsenite. *Mutat Res*. 1997;386:315–34.
32. Das T, RoyChoudhury A, Sharma A, Talukder G. Modification of clastogenicity of three known clastogens by garlic extract in mice *in vivo*. *Environ Mol Mutagen*. 1993;21:383–8.
33. RoyChoudhury A, Das T, Sharma A, Talukder G. Dietary garlic extract in modifying clastogenic effects of inorganic arsenic in mice: two-generation studies. *Mutat Res*. 1996;359:165–70.
34. Wenke G, Brunneman KD, Hoffmann D, Bhide SV. A study of betel quid carcinogenesis. IV. Analysis of the saliva of betel chewers: a preliminary report. *J Cancer Res Clin Oncol*. 1984;108:110–3.
35. International Agency for Research on Cancer. IARC Monographs on the Evaluation of the Carcinogenic Risk of Chemicals to Humans: in: Tobacco habits other than smoking; Betel-quid and Areca-nut Chewing; and Some Related Nitrosamines. 1985. <http://monographs.iarc.fr/ENG/Monographs/vol1-42/mono37.pdf> Accessed 01 Jan 2014.
36. Riebe M, Westphal K. Studies on the induction of sister chromatid exchanges in Chinese hamster ovary cells by various tobacco alkaloids. *Mutat Res*. 1983;124:281–6.
37. Topham JC. Chemically induced transmissible abnormalities in sperm head shape. *Mutat Res*. 1980;70:109–14.
38. Bruce WR, Heddle JA. The mutagenic activity of 61 agents as determined by the micronucleus, Salmonella and sperm abnormality assays. *Canada J Genetic Cytol*. 1979;21:319–34.
39. Odeigah PGC. Sperm-head abnormalities and dominant lethal effects of formaldehyde in albino rats. *Mutat Res*. 1997;389:141–8.
40. Pant N, Murthy RC, Srivastava SP. Male reproductive toxicity of sodium arsenite in mice. *Hum Exp Toxicol*. 2004;23:399–403.
41. Sanghamitra S, Hazra J, Upadhyay SN, Singh RK, Amal RC. Arsenic induced toxicity on testicular tissue of mice. *Ind J Physiol Pharmacol*. 2008;52:84–90.
42. Pires Das Neves RN, Carvalho F, Carvalho M, Fernandes E, Soares E, De Lourdes Bastos M, et al. Protective Activity of Hesperidin and Lipoic Acid Against Sodium Arsenite Acute Toxicity in Mice. *Toxicol Pathol*. 2004;32:527–35.
43. Martensson J, Jaint A, Meister A. Glutathione is required for intestinal function. *Proc Natl Acad Sci U S A*. 1990;87:1715–9.

Submit your next manuscript to BioMed Central and we will help you at every step:

- We accept pre-submission inquiries
- Our selector tool helps you to find the most relevant journal
- We provide round the clock customer support
- Convenient online submission
- Thorough peer review
- Inclusion in PubMed and all major indexing services
- Maximum visibility for your research

Submit your manuscript at  
[www.biomedcentral.com/submit](http://www.biomedcentral.com/submit)

