# REVIEW

# **Open Access**

# Check for updates

# Autopsy findings in COVID-19 infection-related death: a systematic review

Nik Muhammad Faiz Bin Nik Sofizan<sup>1</sup>, Ahmad Faiz Bin Abd Rahman<sup>1</sup>, Lai Poh Soon<sup>2</sup>, Chng Kay Ly<sup>3\*</sup> and Nor Zamzila Bt. Abdullah<sup>1,4</sup>

# Abstract

**Introduction:** Coronavirus-19 disease (COVID-19) has been declared as pandemic by the World Health Organization (WHO) in March 2020. As of 28 November 2021, there were more than 260 million cases and nearly 5.2 million deaths caused by COVID-19. The most affected system by COVID-19 infection was the respiratory system although several other studies suggested multi-organ involvement with pathophysiology that was not clearly understood. Autopsy findings were beneficial to researchers to determine the mechanism behind these organ failures. The objective of this review was to summarize the autopsy findings related to COVID-19 death.

**Method:** Online literature search was conducted via online databases such as Scopus, PubMed and Google Scholar. The keywords inputted during the search were "post-mortem", "autopsy" and "COVID-19" in title, abstract and keywords. The inclusion criteria were the topic related with the title of this review, published in 2020–2021, have full text available and in English language. Any articles that were not related, duplicated studies, review articles including systematic review and meta-analysis and in other languages were excluded.

**Results:** A total of 20 articles were included in this review. The articles reviewed were mostly case reports and case series while others were case-control and cohort study ranging from one to 348 cases. Majority were originated from the United States of America (USA).

**Conclusion:** The most frequent system described in autopsy findings in COVID-19 death was the respiratory system, with the most common histological finding of diffuse alveolar damage (DAD). Majority of the findings of other organs were related to chronic diseases.

Keywords: Post-mortem, Autopsy, COVID-19, Death

# Background

In early 2020, the world has been widely affected with newly found and highly infectious COVID-19. World Health Organization (WHO) has declared this infection as pandemic in March 2020.(World Health Organization (WHO) n.d.-a) The number of cases worldwide has been in ups-and-downs trend as the advancement of medical technology such as the production of COVID-19 vaccines

\*Correspondence: chngkayly@gmail.com

Full list of author information is available at the end of the article

and the newly discovered variants of COVID-19. Despite the procurement of vaccines around the world, WHO advised all the citizens to practice usage of face masks, hand hygiene and physical distancing as these were part of the strategy to curb COVID-19 infection. As of the end of November 2021, there were more than 260 million cases and approximately 5.2 million deaths have been reported globally.(World Health Organization (WHO) n.d.-b)

It has been clear that the most affected system by COVID-19 is the respiratory system although there were several studies that suggested multiple system involvement. COVID-19 infection could also lead to acute



© The Author(s) 2022. **Open Access** This article is licensed under a Creative Commons Attribution 4.0 International License, which permits use, sharing, adaptation, distribution and reproduction in any medium or format, as long as you give appropriate credit to the original author(s) and the source, provide a link to the Creative Commons licence, and indicate if changes were made. The images or other third party material in this article are included in the article's Creative Commons licence, unless indicated otherwise in a credit line to the material. If material is not included in the article's Creative Commons licence and your intended use is not permitted by statutory regulation or exceeds the permitted use, you will need to obtain permission directly from the copyright holder. To view a copy of this licence, visit http://creativecommons.org/licenses/by/4.0/.

<sup>&</sup>lt;sup>3</sup> Forensic Unit, Pathology Department, Sultan Ahmad Shah Medical Centre @International Islamic University Malaysia, 25200 Jalan Sultan Haji Ahmad, Kuala Lumpur, Pahang, Malaysia

kidney injury, acute liver injury, cardiovascular diseases and haematological abnormalities. On top of that, people with comorbidities such as cardiovascular diseases, hypertension, obesity and others were at a higher risk for multiple system involvement.(Mokhtari et al. 2020; Zaim et al. 2020) However, the pathophysiology behind these organ failures was not well understood. Autopsy investigations of COVID-19 deaths were important to determine the cause of multi-organ failures which will subsequently help in proper management strategy for COVID-19 infection.

Thus, the aim for this article review was to collect and summarize the findings of autopsy of COVID-19 related deaths.

# **Main text**

The articles included must be related with the topic of this review, in English language, have full-text availability and be published from the year 2020 to 2021 which corresponds with the period of COVID-19 infection. Any articles that were not related with the topic, duplicated studies, review articles including systematic review and meta-analysis and in any other languages were excluded from the review. Duplicated studies were determined by comparing the title of the articles and the authors' names.

Literature search strategy was conducted on 15th November 2021 via online electronic databases such as Scopus, PubMed and Google Scholar. The keyword inputted for filtering during the search were "postmortem", "autopsy" and "COVID-19" in title, abstract and keywords. The data items from the articles were extracted into a spreadsheet consisting of the title of publication, authors and year of publication, the location of study, study design, number of cases, and key findings.

The titles of the studies were screened and the abstracts were analysed related to the title of this review. Full text was then obtained and studies that fulfilled the inclusion and exclusion criteria were included in the review. The bibliographic references of selected papers were examined to ensure the relevance of those studies. Figure 1 has visualized the flowchart of the reviewing process.

From 3086 articles searched in the above-mentioned databases, 45 full texts were selected after assessment. The bibliography of the selected papers was examined and cross-referenced for further relevant literature. The articles were selected, data were collected and the details were assessed independently by two reviewers so as to mitigate the study risk of bias assessment. These researchers, with medical background, examined the articles and conducted certainty assessment pertaining to the autopsy findings in COVID-19 death. No unpublished and grey literatures were selected. From this approach, a number of 20 relevant papers were included

in this review. The rationale of the synthesis methods was monitored by the scientist with systematic review background to ensure the visualisation of the data and tabulation of the data were in a presentable manner. Table 1 was a summary of the systematic review of autopsy findings in COVID-19 death.

This systematic review has been registered with the National Medical Research Register (NMRR) under the research ID RSCH-ID-22-00025-0IP and the ethical clearance was obtained from the medical research and ethics committee (MREC) with reference to NMRR ID-22-00184-DD8. This systematic review only involved a literature search from the website and did not involve any human subjects or any direct intervention on human subjects. The authors declared that there was no competing interest and no financial support throughout the review process.

## Results

In general, most of the publications were case reports and case series with two case-control study and 1 cohort study. Majority of the articles were published in the year 2020. As for the country of origin, 8 articles originated from the USA, followed by two from Italy, two from Germany and one each from Switzerland, China, Romania, Turkey, Brazil, Zambia, Ghana and France. The lowest number of cases being examined and reported was one whilst the highest was 348 cases. The age of the reported cases varied with the majority of the deceased being elderly. Almost all studies described the majority of the cases have known pre-existing comorbidities with cardiovascular disease and hypertension being the frequently stated risk factors.

## **Respiratory system**

Almost all studies reported on the autopsy pulmonary findings in COVID-19 death except for one article reported by Santoriello et al. (2020) that focused on kidney pathology in COVID-19 deaths. Heavy, firm and edematous lungs have been mostly described in (Roden et al. 2021; Konopka et al. 2020; Falasca et al. 2020; Barton et al. 2020; Keresztesi et al. 2020; Attoh et al. 2020) There was patchy to diffuse consolidation in the lungs as mentioned by (Fig. 2).(Roden et al. 2021; Keresztesi et al. 2020; Menter et al. 2020; Arslan et al. 2021)

There were also changes in colour and pattern of the lungs in COVID-19 patients. Edler et al. (2020) described a mosaic-like pattern of pale and dark purple lung sections with prominent capillary drawings. Other than that, Barton et al. (2020) reported a mottled red appearance of the lungs from one of the cases they examined. There was pleural effusion noted in the studies of (Roden et al. 2021; Falasca et al. 2020)



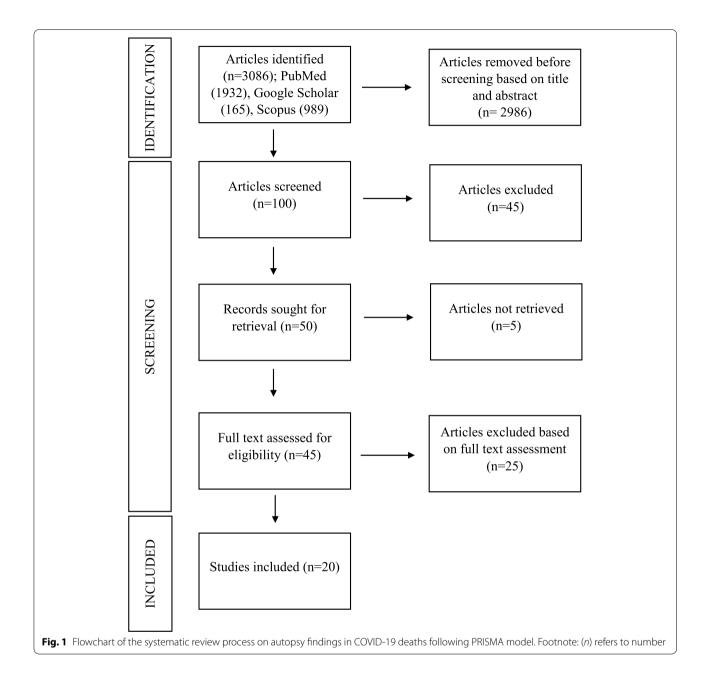

Almost all studies except the study by Santoriello et al. (2020) reported on the histological features of lungs in COVID-19 cases. The most reported finding in all those studies is the features of diffuse alveolar damage (DAD) in the lung histology. Proliferative to exudative diffuse alveolar damage characterized with hyaline membrane deposition, alveolar necrosis, type II pneumocytes hyperplasia and the presence of lymphocytes, macrophages, multinucleated giant cells were considered as distinctive features of COVID-19 infection. Bloom et al. (2020) described the findings as multifocal to diffuse alveolar

necrosis and bronchiolar respiratory epithelial necrosis. On the other hand, Edler et al. (2020) reported a diffuse alveolar damage with an accumulation of activated type II pneumocytes, fibroblasts, protein-rich exudate and hyaline membranes. A prominent capillary congestion with hyaline membrane formation, reactive pneumocytes changes and the presence of syncytial cells were the most prominent findings in the study of Menter et al. (2020) (Fig. 3).

There were several studies that described microscopic thrombi formation in the lung histology. Eight out of ten

Table 1 Summary of systematic	Table 1         Summary of systematic review of autopsy findings in COVID-19 deaths	/ID-19 deaths			
Article title	Authors and year of publication Country of origin	Country of origin	Study design	Number of cases	Summary of findings
A post-mortem examination of COVID-19 pulmonary pathology in 9 cases	Bloom et al. (2020)	ASU	Case-control study	9 cases 5 case study patients with severe COVID-19 COVID-19 COVID-19	<ul> <li>Case study: Microscopic findings on respiratory system include - <ol> <li>Multifocal to diffuse alveolar necrosis and bronchiolar respiratory epithelial necrosis.</li> <li>Interstitial mononuclear inflammatory infiltrates, mainly lymphocytes, in a multifocal pattern.</li> <li>Byrevisualar and peribronchiolar lymphocytes, in marked congestion.</li> <li>Scattered fibroplasia in the severe cases, extending into alveolar spaces and thickening the alveolar spaces and thickening the alveolar septum.</li> <li>Mild hyaline membrane formation and slight microthrombi formations in small pulmonary vasculature found in one case.</li> </ol></li></ul>
Post-mortem examination of COVID- 19 patients reveals diffuse alveolar damage with severe capillary con- gestion and variegated findings in lungs and other organs suggesting vascular dysfunction	Menter et al. (2020)	Switzerland	Autopsy cohort study	21 cases with comorbidity Hospitalized: median of 7.15 days and mean of 5.7 days	Respiratory system: Lungs heterogeneous, ranging from patchy to diffuse areas of consolidation to severe and extensive suppurative bronchopneumonic infiltrate. Mostly present with exudative diffuse alveolar damage (DAD) and 38% with proliferative DAD. Cardiovascular system: Myocardial hypertrophy and atherosclerosis at a oarta. Remal system: signs of shock and acute tubular injury. Other systems: Penihilar and peritra-cheal lymph nodes congested with increased number of plasmablasts.
Pulmonary and systemic involve- ment in COVID-19 patients assessed with ultrasound-guided minimally invasive autopsy	Duarte-Neto et al. (2020)	Sao Paulo, Brazil	Case series study	10 cases	Respiratory system: Exudative- proliferative DAD, fibrinous thrombi in alveolar arterioles and secondary suppurative preumonia with CD20 positive B cell markers present while positive B cell markers present in longer hospitalized patients. Other findings: 1) Related to chronic diseases 2) Finding related to shock 3) Finding unascertained etiologies

Table 1 (continued)					
Article title	Authors and year of publication	publication Country of origin	Study design	Number of cases	Summary of findings
The spectrum of histopathologic findings in lungs of patients with fatal COVID-19 infection	Roden et al. (2021)	Rochester, USA	Case study	8 cases with comorbidity: cardio- vascular disease and dementia	<b>Respiratory system</b> : Lung heavier than normal, patchy consolidation, majority serous pleural effusion, one gross thromboemboli at distal pulmonary at tery, chronic inflammation mostly at bronchi and bronchioles, majority present with DAD (acute/organizing), bronchopneumonia and thromboemboli. CT scan showed extensive mixed ground glass opacities, X-ray showed patchy opacities peripheral and basilar.
Post-mortem lung findings in a patient with asthma and COVID-19	(Konopka et al. 2020)	Michigan, USA	Case report	1 case (COVID-19 symptoms)	Respiratory system: Heavy edema- tous lungs with microscopic features of DAD and asthma correlates with history.
Post-mortem findings in Italian patients with COVID-19: a descriptive full autopsy study of cases with and without comorbidities	Falasca et al. (2020)	Rome, Italy	Case report	22 cases	Respiratory system: Lungs were heavy, edematous, some have pleural effusion, presence of DAD, cytopathic virus induced changes, thrombi, inflammatory cells inflitrate. Cardiovascular system: Hyper- trophied heart in all patients with comorbidities and some without, active inflammation (myocarditis and pericariditis). Renal system: Interstitial fibrosis and swollen endothelial cells in patients without comorbidities. Hepatobiliary system: Sinusoidal congestion & extravasation of red blood cells to space of Disse, micro- vacuolar and macrovacuolar steatosis. Other systems: Lymphoid hypoplasia in patients without comorbidities. Microscopically showed replacement of red haematopoietic bone marrow with yellow adipocyte-rich marrow in group 1 patients.

Article title	Authors and year of publication	Country of origin	Study design	Number of cases	Summary of findings
Dying with SARS-CoV-2 infec- tion—an autopsy study of the first consecutive 80 cases in Hamburg, Germany	Edler et al. (2020)	Hamburg, Germany	Case-control study	80 cases 46 males, 34 females 38% overweight or obese Comorbidity: 85% cardio-vascular dis- ease, 55% lung diseases, 31% diabetes mellitus and 16% carcinomas/haema- tological diseases tological diseases	<b>Cause of Death (COD)</b> : 57 cases (71%) had pneumonia, with or without evidence of sepsis. Out of ten cases (25%) present with pneumo- nia, seven cases present with fatal fulminant pulmonary artery embolism while one case each with a cortic valve endocarditis, septic encephalopathy, and hepatorenal failure secondary to liver cirrhosis were contributory COD. Total of seven cases (10%) were considered with a competing COD in addition to COVID-19 e.g. aspiration pneurmonia, pronounced emphysema without evidence of pneurmonia or acute bronchitis. <b>Respiratory system</b> : Lung findings include- 1) Broad spectrum of macroscopic changes, often overlaid by chronic diseases such as chronic bronchitis and emphysema. 2) A mosaic-like pattern of pale fields and slightly protruding dark purple sections with accore stages, for y tract infection with abscessed bronchopneumonia. 3) Microscopically, DAD with activated bronchopneumonia. 4) Giant cells and negakaryocytes appeared. The small pulmonary arteries often showed a pronounced infitrate of lymphocytes and blasma cells, whereby the endothelia were not reactively altered in the sense of vascultis.

Table 1 (continued)

Article title     Authors and year of p       Post-mortem examination of patients with COVID-19     Schaller et al. (2020)       Pathological study of the COVID-19     Tian et al. (2020)       Pathological study of the COVID-19     Tian et al. (2020)       COVID-19 Autopsies, Oklahoma, USA     (Barton et al. 2020)		L		
	of publication Country of origin	n Study design	Number of cases	Summary of findings
Pathological study of the COVID-19 Tian et al. (2020) through post-mortem core biopsies COVID-19 Autopsies, Oklahoma, USA (Barton et al. 2020)	Augsburg, Germany	iny Case report	12 cases Comorbidity: Median 4	Respiratory system: Microscopically, DAD present at various stages. Cardiovascular and hepatobiliary system: Microscopically, lymphocytic infiltration was seen at myocardium, epicardium and periportal liver.
COVID-19 Autopsies, Oklahoma, USA (Barton et al. 2020)	Wuhan, China	Case report	4 cases	Respiratory system: Radiographic findings include bilateral pneumonia with ground glass opacities with/ without consolidations. Microscopic findings include features of DAD in all cases with different stages.
	Oklahoma, USA	Case report	2 cases	<b>Case 1</b> : 77 years old male presented with underlying hypertension, deep vein thrombosis, splenectomy, osteo- arthritis post total knee arthroplasty, and pancreatitis. <b>COD</b> : COVID-19 and coronary artery disease. <b>Respiratory system</b> : Radiologically, bilateral Jungs heavy and edematuus parenchyma. Microscopically, DAD in acute stage, chronic inflammation in bronchi and bronchioles and mucosal edema. <b>Ease</b> 2: 42 years old male presented with mucular dystrophy. <b>COD</b> : Com- plications of hepatic cirrhosis. <b>Respiratory system</b> : Radiologically, bilateral ground glass opacities with consolidations. Grossly, bilateral lungs heavy, red mottled appearance. Microscopically, acute broncho- pneumonia with rare, aspirated food particles and no DAD was seen. <b>Other systems</b> : Liver cirrhosis with gynecomastia and testicular atrophy were seen.
Histopathology and ultrastructural Bradley et al. (2020) findings of fatal COVID-19 infections in Washington State: a case series	Washington, USA	Case series	14 cases with comorbidity: hyperten- sion, chronic kidney disease, obstruc- tive sleep apnea, obesity and diabetes	Respiratory system: Microscopically, DAD presented in acute/organizing phases, and chronic interstitial inflam- mation. Other organs pre- sented with comorbidities changes.

(2022) 12:22

0
ă
Ť
5
<b>`</b> =
+
_
0
õ
9
~
Ð
Ð

Table 1 (continued)					
Article title	Authors and year of publication Country of origin	Country of origin	Study design	Number of cases	Summary of findings
Post-mortem examination of hospital inpatient COVID-19 deaths in Lusaka, Zambia - a descriptive whole-body autopsy series	Himwaze et al. (2021)	Lusaka, Zambia	Case study	29 cases with comorbidity: HIV infection (28%), hypertension (20%), tuberculosis (10%) and diabetes (10%)	Commonest COD were pulmonary thromboembolism (45%), DAD (31%), and COVID-19 pneumonia (25%). Representative samples were obtained from the various organs (brain, lungs, heart, liver, spleen and kidneys).
COVID-19 autopsies of Istanbul	Arslan et al. (2021)	Istanbul, Turkey	Case study	348 cases	Respiratory system: Lung findings include- 1) Sticky gelatinous fluid in cavities, firm and swollen lungs with varying degrees of consolidation were most commonly seen. 2) Microscopically, DAD, type-II pneu- mocyte hyperplasia, hyaline mem- prane formation, fibrinous exudate, and fibrinous plaques in the alveoli were the most common findings. 3) Lungs were swollen and tight filled the chest cavity in all cases. 4) Patchy or diffuse interstitial lympho- cytic infiltration of viral pneumonia and features of DAD in various stages.

Article title	Authors and year of publication	Country of origin	Study design	Number of cases	Summary of findings
Post-mortem kidney pathology find- ings in patients with COVID-19	- Santoriello et al. (2020)	New York, USA	Cohort study	4.2 cases 69% males 31% females Comorbidity: 73% hypertension, 57% hispanic	Renal system: Kidney findings include- 1) Acute kidney injury (AKI) developed in 31 of 33 patients (94%), including six with AKI stage 1, nine with stage 2, and 16 with AKI was acute tubular injury. 3) Focal kidney fibrin thrombi in six of 42 (14%) autopsies. A single Black patient had collapsing focal segmen- tal glomerulosclerosis (FSGS). 4) Urine dipstick assessment of proteinuria was positive in 23 of 29 subjects (79%) but yielded a urine proteinuria was present in 19 of 29 individuals, all of whom had indwell- ing urinary catheters at the time of collection. 6) Hypophosphateemia (17%), hypokalaemia (6%) were indicators of possible proximal tubular injury.
Post-mortem diagnosis and autopsy findings in SARS-CoV-2 infection: forensic case series	Keresztesi et al. (2020)	Slobozia, Romania	Autopsy case study	15 cases 11 males, 4 females Comorbidity: hypertension, coronary artery disease, and history of stroke	Respiratory system: Macroscopically, lungs were congested, firm, heavy lungs with areas of oedematous tis- sue and patchy involvement, as well as areas of diffuse consolidation. In most cases, the superior airways were mucus free. Microscopically, four cases with bronchopneurmonia evidence of DAD with evudative lesions associ- ated with hyaline membranes and oedema. Renal system: Kichey injury with acute epithelial tubular necrosis were seen.

(continued)	
-	
Ð	
q	
ש	

Table 1 (continued)					
Article title	Authors and year of publication Country of origin	Country of origin	Study design	Number of cases	Summary of findings
Autopsy findings in 32 patients with COVID-19: a single-institution experience	Elsoukkary et al. (2021)	New York, USA	Case study	32 cases	<ul> <li>Main findings: Total of 27 (84%) patients had macroscopic and/or microscopic thrombi at auropsy.</li> <li>Respiratory system: Macroscopic pulmonary thrombi were detected in 11 (34%) cases. Most patients (<i>n</i> = 24, 75%) had both exudative and proliferative DAD. Three (9%) patients each showed only acute/exudative DAD. Total of 16 (50%) showed the presence of alveolar neutrophils and 14 (44%) showed evidence of organizing pneumonia. All cases had some degree of type II pneumocyte hyperplasia with reactive atypia and bronchilal squamous metaplasia.</li> <li>Cardiovascular system: Small intramyocardial vessels contained microthrombi in 6 (19%) and contained fibrin, platelets, or a mixture of both. One case showed acute myocardial reactive and the prostic evenous plexus, trachea, lymph nodes, and kidney. Several organ showed concurrent parenchymal infarction.</li> </ul>
Pulmonary post-mortem findings in a large series of COVID-19 cases from Northern Italy	Carsana et al. (2020)	Milan, Italy	Case study	38 cases with comorbidity: 18 hypertension, 11 cardio-vascular dis- orders, 9 diabetes, 4 malignancy, 3 mild chronic obstructive pulmonary disorders	Respiratory system: Lung findings include- 1) Exudative and proliferative phases of DAD were found. 2) Capillary congestion, necrosis of pneumocytes, hyaline membrane, interstitial oedema, pneumocyte hyperplasia and reactive atypia with platelet-fibrin thrombi were present. 3) Inflammatory infiltrate was com- posed by macrophages in alveolar lumens and lymphocytes mainly in the interstice. 4) Electron microscopy revealed viral particles in the cytoplasm of pneu- mocytes.

Table 1 (continued)         Article title	Authors and year of publication	Country of origin	Study design	Number of cases	Summary of findings
A series of COVID-19 autopsies with clinical and pathologic comparisons to both seasonal and pandemic influenza	McMullen et al. (2021)	Chicago, USA	Comparative case series	28 cases (16 COVID-19 cases, 6 fatal seasonal influenza, 6 fatal pandemic influenza)	<b>COVID-19 case findings:</b> <b>Respiratory system</b> : Consolidation (diffuse and focal), haemorrhagic parenchyma, pulmonary oedema, DAD in early to organizing phase, interstitial inflammation, superim- posed infections (mostly bacterial) and scattered microscopic thrombi in pulmonary capillaries were discov- ered. <b>Other systems</b> : Thrombotic micro- angiography, myocytes hypertrophy, were seen. <b>Influenza case findings</b> : Most cases showed DAD and haemor- rhage in respiratory system.
COVID-19 autopsy reports from the Ga-East Municipal and the 37 Military Hospitals in Accra, Ghana	Attoh et al. (2020)	Accra, Ghana	Case report	20 cases with comorbidity 65% diabetes mellitus type 2 or hypertension	Respiratory system: Macroscopically, lungs were heavy, firm, and severely congested. Microscopically, lungs showed features of DAD. Cardiovascular system: Heart was enlarged with concentric left ventricle hypertrophy. Hepatobiliary system: Liver was heavy with fatty changes and severely congested.
Time to consider histologic pattern of lung injury to treat critically ill patients with COVID-19 infection	(Copin et al. 2020)	Lille, France	Case report	6 cases	Respiratory system: Lung findings include- 1) One case: Lymphocytic viral pneumonia. 2) Other five cases: Acute fibrinous and organizing pneumonia (AFOP) with an extensive intra-alveolar fibrin deposition called fibrin ball, rather than hyaline membrane, was seen. Vascular injury, whereby endothelial injury with cytoplasmic vacuoliza- tion and cell detachment in small to medium-sized pulmonary arteries, was also present.

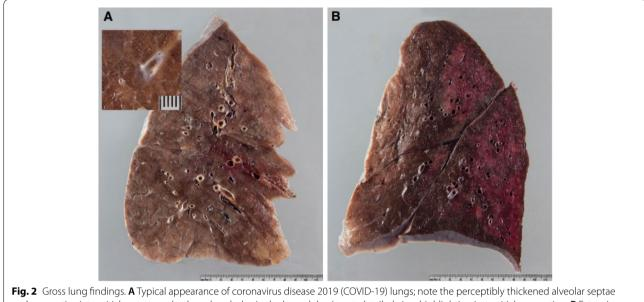

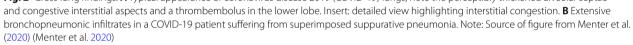

patients in the study of Duarte-Neto et al. (2020) have fibrinous thrombi in alveolar vessels. In addition to that, a study in Northern Italy revealed 33 out of 38 cases have platelet-fibrin thrombi deposited in small alveolar vessels. (Carsana et al. 2020) Elsoukkary et al. (2021) reported 84% of the cases to have microscopic and/or macroscopic thrombi at autopsy and most commonly seen was in the respiratory system. This study also reported the coagulation profile of all patients was prolonged, with the mean prothrombin time of 24 s and mean activated partial thromboplastin time of 51.6 s.

#### Cardiovascular system

Pathology of the cardiovascular system was mostly chronic diseases related changes. Duarte-Neto et al. (2020) described the extrapulmonary findings in COVID-19 patients can be categorized into findings related to comorbidities, attributed to shock and unascertained aetiologies. From the study, nine cases were reported with the presence of myocardial hypertrophy and myocardial fibrosis. Myocardial hypertrophy was one of the common findings of the cardiovascular system described in these studies by (Attoh et al. 2020; Menter et al. 2020; Elsoukkary et al. 2021; McMullen et al. 2021) In the study of Menter et al. (2020), 70% of the cases have severe generalized atherosclerosis of the aorta.

Apart from that, there were several studies reported features of cardiac inflammation in the COVID-19

patients. There were two cases of myositis and two cases of mild lymphomononuclear myocarditis in the study of Duarte-Neto et al. (2020). In the study of Falasca et al. (2020), active myocarditis was observed microscopically, characterized by lymphocytic infiltrates and associated with focal myocyte necrosis. There was one case reported by Edler et al. (2020) with a feature of myocarditis such as small lymphocytic infiltrates in the right ventricle of the heart.

#### **Renal system**

The most common finding of the renal system was mainly described as acute tubular injury. Menter et al. (2020) reported features such as widened tubular lumina, flattened tubular epithelium and interstitial oedema which were related to the findings of acute tubular injury. In the study of Santoriello et al. (2020) which more specified towards the kidney pathology in COVID-19 cases, acute tubular injury was the most common finding, especially in patients with acute kidney injury. Acute tubular injury in this study was graded into absent, mild and moderate-to-severe based on the histological changes and its distribution. From their study, they revealed that despite 11 cases that cannot be determined due to autolysis, 39% of the remaining cases were absent or minimal, 39% were mild and 23% were moderate-to-severe.

Other than that, there were also findings related to chronic diseases described in these findings. Chronic

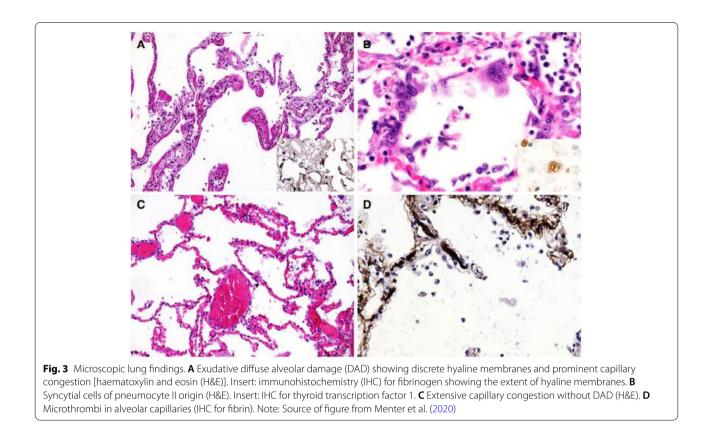

changes such as arteriosclerosis, intimal fibrosis of the arteries and vascular scarring were found in the majority of the cases (Fig. 4a, b).(Menter et al. 2020) These findings were also similar to the study of Santoriello et al. (2020) which reported findings such as arteriosclerosis, interstitial fibrosis and tubular atrophy. Such findings also could be found in the study of Duarte-Neto et al. (2020) and Elsoukkary et al. (2021).

#### Hepatobiliary and other systems

Congested liver was among the common finding described in these studies of, Falasca et al. (2020), Attoh et al. (2020) and Edler et al. (2020). Other than that, steatosis or fatty changes of liver was also one of the frequently found pathology in these studies by Falasca et al. (2020), Menter et al. (2020) and Elsoukkary et al. (2021). Sign of shock associated necrosis of the liver was described by Menter et al. (2020).

Apart from those liver pathology, haematopoietic system such as spleen and lymph nodes pathology was one of the extrapulmonary organs that often described in these articles (Fig. 4c, d). Elsoukkary et al. (2021) reported in their study that except for one case with splenic marginal zone lymphoma, the lymph nodes were in preserved architecture, morphologically intact germinal centre, paracortical areas and patent sinuses. The subcapsular and intraparenchymal sinuses contained CD20 positive large, transformed cells with prominent nucleoli and amphophilic cytoplasm. These transformed cells were also seen in vascular sinuses and paracortical regions.

## Discussion

#### **Respiratory system**

One of the commonest complications for COVID-19 infections was the involvement of the respiratory system. There were numerous studies that showed lung pathology of the deceased patients who had COVID-19 infection. The lung pathological features of COVID-19 found were similar to severe acute respiratory syndrome (SARS) and the Middle East respiratory syndrome (MERS) (Edler et al. 2020).

In addition to that, some studies show that lung injury was the main cause of death in these patients. The virus was believed to infect the epithelial lining cells of the respiratory tract using the angiotensin-converting enzyme (ACE) 2 enzymes as a viral receptor leading to DAD, edema, and a marked increase in lung weights at autopsy.(Roden et al. 2021; Konopka et al. 2020; Falasca et al. 2020; Barton et al. 2020; Keresztesi et al. 2020; Attoh et al. 2020)

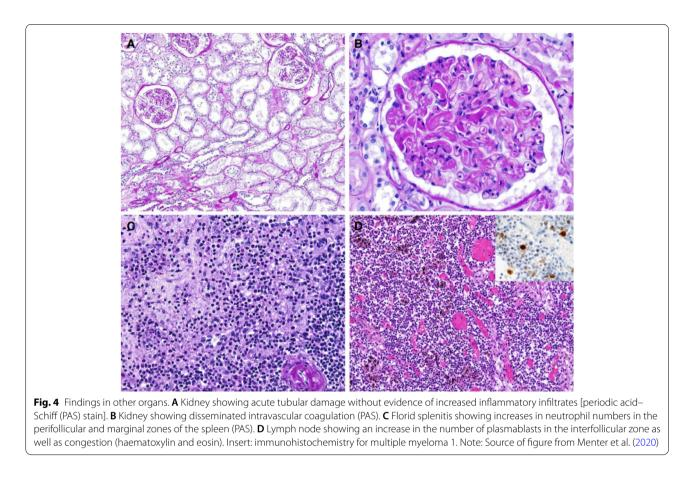

The major histological feature in the lung is diffuse alveolar damage with hyaline membrane formation, alongside microthrombi in small pulmonary vessels. It appears that there is a high incidence of deep vein thrombosis, especially the patients under intensive care despite a prophylactic dose of anticoagulant. Pulmonary embolism and risk for arterial thrombotic disease appear to be increased among COVID-19 decedents, suggesting endothelial involvement, but more studies are needed. (Maiese et al. 2021a; Zanza et al. 2021; Maiese et al. 2020)

Cytokine storm has recently emerged as a key aspect in this disease with affected patients showing high levels of several key pro-inflammatory cytokines, such as IL-1, IL-2, IL-6 and many more. These proinflammatory cytokines aggravate interstitial pneumonia and evolve in viral sepsis with prominent hypercoagulability.(Maiese et al. 2020) These agents can be investigated in autopsies cases as part of therapeutic strategies in the near future.(Zanza et al. 2022)

## Cardiovascular system

There was some evidence that COVID-19 patients have a significant impact towards their cardiovascular system.

Multiple authors have reported clinical evidence of cardiac injury seen in the form of elevated troponins, and pathologically concurrent myocardial infarction and myocarditis.(Falasca et al. 2020) The most significant histologic finding in our cohort was the presence of intramyocardial thrombi. At present, it was known that endothelial injury and thrombosis were seen in patients with COVID-19 infection as a part of microangiopathy.(Elsoukkary et al. 2021) Other than that, ACE2 was highly expressed in the heart, providing opportunity for ACE2-dependent myocardial infarction. Cytokine storm from systemic inflammation and the hypoxic state from acute respiratory distress syndrome (ARDS) inducing excessive extracellular calcium levels leading to myocyte apoptosis were also possible mechanisms of damage. Surge in cytokine levels due to hyperinflammatory response or secondary hemophagocytic lymphohistiocytosis and increased myocardial demand in the setting of acute infection can lead to atherosclerotic plaque instability and myocardial injury, hence increasing the risk of acute myocardial infarction. On the other hand, the finding for gross examination of the heart showed myocardial ventricular hypertrophy and dilatation, mainly of the right cavity, in a considerable number of cases. Acute right coronary artery thrombosis was observed in one case. The most frequent microscopic findings inclusive of cardiomyocyte hypertrophy (Fig. 5l).(Falasca et al. 2020; Duarte-Neto et al. 2020; Elsoukkary et al. 2021)

However, some studies reported that the link of COVID-19 and viral-associated myocarditis does not appear to have a major role in the cardiac injury in these patients. Some of the patients had underlying congenital heart disease requiring multiple surgeries, and the myo-carditis was temporally distant, arising earlier than viral symptoms. Therefore, it was believed that this could be unrelated to the viral infection. No other patient had any inflammatory infiltrates in the heart. No viral inclusion was observed in any cases. (Elsoukkary et al. 2021)

Post mortem analysis of the myocyte can be subjected for immunohistochemical examination as there are studies that revealed the constant presence of CD3+ and CD8+ cytotoxic lymphocytes and CD68+ macrophages. COVID-19 leads to a systemic inflammatory response and a constant prothrombotic state.(Maiese et al. 2021b)

## **Renal system**

In relation to the renal system, some studies mentioned that COVID-19 infection can cause acute tubular injury which may be related to tubular ischaemia alone such as hemodynamic changes or could be further exacerbated by direct viral infection, cytokine mediated injury, or drug-related tubular toxicity. The acute tubular damage was described as flattened tubular epithelium and lumens containing sloughed epithelial lining cells, granular casts, Tamm-Horsfall protein and intraluminal accumulation of cellular debris in focal areas. In addition,

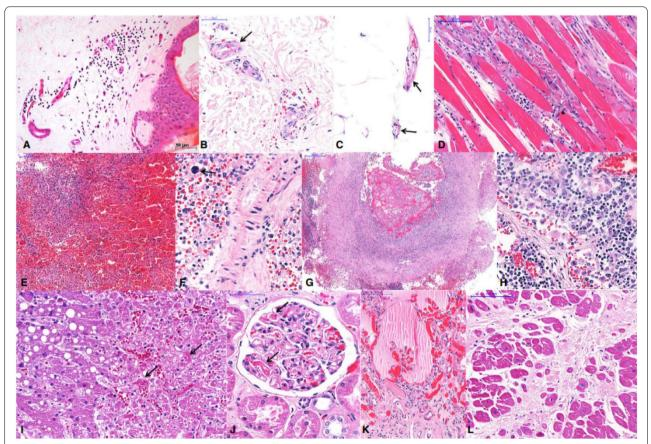

Fig. 5 Extrapulmonary histological features of 10 fatal cases of coronavirus disease 19 (COVID-19), autopsied by the use of ultrasound-guided minimally invasive autopsy. A–C Skin collected with a punch needle, showing a perivascular mononuclear infiltrate at the superficial dermis (A), purpura (B), and fibrinoid alteration in small vessels of the dermis (B) and hypodermis (C). D Thoracic skeletal muscle with myositis and myolisis. E–G Spleen showing red pulp haemorrhage and lymphoid hypoplasia (E), splenitis and extramedullary haematopoiesis (F, arrow), and thrombosis and vasculitis in a large artery (G). H A thoracic lymph node with hyperplasia of sinusoidal histocytes, haemophagocytosis, and activated lymphocytes. I Liver with macrovesicular steatosis, coagulative necrosis in the central area, and sinusoidal congestion with fibrin thrombi (arrows). J, K Kidney with fibrin thrombi in the capillary tuft (J, arrows), and a collapsed tuft and interstitial fibrosis (K). L Heart with hypertrophy of cardiomyocytes and extensive myocardial fibrosis (previous infarction). Note: Source of figure from Duarte-Neto et al. (2020)

considerable renovascular disease was present with moderate-to-severe sclerosis in 80% of cases, atheroemboli, papillary necrosis, and glomerular fibrin thrombi. (Menter et al. 2020)

However, the type of alteration seems to be related to hypoxia and responsible for terminal renal failure, rather than directly associated with the virus, although the tubular epithelium has a high expression of ACE-2 receptors. (Darriverre et al. 2020) Thus, it could be believed that the infection of COVID-19 was indirectly causing damage to the kidney.

## Hepatobiliary and other systems

Liver was one of the affected organs as the infection progresses. Studies showed evidence of liver involvement in the form of steatosis and some cases, necrosis was observed. Apart from steatosis, microscopically it exhibits chronic congestion, lymphocytic infiltrates especially in the portal or periportal tract, hepatocyte necrosis as well as hyperplasia and hypertrophy of the Kupffer cells. The presence of typical coronavirus particles in the cytoplasm, mostly without membrane-bound vesicles, has also been reported. (Falasca et al. 2020)

Involvement of the central nervous system including hypoxic changes, followed by ischemic and haemorrhagic lesions and reactive astrogliosis and microgliosis had been observed. These findings do not seem to be specific to COVID-19 infection but brain examination as part of COVID-19 routine autopsies should be included as part of standardized requirements for further confirmation of the findings. (Maiese et al. 2021c)

# Conclusions

During this pandemic, countless people of various demographics were infected by the COVID-19 virus. However, the most significant group that was hit the worst during this pandemic was those who had previously been diagnosed with comorbidities, hence most of the deceased were older people with pre-existent medical illnesses. The fact that most microscopic findings could be attributed to chronic illnesses and most of the pathology described was universally applied to the older population that suffers from the most common chronic diseases. The currently available information regarding the COVID-19 infection-related death described the systemic target of the infection of mostly respiratory system involvement, followed by cardiovascular, renal and hepatobiliary systems. Autopsy studies allow the researchers to study the flow, pattern and mechanism of the infection that affects the body systems. More research could be done to study the effects of COVID-19 infection on the body's natural defences in order to provide an early warning system and strategies to prevent the infection from becoming fatal. Having said that, there are many issues in relation to future litigation after the COVID-19 pandemic is highlighted especially involving the substandard of care due to various reasons. From the autopsies point of view, the issues of trained personnel, the adequate personal protective equipment as well as the facilities served as the foundation to run a quality autopsy, which might vary from each centre. A uniform COVID-19 post mortem diagnostic protocol has not been developed to date. International collaboration is essential, standardized diagnostic criteria are fundamental requirements as a way forward plan. (Maiese et al. 2021a; Maiese et al. 2021d)

#### Abbreviations

COVID-19: Coronavirus-19 disease; USA: United States of America; DAD: Diffuse alveolar damage; WHO: World Health Organization; COD: Cause of death; SARS: Severe acute respiratory syndrome; MERS: Middle East respiratory syndrome; ACE: Angiotensin-converting enzyme; ARDS: Acute respiratory distress syndrome.

#### Acknowledgements

We would like to thank the Dean, Kulliyyah of Medicine, Directors of SASMEC @IIUM and all the co-workers in the above-named hospital who has contributed directly or indirectly to the report.

#### Authors' contributions

NMF and AF are involved in conceptualisation, data curation, formal analysis, investigation, methodology and writing the original draft. CKL and NZ are involved in conceptualisation, project administration, resources, supervision, validation, writing - review and editing. LPS involved in software, visualisation, validation, writing - review and editing. The authors read and approved the final manuscript.

#### Funding

Not applicable.

#### Availability of data and materials

Not applicable.

#### Declarations

#### Ethics approval and consent to participate

We have sought for waiver of ethical review and approval since this is a systematic review that only involved a literature search from the website.

#### **Consent for publication**

This systematic review has been registered with the National Medical Research Register (NMRR) under the research ID RSCH-ID-22-00025-0IP.

#### **Competing interests**

The authors declare that they have no competing interests.

#### Author details

<sup>1</sup> Kulliyyah of Medicine, International Islamic University Malaysia, 25200 Kuantan, Pahang, Malaysia. <sup>2</sup>National Institute of Forensic Medicine (NIFM), Kuala Lumpur Hospital, Jalan Pahang, 50586 Kuala Lumpur, Wilayah Persekutuan, Malaysia. <sup>3</sup> Forensic Unit, Pathology Department, Sultan Ahmad Shah Medical Centre @International Islamic University Malaysia, 25200 Jalan Sultan Haji Ahmad, Kuala Lumpur, Pahang, Malaysia. <sup>4</sup>Pathology Department, Sultan Ahmad Shah Medical Centre @International Islamic University Malaysia, 25200 Jalan Sultan Haji Ahmad, Kuala Lumpur, Pahang, Malaysia.

Received: 10 January 2022 Accepted: 2 May 2022 Published online: 10 May 2022

#### References

- Arslan MN, Büyük Y, Ziyade N, Elgörmüş N, Şirin G, Çoban I, Akçay A (2021) COVID-19 autopsies of Istanbul. Irish J Med Sci 1971:1–13. https://doi.org/ 10.1007/s11845-021-02602-6
- Attoh S, Segborwotso RP, Akoriyea SK, Teddy G, Edusei L, Hobenu F, Akakpo PK (2020) COVID-19 autopsy reports from the Ga-east municipal and the 37 military hospitals in Accra, Ghana. Ghana Med J 54(4s):52–61. https://doi. org/10.4314/GMJ.V54I4S.9
- Barton LM, Duval EJ, Stroberg E, Ghosh S, Mukhopadhyay S (2020) Covid-19 autopsies, Oklahoma, USA. American J Clin Pathol 153(6):725–733. https://doi.org/10.1093/AJCP/AQAA062
- Bloom A, Colter A, Jacobsen M, Battles D, Albertson T, Sandusky G (2020) A post-mortem examination of COVID-19 pulmonary pathology in 9 cases
- Bradley BT, Maioli H, Johnston R, Chaudhry I, Fink SL, Xu H, Marshall DA (2020) Histopathology and ultrastructural findings of fatal COVID-19 infections in Washington state: a case series. Lancet 396(10247):320–332. https:// doi.org/10.1016/S0140-6736(20)31305-2
- Carsana L, Sonzogni A, Nasr A, Rossi RS, Pellegrinelli A, Zerbi P, Nebuloni M (2020) Pulmonary post-mortem findings in a series of COVID-19 cases from northern Italy: a two-Centre descriptive study. Lancet Infect Dis 20(10):1135–1140. https://doi.org/10.2139/ssrn.3572890
- Copin MC, Parmentier E, Duburcq T, Poissy J, Mathieu D (2020) Time to consider histologic pattern of lung injury to treat critically ill patients with COVID-19 infection. Intensive Care Med 46(6):1124–1126. https://doi.org/ 10.1007/s00134-020-06057-8
- Duarte-Neto AN, Monteiro RA, da Silva LF, Malheiros DM, de Oliveira EP, Theodoro-Filho J, Dolhnikoff M (2020) Pulmonary and systemic involvement in COVID-19 patients assessed with ultrasound-guided minimally invasive autopsy. Histopathol 77(2):186–197. https://doi.org/10.1111/his.14160
- Edler C, Schröder AS, Aepfelbacher M, Fitzek A, Heinemann A, Heinrich F, Sperhake JP (2020) Dying with SARS-CoV-2 infection—an autopsy study of the first consecutive 80 cases in Hamburg, Germany. Int J Legal Med 134(4):1275–1284. https://doi.org/10.1007/s00414-020-02317-w
- Elsoukkary SS, Mostyka M, Dillard A, Berman DR, Ma LX, Chadburn A, Salvatore SP (2021) Autopsy findings in 32 patients with COVID-19: a single institution experience. Pathobiol 88(1):55–67. https://doi.org/10.1159/00051 1325
- Falasca L, Nardacci R, Colombo D, Lalle E, Di Caro A, Nicastri E, Del Nonno F (2020) Postmortem findings in Italian patients with COVID-19: a descriptive full autopsy study of cases with and without comorbidities. J Infect Dis 222(11):1807–1815. https://doi.org/10.1093/infdis/jiaa578
- Keresztesi AA, Perde F, Ghita-Nanu A, Radu CC, Negrea M, Keresztesi G (2020) Post-mortem diagnosis and autopsy findings in SARS-CoV-2 infection: forensic case series. Diagnostics 10(12):1070. https://doi.org/10.3390/ diagnostics10121070
- Konopka KE, Wilson A, Myers JL (2020) Postmortem lung findings in a patient with asthma and coronavirus disease 2019. Chest 158(3):e99–e101
- Maiese A, Passaro G, Matteis A, Raffaele R, Paolo MD (2020) Thromboinflammatory response in SARS-CoV-2 sepsis. Medico-legal J 88(2):78–80. https:// doi.org/10.1177/0025817220926915
- Maiese A, Frati P, Del Duca F, Turillazzi E, Fineschi V (2021b) Myocardial pathology in covid-19-associated cardiac injury: A systematic review. Diagnostics 11(9):1647. https://doi.org/10.3390/diagnostics11091647
- Maiese A, Manetti AC, Bosetti C, Turillazzi E, Fineschi V (2021c) SARS-CoV-2 and the brain: A review of the current knowledge on neuropathology in COVID-19. Brain Pathol 31(6):e13013. https://doi.org/10.1111/bpa.13013
- Maiese A, Manetti AC, La Russa R, Frati P, Fineschi V (2021a) Autopsy findings in COVID-19-related deaths: a literature review. Forensic Sci Med Pathol 17(2):279–296. https://doi.org/10.1007/s12024-020-00310-8
- Maiese A, Russa R, Santoro P, Matteis A, Paolo MD (2021d) Future litigation after Covid-19 pandemic in Italy. Medico-legal J 89(2):148–149. https://doi.org/ 10.1177/0025817220938004

- Menter T, Haslbauer JD, Nienhold R, Savic S, Hopfer H, Deigendesch N, Tzankov A (2020) Postmortem examination of COVID-19 patients reveals diffuse alveolar damage with severe capillary congestion and variegated findings in lungs and other organs suggesting vascular dysfunction. Histopathol 77(2):198–209. https://doi.org/10.1111/his.14134
- Roden AC, Bois MC, Johnson TF, Aubry MC, Alexander MP, Hagen CE, Boland JM (2021) The spectrum of histopathologic findings in lungs of patients with fatal coronavirus disease 2019 (COVID-19) infection. Archives Path Lab Med 145(1):11–21. https://doi.org/10.5858/arpa.2020-0491-SA
- Santoriello D, Khairallah P, Bomback AS, Xu K, Kudose S, Batal I, Markowitz G (2020) Postmortem kidney pathology findings in patients with COVID-19. J Am Soc Nephrol 31(9):2158–2167. https://doi.org/10.1681/ASN.20200 50744
- Schaller T, Hirschbühl K, Burkhardt K, Braun G, Trepel M, Märkl B, Claus R (2020) Postmortem examination of patients with COVID-19. Jama 323(24):2518– 2520. https://doi.org/10.1001/jama.2020.8907
- Tian S, Xiong Y, Liu H, Niu L, Guo J, Liao M, Xiao SY (2020) Pathological study of the 2019 novel coronavirus disease (COVID-19) through postmortem core biopsies. Mod Pathol 33(6):1007–1014. https://doi.org/10.1038/ s41379-020-0536-x
- Zaim S, Chong JH, Sankaranarayanan V, Harky A (2020) COVID-19 and multiorgan response. Curr Probl Cardiol 45(8):100618. https://doi.org/10.1016/j. cpcardiol.2020.100618
- Zanza C, Romenskaya T, Manetti AC, Volonnino G, Longhitano Y (2022) Cytokine storm in COVID-19: Immunopathogenesis and therapy. Medicina (Lithuania) 58(2):144. https://doi.org/10.3390/medicina58 020144
- Darriverre L, Fieux F, de la Jonquière C (2020) Acute renal failure during COVID-19 epidemic. Praticien En Anesthesie Reanimation. https://doi.org/10. 1016/j.pratan.2020.07.004
- Himwaze CM, Telendiy V, Maate F, Songwe M, Chanda C, Chanda D, Muchelenganga LA (2021) Post mortem examination of hospital inpatient COVID-19 deaths in Lusaka, Zambia - a descriptive whole body autopsy series. Int J Infect Dis. https://doi.org/10.1016/j.ijid.2021.06.013
- McMullen P, Pytel P, Snyder A, Smith H, Vickery J, Brainer J, Mueller J (2021) A series of COVID-19 autopsies with clinical and pathologic comparisons to both seasonal and pandemic influenza. J Pathol Clin Res. https://doi.org/ 10.1002/cjp2.220
- Mokhtari T, Hassani F, Ghaffari N, Ebrahimi B, Yarahmadi A, Hassanzadeh G (2020) COVID-19 and multiorgan failure: a narrative review on potential mechanisms. J Mol Histol:1–16. https://doi.org/10.1007/s10735-020-09915-3
- World Health Organization (WHO). COVID-19 strategic preparedness and response plan: operational planning guideline (1 February 2021 to 31 January 2022). https://apps.who.int/iris/handle/10665/340073. Accessed 30 Nov 2021.
- World Health Organization (WHO). COVID-19 weekly epidemiological update (edition 68). https://apps.who.int/iris/handle/10665/350006. Accessed 30 Nov 2021.
- Zanza C, Racca F, Longhitano Y, Volonnino G, Russa RL (2021) Risk management and treatment of coagulation disorders related to COVID-19 infection. Int J Environ Res Public Health 18(3)1. https://doi.org/10.3390/ ijerph18031268

# **Publisher's Note**

Springer Nature remains neutral with regard to jurisdictional claims in published maps and institutional affiliations.