



# Article Breast Lesions Screening of Mammographic Images with 2D Spatial and 1D Convolutional Neural Network-Based Classifier

Chia-Hung Lin <sup>1,\*</sup>, Hsiang-Yueh Lai <sup>1</sup>, Pi-Yun Chen <sup>1,\*</sup>, Jian-Xing Wu <sup>1</sup>, Ching-Chou Pai <sup>2</sup>, Chun-Min Su <sup>3</sup> and Hui-Wen Ho <sup>2</sup>

- <sup>1</sup> Department of Electrical Engineering, National Chin-Yi University of Technology,
- Taichung City 41170, Taiwan; anne@ncut.edu.tw (H.-Y.L.); jian0218@gmail.com (J.-X.W.)
- <sup>2</sup> Division of Cardiovascular Surgery, Show-Chwan Memorial Hospital, Changhua 50044, Taiwan; actirin1945@gmail.com (C.-C.P.); wen9805@gmail.com (H.-W.H.)
- <sup>3</sup> Incubation Center, Show-Chwan Memorial Hospital, Changhua 50044, Taiwan; soajimmy@gmail.com
- \* Correspondence: eechl53@gmail.com (C.-H.L.); chenby@ncut.edu.tw (P.-Y.C.)

Abstract: Mammography is a first-line imaging examination that employs low-dose X-rays to rapidly screen breast tumors, cysts, and calcifications. This study proposes a two-dimensional (2D) spatial and one-dimensional (1D) convolutional neural network (CNN) to early detect possible breast lesions (tumors) to reduce patients' mortality rates and to develop a classifier for use in mammographic images on regions of interest where breast lesions (tumors) may likely occur. The 2D spatial fractionalorder convolutional processes are used to strengthen and sharpen the lesions' features, denoise, and improve the feature extraction processes. Then, an automatic extraction task is performed using a specific bounding box to sequentially pick out feature patterns from each mammographic image. The multi-round 1D kernel convolutional processes can also strengthen and denoise 1D feature signals and assist in the identification of the differentiation levels of normality and abnormality signals. In the classification layer, a gray relational analysis-based classifier is used to screen the possible lesions, including normal (Nor), benign (B), and malignant (M) classes. The classifier development for clinical applications can reduce classifier's training time, computational complexity level, computational time, and achieve a more accurate rate for meeting clinical/medical purpose. Mammographic images were selected from the mammographic image analysis society image database for experimental tests on breast lesions screening and K-fold cross-validations were performed. The experimental results showed promising performance in quantifying the classifier's outcome for medical purpose evaluation in terms of recall (%), precision (%), accuracy (%), and F1 score.

**Keywords:** mammographic image; region of interest (ROI); fractional-order convolutional process; one-dimensional kernel convolutional process; gray relational analysis (GRA)

# 1. Introduction

According to the 2021 International Agency for Research on Cancer study report and the statistics provided by Taiwan's Ministry of Health and Welfare (MOHW), breast cancer in women is first place among women worldwide and women in Taiwan [1,2], respectively, with approximately 2.3 million women diagnosed with breast cancer worldwide and approximately 14,217 women with breast cancer in Taiwan, which means one woman has breast cancer every 37 min. Hence, early detection of possible breast lesions can reduce patients' mortality rates, which can not only improve survival rates, but also have a more effective treatment [3]. Routine first-line mammography examination can help to detect any possible breast lesions on the right or left breast. An automatic screening tool with digital image processing and artificial intelligence (AI) algorithms will assist clinicians and radiologists in preliminary diagnosis, will solve the problem of insufficient human resources, and allows clinicians to focus on follow-up medical strategies. Hence, in this study, we intend to develop machine-vision-based medical tools, such as machine learning



Citation: Lin, C.-H.; Lai, H.-Y.; Chen, P.-Y.; Wu, J.-X.; Pai, C.-C.; Su, C.-M.; Ho, H.-W. Breast Lesions Screening of Mammographic Images with 2D Spatial and 1D Convolutional Neural Network-Based Classifier. *Appl. Sci.* 2022, *12*, 7516. https://doi.org/ 10.3390/app12157516

Academic Editor: Jan Egger

Received: 15 June 2022 Accepted: 25 July 2022 Published: 26 July 2022

**Publisher's Note:** MDPI stays neutral with regard to jurisdictional claims in published maps and institutional affiliations.



**Copyright:** © 2022 by the authors. Licensee MDPI, Basel, Switzerland. This article is an open access article distributed under the terms and conditions of the Creative Commons Attribution (CC BY) license (https:// creativecommons.org/licenses/by/ 4.0/). (ML)-based and deep learning (DL)-based methods [3–5], for detecting suspicious regions or any breast lesions in the early stage

Breast abnormalities may appear as different shapes and tissue characteristics in mammography examination, such as mass (lesion), architectural distortion, calcification, and asymmetry, which indicate whether a mass is a benign or malignant tumor [6–8]. In clinical image examinations, morphological features indicate important information in diagnosing breast lesions. The bilateral view is a routine manner for clinical screening mammography, which can increase accuracy with multi-view projections. For a mass lesion, if a mass is seen in a single projection, the so-called asymmetry, and then shape, margin, and density are confirmed to identify the lesion category. Its shape is round and oval masses for benign categories, and lobular, or irregular shapes for malignant categories. The density can be high, low, or fat-containing, which is related to the lesion categories, as high density is for malignant and fat-containing is for lesions that are typically benign, or calcification. Calcification in mammograms can be diffuse, regional, cluster, linear, or segmental and has two types: macrocalcification and microcalcification. Breast lesions are heterogeneous diseases with different characteristic features in both benign and malignant lesions. Hence, some studies [6,9-12] extract feature patterns with a specific bounding box from suspicious mammographic images as some templates of feature patterns, including normal (Nor), benign (B), and malignant (M), as shown in Figure 1. They use morphological features to identify the normality or abnormality for automatic breast tumor screening.



**Figure 1.** Templates of feature patterns are extracted from suspicious mammographic images with a specific bounding box. (a) Template patterns for normal, (b) template patterns for benign (B), and (c) template patterns for malignant (M).

ML- and DL-based methods, such as image enhancement, image segmentation, feature extraction, and image classification, have been applied for breast tumor screening to increase speed in detection tasks and also to decrease humans' manual errors. Hence, using AI-based methods can help clinicians or radiologists to easily detect the breast lesions and to make better diagnostic decisions for treatment plans. Image examinations, such as mammography, magnetic resonance imaging (MRI), and computed tomography (CT) image, are widely used to detect the regions of breast lesions and microcalcification in internal and external right/left breast. MRI is costly, and it requires a contrast agent to enhance the images to improve the diagnostic results. However, this contrast agent's dosage level, such as mild or severe level, may affect the patient [6,13,14]. Additionally, MRI may be a promising manner in screening younger women with dense breasts at a higher risk level for developing breast cancer. CT imaging offers clearer and better

resolution images for hard objects than for softer tissue, and may be an assistive tool for monitoring tumor spread. However, radiation is a major concern in CT imaging. X-ray mammography is a first-line imaging examination used to screen the breast lesions in women who have no symptoms of breast cancer. In mediolateral oblique views of mammography images, the focal, linear, segmental, regional, and multiple regional mass distributions indicate the higher probability of malignancy [15]. Hence, morphological patterns are key features in identifying the malignant and benign masses, as shown in Figure 1, which refers to the morphological descriptors of the Breast Imaging-Reporting and Data System (BI-RADS). The seven assessment categories are used to characterize lesions [11,16,17], and the assessment of BI-RADS categories for mammogram classification is shown in Table 1.

Category	Assessment	Follow-Up	Risk Factor (%)
0	Inconclusive result	Requires additional imaging evaluation	-
1	Normal (Negative)	No lesion found and requires routine screening	0
2	Benign finding	No malignant lesion and requires routine screening	0
3	Probably benign finding	Requires short interval or continued screening	<2
4	Suspicious finding	Requires tissue diagnosis	3–94
5	High probability of malignancy	Requires tissue diagnosis	$\geq 95$
6	Proven malignancy	Requires surgical excision	100

 Table 1. Assessment of BI-RADS categories for mammogram classification [11,16,17].

For mammography databases, such as Suspicious Regions on Mammograms from Palermo Polyclinic (343 images, manually annotated by experts) [18], the Digital Database of Screening Mammography (DDSM) (2620 studies from hospitals and medical universities) [19], the Curated Breast Imaging Subset of the Digital Database for Screening Mammography (modified and standardized version of DDSM) [20], Image Retrieval in Medical Applications (11,000 X-ray images, dataset with region of interest (ROI) annotations) [21], and the Mammographic Image Analysis Society (MIAS) (322 screening mammograms) [22,23], the clinical information was annotated by expert radiologists, including image size, background tissue types, class and severity of abnormality (breast lesions), and coordinates of center of abnormalities. Hence, in an ROI, researchers can easily extract feature patterns (Figure 1) as training datasets to train the supervised ML- and DL-based classifier for mass/suspicious lesion segmentation, mass detection/classification, and abnormality detection, such as a support vector machine (SVM), artificial neural network (ANN), k-nearest neighbor classifier, or deep multilayer convolutional neural network (CNN) [6,24–29]. They can be carried out on structured data for binary, multiclass, and multi-label classification applications [30]. The above-mentioned supervised learning methods can be used to train a classifier model with labeled feature patterns for breast lesion detection. However, traditional ML-based methods, which consist of an input layer, one or more hidden layers, and an output layer, lack the feature enhancement and feature extraction functions. Highdimensional data processing is a major concern. The preprocesses of feature selection and feature extraction are used to reduce the data dimensionality for overcoming this drawback. The deep CNN-based methods combine the multiconvolutional pooling layers (>10 layers in general configuration) and a classification layer to perform the automatic end-to-end enhancement process, noise filtering, feature extraction, and pattern recognition in this proposed topic, such as amass classification, lesion detection and localization, and lesion segmentation/ROI detection, by using fully convolutional network (FCN), Unet CNN, region-based CNN (R-CNN), faster R-CNN, TTCNN (transferable texture convolutional neural network), and Grad-CAM (gradient-weighted class activation mapping)-based CNN [31–38]. The multiconvolutional–pooling processes can extract the desired features from low-level features to high-level information (sharpening process) for detecting normality objects, and then can increase the detection accuracy. However, these configurations will result in increasing the complexity level and computational time and increases the data dimensionality and the volume of training datasets for leading to address overfitting problems during the training of a classifier. Moreover, when classifying the mammography dataset, maximum pooling (MP) is usually used because of the near background for normality, and we are interested in the lighter region for abnormality extraction. The MP will select the brighter pixel values from the image in a specific pooling mask; hence, the dimension of the feature patterns can be effectively reduced, thereby overcoming the overfitting problems in training tasks with too much training datasets [39–41]. The ROI is proved using the Grad-CAM, which also replaces the conventional lighting with a fully linked layer that uses global average pooling (GAP) [38]. The feature patterns are then obtained by activating the rectified linear unit (ReLU), utilizing the summation and multiplication of feature patterns, respectively, using the GAP. [42]. Therefore, the classification accuracy of these multilayer structures can be improved for digital image classification. However, the limitations of the multilayer classifier are determining the number of convolutional-pooling layers, the number of convolution kernels, and the sizes of convolutional masks for setting the structure of convolutional-pooling layers. Moreover, too many multiconvolutional-pooling processes will result in spatial and edge information loss, and have no use for the key feature extraction.

Hence, we intend to design a 2D spatial and 1D CNN-based classifier to simplify the tasks of image enhancement, feature extraction, and pattern recognition, comprising a twodimensional (2D) spatial convolutional layer, a flattening process layer, one-dimensional (1D) convolutional layers, a pooling process layer, and a classification layer, which are integrated into an individual multilayer classifier for breast lesions screening. In the 2D spatial convolutional layer, fractional-order-based convolutional, Grad-CAM activation mapping, integral image (II) operations [41–45] can be employed to perform the convolutional processes to detect the desired object's edge and contour in the specific region along the horizontal and vertical directions. The different feature patterns can be extracted through convolutional operations by using different filtering mask weights and mask size assignments, such as  $3 \times 3$ ,  $5 \times 5$ ,  $7 \times 7$ ,  $9 \times 9$ ,  $11 \times 11$ , and so on. Hence, these extracted feature patterns can be used to employ studies of mammographic classification and to identify breast lesions. However, the fractional order-based masks require selecting suitable fractional order parameters ( $v \in (0, 1)$ ) and sizes of convolutional masks [41,46,47] to extract different aspects (horizontal, vertical, or diagonal edges) and useful features from the input images. The II process performs the spatial convolutions by using the summed area table (SAT) [43–45] to detect the line and diagonal edge features. The II-based convolutional process does not require the convolutional mask's parameters and sizes. Therefore, after the 2D spatial convolutional process, via image enhancement (to adjust the contrast and maintain the features), the possible lesion can be easily detected and located in a ROI with a specific bounding box, and the "feature pattern" can be easily picked out from the original mammographic image. Then, converting a 2D feature pattern into a "1D feature vector" by the flattening process, the multi-round 1D convolutional processes subsequently enhance the incoming feature vector as feature signals, which can also increase the significant characteristics for further feature extraction and classification applications.

The proposed 1D convolutional operations use the simpler linear weighted mathematical sums to deal with the incoming subsequent feature signals and can remove unwanted noises. Additionally, the 1D kernel convolutional process can quantify the difference levels in feature signals for separating Nor from B and M classes. In real-time application, this simple architectural can be easy to implement for the intended medical purpose. In the classification layer, feed the 1D feature pattern into the input layer of gray relation analysis (GRA)-based classifier [48,49], and the mammographic classification of breast lesions can be identified, including Nor, B, and M classes. In experimental validations, mammographic images were collected from the MIAS database [22,23], including training datasets and testing datasets for training the classifier and verifying the classifier performances in clinical applications. With the K-fold cross-validation, the experimental results showed the promising classifier's performances for automatic breast lesions screening, with precision (%), recall (%), accuracy (%), and F1 score indices [39–41].

#### 2. Methodology

#### 2.1. Mammographic Images Collection

We collected the digital mammographic images from the MIAS image database (v1.21, 2015), including the original 322 images (161 pairs, including right and left images) at a spatial resolution of 50  $\mu$ m<sup>2</sup> pixel edge with a linear response in the optical density range of 0.0-3.2 at 8 bits/pixel in a portable gray map format [22,23]. Overall image filenames consisted of three-digit serial numbers, *l* or *r* for left and right breast, respectively, and *s*, *m*, *l*, and x denoted the image sizes. The most common image size was 4320 pixels  $\times$  2600 pixels, which was selected for the proposed study in breast tumor screening. The clinical information was confirmed by expert radiologists for biomarkers, such as image size, image category, background tissue (fatty, fatty glandular, and dense glandular), class of abnormality (calcification, masses, asymmetry, architectural distortion, and Nor), severity of abnormality (B and M classes), and location of center of abnormality [22,23]. A total of 59 subjects (35 normal subjects and 24 abnormal subjects) with 118 mammographic images (59 pairs, including right and left images) were selected for experimental verification. According to the abnormality location, the ROI of each image could be extracted with a  $100 \times 100$  bounding box, around the center, and a total of 500 feature patterns (200 Nors, 150 Bs, and 150 Ms) could be extracted from the 118 images, as seen in the feature templates in Figure 1, which are available for further training and validating the classifier at learning and recalling stages.

#### 2.2. Integral Image (II)-Based Convolutional Process

The II-based convolutional process can rapidly evaluate and calculate the summations in a specific rectangular region (as seen in the summed area table (SAT) [43–45] in Figure 2), which performs the convolutional process irrespective of the convolutional mask sizes. Its process facilitates summation of pixels over axis-aligned rectangular regions in constant time, regardless of the neighborhood size. For a discrete image *I* at the pixel (*x*, *y*), its II, *IntegI* (•), is defined as the sum of the pixel values of *I*(*x*, *y*) of the upright rectangle ranging from the location (0, 0) (top left corner) to the location (*x*, *y*) (bottom right corner), as the expression form [43–45]:

$$IntegI(x,y) = \sum_{x' \le x, y' \le y} I(x',y'), \ x' = 0, \ 1, \ 2, \ \dots, \ x, \ y' = 0, \ 1, \ 2, \ \dots, \ y$$
(1)

where the summed area is a rectangle region with four array references, and as seen in the summed area table (SAT) in Figure 2, the  $2 \times 2$  II image can be computed in parallel as follows:

$$IntegI(x - 1, y - 1) = I(x - 1, y - 1)$$
(2)

$$IntegI(x, y - 1) = I(x - 1, y - 1) + I(x, y - 1)$$
(3)

$$IntegI(x-1,y) = I(x-1,y-1) + I(x-1,y)$$
(4)

$$IntegI(x,y) = I(x-1,y-1) + I(x,y-1) + I(x-1,y) + I(x,y)$$
(5)

where input pixel I(x, y) can be computed in a single pass over the image, as follows:

$$I(x,y) = IntegI(x,y) + IntegI(x-1,y-1) - IntegI(x,y-1) - IntegI(x-1,y)$$
(6)

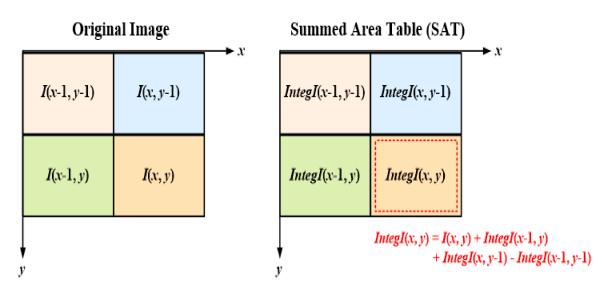

**Figure 2.** Summed area table (SAT) to indicate the generating sum of values in a rectangular section for integral image (II) process at the location (x, y).

Hence, with four values from the SAT, we can simply compute the II's value by using Equation (3),

$$IntegI(x, y) = I(x, y) - IntegI(x - 1, y - 1) + IntegI(x, y - 1) + IntegI(x - 1, y)$$
(7)

where IntegI(x, -1) = IntegI(-1, y) = 0. An II-based convolutional process can rapidly compute the summations over the image's subregions, as a linear combination of four pixels. Hence, for a matrix *I* of size  $n \times n$ , each column and each row need (n - 1) operations of addition in both the column-wise and row-wise prefix sums, which can reduce the computational processes (takes  $\approx 2n (n - 1)$  additions) and computational complexity level at the convolutional layer using the SAT.

For example, Figure 3b,c indicate the preliminarily results of 2D spatial convolutional processes by using the fractional-order-based convolutional and II-based convolutional operations, respectively. It can be seen that the 2D spatial convolution process can enhance the edge information while the gray-level values are significantly changed. Their spatial convolutional processes act as a low-pass frequency filter [50] and then remove the highspatial-frequency components, which can enhance the contour of a possible abnormal object and retain non-characteristic information. Hence, the desired object can be easily localized within the specific region. Then, the ROI can be identified in a 2D mammographic image (Figure 3a,c) for further feature extraction in right or left breast, as seen in Figure 3. Hence, we can locate the possible lesion and then automatically locate the ROI and extract the feature patterns from an enhanced mammographic image with a  $n \times n$  bounding box (n = 100 in this study). The fractional-order-based convolution has promising denoising and sharpening capabilities; however, its convolutional mask needs to select the appropriate mask sizes and fractional-order parameters,  $v \in (0, 1)$ . The SAT enables the rapid calculation of the sum of pixel values (Figure 2) for II-based convolutional processes in arbitrarily sized and axis-aligned rectangle sections, allowing the implementation of real-time computations and a reduction in the computational complexity level.

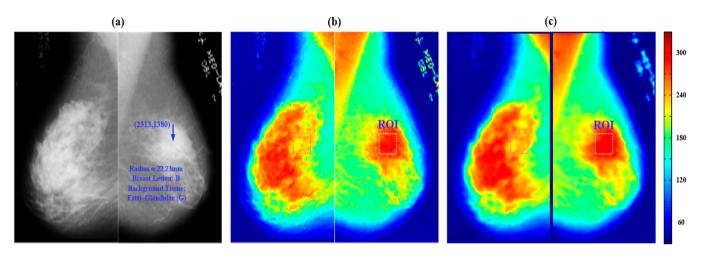

**Figure 3.** Two-dimensional spatial convolutional processes by using fractional-order-based convolutional and integral image operations. (**a**) Original mammographic image; (**b**) image enhancement with fractional-order-based spatial convolutional operation; (**c**) image enhancement with spatial integral imager-based spatial convolutional operation.

#### 2.3. Feature Extraction with Multi-Round 1D Convolutional Processes and 1D Pooling Process

After image enhancement with the II-based convolutional process, we can extract the feature patterns from any mammographic image by using a 100  $\times$  100 bounding box, as seen in the red block in Figure 4. In the feature extraction layer, we first perform the normalization and flattening processes with a FLAT operator to convert a matrix form (100  $\times$  100) to a vector form (1  $\times$  10,000), which is presented as follows:

$$I_{xy}(p,q) = ROI(IntegI(x,y)), \ FLATI_{x} = FLAT(\frac{I_{xy}}{255})$$
(8)

where  $I_{xy}(p, q)$  are the II values within the ROI, p = 1, 2, 3, ..., n, and q = 1, 2, 3, ..., n (n = 100 in this study); *FLAT* (•) is the flattening operator; and *FLATI<sub>x</sub>* is the 1D data stream vector as a 1D feature signal. Multi-round 1D convolutional processes are used to deal with the incoming feature signal by using the convolutional operations,  $X_c[i] = X_{c-1}[i] * H_c[j]$ , and a discrete-time form [39,40,51] of convolutional operation is presented as follows:

$$X_{c}[i] = \sum_{j=0}^{M-1} H_{c}[j] X_{c-1}[i-j], \ H_{c}[j] = \exp\left[\frac{-1}{2}\left(\frac{j-1}{\sigma}\right)^{2}\right]$$
(9)

where vector  $X_c[i]$  is the feature signal in the *c*th convolutional operation, index c = 1, 2, ...,  $C_{th}$ ;  $X_0[i] = FLATI_x[i]$ , sampling point, i = 1, 2, 3, ..., N ( $N = n^2$ );  $H_c[j]$  is the discrete kernel mask with the sliding stride = 1 for feature signal process, which could be used to deal with *c*th round convolutional operation and sampling data,  $j = 0, 1, 2, 3, ..., M_c - 1$ , and index,  $M_c$ , is the data length of the 1D kernel mask ( $M_c = 200$  is default). In this study, we set the two-round 1D convolutional processes ( $C_{th} = 2$ ) to deal with the feature signals, as seen in the flowchart in Figure 5.

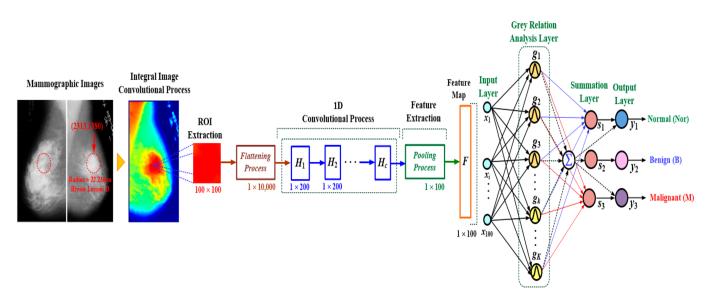

Figure 4. Structure of the proposed two-dimensional spatial and one-dimensional CNN-based classifier.



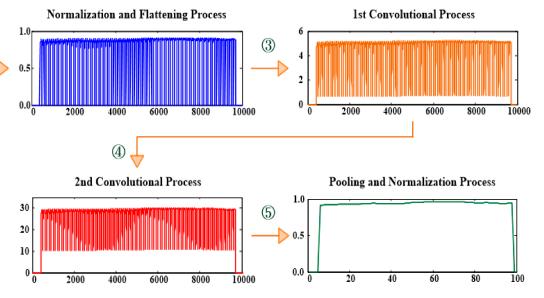

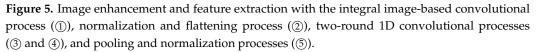

After 1D convolutional processing, the 1D pooling process (downsampling) and normalization process can reduce the dimension of feature signals, which is presented as follows:

$$x[i] = \frac{1}{\max(X_c)} POOL(X_c[100i]), \ i = 1, 2, 3, \dots, n'$$
(10)

$$n' \approx \frac{N + M_c - 2}{200} \tag{11}$$

where operator *POOL* (•) is the 1D pooling process; vector x[i] is the downsampling 1D feature signal, which is obtained by using the stride = 100; and operator max ( $X_c$ ) can find the maximum value in vector  $X_c$ . As shown in Figure 5, the convolutional–pooling layer performs the normalization and flattening processes (②), two-round 1D convolutional processes (③ and ④), and 1D pooling and normalization processes (⑤) to obtain the 1D feature signal and filter the noise, which can obtain the stable feature parameters for

identifying different levels. Hence, the above-mentioned three processes can be combined into a feature extraction function for preliminarily separating the normal (Nor) from the abnormality (B and M classes), as seen in the downsampling 1D feature signals in Figure 6.

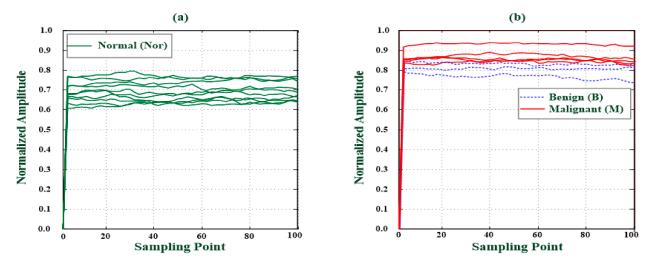

**Figure 6.** Downsampling 1D feature signals for normality (Nor) and abnormality levels (benign (B) and malignant (M)) as preliminary class identification. (**a**) Feature signals for normality level; (**b**) feature signals for abnormality levels.

#### 2.4. Breast Lesions Screening with a GRA-Based Classifier

As shown in Figure 4, in the classification layer, a GRA-based classifier is a fully connected multilayer network, consisting of an input layer, GRA-based layer, summation layer, and output layer. Its function is based on the similarity level to automatically identify possibilities, including Nor, B, and M classes. Its pattern recognition scheme uses Gaussian-based gray indicators to separate the normality (Nor) level from the two abnormality levels, which perform the pattern recognition tasks by using straightforward mathematical operations without optimization/fine-tuning algorithms, hyperparameter assignments, and iteration computations [40,48,49]. The Gaussian functions are used to measure the similarity level between a testing dataset,  $x_0$ , and training datasets,  $x_k$ , which are represented as  $x_0 = [x_1(0), x_2(0), x_3(0), \ldots, x_i(0), \ldots, x_{100}(0)]$  and  $x_k = [x_1(k), x_2(k), x_3(k), \ldots, x_i(k), \ldots, x_{100}(k)]$ ,  $k = 1, 2, 3, \ldots, K$ , respectively. The similarity level can be measured by the Euclidean distance (*ED*)

$$ED(k) = \sqrt{\sum_{i=1}^{100} (\Delta d_i(k))^2, \ d_i(k) = x_i(0) - x_i(k), \ i = 1, 2, 3, \dots, 100}$$
(12)

where parameter,  $d_i(k)$ , is the difference between a testing dataset and *K* training datasets; *K* is the number of training datasets. The function of the gray grade, g(k), can be defined as follows [49,50]:

$$g(k) = \exp(-\frac{1}{2}(\frac{ED(k)^2}{\sigma^2})^2), \ k = 1, \ 2, \ 3, \ \dots, \ K$$
(13)

$$\sigma^{2} = (\Delta d_{\max} - \Delta d_{\min})^{2}, \begin{cases} \Delta d_{\min} = \min_{\substack{\forall i \forall k}} (\Delta d_{i}(k)) \\ \Delta d_{\max} = \max_{\substack{\forall i \forall k}} (\Delta d_{i}(k)) \end{cases}, (\Delta d_{\max} - \Delta d_{\min}) \neq 0 \quad (14)$$

where  $\sigma$  is the standard deviation which can be automatically determined by the term " $(\Delta d_{\text{max}} - \Delta d_{\text{min}})$ ";  $\Delta d_{\text{max}}$  and  $\Delta d_{\text{min}}$  are the maximum and minimum difference values, respectively; and *K* comparative data are created by training datasets, *x*<sub>k</sub>, including (1)

Nor class, (2) B class, (3) and M class. Then, the GRA-based classifier's output can be normalized as follows:

Ŧ/

$$y_{j} = \frac{\sum_{k=1}^{K} w_{kj}g(k)}{\sum_{k=1}^{K} g(k)} = \sum_{k=1}^{K} w_{kj}s_{j}, s_{j} = \frac{g(k)}{\sum_{k=1}^{K} g(k)}, j = 1, 2, \dots, m$$
(15)

$$Y_j = \begin{cases} 1, \ y_j \ge 0.50\\ 0, \ y_j < 0.50 \end{cases}$$
(16)

where parameters,  $w_{ki}$ , are the connected weighting values as the desired class referring to the input feature signal between the GRA-based layer and summation layer, which can be set by  $K \times 3$  (m = 3, three classes in this study) output training data, as encoded by value "1" or value "0"; the output pattern vector for three classes can be encoded as [Nor, B, M] = [0/1, 0/1, 0/1] and binary encoding as (1) Class-Nor: [1, 0, 0], (2) Class-B: [0, 1, 0], and (3) Class-M: [0, 0, 1]. The classifier's output,  $Y_i$ , j = 1, 2, 3. can be decided by the threshold value at "value 0.5" to identify the disease present (for value 1) or disease absent (for value 0). Hence, we can perform our medical purpose to establish a classifier for automatic multi-label classification, consisting of a II-based convolutional process in the 1st convolutional layer for image enhancement; two 1D convolutional processes in the 2nd and 3rd convolutional layers (with discrete Gaussian mask, data length = 200, and stride = 1); 1D pooling layer (stride = 100) for feature extraction; and GRA-based classifier in the classification layer, as seen in the summary of the proposed model in Table 2. As seen in Figure 7, the flowchart of the classifier's testing and validation includes the image enhancement and noise denoising with II-based spatial convolutional process, feature pattern extraction, flattening process, two-round 1D convolutional process, 1D pooling process, breast lesions screening, and keeping its medical purpose in clinical application.

**Table 2.** Summary of models (Layer Functions, Manners, and Feature Patterns) for the proposed classifier and traditional CNN-based classifier.

Classifier	Layer Function	Manner	Feature Pattern	
	1st Convolutional Layer for Image Enhancement	Integral Image-based Convolutional Process (SAT Process [43–45])	2D Image (4320 × 2600)	
-	ROI Extraction	ROI Extraction, Normalization, and Flattening Process	1D Input Feature Signal $(1  imes 10,000)$	
- Model #1:	2nd and 3rd	1D Convolutional Process with Discrete	$X_1 \ (1 \times 10,000)$	
2D Spatial and 1D CNN-based Classifier.	Convolutional Layer for Feature Extraction	Gaussian Function (Data Length of Convolution Mask, M = 200, Stride = 1)	$X_2 (1 \times 10,000)$	
(Proposed Classifier)	Pooling Layer for Feature Parameter Reducement	1D Pooling Processes (Stride = 100)	<i>x</i> (1 × 100)	
-	Classification Layer for	Multilayer Connected Network: 100 Input Nodes,200 GRA Nodes, 4 Summation Nodes, 3 Output Nodes	Input Feature Signal	
	Breast Lesions Screening	Learning Algorithm: GRA Algorithm [40,48,49]	(1 × 100)	

Classifier

	Manner	Feature Pattern
	Fractional-Order-based Convolutional Process $(3 \times 3 \text{ Mask}, 2, \text{ Stride} = 1, \text{ Padding} = 1)$	2D Image (4320 × 2600)
	ROI Extraction	2D Image (100 $ imes$ 100)
ſ	2D Kernel Convolutional Process $(3 \times 3 \text{ Mask}, 16, \text{Stride} = 1, \text{Padding} = 1)$	<i>X</i> <sub>1</sub> (100 × 100)
ıre	Maximum Pooling Process	

Table 2. Cont.

**Layer Function** 

1st Convolutional Layer for Image Enhancement

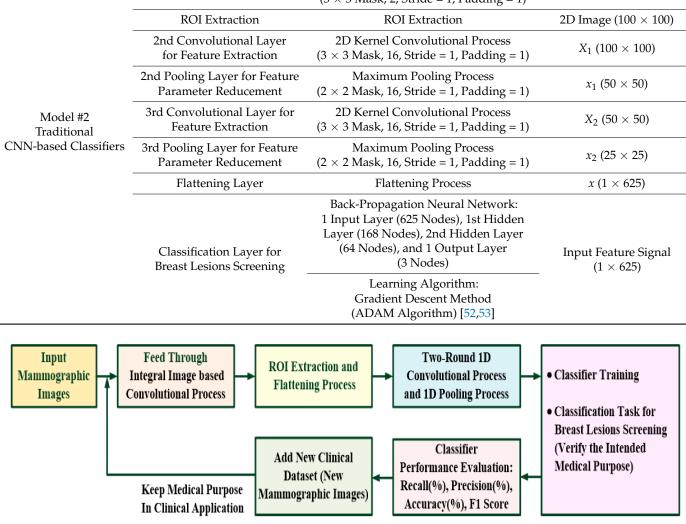

**Figure 7.** Flowchart for breast lesions screening and validation in clinical application with 2D spatial and 1D convolutional neural network-based classifier.

#### 3. Experimental Results and Discussion

## 3.1. Experimental Setup

This study would compare the proposed classifier with the traditional 2D CNNbased classifier, including training time, accuracy, and classifier performances. As seen in Table 2, we also established the two multilayer classifiers by using different numbers of convolutional–pooling layers, different types of convolutional masks, and different sizes of convolutional masks. We adopted a 2D spatial convolutional layer, two convolutional– pooling layers, a flattening layer, and a classification layer [41,52]. Two  $3 \times 3$  fractional-order masks were used to perform the 2D spatial convolutional processes for enhancing the edge information of the possible breast lesions; the fractional-order parameter, v = 0.30-0.40, provided promising results for feature enhancement (v = 0.35 was selected in our study [52]). The number of kernel convolutional masks and maximum pooling (MP) masks was set to 16 in 2nd and 3rd convolutional–pooling layers, respectively. The sizes of kernel convolutional masks and maximum pooling masks were set at  $3 \times 3$  and  $2 \times 2$ , respectively. Two kernel convolutional–pooling processes were used to extract the desired object's feature pattern and also reduced the dimensions of the feature patterns with a MP process for obtaining abstract features. Each kernel mask moved the number of columns and rows in steps of 1 (stride = 1) at each convolutional operation. The padding parameter was set to 1 to maintain the feature pattern (padding = 1). Each MP mask moved with a stride of 2 (stride = 2). The MP processes could overcome the overfitting problem for training a multi-layer classifier. In the classification layer, for a back-propagation neural network (BPNN) with 1 input layer (625 nodes), 1st hidden layer (168 nodes), 2nd hidden layer (64 nodes), and 1 output layer (3 nodes), an adaptive moment estimation method (ADAM) or a back-propagation algorithm was a gradient descent-based optimization algorithm [52,53] to adjust the BPNN's connecting weighted parameters which was used to determine the optimal parameters to raise the classifier's accuracy.

We selected the ADAM algorithm to train the traditional 2D CNN-based classifier. In addition, we used a multi-core personal computer (PC) (Intel<sup>®</sup> Q370, Intel<sup>®</sup> Core™ i7 8700, DDR4 2400 MHz 8G\*3)-based platform to implement two classifiers, as shown in Table 1, and also used the graphics processing unit (GPU) (NVIDIA® GeForce® RTX<sup>TM</sup> 2080 Ti, 1755 MHz, 11 GB GDDR6) to speed up the CPU execution time for digital image processing and classification tasks. In the MIAS image database [22,23], we selected the image size of 4320 pixels  $\times$  2600 pixels (600 dpi for the vertical and horizontal resolutions, a bit depth of 24 bits) for breast lesions screening. According to the MIAS database's biomarkers, the categories and tumor locations could be identified. A total of 118 mammography images (right and left breasts, 59 subjects: 35 normal subjects and 24 abnormal subjects), including 70 normal subjects' images and 48 abnormal subjects' images, were obtained to extract the feature patterns for the training dataset and testing dataset; the training dataset was used to train the classifier for abnormality detection; and the testing dataset was used to validate the classifier performance. This study used a K-fold cross-validation  $(K_f = 10)$  to evaluate the classifier's performances with the four indices, including precision (%), recall (%), accuracy (%), and F1 score [39–41]. The feasibility study was validated as described in detail in the subsequent sections.

#### 3.2. Multilayer CNN-Based Classifiers' Training and Validation

Randomly selecting 80 mammography images (20 normal subjects and 20 abnormal subjects) from the MIAS image database, 40 tumor-free images and 40 tumor images were selected to extract the feature patterns for training and testing two classifiers, as shown in Table 2. All the breast lesions in the mammograms were labeled and agreed upon by expert radiologists for biomarkers. We extracted the feature patterns from the enrolled mammography images by using the 2D spatial convolutional process (integral image- and fractional-order-based convolutional processes), two-round 1D or 2D kernel convolutional processes, and a pooling process. For each mammography image (right or left hand side), with a specific bounding box, feature patterns were obtained from the enrolled images; then a total of 500 feature patterns were used to train and validate the multilayer CNN-based classifier. The 200 feature patterns (100 Nors, 50 Bs, and 50 Ms) were randomly selected to train the classifier, and another 150 feature patterns were also randomly selected to validate the classifier's performance. In the classification layer, our proposed classifier's structure was determined by K paired input–output training patterns (K = 200), with 200 comparative feature signals and 200 desired labeled patterns, including Class-Nor, Class-B, and Class-M, which were used to establish a GRA-based fully connected network, with 100 input nodes, 200 GRA nodes, 4 summation nodes, and 3 output nodes (for three classes). As seen in Table 1, in the 2nd and 3rd convolutional layers, two-round 1D convolutional processes used the discrete Gaussian function (with stride = 1) with 200 data length of convolutional mask to extract and enhance the feature signals (as seen in Table 2). In the downsampling layer, the dimension of the feature signal was reduced from  $1 \times 10,000$  to  $1 \times 100$  (with stride = 100). The dimension of  $1 \times 100$  pooling feature signal (as seen in Figure 6) was then fed into the inputs of the GRA-based fully connected network to perform the classification task. The GRA-based classifier carried out a multilayer network

with straightforward mathematical operations by using Equations (12) to (16) and dealt with the incoming feature signals to perform the classification task. Its learning stage did not require complex iterative computations, such as the forward-pass and back-propagation algorithm, gradient descent-based algorithm, or swarm optimization algorithm [6,54–56], to adjust the connecting weighted parameters between the input layer and output layer.

We also established a 2D fractional-order CNN-based classifier, consisting of a 2D spatial fractional-order convolutional layer, two-round kernel convolutional-maximum pooling layers, a flattening layer, and a fully connecting classification network, as seen in the structure in Table 1. In the classification layer, the fully connecting network was a back-propagation multilayer network, consisting of an input layer (with 625 input nodes), two hidden layers (with 168 nodes and 64 nodes in the 1st and 2nd hidden layers, respectively), and an output layer (with 3 output nodes). In the training stage, the gradient descent-based ADAM algorithm was used to adjust the connecting weighted parameters between the input layer and the output layer with the forward-pass and back-propagation processes, which were used to minimize loss function by using iterative computations, such as the binary cross-entropy function for multi-label classification [49,50]. In this study, we implemented the 2D fractional-order CNN-based classifier by using the open-source Tensorflow platform (Version 1.9.0) in the Python programming language [57,58]. For the training dataset with 500 feature patterns (290 tumor-free patterns and 210 tumor patterns), Figure 8a,b showed the training history curves for accuracy and loss value for 1000 training epochs in the training stage, as a blue real-line for the training curve and an orange real-line for the validation curve. It can be seen that the training history curve reached saturation over the 400 training epochs in the training stage; thus, a classification accuracy of 97% was obtained and was guaranteed to gradually reach the convergence condition. Finally, the results of the training convergence curve converged, and the value of loss function was 0.091, as seen in the training convergence curve in Figure 8b.

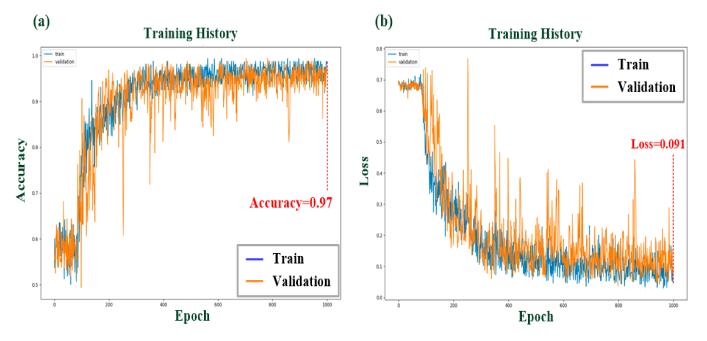

**Figure 8.** Training history curves for 2D fractional-order CNN-based classifier. (**a**) Training history of classifier's accuracy for 1000 training epochs; (**b**) Training history of loss value for 1000 training epochs.

In the recalling stage, for the 500 feature patterns, the experimental results of the classifier produced a visual confusion matrix for testing results, with the abnormal pattern yields TP (true positive) = 203 and FP (false positive) = 7 and the normal pattern yields TN (true negative) = 282 and FN (false negative) = 8 in Figure 9, which were used to compute the four evaluation indices of the classifier, including precision (%) = 96.70%, recall (%)

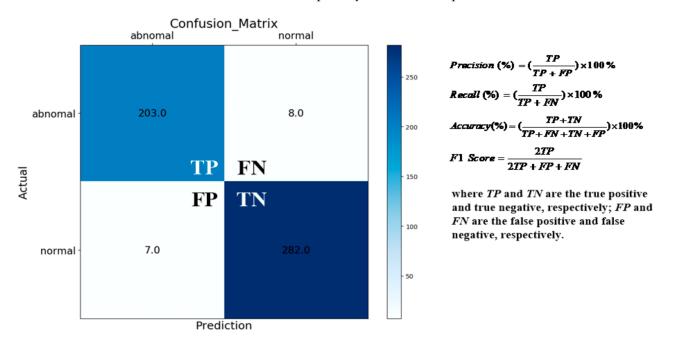

= 96.20%, accuracy (%) = 97.00%, and F1 score = 0.9640, respectively. Hence, the above criteria were evaluated to quantify the classifiers' performance.

Figure 9. Confusion matrix for classifier's testing results and formulas for the evaluation criteria.

For small-scaled databases, the cross-validation method was used in ML and DL for improving the model's classification performances when we did not have enough datasets to split the training, validation, and testing; through 10-fold ( $K_f = 10$ ) cross-validation tests, for each fold test, we randomly selected 200 feature patterns from datasets for training the both classifiers, and another 200 feature patterns for validating the classifier's performance. The experimental results of the 2D fractional-order CNN-based classifier were shown in Table 3, with an average precision of 95.90% (as the positive predictive value, PPV) and an average recall of 96.10% for identifying the feature patterns for tumor cases (B and M) and also accurately identifying the abnormality (TP), respectively; an average accuracy of 96.00% for correctly identifying the tumor-free feature patterns and tumor feature patterns; and an average F1 score of 0.9599 for evaluating the classifier's performance for accurately separating the normality from abnormality. For each fold test, the classifier's computations took an average of 330.0 s of CPU time to complete the tasks, including the training and testing stages. For the same cross-validation tests with 1D feature signals, as seen in Figure 10 (100 Nors, 50 Bs and 50 Ms), with the 2D spatial and 1D CNN-based classifier, the experimental results were shown in Table 4, with an average precision of 96.70% and an average recall of 96.13% for accurately identifying the tumor cases (TPs); an average accuracy of 96.40% for correctly identifying the normality and abnormality; and an average F1 score of 0.9641 was also greater than 0.9000, the higher the better, which indicated the classifier had a great potential prediction capability for quantifying the classifier model. In addition, the recall (%) as the index of PPV was also greater than 80.00%, which indicated the classifier had a predictive performance for identifying the abnormality (TP). Its pattern recognition scheme took an average of 0.6025 s of CPU time to identify the possible breast lesions. Hence, we recommend the use of the 2D spatial and 1D CNN-based classifier to automatically screen the presence of breast lesions on mammographic images in clinical applications.

Test Fold	Precision (%)	Recall (%)	Accuracy (%)	F1 Score
1	97.00 (TP: 97, FP: 3)	96.04 (TP: 97, FN: 4)	96.50	0.9652
2	96.00 (TP: 96, FP: 4)	95.04 (TP: 96, FN: 5)	95.50	0.9552
3	95.00 (TP: 95, FP: 5)	96.94 (TP: 95, FN: 3)	96.00	0.9596
4	95.00 (TP: 95, FP: 5)	95.96 (TP: 95, FN: 4)	95.50	0.9548
5	95.00 (TP: 95, FP: 5)	95.00 (TP: 95, FN: 5)	95.00	0.9500
6	96.00 (TP: 96, FP: 4)	96.00 (TP: 96, FN: 4)	96.00	0.9600
7	96.00 (TP: 96, FP: 4)	96.00 (TP: 96, FN: 4)	96.00	0.9600
8	96.00 (TP: 96, FP: 4)	96.97 (TP: 96, FN: 3)	96.50	0.9648
9	96.00 (TP: 96, FP: 4)	96.00 (TP: 96, FN: 4)	96.00	0.9600
10	97.00 (TP: 97, FP: 3)	97.00 (TP: 97, FN: 3)	97.00	0.9700
Average	95.90	96.10	96.00	0.9599

 Table 3. Experimental results for 2D fractional-order CNN-based classifier with the 10-fold cross-validation test.

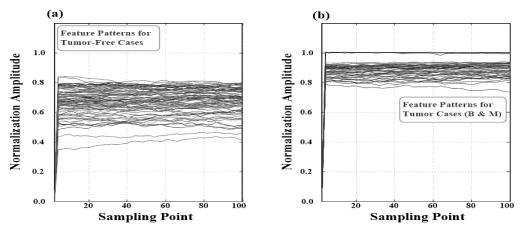

**Figure 10.** Feature signals for tumor-free and tumor cases. (**a**) Tumor-free cases (100 Nors); (**b**) Tumor cases (50 Bs and 50 Ms).

**Table 4.** Experimental results for 2D spatial and 1D CNN-based classifier with the 10-fold cross-validation test.

Test Fold	Precision (%)	Recall (%)	Accuracy (%)	F1 Score
1	97.00 (TP: 97, FP: 3)	96.04 (TP: 96, FN: 4)	96.50	0.9652
2	95.00 (TP: 95, FP: 5)	95.00 (TP: 95, FN: 5)	95.00	0.9500
3	97.00 (TP: 97, FP: 3)	97.00 (TP: 97, FN: 3)	97.00	0.9700

Test Fold	Precision (%)	Recall (%)	Accuracy (%)	F1 Score
4	97.00 (TP: 97, FP: 3)	95.10 (TP: 97, FN: 5)	96.00	0.9604
5	97.00 (TP: 97, FP: 3)	96.04 (TP: 97, FN: 4)	96.50	0.9652
6	96.00 (TP: 96, FP: 4)	97.96 (TP: 96, FN: 2)	97.00	0.9697
7	97.00 (TP: 97, FP: 3)	96.04 (TP: 96, FN: 4)	96.50	0.9652
8	97.00 (TP: 97, FP: 3)	95.10 (TP: 97, FN: 5)	96.00	0.9604
9	97.00 (TP: 97, FP: 3)	96.04 (TP: 96, FN: 4)	96.50	0.9652
10	97.00 (TP: 97, FP: 3)	97.00 (TP: 97, FN: 3)	97.00	0.9700
Average	96.70	96.13	96.40	0.9641

Table 4. Cont.

#### 3.3. Discussion

We developed the 2D spatial and 1D CNN-based classifier with mammographic image classification for screening the disease present in normality (Nor) or abnormality (B and M classes). For the MIAS image database [22,23], with the 10-fold cross-validation tests, as seen in Table 4, the experimental results indicated an average precision of 96.70%, average recall of 96.13%, average accuracy of 96.40%, and average F1 score of 0.9641 to quantify the classification performance for identifying the breast lesions. The performance of the proposed classifier was superior to that of the traditional 2D CNN-based classifier in design cycle, screening accuracy, parameters assignment (including convolutional masks and BPNN's network parameters), parameters adjustment, computational complexity level (iteration computations), and computational time. The BPNN's optimal parameters required determination by the ADAM algorithm in the training stage, and were updated by adjusting the network parameter, decay parameter, learning rate, and attenuation rate to minimize the error rate. Additionally, the classification methods, ML- and DL-based methods, were both used to carry out different classifier models for clinical/medical purposes, including breast density estimation, mass detection/mass segmentation, mammogram classification/breast lesions screening, and automated breast cancer detection [24–29,37,38,59–61], as seen in Table 5. ML was based on low-level image features, such as shapes, texture, and local key-point features [24,25,27,59,61], and the supervised ML-based models, such as SVM, ANN, and clustering methods [24,25,59], were used to establish various computer-aided vision classifiers. With the MIAS database, SVM and ANN methods had accuracy rates of 94% and 97.08% for mammogram classification and mass detection, respectively [24,25]. Clustering methods, such as K-means, fuzzy C-means, and GA-based feature selection algorithms [27,61], had accuracy rates of 91.18%, 94.12%, and 84.5% for mass segmentation and mammogram classification, respectively. However, the SVM and ANN required the manual labeled classes and the selected feature patterns to train the classifier, which also required the ongoing human participation and expert intervention to feed new training datasets and continuously model the purposed tasks. Hence, its model needed more datasets to feed the classifier and to confirm the accurate classification or correct response through the designers. In clinical application, over time, its model was able to handle the new dataset to retrain the classifier, resulting in inefficiencies to keep the classifier's performance, and it was not easy to make classifier adjustments on real-time application. Clustering methods (CM) [27,61] were unsupervised learning to help the classifier's complex tasks to deal with large, highly flexible, and unpredicated/unlabeled datasets. However, the CM had no

critical standard to evaluate the value of its results or understand whether the classifier's findings were accurate or useful.

 Table 5. Comparison of the cardiomegaly level screening methods.

Literature	Image Database	Method	Clinical/Medical Purpose
[24]	MIAS Image Database [22,23] (322 Mammographic Images, 161 Subjects)	SVM	Mammogram Classification Accuracy: 94%
[25]	MIAS Image Database [22,23] (322 Mammographic Images, 161 Subjects)	ANN	Mass Detection Recognition Rate: 97.08%
[27]	MIAS Image Database [22,23] (322 Mammographic Images, 161 Subjects)	Clustering Method: K-Means and Fuzzy C-Means	Mass Segmentation K-Means: 91.18% Fuzzy C-Means: 94.12%
[59]	IRMA Database [21] (11,000 X-ray images) DDSM Database [19] (2620 Enrolled Subjects)	SVM	Abnormality Detection IRMA: Sensitivity: 99%; Specificity: 99% DDSM: Sensitivity: 97%; Specificity: 96%
[60]	E-Da Hospital Image Database (5733 Mammographic Images, 1490 Subjects)	DNN-based Classifier	BI-RADS Classification (8 Classes) Sensitivity: 95.31%; Specificity: 99.15%; Accuracy: 94.22%
[61]	DDSM Database [19] (500 Images)	GA (Genetic Algorithm)-based Feature Selection Algorithm	BI-RADS 2–5 Classification (4 Classes) Accuracy: 84.5%; Positive Predictive Value: 84.4%; Negative Predictive Value: 94.8%; Matthews Correlation Coefficient: 79.3%
[37]	DDSM [19,62], INbreast [63], and MIAS [22,23] Database	TTCNN	Breast Cancer Diagnosis and Classification (1) For DDSM: Sensitivity: 99.19%; Specificity: 98.96%; Accuracy: 99.08% (2) For INbreast: Sensitivity: 97.68%; Specificity 95.99%; Accuracy: 96.82% (3) For MIAS: Sensitivity: 96.11%; Specificity: 97.03%; Accuracy: 96.57%
[38]	Collected by Department of Breast and Endocrine Surgery of Hallym University Sacred Heart Hospital [38] (1501 subjects, 2007–2015 years)	DenseNet-169, EfficientNet-B5	Automated Breast Cancer Detection (1) DenseNet-169: AUC = 0.952 ± 0.005; Mean Sensitivity: 87.0%; Mean Specificity: 88.4%; Mean Accuracy: 88.1% (2) EfficientNet-B5: AUC = 0.954 ± 0.020; Mean Sensitivity: 88.3%; Mean Specificity: 87.9%; Mean Accuracy: 87.9%
[26]	Private Hospital Image Database [26] (Mediolateral Oblique View: 1208 Images; Craniocaudal View: 1208 Images)	FCN Model	Breast Density Estimation Pearson's Rho Values: Mediolateral Oblique View: 0.81; Craniocaudal View: 0.79 DDSM: Dice Similarity Coefficient: 0.915 ± 0.03
[28]	DDSM Database [19] (2620 Enrolled Subjects)	Attention Dense—Unet Model	Mass Segmentation Sensitivity: 77.89%; Specificity: 84.69%; Accuracy: 78.38%
[29]	CBIS-DDSM Database [20]	Dense—Unet Model	Calcification Detection Sensitivity: 91.22%; Specificity: 92.01%; Accuracy: 91.47%; F1 Score: 0.9219
Proposed Method	MIAS Image Database [22,23] (322 Mammographic Images, 161 Subjects)	2D Spatial Fractional-Order Convolutional Process + Two-round 1D Convolutional Processes + GRA-based Fully Connected Network	Breast Lesions Screening (Normal, B, and M Classes) Precision: 96.70%; Recall: 96.13%; Accuracy: 96.40%; F1 Score: 0.9641

In contrast to the ML-based methods, the DL-based methods, such as TTCNN, Grad-CAM CNN, DNN (deep neural network), FCN (fully convolutional network), attention dense-Unet, and dense-Unet models [26-29,37,38,60], had more complex schemes to set up the classifiers with minimal expert interventions, which used the large volumes of unstructured datasets to train a classifier for classification or detection purposes. For example, TTCNN [37] comprised two convolutional layers (with  $5 \times 5$  kernel mask size, 16 and 32 kernel masks) and followed by the MP layers (with  $2 \times 2$  mask size, 16 and 32 MP masks), the 3rd convolutional layer (with  $3 \times 3$  kernel mask size, 64 kernel masks), and the fully connected layer (classification layer). With the DDSM [19,62], INbreast [63], and MIAS [22,23] databases, the TTCNN had accuracy rates of 99.08%, 96.82%, and 96.57% for breast cancer diagnosis and classification, respectively. The Grad-CAM-based CNN, including DenseNet-169 and EfficientNet-B5 [38], could detect malignant lesions in both craniocaudal and mediolateral oblique view images, which highlighted ROI with the red color-coded areas to indicate the positive region for identified suspicious lesions. This visualization manner could locate and identify the abnormalities from mammograms in case of mass or calcification. DenseNet-169 and EfficientNet-B5 had mean accuracy rates of 88.1% and 87.9% for automated breast cancer detection, respectively. Thus, these multiconvolutional-pooling layers were used to select the 2D features for improved image contrast (contrast adjustment), which limited the size of output patterns, and refined the classifier's recognition ability. However, the model's purpose and performance were required to continuously maintain the available training dataset, and the excessive multiconvolutional–pooling processes would decrease the position, orientation, and spatial relationships of the desired object.

ML-based methods could be rapidly established but might be limited in their results for their applications; and DL-based methods required more time to set up the model but could rapidly produce results and had promising classification accuracy with the multiconvolutional processes. In addition, their models required the resource of GPU hardware to perform the multiconvolutional–pooling processes and the classifier's training tasks.

Therefore, we integrated the 2D spatial and 1D CNN-based classifier to simplify the 2D multiconvolutional processes and computational complexity levels. In the classification layer, the GRA-based classifier had straightforward mathematic operations, without optimization/fine-tuning algorithms and iteration computations, to perform the training and pattern recognition tasks. Some advantages of the proposed classifier are shown below:

- The possible breast lesions' spatial and edge information could be enhanced by the II-based spatial convolutional process in the first convolutional layer, which helped to easily locate ROI and extract feature patterns from the original mammographic image;
- The suitable two-round 1D convolutional processes could quantify the different levels, which helped to preliminary separate the Nor from the B and M classes;
- The dimension of feature signals could be reduced by the 1D pooling process, which helped to overcome the classifier's overfitting problems in the training stage;
- The straightforward mathematic operations performed the training and pattern recognition tasks;
- The optimal parameters that were updated in the training stage did not require convergence condition assignment and parameters adjustment;
- The determination network parameters did not require complex iteration computations and optimization algorithms.
- The classification accuracy could be obtained in less computation time and was feasible to replace manual screening with specific expertise and experience.

#### 4. Conclusions

Routine imaging examinations, such as mammographic image and breast ultrasound imaging, can be used to early detect breast lesions for increased survival rates and then can help save lives. Mammography and breast ultrasound are both first-line manners for performing clinical examinations. However, breast ultrasound imaging has a poor screening capacity for small calcifications detection (as the earliest signs of breast cancer) and is required to combine with diagnostic mammography to evaluate the suspected breast lesions and changes in breast tissues. A breast ultrasound is an assistive tool for screening breast cancer and offers a visual guide for performing a biopsy. For a follow-up screening, with low-dose X-rays to view the breast tissue, where an abnormal screening mammogram is obtained, the clinicians or radiologists can capture more images to inspect suspicious lesions, such as calcifications or small tumors, as the earliest signs of breast cancer. Hence, based on mammographic image classification, the proposed 2D spatial and 1D CNN-based classifier could be directly used to screen breast lesions in clinical applications. In contrast to the ML- and DL-based methods [24–29,37,38,59–61], the proposed multilayer classifier had some advantages: (1) spatial convolutional process for enhancing the breast lesions' features; (2) two-round 1D convolutional processes for identifying the differences between normal and B/M classes; and (3) straightforward mathematic operations for performing the training and screening tasks. Through 10-fold cross-validation tests, we obtained promising results for screening breast lesions, with a high classifier mean F1 score (0.9641), precision (96.70%), and recall (96.13%) for separating the Nor from the B and M classes.

However, with the mammographic images, women had background tissue type (especially in Asians), such as higher breast density, which might affect the classification accuracy in mammographic images [38]. As lesions might be shadowed by dense tissues, such as dense breast or intermediate mixed-type breast density, AI-based methods might not identifyaccurately at the early stage, thus increasing patients' risk of developing breast cancer. The proposed screening model has overcome limitations, such as parameters assignment, parameters adjustment, iteration computation, and optimization algorithm requirements. Its training scheme has an adaptive capability to retrain the classifier with new image datasets in less computation time, such as clinical images, the DDSM database, or the INbreast database. Hence, new/special mammographic images were continuously considered for addition to the training datasets, which could rapidly retrain the classifier and maintain its intended medical purpose. Its pattern recognition scheme could be carried out as a computer-aided decision-making tool or a software in a medical device (SaMD) tool [64,65]. Therefore, we suggest the proposed automatic screening model could replace the traditional CNN methods for specific tasks requiring expertise and experience in medical image examinations, such as diagnostic mammogram, CT, and MRI, which will help to reduce the burden and to focus on follow-up decision making and medical strategies.

Author Contributions: Conceptualization: C.-H.L., C.-C.P. and C.-M.S.; analysis and materials: C.-H.L., H.-Y.L., P.-Y.C. and J.-X.W.; data analysis: C.-H.L., C.-C.P., C.-M.S. and H.-W.H.; writing—original draft preparation: C.-H.L., H.-Y.L., P.-Y.C. and J.-X.W.; writing—review and editing: C.-H.L., H.-Y.L., P.-Y.C. and J.-X.W.; supervision: C.-H.L., C.-C.P. and C.-M.S.; funding acquisition: C.-H.L. and P.-Y.C. All authors have read and agreed to the published version of the manuscript.

**Funding:** This work was supported by the Ministry of Science and Technology, Taiwan, under contract number: MOST 109-2635-E-167-001 and MOST 110-2221-E-167-033, duration: 1 August 2019–31 July 2022.

**Institutional Review Board Statement:** The enrolled data was also approved by the hospital research ethics committee and the Institutional Review Board (IRB), under protocol number: SRD-110044, and contract number: SCMH\_ IRB No: 1101206, 4 January 2022–3 January 2023, Show Chwan Memorial Hospital, Changhua, Taiwan.

Informed Consent Statement: Informed consent was obtained from all subjects involved in the study.

Data Availability Statement: Not applicable.

Conflicts of Interest: The authors declare no conflict of interest.

Abbreviatio	ns
CNN	Convolutional Neural Network
2D	Two-Dimensional
1D	One-Dimensional
ROI	Region of Interest
Nor	Normal
В	Benign
Μ	Malignant
GRA	Gray Relational Analysis
AI	Artificial Intelligence
ML	Machine Learning
DL	Deep Learning
MRI	Magnetic Resonance Imaging
CT	Computed Tomography
BI-RADS	Breast Imaging-Reporting and Data System
DDSM	Digital Database of Screening Mammography
MIAS	Mammographic Image Analysis Society
SVM	Support Vector Machine
ANN	Artificial Neural Network
FCN	Fully Convolutional Network
R-CNN	Region-based CNN
TTCNN	Transferable Texture Convolutional Neural Network
Grad-CAM	Gradient-Weighted Class Activation Mapping
GAP	Global Average Pooling
DNN	Deep Neural Network
СМ	Clustering Method
II	Integral Image
SAT	Summed Area Table
MP	Maximum Pooling
BPNN	Back-Propagation Neural Network
ADAM	Adaptive Moment Estimation Method
GPU	Graphics Processing Unit
TP	True Positive
FP	False Positive
TN	True Negative
FN	False Negative
PPV	Positive Predictive Value
SaMD	Software in a Medical Device

## References

- World Cancer Day 2021: Spotlight on IARC Research Related to Breast Cancer. 1965–2022. Available online: https://www.iarc. who.int/featured-news/world-cancer-day-2021/ (accessed on 24 July 2022).
- Ministry Health and Welfare, Taiwan. 2021. Cause of Death Statistics, 2022 Years. Available online: https://dep.mohw.gov.tw/ dos/lp-1800-113.html (accessed on 24 July 2022).
- Liu, Q.; Liu, Z.; Yong, S.; Jia, K.; Razmjooy, N. Computer-aided breast cancer diagnosis based on image segmentation and interval analysis. *Automatika* 2020, 61, 496–506. [CrossRef]
- Yassin, N.I.; Omran, S.; el Houby, E.M.; Allam, E.M. Machine learning techniques for breast cancer computer aided diagnosis using different image modalities: A systematic review. *Comput. Methods Programs Biomed.* 2018, 156, 25–45. [CrossRef] [PubMed]
- Hamidinekoo, A.; Denton, E.; Rampun, A.; Honnor, K.; Zwiggelaar, R. Deep learning in mammography and breast histology, an overview and future trends. *Med. Image Anal.* 2018, 47, 45–67. [CrossRef] [PubMed]
- Oza, P.; Sharma, P.; Patel, S.; Bruno, A. A bottom-up review of image analysis methods for suspicious region detection in mammograms. *J. Imaging* 2021, 7, 190. [CrossRef] [PubMed]
- 7. Surendiran, B.; Vadivel, A. Mammogram mass classification using various geometric shape and margin features for early detection of breast cancer. *Int. J. Med. Eng. Inform.* **2021**, *4*, 36–54. [CrossRef]
- Mammography-Breast Imaging Lexicon. Available online: https://radiologyassistant.nl/breast/bi-rads/bi-rads-formammographyand-ultrasound-2013#mammography-breast-imaging-lexicon (accessed on 30 September 2010).
- 9. Gemignani, M.L. Breast diseases. In Clinical Gynecologic Oncology; Elsevier: Amsterdam, The Netherlands, 2012; pp. 369–403.
- 10. Yerakly, F.; Tadele, A.K. Histopathologic patterns of breast lesions in Hawassa university comprehensive specialized hospital, Sidama Region, Ethiopia: A six-year retrospective study. *Clin. Oncol.* **2022**, *7*, 1–9.

- 11. Kamal, R.M.; Helal, M.H.; Mansour, S.M.; Haggag, M.A.; Nada, O.M.; Farahat, I.G.; Alieldin, N.H. Can we apply the MRI BI-RADSlexicon morphology descriptors on contrast-enhanced spectral mammography? *Br. J. Radiol.* **2016**, *89*, 1064. [CrossRef]
- Wedegärtner, U.; Bick, U.; Wörtler, K.; Rummeny, E.; Bongartz, G. Differentiation between benign and malignant findings on MR-mammography: Usefulness of morphological criteria. *Eur. Radiol.* 2001, *11*, 1645–1650. [CrossRef]
- Fernandes, S.L.; Rajinikanth, V.; Kadry, S. A hybrid framework to evaluate breast abnormality using infrared thermal images. IEEE Consum. Electron. Mag. 2019, 8, 31–36. [CrossRef]
- 14. Rajinikanth, V.; Satapathy, S.C. Segmentation of ischemic stroke lesion in brain MRI based on social group optimization and fuzzy-Tsallis entropy. *Arab. J. Sci. Eng.* **2018**, *43*, 4365–4378. [CrossRef]
- 15. Morris, E.A.; Comstock, C.E.; Lee, C.H. ACR BIRADS<sup>®</sup> magnetic resonance imaging. In *ACR BI-RADS<sup>®</sup> Atlas, Breast Imaging Reporting and Data System*; American College of Radiology: Reston, VA, USA, 2013.
- Sickles, E.; d'Orsi, C.; Bassett, L.; Appleton, C.; Berg, W.; Burnside, E.; Feig, S.; Gavenonis, S.; Newell, M.; Trinh, M. Acr bi-rads<sup>®</sup> mammogramphy. In ACR BI-RADS<sup>®</sup> Atlas Breast Imaging Reporting and Data System; American College of Radiology: Reston, VA, USA, 2013; Volume 5.
- Breast Imaging-Reporting and Data System (BI-RADS). Available online: https://radiopaedia.org/articles/breast-imaging-reporting-and-data-system-bi-rads?lang=us (accessed on 20 July 2021).
- Bruno, A.; Ardizzone, E.; Vitabile, S.; Midiri, M. A novel solution based on scale invariant feature transform descriptors and deep learning for the detection of suspicious regions in mammogram images. J. Med. Signals Sens. 2020, 10, 158–173.
- 19. Heath, M.; Bowyer, K.; Kopans, D.; Kegelmeyer, P.; Moore, R.; Chang, K.; Munishkumaran, S. Current status of the digital database for screening mammography. In *Digital Mammography*; Springer: Dordrecht, The Netherlands, 1998; pp. 457–460.
- Lee, R.S.; Gimenez, F.; Hoogi, A.; Miyake, K.K.; Gorovoy, M.; Rubin, D.L. A curated mammography data set for use in computer-aided detection and diagnosis research. *Sci. Data* 2017, *4*, 170177. [CrossRef]
- Oliveira, J.E.; Gueld, M.O.; Araújo, A.d.A.; Ott, B.; Deserno, T.M. Toward a standard reference database for computer-aided mammography. In *Medical Imaging 2008: Computer-Aided Diagnosis*; International Society for Optics and Photonics: Bellingham, WA, USA, 2008; Volume 6915, p. 69151Y.
- 22. Pilot European Image Processing Archive. The Mini-MIAS Database of Mammograms. 2012. Available online: http://peipa.essex.ac.uk/pix/mias/ (accessed on 24 July 2022).
- Mammographic Image Analysis Society. (MIAS) Database v1.21. 2019. Available online: https://www.repository.cam.ac.uk/ handle/1810/250394 (accessed on 24 July 2022).
- Vijayarajeswari, R.; Parthasarathy, P.; Vivekanandan, S.; Basha, A.A. Classification of mammogram for early detection of breast cancer using SVM classifier and Hough transform. *Measurement* 2019, 146, 800–805. [CrossRef]
- 25. Mahersia, H.; Boulehmi, H.; Hamrouni, K. Development of intelligent systems based on Bayesian regularization network and neuro-fuzzy models for mass detection in mammograms: A comparative analysis. *Comput. Methods Programs Biomed.* **2016**, *126*, 46–62. [CrossRef]
- Lee, J.; Nishikawa, R.M. Automated mammographic breast density estimation using a fully convolutional network. *Med. Phys.* 2018, 45, 1178–1190. [CrossRef]
- Kamil, M.Y.; Salih, A.M. Mammography images segmentation via Fuzzy C-mean and K-mean. Int. J. Intell. Eng. Syst. 2019, 12, 22–29. [CrossRef]
- Li, S.; Dong, M.; Du, G.; Mu, X. Attention dense-u-net for automatic breast mass segmentation in digital mammogram. *IEEE Access* 2019, 7, 59037–59047. [CrossRef]
- AlGhamdi, M.; Abdel-Mottaleb, M.; Collado-Mesa, F. Du-net: Convolutional network for the detection of arterial calcifications in mammograms. *IEEE Trans. Med. Imaging* 2020, 39, 3240–3249. [CrossRef]
- 30. Sarker, I.H. Machine learning: Algorithms, real-world applications and research directions. *SN Comput. Sci.* **2021**, *2*, 160. [CrossRef]
- Shelhamer, E.; Long, J.; Darrell, T. Fully convolutional networks for semantic segmentation. *IEEE Trans. Pattern Anal. Mach. Intell.* 2017, 39, 640–651. [CrossRef]
- 32. Xu, S.; Adeli, E.; Cheng, J.Z.; Xiang, L.; Li, Y.; Lee, S.W.; Shen, D. Mammographic mass segmentation using multichannel and multiscale fully convolutional networks. *Int. J. Imaging Syst. Technol.* **2020**, *30*, 1095–1107. [CrossRef]
- Sathyan, A.; Martis, D.; Cohen, K. Mass and calcification detection from digital mammogramsusing UNets. In Proceedings of the 2020 7th IEEE International Conference on Soft Computing & Machine Intelligence (ISCMI), Stockholm, Sweden, 14–15 November 2020; pp. 229–232.
- Agarwal, R.; Díaz, O.; Yap, M.H.; Lladó, X.; Martí, R. Deep learning for mass detection in full field digital mammograms. *Comput. Biol. Med.* 2020, 121, 103774. [CrossRef]
- Ben-Ari, R.; Akselrod-Ballin, A.; Karlinsky, L.; Hashoul, S. Domain specific convolutional neural nets for detection of architectural distortion in mammograms. In Proceedings of the 2017 IEEE 14th International Symposium on Biomedical Imaging, Melbourne, Australia, 18–21 April 2017; pp. 552–556.
- Zhang, Z.; Wang, Y.; Zhang, J.; Mu, X. Comparison of multiple feature extractors on Faster RCNN for breast tumor detection. In Proceedings of the 2019 8th IEEE International Symposium on Next Generation Electronics, Zhengzhou, China, 9–10 October 2019; pp. 1–4.

- 37. Maqsood, S.; Damaševičius, R.; Maskeliunas, R. TTCNN: A breast cancer detection and classification towards computer-aided diagnosis using digital mammography in early stages. *Appl. Sci.* **2022**, *12*, 3273. [CrossRef]
- Suh, Y.J.; Jung, J.; Cho, B.-J. Automated breast cancer detection in digital mammograms of various densities via deep learning. J. Presonalized Med. 2020, 10, 211. [CrossRef]
- Chen, P.-Y.; Sun, Z.-L.; Wu, J.-X.; Pai, C.C.; Li, C.-M.; Lin, C.-H.; Pai, N.-S. Photoplethysmo graphy analysis with Duffing–Holmes self-synchronization dynamic errors and 1D CNN-based classifier for upper extremity vascular disease screening. *Processes* 2021, 9, 2093. [CrossRef]
- Lin, C.-H.; Zhang, F.-Z.; Wu, J.-X.; Pai, N.-S.; Chen, P.Y.; Pai, C.-C.; Kan, C.-D. Posteroanterior chest X-ray image classification with a multilayer 1D convolutional neural network based classifier for cardiomegalylevel screening. *Electronics* 2022, *11*, 1364. [CrossRef]
- Chen, P.Y.; Zhang, X.-H.; Wu, J.-X.; Pai, C.C.; Hsu, J.-C.; Lin, C.-H.; Pai, N.-S. Automaticbreast tumor screening of mammographic images with optimal convolutional neural network. *Appl. Sci.* 2022, 12, 4079. [CrossRef]
- 42. Selvaraju, R.R.; Cogswell, M.; Das, A.; Vedantam, R.; Parikh, D.; Batra, D. Grad-CAM: Visual explanations from deep networks via gradient-based localization. *arXiv* 2016, arXiv:1610.02391.
- Viola, P.; Jones, M. Rapid object detection using a boosted cascade of simple features. In Proceedings of the 2001 IEEE Computer Society Conference on Computer Vision and Pattern Recognition, Kauai, HI, USA, 8–14 December 2001.
- 44. Ehsan, S.; Clark, A.F.; ur Rehman, N.; McDonald-Maier, K.D. Integral images: Efficient algorithms for their Computation and storage in resource-constrained embedded vision systems. *Sensors* **2015**, *15*, 6804. [CrossRef]
- Kasagi, A.; Tabaru, T.; Tamura, H. Fast algorithm using summed area tables with unified layer performing convolution and average pooling. In Proceedings of the 2017 IEEE International Workshop on Machine Learning for Signal Processing, Tokyo, Japan, 25–28 September 2017.
- 46. Pu, Y.-F.; Zhou, J.-L.; Yuan, X. Fractional differential mask: A fractional differential-based approach for multiscale texture enhancement. *IEEE Trans. Image Process.* **2010**, *19*, 491–511.
- Zhang, Y.; Pu, Y.-F.; Zhou, J.-L. Construction of fractional differential masks based on Riemann-Liouville definition. J. Comput. Inf. Syst. 2010, 6, 3191–3199.
- Lin, C.-H.; Wu, J.-X.; Li, C.-M.; Chen, P.-Y.; Pai, N.-S.; Kuo, Y.-C. Enhancement of chest X-ray images to improve screening accuracy rate using iterated function system and multilayer fractional-order machine learning classifier. *IEEE Photonics J.* 2020, 12, 1–19. [CrossRef]
- Sarrafa, F.; Nejadb, S.H. Improving performance evaluation based on balanced scorecard with grey relational analysis and data envelopment analysis approaches: Case study in water and wastewater companies. *Eval. Program Plan.* 2020, 79, 101762. [CrossRef] [PubMed]
- 50. Thanh, D.N.H.; Kalavathi, P.; Thanh, L.T.; Prasath, V.B.S. Chest X-ray image denoising using Nesterov optimization method with total variation regularization. *Procedia Comput. Sci.* 2020, 171, 1961–1969. [CrossRef]
- Lin, C.-H.; Wu, J.-X.; Kan, C.-D.; Chen, P.-Y.; Chen, W.-L. Arteriovenous shunt stenosis assessment based on empirical mode decomposition and 1D convolutional neural network: Clinical trial stage. *Biomed. Signal Process. Control* 2021, 66, 102461. [CrossRef]
- Zhang, X.-H. A Convolutional Neural Network Assisted Fast Tumor Screening System Based on Fractional-Order Image Enhancement: The Case of Breast X-ray Medical Imaging. Master's Thesis, Department of Electrical Engineering, National Chin-Yi University of Technology, Taichung City, Taiwan, 2021.
- 53. Chen, X.; Liu, S.; Sun, R.; Hong, M. On the convergence of a class of ADAM-type algorithms for non-convex Optimization. In Proceedings of the International Conference on Learning Representations, New Orleans, LA, USA, 6–9 May 2019.
- Parisi, G.I.; Kemker, R.; Part, J.L.; Kanan, C.; Wermter, S. Continual lifelong learning with neural networks: A review. *Neural Netw.* 2019, 113, 54–71. [CrossRef] [PubMed]
- 55. Zyout, I.; Abdel-Qader, I.; Jacobs, C. Embedded feature selection using PSO-kNN: Shape-based diagnosis of microcalcification clusters in Mammography. J. Ubiquitous Syst. Pervasive Netw. 2011, 3, 7–11. [CrossRef]
- 56. Houssein, E.H.; Emam, M.M.; Ali, A.A.; Suganthan, P.N. Deep and machine learning techniques for medical imaging-based breast cancer: A comprehensive review. *Expert Syst. Appl.* **2021**, *167*, 114161. [CrossRef]
- Yi-Chen Li, Y.-C.; Thau-Yun Shen, T.-Y.; Chien-Cheng Chen, C.-C.; Wei-Ting Chang, W.-T.; Po-Yang Lee, P.-T.; Chih-Chung Huang, C.-C. Automatic detection of atherosclerotic plaque and calcification from intravascular ultrasound Images by using deep convolutional neural networks. *IEEE Trans. Ultrason. Ferroelectr. Freq. Control.* 2021, 68, 1762–1772.
- 58. Abadi, M.; Barham, P.; Chen, J.; Chen, Z.; Davis, A.; Dean, J.; Devin, M.; Ghemawat, S.; Irving, G.; Isard, M.; et al. Tensorflow: A system for large-scale machine learning. In Proceedings of the 12th USENIX Symposium Operating Systems Design and Implementation, Savannah, GA, USA, 2–4 November 2016; pp. 265–283.
- Sharma, S.; Khanna, P. Computer-aided diagnosis of malignant mammograms using Zernike moments and SVM. J. Digit. Imaging 2015, 28, 77–90. [CrossRef]
- 60. Tsai, K.-J.; Chou, M.-C.; Li, H.-M.; Liu, S.-T.; Hsu, J.-H.; Yeh, W.-C.; Hung, C.-M.; Yeh, C.-Y.; Hwang, S.-H. A high-performance deep neural network model for BI-RADS classification of screening mammography. *Sensors* **2022**, *22*, 1160. [CrossRef]
- 61. Boumaraf, S.; Liu, X.B.; Ferkous, C.; Ma, X.H. A new computer-aided diagnosis system with modified genetic feature selection for BI-RADS classification of breast masses in mammograms. *BioMed Res. Int.* **2020**, 2020, 7695207. [CrossRef]

- 62. Heath, M.; Bowyer, K.; Kopans, D.; Moore, R.; Kegelmeyer, W.P. The digital database for screening mammography. In Proceedings of the 5th International Workshop on Digital Mammography, Toronto, ON, Canada, 11–14 June 2000; pp. 212–218.
- 63. Moreira, I.C.; Amaral, I.; Domingues, I.; Cardoso, A.; Cardoso, M.J.; Cardoso, J.S. INbreast: Toward a full-field digital mammographic database. *Acad. Radiol.* 2012, 19, 236–248. [CrossRef]
- Software as a Medical Device (SaMD). 2019. Available online: https://www.fda.gov/medical-devices/digital-health/softwaremedical-device-samd (accessed on 24 July 2022).
- SaMD N41. Software as a Medical Device (SaMD): Clinical Evaluation. 2017. Available online: http://www.imdrf.org/docs/ imdrf/final/technical/imdrf-tech-170921-samd-n41-clinical-evaluation\_1.pdf (accessed on 24 July 2022).