

OPEN ACCESS

EDITED AND REVIEWED BY José Carlos Menéndez, Complutense University of Madrid, Spain

RECEIVED 25 May 2023 ACCEPTED 01 June 2023 PUBLISHED 21 June 2023

CITATION

Ayaz M, Junaid M, Ullah F, Sadiq A, Shahid M, Ahmad W, Ullah I, Ahmad A and Syed N-i-H (2023), Corrigendum: GC-MS analysis and gastroprotective evaluations of crude extracts, isolated saponins, and essential oil from polygonum hydropiper L. Front. Chem. 11:1229054.

doi: 10.3389/fchem.2023.1229054

COPYRIGHT

© 2023 Ayaz, Junaid, Ullah, Sadiq, Shahid, Ahmad, Ullah, Ahmad and Syed. This is an open-access article distributed under the terms of the Creative Commons

Attribution License (CC BY). The use, distribution or reproduction in other forums is permitted, provided the original author(s) and the copyright owner(s) are credited and that the original publication in this journal is cited, in accordance with accepted academic practice. No use, distribution or reproduction is permitted which does not comply with these terms.

Corrigendum: GC-MS analysis and gastroprotective evaluations of crude extracts, isolated saponins, and essential oil from *polygonum hydropiper* L.

Muhammad Ayaz^{1*}, Muhammad Junaid¹, Farhat Ullah¹, Abdul Sadiq¹, Muhammad Shahid^{2,3}, Waqar Ahmad¹, Ihsan Ullah⁴, Ashfaq Ahmad^{1,3} and Nawazish-i-Husain Syed⁵

¹Department of Pharmacy, University of Malakand, Chakdara dir, Pakistan, ²Department of Pharmacy, University of Peshawar, Pakistan, ³Department of Pharmacy, Sarhad University of Information Technology, Peshawar, Pakistan, ⁴Department of Pharmacy, University of Swabi, Swabi, Pakistan, ⁵Department of Pharmacology, University College of Pharmacy, University of Punjab, Lahore, Pakistan

KEYWORDS

Polygonum hydropiper, Canavalia ensiformis, indophenol method, urease, ulcerogenesis, Proteus mirabilis

A Corrigendum on

GC-MS analysis and gastroprotective evaluations of crude extracts, isolated saponins, and essential oil from *polygonum hydropiper* L.

by Ayaz M, Junaid M, Ullah F, Sadiq A, Shahid M, Ahmad W, Ullah I, Ahmad A and Syed N-i-H (2017). Front. Chem. 5:58. doi: 10.3389/fchem.2017.00058

In the published article, there was an error in Figure 6. The correct figure and its caption appear below.

The authors apologize for this error and state that this does not change the scientific conclusions of the article in any way. The original article has been updated.

Ayaz et al. 10.3389/fchem.2023.1229054

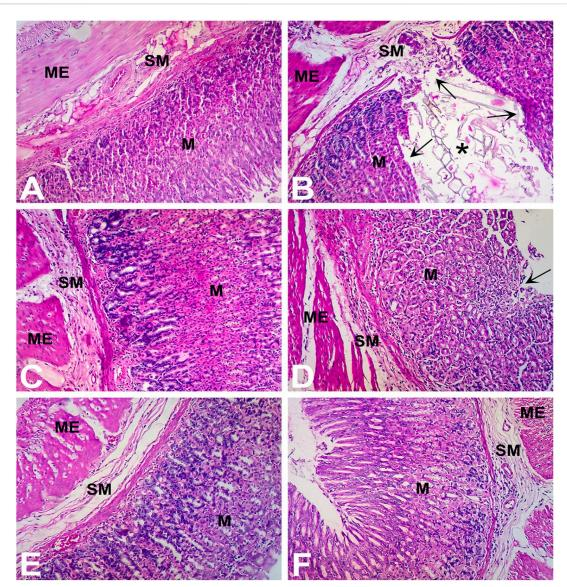

FIGURE 6
Gastroprotective effect of Ph.Cr extract in the aspirin induced ulcerogenesis in pylorus ligated rat model (H & E staining, ×100 original magnification) (n = 6 each). (A) Photomicrograph of a section of glandular portion of stomach from a vehicle treated control rat showing normal histological appearance of mucosa (M), submucosa (SM), and muscularis externa (ME). (B) Photomicrograph of a section of stomach glandular tissue from a rat treated with aspirin (200 mg/kg) showing disruption and erosion (arrows) of mucosa (M) which extend to the submucosa (SM) and muscularis externa (ME) along with necrotic debris visible in the lumen (asterisk) and base of the ulcer. Normal histoarchitecture of gastric mucosa (M), sub-mucosa (SM) and muscularis externa (ME) was observed in groups of rats treated with (C) positive control, ranitidine (50 mg/kg), (D) Ph.Cr extract at 100 mg/kg except for mild superficial shredding of surface mucosal epithelium (arrow), (E) Ph.Cr extract at 200 mg/kg, and (F) Ph.Cr extract at 400 mg/kg.

Publisher's note

All claims expressed in this article are solely those of the authors and do not necessarily represent those of their affiliated

organizations, or those of the publisher, the editors and the reviewers. Any product that may be evaluated in this article, or claim that may be made by its manufacturer, is not guaranteed or endorsed by the publisher.