

# EGFR Inhibitors and Cutaneous Complications: A Practical Approach to Management

Lauren M. Guggina · Andrew W. Choi · Jennifer N. Choi

Received: June 20, 2017 / Published online: September 26, 2017  
© The Author(s) 2017. This article is an open access publication

## ABSTRACT

Epidermal growth factor receptor inhibitors (EGFRIs) are increasingly being used for malignancies of epithelial origin. Though these therapies are better tolerated than conventional chemotherapy, they have unique side-effect profiles that are related to their mechanism of action. Given the function of the epidermal growth factor receptor in the skin, nails, and hair, dermatologic side effects are commonly seen with the use of EGFRIs. This review includes a practical approach to recognizing and treating the most common dermatologic side effects seen with EGFRIs, including papulopustular eruptions, nail changes, xerosis and pruritus, hair changes, mucositis, and radiation dermatitis exacerbations.

---

**CME content** This article has associated CME accreditation, valid until September 2018. Please follow this link to access the activity: <https://oncology.medicinematters.com/mmo1702/14216408>.

---

**Enhanced content** To view enhanced content for this article go to <http://www.medengine.com/Redeem/DEEBF06026A965E9>.

---

L. M. Guggina · A. W. Choi · J. N. Choi (✉)  
Department of Dermatology, Northwestern  
University, Chicago, IL 60611, USA  
e-mail: [Jennifer.choi@northwestern.edu](mailto:Jennifer.choi@northwestern.edu)

**Keywords:** Cutaneous side effects; Epidermal growth factor receptor; Mucositis; Papulopustular eruptions; Paronychia; Pruritus; Trichomegaly; Xerosis

## INTRODUCTION

Epithelial cancers are characterized by mutations in growth factors and growth factor receptors, giving them the potential for uninhibited cell proliferation, migration, and the promotion of angiogenesis [1]. Epidermal growth factor inhibitors (EGFRIs) are able to inhibit this signaling and treat many different cancers of epithelial origin.

There are two general classes of EGFRIs: anti-epidermal growth factor receptor (anti-EGFR) monoclonal antibodies (mAb) and small-molecule EGFR tyrosine kinase inhibitors (TKIs) [1, 2]. Anti-EGFR monoclonal antibodies include cetuximab, panitumumab, and necitumumab, which bind the extracellular EGFR inactive receptor, and inhibit the binding of other activating growth factors [1]. The small-molecule EGFR tyrosine kinase inhibitors include gefitinib and erlotinib, and inhibit EGFR signaling by binding the intracellular catalytic domain of the receptor, inhibiting phosphorylation and therefore blocking downstream receptor signaling [1]. Additional small-molecule TKI EGFR inhibitors exist which inhibit multiple receptors, including dual

kinase inhibitors of EGFR and human epidermal growth factor 2 (HER2); these agents include lapatinib, afatinib, and neratinib as well as the multikinase inhibitor vandetanib. EGFR inhibitors are currently approved to treat non-small-cell lung cancer, squamous-cell carcinoma of the head and neck, colorectal cancer, pancreatic cancer, and breast cancer [1, 3].

EGFRIs have proven to have fewer side effects overall and to be less toxic than conventional chemotherapy. Due to their targeted inhibition of growth factor receptors, the side effect profiles of EGFRIs are more specific and are not hematologic, in contrast to conventional chemotherapy [4]. Given the ubiquitous presence of EGFRs in basal cells of the epidermis, hair shaft, sebaceous glands, and the outer root sheath, the side-effect profiles include frequent dermatologic abnormalities [5, 6]. These skin toxicities risk the interruption, reduction, or cessation of these important cancer therapies, in addition to negatively affecting quality of life [7, 8]; therefore, it is important to understand how to recognize and effectively manage these side effects.

An EGFRi-induced rash correlates with better overall survival and progression-free survival in individuals treated with anti-EGFR mAbs and TKIs [9, 10]. Therefore, the presence of these eruptions has been shown to predict tumor response to therapy [10]. EGFRIs are ideally continued despite some skin toxicity, as the cutaneous side effects may be an indication of an effective response.

This study contains a thorough review of the current literature available regarding EGFRi cutaneous toxicities and their management. This article does not contain any new studies with human or animal subjects performed by any of the authors.

## PATHOPHYSIOLOGY OF EGFR INHIBITOR SKIN TOXICITIES

EGFRs are required for normal function of the skin and adnexal structures, so it is not surprising that anti-EGFRs induce frequent dermatologic abnormalities [6, 11]. EGFR receptors

are localized to basal cells of the epidermis, hair shaft, sebaceous glands, and the hair follicle outer root sheath [5]. EGFR signaling has been shown to be critical to the normal development of skin and hair in human and mouse models [4, 12, 13]. Though the pathophysiology of these eruptions has not been fully elucidated, abnormalities are thought to be due to alterations in EGFR signaling altering cell growth and the promotion of inflammation. As EGFR signaling is critical to normal skin development and regeneration, the inhibition of the EGFR has shown to compromise the integrity of the skin, subsequently causing a weakened stratum corneum, and ultimately leading to xerosis and fissuring of the skin [14].

Various signaling molecules have been suggested to play a role in the pathogenesis of cutaneous anti-EGFR actions, including interleukin-1 (IL-1), tumor necrosis factor alpha (TNF- $\alpha$ ), and interleukin-8 (IL-8) [11]. The inhibition of EGFR interrupts cell growth, leading to apoptosis, chemokine signaling, and inflammation [6, 15]. Ultimately, the inhibition of EGFRs causes increased inflammation in the skin and adnexal tissues and thus the various inflammatory side effects we see with EGFR inhibitor use, including papulopustular eruptions and paronychia.

Infections do not appear to be the drivers of the initiation of papulopustular eruptions or paronychia, but the disruption of the skin barrier can lead to secondary infections as a result [16]. Notably, 38% of individuals with these EGFRi-induced eruptions developed secondary bacterial or viral infections in a retrospective study, most frequently with *Staphylococcus aureus* in 22.6% [17]. These infections may play a role in the late presentations of these eruptions. Studies of erlotinib have shown impairment of the innate immune system activating signaling [15]. Patients receiving EGFRIs have also demonstrated higher densities of demodex in skin affected by papulopustular reactions [18], which is possibly due to impaired host defense mechanisms, and may contribute to the rosacea-like pattern of the typical EGFRi-induced papulopustular eruption.

Given the predisposition for papulopustular eruptions to the face and V-shaped area of the

chest, is it also hypothesized that ultraviolet (UV) radiation is thought to likely play a role in predisposition to EGFR inhibitor side effects. EGFR has found to be upregulated in keratinocytes with UV exposure [6], and EGFR inhibitors have also been shown to increase the risk and severity of radiation-induced dermatitis [19, 20]. Notably, however, there has not been any proven benefit of sunscreen to prevent EGFR-induced rash [21]. Further study is obviously needed to better fully elucidate the pathomechanisms behind EGFR inhibitor side effects.

## EPIDEMIOLOGY AND CLINICAL PRESENTATION

Cutaneous complications are the most frequent adverse side effects of EGFR inhibitors, occurring in up to 90% of patients treated with cetuximab therapy, with grade 3–4 adverse events occurring in 11–18% of treated individuals [22, 23]. The most common dermatologic adverse events caused by EGFR inhibitors include characteristic papulopustular eruptions, dry and itchy skin, hair changes, mucositis, nail changes, and photosensitivity [11]. Diagnoses are primarily clinical, with typical timing and clinical presentations as described below.

The papulopustular eruptions, also referred to as acneiform or acne-like eruptions, are the earliest and most common side effects, typically occurring in the first 2–4 weeks of therapy and affecting 20–80% of patients treated with anti-EGFR therapy [22–25]. The rates of both cutaneous adverse events and papulopustular eruptions due to anti-EGFR therapy tend to be higher with the mAbs than the TKIs, typically occurring in >70% of the individuals treated with mAbs [22]. Additionally, mAbs tend to cause more severe grade 3–4 eruptions (9–10%) than TKIs do (2–4%) [22]. These eruptions are characterized by tender, pruritic, erythematous papules and pustules, favoring areas with high densities of sebaceous glands, including the face, scalp, chest, and upper back (Fig. 1a, b) [25]. Though these eruptions have frequently been described as acneiform or acne-like, in contrast to acne, there are no comedones,

itching is a dominant symptom, they improve with topical steroids, and they do not improve with topical retinoids [26].

Nail changes are frequently observed as side effects of EGFRIs, with a reported incidence of 17.2% in a recent meta-analysis [27]. These nail changes include paronychia and pyogenic granuloma-like lesions, with erythema and tenderness of the skin adjacent to the nail (Fig. 2) [28]. Other changes include brittle, thin nails that easily break, as well as onycholysis, with detachment of the nail from the nail bed, and discolored nails due to involvement of the nail matrix (Fig. 3) [11, 28]. These changes can cause significant discomfort for patients as well as interfering with normal activities of daily living due to nail dysfunction.

Xerosis (dry skin) and pruritus are frequent and often significantly bothersome side effects of EGFRIs. These two findings are often clinically interrelated. The xerosis often resembles atopic dermatitis and can have an eczema craquelé (“dried riverbed”) appearance (Fig. 4). Xerosis can rarely be complicated by both bacterial infections and reactivation of the herpes simplex virus [29]. Xerosis can also lead to fissuring of the skin with significant associated pain. In a recent study assessing the impact of EGFR-related dermatologic events on quality of life, xerosis, and pruritus were found to be most significant adverse events reported [30]. All-grade pruritus occurred in 17–58% of EGFR-treated patients, with the highest frequency occurring in those treated with panitumumab [31, 32].

Hair changes are also frequently seen with prolonged EGFR therapy (>1–2 months). Patients can develop mild hair loss and changes in hair texture, as well as patchy hair loss in both scarring and non-scarring patterns [33, 34]. Typically, non-scarring hair loss improves after cessation of therapy [25]. Eyelashes can develop trichomegaly, in which they become lengthened, in conjunction with becoming more coarse, curly, and thickened, occasionally causing blepharitis (Fig. 5) [35, 36]. Eyebrow poliosis has also been reported, with loss of eyelash pigment and subsequent white hair development [37, 38]. Hirsutism is also



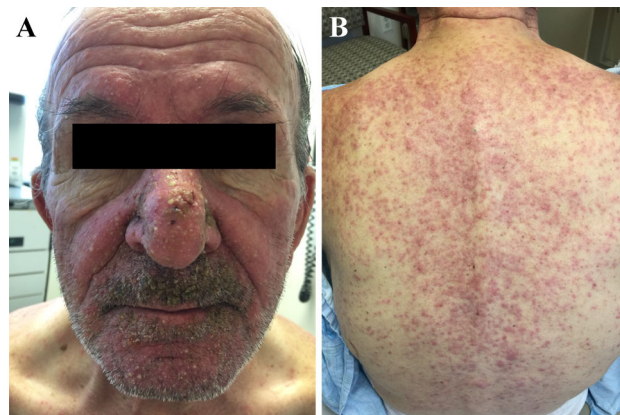

**Fig. 1 a** A typical papulopustular eruption caused by EGFRi therapy, with erythematous papules and pustules focused in the centropalpebral region. On closer examination,

comedones are notably absent. **b** Erythematous papules and pustules involving the upper back



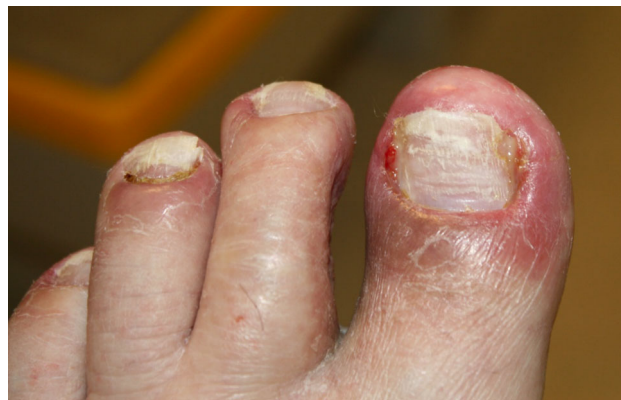

**Fig. 2** An example of EGFRi-induced paronychia with periungual erythema, swelling, purulent drainage, and excess granulation tissue



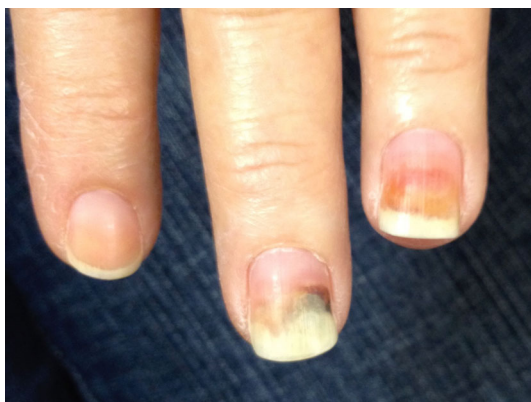

**Fig. 3** EGFRi-induced distal onycholysis and subungual hemorrhage



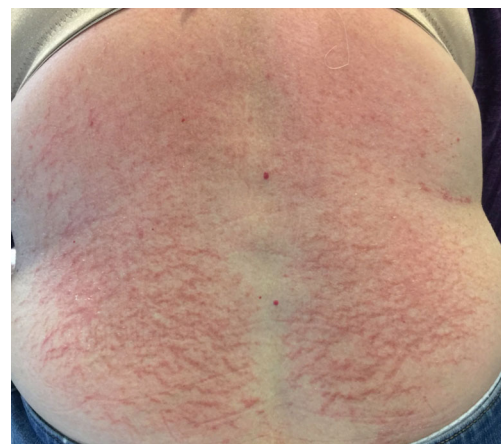

**Fig. 4** Significant xerosis with asteatotic eczematous eruption subsequent to EGFRi therapy





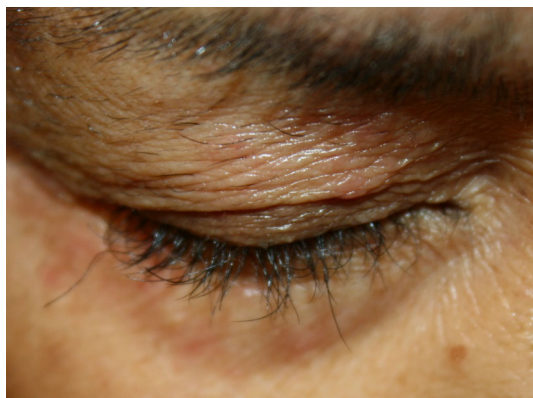

**Fig. 5** Trichomegaly due to EGFRi therapy

seen, with the excessive hair growth typically occurring on the face [25].

Oral, ocular, and genital mucositis can also be seen with EGFR therapy. Patients may experience multiple oral ulcers or apthae as a consequence of EGFRi therapy (Fig. 6) [16]. It is always important to culture these ulcers for the herpes simplex virus and varicella zoster virus to rule out an infectious etiology. Dry mouth and geographic tongue can also occur [16]. Eye involvement with keratitis and conjunctivitis can occur, and the genital mucosa can be involved, leading to vulvovaginitis and balanitis [11].

Photosensitive eruptions have been observed as a side effect of EGFRi therapy. Interestingly,



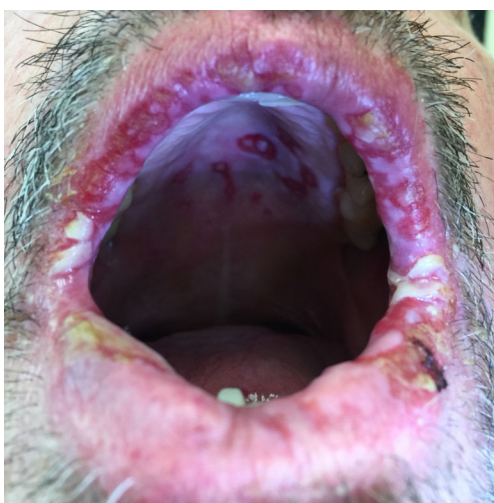

**Fig. 6** Significant oral mucositis due to EGFRi therapy with numerous erosions

**Table 1** NCI CTCAE v.4

Grade 1	Mild; asymptomatic or mild symptoms; clinical or diagnostic observations only; intervention not indicated
Grade 2	Moderate; minimal, local or noninvasive intervention indicated; limiting age-appropriate instrumental ADL
Grade 3	Severe or medically significant but not immediately life-threatening; hospitalization or prolongation of hospitalization indicated; disabling; limiting self-care ADL
Grade 4	Life-threatening consequences; urgent intervention indicated
Grade 5	Death related to AE

*ADL* activities of daily living, *BSA* body surface area, *NCI CTCAE* National Cancer Institute Common Terminology Criteria for Adverse Events

the typical papulopustular eruption tends to favor sun-exposed areas, such as the face and V of the chest [39]. Additionally, radiation dermatitis can be exacerbated or enhanced by concurrent EGFRi therapy and radiation therapy [19, 20, 40].

Fortunately, with EGFRi therapy, severe drug eruptions such as Stevens–Johnson syndrome (SJS) and toxic epidermal necrolysis (TEN) are exceedingly rare, but they have been reported [41, 42]. In a large meta-analysis of 8998 patients treated with EGFRi, there were no cases of mortality due to rash.

## MANAGEMENT OF EGFR-INDUCED CUTANEOUS TOXICITIES

Our management strategies are designed to prevent dose reduction or cessation of cancer therapies. However, for high-grade (grade 4) reactions and any severe life-threatening reactions, dose reduction or cessation is often necessary. When approaching therapies for these reactions, it is first helpful to understand the

**Table 2** Dermatologic toxicity management: papulopustular eruptions

Grade	Clinical	Treatment	Level of evidence
Preventative		Topical emollients, topical steroids (class VII), sunscreen (SPF > 30), systemic antibiotics (tetracyclines)	IB [46]
Grade 1	<10% BSA involved	Topical antibiotic; topical steroid (class VI, VII)	III [54, 55]
Grade 2	10–30% BSA involved; psychosocial impact; limiting instrumental ADL	Oral antibiotic (tetracycline)	IB [48]
Grade 3	>30% BSA involved; limiting self-care ADL; associated with local superinfection	Oral antibiotic	IB [46]
		Oral isotretinoin	III
		High-potency class I–II topical steroids	[56, 57, 68, 69]
		Systemic corticosteroids	IV [25]
		Aluminum acetate astringent soaks for crusting	IV [70, 71]
Grade 4	Involvement of any % BSA; associated with extensive superinfection; life-threatening consequences	Consider dose reduction or holding chemotherapy	IV
		Consider dose reduction or holding chemotherapy	III [54, 55, 72]
		Consider dose reduction or holding chemotherapy	III [54, 55]

Levels of evidence are as follows: *IA* evidence from meta-analysis of randomized controlled trials, *IB* evidence from at least one randomized controlled trial, *IIA* evidence from at least one controlled study without randomization, *IIB* evidence from at least one other type of quasi-experimental study, *III* evidence from non-experimental descriptive studies, such as comparative studies, correlation studies, and case–control studies, and *IV* evidence from expert committee reports or opinions or clinical experience of respected authorities, or both

*ADL* activities of daily living, *BSA* body surface area, *SPF* sun protection factor

grading of these reactions. The most common grading system for EGFR-related adverse events is the National Cancer Institute Common Terminology Criteria for Adverse Events, version 4.0 (NCI CTCAE v4.0) (Table 1). General recommendations for all individuals undergoing treatment with EGFRIs should include gentle and dry skin care recommendations, as well as adequate sun protection. A cross-sectional survey study concluded that individuals undergoing cancer therapy may benefit from fewer complications by avoiding prolonged hot showers, which should be a part of general dry skin care prevention recommendations [43]. Patients should be advised to use a daily

moisturizer, with creams favoured over lotions, as well as sunblock with a sun protection factor (SPF) of at least 30. Any skin care products should be unscented and detergents that are used to wash clothes should be scent-free and dye-free [11, 44].

### Papulopustular Eruptions

When approaching therapy for papulopustular eruptions (see Table 2), one should consider a prophylactic treatment approach, especially with the use of mAb EGFRIs (cetuximab and panitumumab), which have a high reported incidence of papulopustular eruptions.

Prophylaxis with doxycycline 100–200 mg daily or minocycline 100 mg daily for  $\geq 8$  weeks should be considered if there are no significant contraindications [44]. Prophylactic treatment with tetracycline, minocycline, or doxycycline has been shown to decrease the frequency of grade 2–3 papulopustular eruptions and to improve quality-of-life scores in multiple randomized control trials [26, 45–50], though there are two trials that show a lack of significant benefit [51]. Additionally, a recent RCT has shown a reduction in grade 3 eruptions with both prophylactic therapy and grade-specific reactive therapy, without no significant difference between them [48]. While prophylactic therapy with tetracycline-class antibiotics has generally been shown to reduce the severity of papulopustular skin reactions, it does not necessarily reduce the number of patients affected overall [45, 51] and is not associated with an improved survival benefit [52]. Importantly, tetracycline therapy does not appear to negatively affect tumor response to EGFR therapy [48, 50, 52], and in fact may have beneficial antitumor effects [48, 53].

Treatment of symptomatic papulopustular eruptions depends on the patient's presentation and symptomatology. If the EGFRi needs to be continued, we recommend a treatment algorithm based on the grade of the papulopustular eruption. For grade 1–2 eruptions, treatment should include a topical antibiotic (ex. clindamycin 1% lotion) and a topical steroid of class VI or VII (ex. desonide 0.05% cream, hydrocortisone 2.5% cream; solution or lotion formulations are useful for the scalp) [25, 54, 55]. Itching associated with these eruptions can be managed with topical steroids and antihistamines (ex. cetirizine, fexofenadine, hydroxyzine) [32].

For a grade 2 rash, or a grade 1 rash that has not improved with topical therapy alone, we recommend starting a class VI topical steroid (ex. desonide 0.05% cream) along with an oral tetracycline antibiotic (ex. doxycycline 100 mg twice daily or minocycline 100 mg twice daily). If the eruption contains pustules, we strongly recommend that a swab be taken of one or more of the pustules and sent for bacterial culture. Occasionally, there will be bacterial growth that shows resistance to the tetracycline class of

antibiotics. In such cases, a first-generation oral cephalosporin (ex. cephalexin) or trimethoprim/sulfamethoxazole can be used to treat the papulopustular eruption if the bacterial growth shows sensitivity to these classes of antibiotics. It should also be noted that it is important to rule out concurrent viral infections, such as herpes simplex virus, if clinically indicated. Treatment with tetracycline antibiotics improved papulopustular eruptions, including most  $\geq$  grade 2 eruptions, in multiple nonrandomized control trials, usually after 1–4 weeks of therapy [22]. Generally, we recommend treatment for 4 weeks until assessing the response to therapy. For grade 3–4 eruptions, or those that are not responding to first-line therapy, a dermatology consultation should be considered. For grade 3 eruptions, high-potency class I–II topical steroids (ex. clobetasol 0.05% cream, fluocinonide 0.05% cream) can be used for short periods of time, in combination with oral antibiotics, with good efficacy. Alternate treatment options include isotretinoin, and dose reduction should be considered with grade 3–4 eruptions refractory to oral antibiotic therapy [25, 56, 57]. If initiating isotretinoin therapy, all tetracycline antibiotics should be discontinued given the increased risk of pseudotumor cerebri with both medications [58].

In the case that excessive or confluent crusting occurs on top of the papulopustular eruption, as can be seen on the scalp or face, a clinical pearl is to use compresses or wet dressings using aluminum acetate astringent solution. This solution can be found over-the-counter as a powder packet and is ready to use when mixed with water. The patient is instructed to soak a clean, soft cloth in the solution and apply it onto the affected areas for 15 min. The topical steroid cream or solution can then be applied directly onto the skin after the compress is removed, with repeated applications twice a day until improvement is noted.

### Nail Changes

Treatment for nail changes associated with EGFRi (see Table 3) should start with preventative measures. It is important to encourage

**Table 3** Dermatologic toxicity management: paronychia

Grade	Clinical	Treatment	Level of evidence
Preventative		Keep hands and feet dry, gentle skin care, avoid nail trauma and injury, nail lacquers	IV [28, 70, 73, 74]
		Prophylactic emollients, sunscreen, hydrocortisone 1%, doxycycline	IIB [46]
Grade 1	Mild; asymptomatic or mild symptoms	Warm water or vinegar soaks, potent topical corticosteroid and antimicrobials	III [73, 75] III [76]
		Topical adapalene 0.1%	
Grade 2	Moderate; limiting appropriate instrumental ADL	Add systemic antimicrobials; tetracyclines or culture driven	III [59, 70, 77, 78]
Grade 3	Severe; disabling, limiting ADL	Systemic antimicrobials as previously noted	III [59, 70, 77, 78]
		Add silver nitrate for excess granulation tissue	III [73, 79]
		Consider holding dose of EGFRi	III [73]

Levels of evidence are as follows: *IA* evidence from meta-analysis of randomized controlled trials, *IB* evidence from at least one randomized controlled trial, *IIA* evidence from at least one controlled study without randomization, *IIB* evidence from at least one other type of quasi-experimental study, *III* evidence from non-experimental descriptive studies, such as comparative studies, correlation studies, and case-control studies, and *IV* evidence from expert committee reports or opinions or clinical experience of respected authorities, or both

*ADL* activities of daily living

gentle skin care for the hands and avoidance of trauma and manipulation of the nails and periungual area. This includes the avoidance of biting, manicuring, cutting cuticles, or otherwise traumatizing the area [28]. For brittle nails, the use of nail lacquers can prevent dehydration of the nail and give added strength; both hydroxypropyl chitosan and polyurethane 16% are non-drug lacquers that are FDA-approved for this use [28]. Additionally, over-the-counter biotin supplements may be beneficial for added nail strength. Paronychia is initially not infectious, but persistent inflammation may be a sign of infection with organisms such as *Staphylococcus aureus* and *Candida albicans* [59]. Therefore, it is always important to culture the affected area if infection is suspected, particularly in the presence of pustular exudate. Initial treatment of paronychia should include antiseptic soaks (ex. dilute vinegar soaks) and antibacterial solutions as well as a potent topical steroid cream or ointment daily if

there is not clear infection. We also recommend the use of oral antibiotics for more severe involvement [28, 59]. For excess granulation tissue, or pyogenic granuloma-like lesions, various topical treatment modalities can be used, including silver nitrate, topical steroids, liquid nitrogen, and electrodesiccation [28].

### Xerosis

Xerosis (dryness of the skin) is a common side effect caused by EGFRi therapy, occurring in up to 35% of individuals [60]. This side effect can be very bothersome, given the resultant itching, fissuring with associated pain, or even bacterial or rarely herpes simplex virus super infection [61]. Xerosis and pruritus are graded separately for severity in the NCI-CTCAE v.4.0, though these cutaneous adverse events often occur simultaneously. Xerosis with any associated pruritus is  $\geq$  grade 2. For xerosis, we recommend good dry skin care measures, including avoiding



**Table 4** Dermatologic toxicity management: other side effects

Side effect	Clinical	Treatment	Level of evidence
Xerosis	Dryness	Use bland emollients and keratolytics (urea, ammonium lactate, salicylic acid, or lactic acid), avoid hot showers, avoid abrasive soaps	III [61, 62, 80],
	Fissuring		IIB [46]
Pruritus	Prevention	Emollients, hydrocortisone 1%, sunscreen, doxycycline	IIB [26, 46]
	Grade 1	Topical steroids of class IV–V strength	III [25]
	Grade 2	Oral antihistamines	III [25]
	Grade 3	Oral steroids	III [25]
		Oral gabapentin	III [25]
	Consider dose reduction/cessation if refractory	III [25, 32, 62, 81]	
Hypertrichosis	Trichomegaly	Eyelash trimming	III [36, 62]
	Hirsutism	Eflornithine	IV [70]
	Alopecia	Laser hair reduction	IV [70]
Minoxidil 5%		IV [70]	
Mucositis	Aphthae	Topical steroids	IV [25]
	Erosions	Antiseptic washes	IV [25]
	Geographic tongue	Anesthetic washes	IV [46]
Photosensitivity	Telangiectasias	Strict sun precautions (hats, SPF > 30)	III [39]
	Hyperpigmentation	Laser (PDL)	IV [11]
	Photosensitive eruption	Bleaching agents	IV [11]

Levels of evidence are as follows: *IA* evidence from meta-analysis of randomized controlled trials, *IB* evidence from at least one randomized controlled trial, *IIA* evidence from at least one controlled study without randomization, *IIB* evidence from at least one other type of quasi-experimental study, *III* evidence from non-experimental descriptive studies, such as comparative studies, correlation studies, and case–control studies, and *IV* evidence from expert committee reports or opinions or clinical experience of respected authorities, or both

*ADL* activities of daily living, *SPF* sun protection factor, *PDL* pulsed dye laser

hot prolonged showers and using a moisturizing cream twice daily (Table 4) [62]. Additionally, if there is significant scale, creams with urea, ammonium lactate, salicylic acid, or lactic acid can be used [32].

**Pruritus**

For pruritus (Table 4) that is associated with either xerosis or other EGFRi eruptions, the

most important first step is treating the underlying dermatosis. Next, management can be tailored to the grade of severity of involvement. For grade 1 pruritus, the use of topical steroids of class IV–V in creams or ointments twice daily (ex. triamcinolone 0.1% cream) or a topical antipruritic (pramoxine 1%, menthol 0.5%) is indicated. For grade 2 pruritus, we recommend adding oral antihistamines (cetirizine, hydroxyzine) to help with itching. For grade 3 pruritus,

consider adding oral steroids (0.5 mg/kg daily) or gabapentin/pregabalin, and finally, if these treatments do not work after 1–2 weeks, we recommend considering dose reduction or stopping therapy [32]. Additionally, aprepitant shows promise for the treatment of EGFRi pruritus through neurokinin-1 receptor inhibition [63, 64]. Consulting a dermatologist for severe or persistent pruritus is also recommended, as phototherapy with narrowband ultraviolet B (NB-UVB) light can also be used as a tool to treat pruritus.

### Hair Changes

For trichomegaly (Table 4) of the eyelashes with EGFRi use, trimming of the eyelashes may be necessary to prevent keratitis and blepharitis. It also helps to brush hair frequently if it is newly kinky or curly [11]. Additionally, trimming of the eyelashes is often required for comfort during EGFRi therapy [36]. For facial hypertrichosis or unwanted hair, eflornithine topically daily can be used. Patients can also consider laser hair removal or electrolysis for permanent hair removal. For non-scarring alopecia, a trial of topical minoxidil 5% daily for women and twice daily for men can be used. Patients frequently prefer the foam formulation over the solution due to ease of use, and it is necessary to wait at least 6 months to see any results with use. This is based on expert consensus and the success of non-scarring alopecia treatment in the general population [25]. For scarring alopecia, we recommend early patient referral to a dermatologist, as initiation of a class I–II topical steroid solution, foam, or lotion daily for the scalp may be considered [25].

### Mucositis

Oral mucositis (Table 4) is an uncommon side effect of EGFRi therapy, occurring with much less frequency than in conventional chemotherapy. Given the relatively low frequency of occurrence, therapy for EGFRi-induced mucositis has not been well studied. Recommendations for treatment are extrapolated from treatment studies of mucositis

induced by alternate chemotherapy agents. For oral mucositis, typical therapies include topical steroid gels or pastes, antiseptic washes, or anesthetics [25]. For persistent eye irritation, ophthalmology should be consulted to prevent significant ocular side effects [65].

### Photosensitivity

A role of sun exposure in worsening EGFRi-induced eruptions is likely given the predisposition for the papulopustular eruption to affect the face and V-shaped area of the chest (Table 4). We regularly encourage our patients to use a sunblock with SPF >30 as well as to practice sun avoidance. Interestingly, however, no clear benefit of sunscreen was observed in a placebo-controlled trial [21]. Further studies are therefore needed to fully understand the relationship between sun exposure and EGFRi-associated eruptions.

### Radiation Dermatitis

Notably, radiation-induced dermatitis (RID) induced by cetuximab behaves differently than radiation dermatitis from radiation therapy alone. We recommend good dry skin care and avoidance of unnecessary trauma. Corticosteroid creams are not recommended as preventative therapy, but are recommended for treatment as a response to RID. Hydrocolloid dressings and other advanced dressings can be used as preventative measures for RID. Topical or systemic antibiotics should be used if superinfection is suspected. For grade IV involvement, the radiation or cetuximab dose should be held or reduced, and a wound care specialist should be consulted [66]. For radiation-induced dermatitis, a meta-analysis has shown a reduction in the risk of radiation dermatitis by 87% with Wobe-Mugos E (composed of the proteolytic enzymes papain 100 mg, trypsin 40 mg, and chymotrypsin 40 mg) compared to no medication, but the use of this medication specifically for EGFRi-exacerbated RID has not been studied [67].

For any severe suspected drug eruption, a dermatologist should be consulted.

## ACKNOWLEDGEMENTS

No funding or sponsorship was received for this study or the publication of this article. All named authors meet the International Committee of Medical Journal Editors (ICMJE) criteria for authorship for this manuscript, take responsibility for the integrity of the work as a whole, and have given final approval for the version to be published.

**Disclosures.** Lauren Guggina: Dr. Guggina has no relevant financial relationships to disclose. Andrew Choi: Dr. Choi has no relevant financial relationships to disclose. Jennifer Choi: Dr. Choi has no relevant financial relationships to disclose.

**Compliance with Ethics Guidelines.** This article does not contain any new studies with human or animal subjects performed by any of the authors.

**Open Access.** This article is distributed under the terms of the Creative Commons Attribution-NonCommercial 4.0 International License (<http://creativecommons.org/licenses/by-nc/4.0/>), which permits any noncommercial use, distribution, and reproduction in any medium, provided you give appropriate credit to the original author(s) and the source, provide a link to the Creative Commons license, and indicate if changes were made.

## REFERENCES

1. Ciardiello F, Tortora G. EGFR antagonists in cancer treatment. *N Engl J Med*. 2008;358(11):1160–74.
2. Harari PM, Allen GW, Bonner JA. Biology of interactions: antiepidermal growth factor receptor agents. *J Clin Oncol*. 2007;25(26):4057–65.
3. Nolting M, Schneider-Merck T, Trepel M. Lapatinib. *Recent Results Cancer Res*. 2014;201:125–43.
4. Hynes NE, Lane HA. ERBB receptors and cancer: the complexity of targeted inhibitors. *Nat Rev Cancer*. 2005;5(5):341–54.
5. Green MR, Couchman JR. Differences in human skin between the epidermal growth factor receptor distribution detected by EGF binding and monoclonal antibody recognition. *J Invest Dermatol*. 1985;85(3):239–45.
6. Lacouture ME. Mechanisms of cutaneous toxicities to EGFR inhibitors. *Nat Rev Cancer*. 2006;6(10):803–12.
7. Rosen AC, et al. Impact of dermatologic adverse events on quality of life in 283 cancer patients: a questionnaire study in a dermatology referral clinic. *Am J Clin Dermatol*. 2013;14(4):327–33.
8. Osio A, et al. Cutaneous side-effects in patients on long-term treatment with epidermal growth factor receptor inhibitors. *Br J Dermatol*. 2009;161(3):515–21.
9. Abdel-Rahman O, Fouad M. Correlation of cetuximab-induced skin rash and outcomes of solid tumor patients treated with cetuximab: a systematic review and meta-analysis. *Crit Rev Oncol Hematol*. 2015;93(2):127–35.
10. Liu HB, et al. Skin rash could predict the response to EGFR tyrosine kinase inhibitor and the prognosis for patients with non-small cell lung cancer: a systematic review and meta-analysis. *PLoS One*. 2013;8(1):e55128.
11. Macdonald JB, et al. Cutaneous adverse effects of targeted therapies: Part I: inhibitors of the cellular membrane. *J Am Acad Dermatol*. 2015;72(2):203–18 (quiz 219–20).
12. Murillas R, et al. Expression of a dominant negative mutant of epidermal growth factor receptor in the epidermis of transgenic mice elicits striking alterations in hair follicle development and skin structure. *EMBO J*. 1995;14(21):5216–23.
13. Nanney LB, et al. Immunolocalization of epidermal growth factor receptors in normal developing human skin. *J Invest Dermatol*. 1990;94(6):742–8.
14. Tsimboukis S, et al. Erlotinib-induced skin rash in patients with non-small-cell lung cancer: pathogenesis, clinical significance, and management. *Clin Lung Cancer*. 2009;10(2):106–11.
15. Lichtenberger BM, et al. Epidermal EGFR controls cutaneous host defense and prevents inflammation. *Sci Transl Med*. 2013;5(199):199ra111.
16. Busam KJ, et al. Cutaneous side-effects in cancer patients treated with the antiepidermal growth factor receptor antibody C225. *Br J Dermatol*. 2001;144(6):1169–76.

17. Eilers RE Jr, et al. Dermatologic infections in cancer patients treated with epidermal growth factor receptor inhibitor therapy. *J Natl Cancer Inst.* 2010;102(1):47–53.
18. Gerber PA, et al. Density of *Demodex folliculorum* in patients receiving epidermal growth factor receptor inhibitors. *Dermatology.* 2011;222(2):144–7.
19. Koutcher LD, Wolden S, Lee N. Severe radiation dermatitis in patients with locally advanced head and neck cancer treated with concurrent radiation and cetuximab. *Am J Clin Oncol.* 2009;32(5):472–6.
20. Tejwani A, et al. Increased risk of high-grade dermatologic toxicities with radiation plus epidermal growth factor receptor inhibitor therapy. *Cancer.* 2009;115(6):1286–99.
21. Jatoi A, et al. Does sunscreen prevent epidermal growth factor receptor (EGFR) inhibitor-induced rash? Results of a placebo-controlled trial from the North Central Cancer Treatment Group (N05C4). *Oncologist.* 2010;15(9):1016–22.
22. Bachet JB, et al. Folliculitis induced by EGFR inhibitors, preventive and curative efficacy of tetracyclines in the management and incidence rates according to the type of EGFR inhibitor administered: a systematic literature review. *Oncologist.* 2012;17(4):555–68.
23. Su X, et al. Risk of high-grade skin rash in cancer patients treated with cetuximab—an antibody against epidermal growth factor receptor: systemic review and meta-analysis. *Oncology.* 2009;77(2):124–33.
24. Mittmann N, Seung SJ. Rash rates with EGFR inhibitors: meta-analysis. *Curr Oncol.* 2011;18(2):e54–63.
25. Lacouture ME, et al. Clinical practice guidelines for the prevention and treatment of EGFR inhibitor-associated dermatologic toxicities. *Support Care Cancer.* 2011;19(8):1079–95.
26. Scope A, et al. Randomized double-blind trial of prophylactic oral minocycline and topical tazarotene for cetuximab-associated acne-like eruption. *J Clin Oncol.* 2007;25(34):5390–6.
27. Garden BC, Wu S, Lacouture ME. The risk of nail changes with epidermal growth factor receptor inhibitors: a systematic review of the literature and meta-analysis. *J Am Acad Dermatol.* 2012;67(3):400–8.
28. Robert C, et al. Nail toxicities induced by systemic anticancer treatments. *Lancet Oncol.* 2015;16(4):e181–9.
29. Segaert S, et al. The management of skin reactions in cancer patients receiving epidermal growth factor receptor targeted therapies. *J Dtsch Dermatol Ges.* 2005;3(8):599–606.
30. Clabbers JM, et al. Xerosis and pruritus as major EGFRi-associated adverse events. *Support Care Cancer.* 2016;24(2):513–21.
31. Ensslin CJ, et al. Pruritus in patients treated with targeted cancer therapies: systematic review and meta-analysis. *J Am Acad Dermatol.* 2013;69(5):708–20.
32. Fischer A, et al. Pruritus to anticancer agents targeting the EGFR, BRAF, and CTLA-4. *Dermatol Ther.* 2013;26(2):135–48.
33. Pongpudpunth M, Demierre MF, Goldberg LJ. A case report of inflammatory nonscarring alopecia associated with the epidermal growth factor receptor inhibitor erlotinib. *J Cutan Pathol.* 2009;36(12):1303–7.
34. Yang BH, et al. A case of cicatricial alopecia associated with erlotinib. *Ann Dermatol.* 2011;23(Suppl 3):S350–3.
35. Pascual JC, et al. Trichomegaly following treatment with gefitinib (ZD1839). *Br J Dermatol.* 2004;151(5):1111–2.
36. Cohen PR, Escudier SM, Kurzrock R. Cetuximab-associated elongation of the eyelashes: case report and review of eyelash trichomegaly secondary to epidermal growth factor receptor inhibitors. *Am J Clin Dermatol.* 2011;12(1):63–7.
37. Fabbrocini G, et al. Trichomegaly of the eyelashes during therapy with epidermal growth factor receptor inhibitors: report of 3 cases. *Dermatitis.* 2012;23(5):237–8.
38. Rodriguez NA, Ascaso FJ. Trichomegaly and poliosis of the eyelashes during cetuximab treatment of metastatic colorectal cancer. *J Clin Oncol.* 2011;29(18):e532–3.
39. Luu M, et al. Photosensitive rash due to the epidermal growth factor receptor inhibitor erlotinib. *Photodermatol Photoimmunol Photomed.* 2007;23(1):42–5.
40. Bolke E, et al. Development and management of severe cutaneous side effects in head-and-neck cancer patients during concurrent radiotherapy and cetuximab. *Strahlenther Onkol.* 2008;184(2):105–10.
41. Doesch J, et al. Afatinib-associated Stevens–Johnson syndrome in an EGFR-mutated lung cancer patient. *Lung Cancer.* 2016;95:35–8.



42. Huang JJ, et al. Toxic epidermal necrolysis related to AP (pemetrexed plus cisplatin) and gefitinib combination therapy in a patient with metastatic non-small cell lung cancer. *Chin J Cancer*. 2015;34(2):94–8.
43. Byun HJ, et al. Daily skin care habits and the risk of skin eruptions and symptoms in cancer patients. *Ann Oncol*. 2012;23(8):1992–8.
44. Hofheinz RD, et al. Recommendations for the prophylactic management of skin reactions induced by epidermal growth factor receptor inhibitors in patients with solid tumors. *Oncologist*. 2016;21(12):1483–91.
45. Jatoi A, et al. Tetracycline to prevent epidermal growth factor receptor inhibitor-induced skin rashes: results of a placebo-controlled trial from the North Central Cancer Treatment Group (N03CB). *Cancer*. 2008;113(4):847–53.
46. Lacouture ME, et al. Skin toxicity evaluation protocol with panitumumab (STEPP), a phase II, open-label, randomized trial evaluating the impact of a pre-emptive skin treatment regimen on skin toxicities and quality of life in patients with metastatic colorectal cancer. *J Clin Oncol*. 2010;28(8):1351–7.
47. Arrieta O, et al. Randomized, open-label trial evaluating the preventive effect of tetracycline on afatinib induced-skin toxicities in non-small cell lung cancer patients. *Lung Cancer*. 2015;88(3):282–8.
48. Melosky B, et al. Pan Canadian Rash Trial: a randomized phase III trial evaluating the impact of a prophylactic skin treatment regimen on epidermal growth factor receptor-tyrosine kinase inhibitor-induced skin toxicities in patients with metastatic lung cancer. *J Clin Oncol*. 2016;34(8):810–5.
49. Kobayashi Y, et al. Randomized controlled trial on the skin toxicity of panitumumab in Japanese patients with metastatic colorectal cancer: hGCSG1001 study; J-STEPP. *Future Oncol*. 2015;11(4):617–27.
50. Yamada M, et al. Prophylactic effect of oral minocycline in combination with topical steroid and skin care against panitumumab-induced acneiform rash in metastatic colorectal cancer patients. *Anticancer Res*. 2015;35(11):6175–81.
51. Jatoi A, et al. Prophylactic tetracycline does not diminish the severity of epidermal growth factor receptor (EGFR) inhibitor-induced rash: results from the North Central Cancer Treatment Group (Supplementary N03CB). *Support Care Cancer*. 2011;19(10):1601–7.
52. Dascalu B, et al. Prophylactic versus reactive treatment of acneiform skin rashes from epidermal growth factor receptor inhibitors in metastatic colorectal cancer. *Support Care Cancer*. 2016;24(2):799–805.
53. Venniyoor A, Al B. Bahrani, minocycline improves the efficacy of EGFR inhibitor therapy: a hypothesis. *Front Oncol*. 2016;6:231.
54. Jacot W, et al. Acneiform eruption induced by epidermal growth factor receptor inhibitors in patients with solid tumours. *Br J Dermatol*. 2004;151(1):238–41.
55. Brown J, et al. Management of epidermal growth factor receptor inhibitor-associated rash: a systematic review. *J Community Support Oncol*. 2016;14(1):21–8.
56. Bidoli P, et al. Isotretinoin plus clindamycin seem highly effective against severe erlotinib-induced skin rash in advanced non-small cell lung cancer. *J Thorac Oncol*. 2010;5(10):1662–3.
57. Gutzmer R, et al. Successful treatment with oral isotretinoin of acneiform skin lesions associated with cetuximab therapy. *Br J Dermatol*. 2005;153(4):849–51.
58. Lee AG. Pseudotumor cerebri after treatment with tetracycline and isotretinoin for acne. *Cutis*. 1995;55(3):165–8.
59. Eames T, et al. Microbiological analysis of epidermal growth factor receptor inhibitor therapy-associated paronychia. *J Eur Acad Dermatol Venereol*. 2010;24(8):958–60.
60. Lynch TJ Jr, et al. Epidermal growth factor receptor inhibitor-associated cutaneous toxicities: an evolving paradigm in clinical management. *Oncologist*. 2007;12(5):610–21.
61. Segaert S, Van Cutsem E. Clinical signs, pathophysiology and management of skin toxicity during therapy with epidermal growth factor receptor inhibitors. *Ann Oncol*. 2005;16(9):1425–33.
62. Roe E, et al. Description and management of cutaneous side effects during cetuximab or erlotinib treatments: a prospective study of 30 patients. *J Am Acad Dermatol*. 2006;55(3):429–37.
63. Gerber PA, Buhren BA, Homey B. More on aprepitant for erlotinib-induced pruritus. *N Engl J Med*. 2011;364(5):486–7.
64. Vincenzi B, Tonini G, Santini D. Aprepitant for erlotinib-induced pruritus. *N Engl J Med*. 2010;363(4):397–8.

65. Melichar B, Nemcova I. Eye complications of cetuximab therapy. *Eur J Cancer Care (Engl)*. 2007;16(5):439–43.
66. Russi EG, et al. Acute skin toxicity management in head and neck cancer patients treated with radiotherapy and chemotherapy or EGFR inhibitors: literature review and consensus. *Crit Rev Oncol Hematol*. 2015;96(1):167–82.
67. Chan RJ, et al. Prevention and treatment of acute radiation-induced skin reactions: a systematic review and meta-analysis of randomized controlled trials. *BMC Cancer*. 2014;14:53.
68. Vezzoli P, et al. Cetuximab-induced acneiform eruption and the response to isotretinoin. *Acta Derm Venereol*. 2008;88(1):84–6.
69. Chiang HC, Anadkat MJ. Isotretinoin for high-grade or refractory epidermal growth factor receptor inhibitor-related acneiform papulopustular eruptions. *J Am Acad Dermatol*. 2013;69(4):657–8.
70. Wu PA, et al. Prophylaxis and treatment of dermatologic adverse events from epidermal growth factor receptor inhibitors. *Curr Opin Oncol*. 2011;23(4):343–51.
71. Osborn LP, Cohen PR. Afatinib-associated cutaneous toxicity: a correlation of severe skin reaction with dramatic tumor response in a woman with Exon 19 deletion positive non-small-cell lung cancer. *Cureus*. 2016;8(9):e763.
72. Ocvirk J, Cencelj S. Management of cutaneous side-effects of cetuximab therapy in patients with metastatic colorectal cancer. *J Eur Acad Dermatol Venereol*. 2010;24(4):453–9.
73. Fox LP. Nail toxicity associated with epidermal growth factor receptor inhibitor therapy. *J Am Acad Dermatol*. 2007;56(3):460–5.
74. Galimont-Collen AF, et al. Classification and management of skin, hair, nail and mucosal side-effects of epidermal growth factor receptor (EGFR) inhibitors. *Eur J Cancer*. 2007;43(5):845–51.
75. Wnorowski AM, et al. The management of EGFR inhibitor adverse events: a case series and treatment paradigm. *Int J Dermatol*. 2012;51(2):223–32.
76. Hachisuka J, et al. Effect of adapalene on cetuximab-induced painful periungual inflammation. *J Am Acad Dermatol*. 2011;64(2):e20–1.
77. Shu KY, et al. Doxycycline for the treatment of paronychia induced by the epidermal growth factor receptor inhibitor cetuximab. *Br J Dermatol*. 2006;154(1):191–2.
78. Chang GC, et al. Complications of therapy in cancer patients: case 1. Paronychia and skin hyperpigmentation induced by gefitinib in advanced non-small-cell lung cancer. *J Clin Oncol*. 2004;22(22):4646–8.
79. Braden RL, Anadkat MJ. EGFR inhibitor-induced skin reactions: differentiating acneiform rash from superimposed bacterial infections. *Support Care Cancer*. 2016;24(9):3943–50.
80. Segaert S, et al. Skin toxicities of targeted therapies. *Eur J Cancer*. 2009;45(Suppl 1):295–308.
81. Herbst RS, et al. Dermatologic side effects associated with gefitinib therapy: clinical experience and management. *Clin Lung Cancer*. 2003;4(6):366–9.