

RESEARCH ARTICLE

Open Access

Elevated expression of LSD1 (Lysine-specific demethylase 1) during tumour progression from pre-invasive to invasive ductal carcinoma of the breast

Nuran Serce^{1*†}, Annette Gnatzky^{1†}, Susanne Steiner¹, Henning Lorenzen², Jutta Kirfel¹ and Reinhard Buettner³

Abstract

Background: Lysine-specific demethylase1 (LSD1) is a nuclear protein which belongs to the aminooxidase-enzymes playing an important role in controlling gene expression. It has also been found highly expressed in several human malignancies including breast carcinoma. Our aim was to detect LSD1 expression also in pre-invasive neoplasias of the breast. In the current study we therefore analysed LSD1 protein expression in ductal carcinoma in situ (DCIS) in comparison to invasive ductal breast cancer (IDC).

Methods: Using immunohistochemistry we systematically analysed LSD1 expression in low grade DCIS (n = 27), intermediate grade DCIS (n = 30), high grade DCIS (n = 31) and in invasive ductal breast cancer (n = 32). SPSS version 18.0 was used for statistical analysis.

Results: LSD1 was differentially expressed in DCIS and invasive ductal breast cancer. Interestingly, LSD1 was significantly overexpressed in high grade DCIS versus low grade DCIS. Differences in LSD1 expression levels were also statistically significant between low/intermediate DCIS and invasive ductal breast carcinoma.

Conclusions: LSD1 is also expressed in pre-invasive neoplasias of the breast. Additionally, there is a gradual increase of LSD1 expression within tumour progression from pre-invasive DCIS to invasive ductal breast carcinoma. Therefore upregulation of LSD1 may be an early tumour promoting event.

Keywords: LSD1, DCIS, IDC

Background

LSD1 (Lysine-specific demethylase 1) is a key enzyme in posttranslational histone modification [1]. Histone modifications including acetylation, methylation, phosphorylation and ubiquitination play an important role in structural changes of chromatin [2,3]. Chromatin modifying activities are dynamically regulated processes and form epigenetic marks on the histone substrate. Thus, enzymes and especially LSD1 are involved in epigenetic gene deregulation and initiate tumourgenesis [3-5]. So far little is known on the in vivo biochemical mechanism by which LSD1

overexpression is linked to neoplastic cell proliferation. Discovered by in vitro data it was shown that LSD1 interferes to G2-M phase cell-cycle and promotes cell proliferation [6]. LSD1 is localised in the nucleus and characterised by a C-terminal amino oxidase domain (AOD) and by an N-terminal domain. The catalytic centre of LSD1 is the Flavin Adenin Dinucleotide-dependent AOD region. This highly specific catalytic domain leads to demethylation of mono- or dimethylated lysine (Lys4) of histone 3 (H3) [5,7].

LSD1 has been analysed in several human tumour entities. It has been shown to be overproduced in prostate cancer [8,9], neuroblastoma [10], lung, colorectal and bladder cancer [11,12]. Furthermore, LSD1 expression has also been investigated in invasive breast carcinoma. Lim et al. [13] showed a significant positive correlation between overexpression of LSD1 and negative oestrogen

* Correspondence: bnuran@hotmail.com

†Equal contributors

¹Institute of Pathology, University of Bonn, Sigmund-Freud-Str. 25, Bonn 53127, Germany

Full list of author information is available at the end of the article

receptor status in breast carcinoma. Also there was an inverse correlation between high LSD1 expression levels and low progesterone receptor status. Other histopathological data like tumour size (pT1-pT4), nodal status and human epidermal growth factor receptor (*HER 2*) status reached no significant correlation with LSD1 expression. However in consideration of the fact that breast carcinoma with positive steroid hormone receptor status responds to endocrine treatment [14] and therefore reveals a better prognosis, Lim et al. supposed that upregulation of LSD1 and its correlation with negative oestrogen receptor status could be a biomarker for aggressive tumour biology in breast cancer.

Consistent with its tumour promoting role, the specificity of posttranslational modification conferred by LSD1 has been investigated by Bradley et al. [15]. They analysed human mammary epithelial cell lines after carcinogen exposure and examined equal levels of histone H3 total protein and histone H4, but significantly decreased levels of mono-methyl histone H3 (Lys4) compared with control groups which were not treated. They pointed out that downregulation of histone H3 (Lys4) was related to LSD1 upregulation after carcinogen treatment. In addition accumulated levels of carcinogen exposure were related to accumulated levels of LSD1 expression compared to control human mammary epithelial cell lines. Thus increased LSD1 expression was assumed to be an early step in breast cancer development.

Surprisingly, LSD1 has not been studied in pre-invasive breast cancer lesions, so far. To the best of our knowledge, this is the first study to analyse LSD1 protein expression in pre-invasive breast neoplasias. We systematically examined LSD1 expression in low, intermediate and high grade ductal carcinoma in situ in comparison to invasive ductal carcinoma.

Methods

Tissue specimens

Paraffin embedded breast cancer specimens were selected from the tumour data bank of the Institute of Pathology, University of Bonn. Patients' age ranged from 27 to 88 years with a median of 56 years. An experienced surgical pathologist evaluated haematoxylin-eosine stained slides of all specimens. Histologically all DCIS lesions were graded according to established criteria by the World Health Organisation (WHO) [16]. These are based on nuclear grading, necrosis, microcalcification and architecture. DCIS was classified in low grade (n = 27), intermediate grade (n = 30) and high grade (n = 31) and was compared with invasive ductal breast carcinoma specimens (n = 32) (Table 1).

All 120 patients gave informed consent for further analysis of their tissue for research purposes and the Instructional Review Board of the participating centre approved the study.

LSD1 immunohistochemistry

LSD1 immunohistochemistry was done by using an anti-LSD1 antibody (catalog No. 100–1762, Novus Biologicals, Littleton, CO, diluted 1:250). The slides were scored independently by two experienced pathologists (NS and RB) according to the semi-quantitative scoring system suggested by Remmele and Stegner [17] considering staining intensity and percentage of positive cell nuclei. The staining intensity was described by scores between 0 and 3 (0 = no reaction, 1 = low, 2 = moderate, 3 = strong). Accordingly, the number of positive cell nuclei was counted and scored between 0 and 4 (0 = no positive cell nuclei, 1 = <10% positive cell nuclei, 2 = 10-50% positive cell nuclei, 3 = 51-80% positive cell nuclei, 4 = >80% positive cell nuclei). The product of staining intensity and percentage of positive cell nuclei resulted in a score (IRS) between 0 and 12. Each sample was categorised by this rating score (Table 2).

Statistical analysis

SPSS software version 18.0 (SPSS GmbH software, Zurich, Switzerland) was used for statistical analysis. Differences were considered statistically significant when p-values were <0.05. A non-parametrically Kruskal-Wallis-H-Test was employed to analyse differences in expression levels. Bonferroni-Holm-procedure was used for analysing single groups in comparison to each other.

Results

LSD1 is expressed in pre-invasive and invasive ductal breast carcinoma

LSD1 expression has not been analysed in pre-invasive breast lesions, so far. Therefore we investigated LSD1 in pre-invasive ductal carcinoma in situ in comparison to invasive breast cancer.

Using immunohistochemistry we analysed LSD1 expression in low (Figure 1A), intermediate (Figure 1C) and high grade ductal carcinoma in situ (Figure 1E) as well as in invasive ductal carcinoma of the breast (Figure 1G). Immunohistochemical staining revealed nuclear LSD1 expression both in pre-invasive and invasive breast cancer epithelial cells. LSD1 was differently expressed within the pre-invasive lesions and also in comparison to the pre-invasive forms with invasive ductal breast carcinoma.

In low grade DCIS (Figure 1B) nuclear LSD1 expression was heterogeneous and weak (IRS = 4). In intermediate grade DCIS staining of LSD1 was more intense (IRS = 8) compared to low grade DCIS (Figure 1D). LSD1 was abundantly expressed in high grade DCIS (IRS = 12) (Figure 1F) compared to intermediate and low grade DCIS. In invasive ductal breast carcinomas nuclear LSD1 staining was as strong as in high grade ductal carcinoma (IRS = 12) (Figure 1H).

Table 1 Clinicopathological and immunohistochemical parameters in relation to LSD1 immunoreactivity in invasive ductal breast carcinoma

Variable	Categorisation	LSD1 immunoreactivity			p ^c
		n analysable	low ^b	abundant ^b	
Clinicopathological data:					
Tumour stage ^a					
pT1		22	5	17	0.370
pT2		5	2	3	
pT3		1	0	1	
pT4		1	1	0	
unknown		3			
Lymph node status ^a					
pN0		16	1	15	0.010
pN1-3		9	5	4	
unknown		7			
Histological grade					
G1		2	0	2	0.010
G2		16	1	15	
G3		14	7	7	
Histological type					
ductal		32			
Immunohistochemistry (IHC):					
Oestrogen receptor status					
negative (IRS 0–2)		10	6	4	0.004
positive (IRS 3–12)		22	2	20	
Progesterone receptor status					
negative (IRS 0–2)		14	6	8	0.090
positive (IRS 3–12)		18	2	16	
HER2 status					
weak (0-2+)		26	7	19	1.0
strong (3+)		6	1	5	

^aAccording to UICC: TNM Classification of Malignant Tumours (7th edition). Sobin LH, Gospodarowicz MK, Wittekind CH (eds) Wiley-Blackwell, Oxford 2009.

^bLSD1 immunoreactivity: low = IRS 0–9, abundant = IRS 10–12.

^cFisher's exact test (two-sided), bold face representing significant data ($P < 0.05$).

Upregulation of LSD1 expression during tumourgenesis from pre-invasive to invasive ductal breast carcinoma

In statistical analysis the median of LSD1 expression level (IRS) was significantly increased during tumour progression from pre-invasive to invasive ductal breast carcinoma (low grade DCIS = 8, intermediate grade DCIS = 10, high grade DCIS = 12, invasive ductal breast carcinoma = 12) ($p < 0.05$, Kruskal-Wallis-H-test) (Table 2, Figure 2).

Table 2 LSD1 expression (median IRS) in DCIS and IDC

Tissue	n	LSD1 expression (median IRS)
low grade DCIS	27	8
intermediate grade DCIS	30	10
high grade DCIS	31	12
IDC	32	12

Analysing single groups in comparison to each other we found that LSD1 was significantly overexpressed in high grade DCIS versus low grade DCIS ($p < 0.001$). Differences were also statistically significant between low/intermediate DCIS and high grade DCIS ($p < 0.032$), but also between low/intermediate DCIS and invasive ductal breast carcinoma ($p < 0.001$). Consistently, statistical significance of LSD1 expression was also reached between low grade DCIS and invasive ductal carcinoma ($p < 0.0001$) and low grade DCIS versus high grade DCIS/invasive ductal carcinoma ($p < 0.0001$) (Bonferroni-Holm-procedure).

Statistical correlation of LSD1 expression in invasive ductal breast carcinoma

LSD1 expression was correlated with clinicopathological and immunohistochemical parameters in invasive ductal breast carcinoma. LSD1 expression was significantly

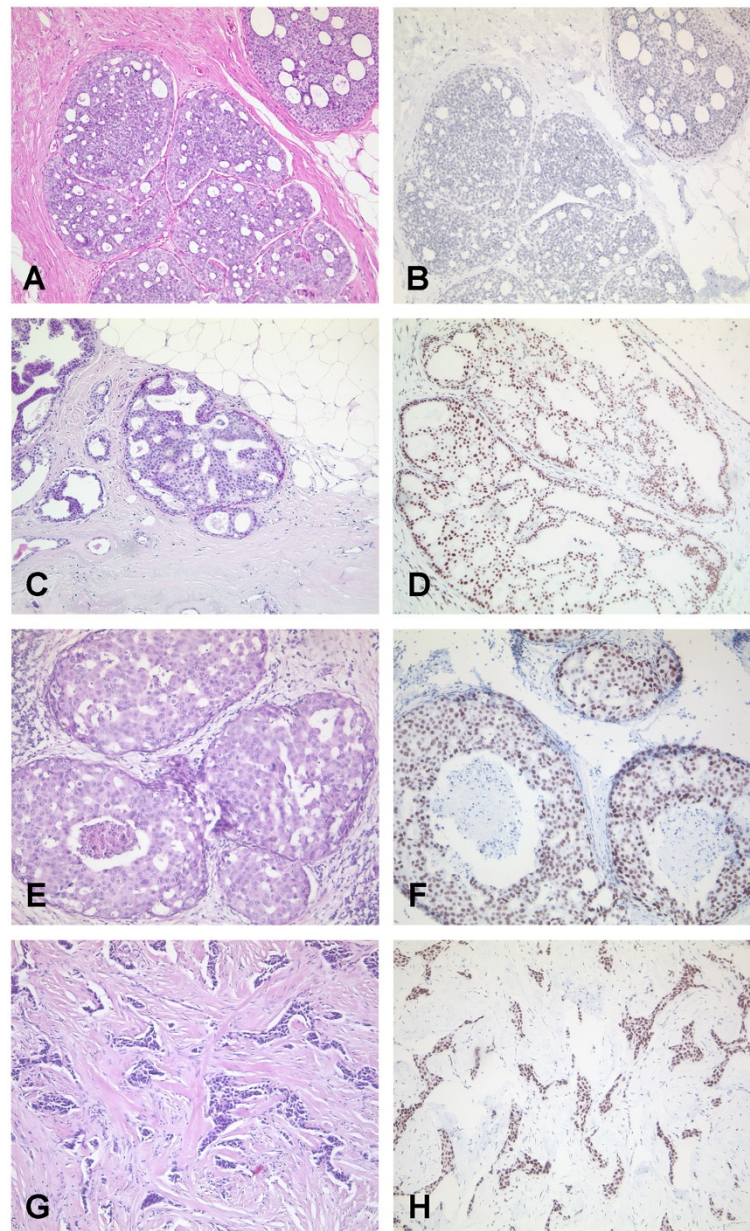

Figure 1 Immunohistochemical expression of LSD1 in pre-invasive and invasive ductal breast carcinoma. (A, B) Low grade DCIS shows weak nuclear LSD1 expression (IRS = 4). (C, D) In intermediate grade ductal carcinoma in situ LSD1 expression is more intense (IRS = 8) than in low grade ductal breast cancer. (E, F) In high grade ductal carcinoma in situ LSD1 expression is more abundant (IRS = 12) compared with low grade and intermediate grade ductal carcinoma in situ. (G, H) In invasive ductal breast carcinoma LSD1 expression is as strong as in high grade ductal carcinoma (IRS = 12). Magnification A-H: 100x.

associated with lymph node status, histological grade and with the oestrogen receptor status. There was no significant correlation with tumour stage, progesterone receptor status and Her2 expression (Table 1).

Discussion

LSD 1 is a member of monoaminoxidase enzymes with an important role in controlling gene expression by histone modification [5]. In accordance with the perceived role of

LSD1 in cell proliferation, significant expression of LSD1 has been reported in diverse human tumour entities, including breast cancer. Until now, LSD1 expression has not been analysed in pre-invasive breast cancer lesions, so far. In this study we developed a first systematic expression analysis of LSD1 in pre-invasive (n = 88) and invasive (n = 32) breast carcinoma.

Using immunohistochemistry we here show that LSD1 is also expressed in pre-invasive ductal neoplasias of the

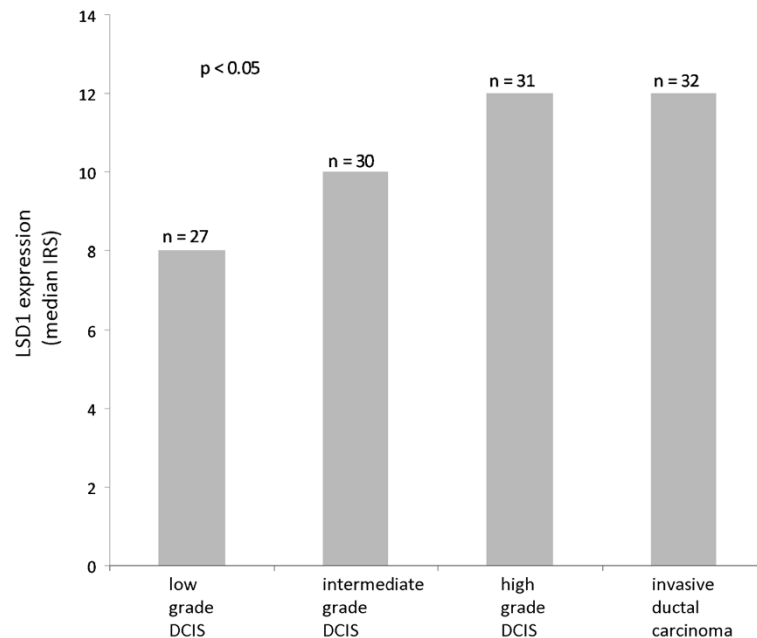

Figure 2 Elevated expression of LSD1 during tumour progression. A significant difference in expression during tumour progression from ductal carcinoma in situ (low, intermediate and high grade) to invasive ductal breast cancer was detected ($p < 0.05$, Kruskal-Wallis H-test).

breast. Additionally, we detected a significant gradual increase of LSD1 expression during tumour progression from low, intermediate and high grade ductal carcinoma in situ to invasive ductal breast carcinoma ($p < 0.05$). Our results implicate that LSD1 could play a key role in breast cancer development. So upregulation of LSD1 may be an early tumour promoting event in breast carcinoma. This is supported by the work of Bradley et al. [15] showing the dynamic movement of LSD1 from the nuclear periphery into the nucleus after carcinogen treatment in human mammary epithelial cell lines. Furthermore increased LSD1 expression levels were found in increasing carcinogen treated human mammary epithelial cell lines compared to non-treated controls. They concluded that upregulation of LSD1 and localisation into the nucleus are mechanisms that are responsible for demethylation of histone H3 (Lys4) by LSD1 affecting genes like $p57^{kip2}$, a cyclin-dependent kinase inhibitor, which is known to be essential in tumourgenesis of breast cancer cells. It is supposed that LSD1 forms complexes with different co-factors and depending on the promoter context it has a gene activating or repression function [1]. A recent study by Scoumanne et al. [6] analysed the role of LSD1 in the human malignant breast cancer cell line MCF7. They found out that LSD1 down-regulation decreased the number of proliferating breast cancer cells. Even though the concrete mechanism in which LSD1 is linked to cancer development has not been fully examined, it has been shown that high LSD1 expression is a characteristic feature of cancer cells.

Consistent with these data, we detected high expression levels of LSD1 in invasive ductal breast carcinoma which supports the results of a study by Lim et al. [13] showing abundant LSD1 expression in invasive breast cancer, as well. In conclusion our data imply a positive association between LSD1 overexpression and progression, proliferation as well as increasing invasiveness of breast cancer cells.

However, in our collective of invasive ductal breast carcinoma the inverse correlation of LSD1 expression with lymph node status, histological grade and oestrogen receptor status may be due to a inhomogeneous and relatively small group size of invasive breast carcinoma specimens because this study was not constructed to validate LSD1 expression in invasive breast carcinoma as it was already analysed in a previous work by Lim et al. [13]. Furthermore, our collective of invasive ductal breast carcinomas consists mainly of tumours with small tumour size accordingly pT1 tumours whereas Lim et al. [13] analysed more tumours of a higher stage respectively pT2 to pT4 invasive breast carcinomas. Nevertheless, the association between LSD1 expression and oestrogen receptor status has to be further investigated and validated in greater cohorts of invasive breast carcinomas.

In addition LSD1 could be an interesting target molecule in the treatment of breast carcinoma. Usually, DCIS treatment involves breast conserving surgery by local tumour excision or mastectomy depending on free margins to reduce the risk of ipsilateral recidive. Supplemental radiation is part of adjuvant therapeutic regime

[18]. Until now, there has been an absence of common guidelines for the use of hormone therapy or Trastuzumab, a monoclonal antibody, for patients with (human epidermal growth factor) *HER 2* positive DCIS [19-22]. Boughey et al. [19] suggested that anti-hormone therapy should be part of adjuvant therapy regime in oestrogen receptor positive DCIS and the use of Trastuzumab for DCIS was seen as an option which needs to be more specified in future. Nonetheless, it was shown by clinical evidence that only patients with positive oestrogen receptor status responded to anti-hormone treatment and a subgroup of patients developed resistance after extended treatment.

Therefore there is a need for alternative drug treatment in case of resistance to anti-oestrogens. With regard to offering other suitable options of breast cancer therapy in connection with other eligible targets, LSD1 may be such a target mark as LSD1 inhibitors were discussed as novel breast cancer therapeutics [13].

Because of its structural analogy with monoaminooxidases, LSD1 was shown to be inhibited by nonspecific monoaminooxidase inhibitors like tranilcypromine [23]. In a previous work of Lee et al. [23] tranilcypromine was found to inhibit embryonal carcinoma cells. Therefore tranilcypromine was discussed as a possible novel anti-cancer target referring to breast cancer, as well. In concordance with this, Lim et al. [13] showed inhibition of LSD1 in breast cancer cells in vitro by tranilcypromine and clorgyline, a selective monoaminooxidase inhibitor, leading to inhibitory effect on LSD1 and reduced growth of the breast cancer cell lines MCF7, T47D, MDA-MB 453 and MDA-MB 231.

Conclusions

In the future LSD1 detection may be an early identification marker of breast cancer and a potential target for early therapeutic strategies. However, in our collective of invasive ductal breast carcinoma the inverse correlation of LSD1 expression with oestrogen receptor status may be due to an inhomogeneous and relatively small group size of invasive breast carcinoma specimens mainly consisting of pT1 tumours [24]. Further studies are underway to analyse the expression and function of LSD1 in a larger cohort of breast cancer specimens including patients' survival data to evaluate the prognostic relevance of LSD1 in breast carcinoma.

Competing interests

The authors declare that they have no competing interest.

Authors' contributions

NS: participated in design and coordination of the study, data analysis, data interpretation, establishment and evaluation of the immunohistochemistry and drafted the manuscript. AG: participated in data analysis, data interpretation, establishment and evaluation of the immunohistochemistry and drafted the manuscript. SS: supported in establishment and evaluation

of the immunohistochemistry as well as in data interpretation. HL supported with expertise in data analysis, data interpretation and critically revised the manuscript. JK participated in study coordination, data interpretation and critically revised the manuscript. RB participated in study design, data analysis, data interpretation and drafting of the manuscript. All authors read and approved the final manuscript.

Funding

The study was supported by a grant (BONFOR program) of the Faculty of Medicine, University of Bonn, to Dr. Nuran Serce.

The study was approved by the ethics committee of the Faculty of Medicine, University of Bonn.

Acknowledgements

The technical assistance of Barbara Reddemann is greatly appreciated.

Author details

¹Institute of Pathology, University of Bonn, Sigmund-Freud-Str. 25, Bonn 53127, Germany. ²Institute of Medical Biometrics, Informatics and Epidemiology, University of Bonn, Sigmund-Freud-Str. 25, Bonn 53127, Germany. ³Institute of Pathology, University of Cologne, Kerpener Str. 62, Cologne 50924, Germany.

Received: 13 February 2012 Accepted: 13 August 2012

Published: 24 August 2012

References

1. Culhane JC, Cole P: LSD1 and the chemistry of histone demethylation. *Chem Bio* 2007, **11**:561-568.
2. Strahl BD, Allis CD: The language of covalent histone modification. *Nature* 2000, **403**:41-45.
3. Lan F, Nottke AC, Shi Y: Mechanisms involved in the regulation of histone lysine demethylases. *Curr Opin Cell Biol* 2008, **20**(3):316-325.
4. Shi YJ, Matson C, Lan F, Iwase S, Baba T, Shi Y: Regulation of LSD1 histone demethylase activity by associated factors. *Mol Cell* 2005, **19**:857-864.
5. Forneris F, Battagliioni E, Mattevi A, Binda C: New roles of flavoproteins in molecular cell biology: Histone demethylase LSD1 and chromatin. *FEBS* 2009, **276**:4304-4312.
6. Scoumanne A, Chen X: The lysine-specific demethylase 1 is required for cell proliferation in both p53-dependent and -independent manners. *J Biol Chem* 2007, **282**:15471-15478.
7. Shi Y, Lan F, Matson C, Mulligan P, Whetstone JR, Cole PA, Casero RA, Shi Y: Histone demethylation mediated by the nuclear amine oxidase homolog LSD1. *Cell* 2004, **119**:941-953.
8. Metzger E, Imhof A, Patel D, Kahl P, Hoffmeyer K, Friedrichs N, Müller JM, Greschik H, Kirfel J, Ji S, Kunowska N, Beisenherz-Huss C, Günther T, Buettner R, Schüle R: Phosphorylation of histone H3T6 by PKC β controls demethylation at histone H3K4. *Nature* 2010, **464**:792-796.
9. Kahl P, Gullotti L, Heukamp LC, Wolf S, Friedrichs N, Vorreuther R, Solleder G, Bastian PJ, Ellinger J, Metzger E, Schüle R, Buettner R: Androgen receptor coactivators lysine-specific histone demethylase 1 and four and a half LIM domain protein 2 predict risk of prostate cancer recurrence. *Cancer Res* 2006, **66**(23):11341-11347.
10. Schulte JH, Lim S, Schramm A, Friedrichs N, Koster J, Versteeg R, Ora I, Pajtlar K, Klein-Hitpass L, Kuhfittig-Kulle S, Metzger E, Schüle R, Eggert A, Buettner R, Kirfel J, et al: Lysine-specific demethylase 1 is strongly expressed in poor differentiated neuroblastoma: implications for therapy. *Cancer Res* 2009, **69**:2065-2071.
11. Hayami S, Kelly JD, Cho HS, Yoshimatsu M, Unoki M, Tsunoda T, Field HI, Neal DE, Yamaue H, Ponder BA, Nakamura Y, Hamamoto R: Overexpression of LSD1 contributes to human carcinogenesis through chromatin regulation in various cancers. *International Journal of Cancer* 2011, **128**(3):574-586.
12. Kauffmann EC, Robinson BD, Downes MJ, Powell LG, Lee MM, Scherr DS, Gudas LJ, Mongan NP: Role of androgen receptor and associated lysine-demethylase coregulators, LSD1 and JMJD2A, in localized and advanced human bladder cancer. *Mol Carcinog* 2011, **50**(12):931-944. doi:10.1002/mc.20758. Epub 2011 Mar 11.
13. Lim S, Janzer A, Becker A, Zimmer A, Schüle R, Buettner R, Kirfel J: Lysine-specific demethylase 1 (LSD1) is highly expressed in ER-negative breast

- cancers and a biomarker predicting aggressive biology. *Carcinogenesis* 2010, **31**(3):512–520.
14. Cui X, Schiff R, Arpino G, Osborne CK, Lee AV: **Biology of progesterone receptor loss in breast cancer and its implication for endocrine therapy.** *J Clin Oncol* 2005, **23**(30):7721–7735.
 15. Bradley C, van der Meer R, Roodi N, Yan H, Chandrasekharan MB, Sun ZW, Mernaugh RL, Parl FF: **Carcinogen-induced alteration in normal human mammary epithelial cells.** *Carcinogenesis* 2007, **28**(10):2184–2192.
 16. Tavassoli FA, Devilee P: **World Health Organization Classification of Tumours. Pathology and Genetics of Tumours of the Breast and Female Genital Organs.** In Edited by. Lyon: IARC Press; 2003.
 17. Remmele W, Stegner HE: **Recommendation for uniform definition of an immunoreactive score (IRS) for immunohistochemical estrogen receptor detection (ER-ICA) in breast cancer tissue.** *Pathologe* 1987, **8**(3):138–140.
 18. Punglia RS, Burstein HJ, Weeks JC: **Radiation therapy for ductal carcinoma in situ: a decision analysis.** *Cancer* 2012, **118**(3):603–611. doi:10.1002/cncr.26293. Epub 2011 Jun 30.
 19. Boughey JC, Gonzalez RJ, Bonner E, Kuerer HM: **Current treatment and clinical trial developments for ductal carcinoma in situ of the breast.** *Oncologist* 2007, **12**(11):1276–1287.
 20. Kuerer HM, Buzdar AU, Mittendorf EA, Esteva FJ, Lucci A, Vence LM, Radvanyi L, Meric-Bernstam F, Hunt KK, Symmans WF: **Biologic and immunologic effects of preoperative trastuzumab for ductal carcinoma in situ of the breast.** *Cancer* 2011, **117**(1):39–47.
 21. Lidauvais JC, Hwang ES, Karliner L, Nápoles A, Stewart S, Bloom J, Kaplan CP: **Adjuvant hormonal therapy use among women with ductal carcinoma in situ.** *J Womens Health (Larchmt)* 2012, **21**(1):35–42. Epub 2011 Sep 8.
 22. Zujewski JA, Harlan LC, Morrell DM, Stevens JL: **Ductal carcinoma in situ: trends in treatment over time in the US.** *Breast Cancer Res Treat* 2011, **127**(1):251–257.
 23. Lee MG, Wynder C, Schmidt DM, McCafferty DG, Shiekhhattar R: **Histone H3 Lysine 4 Demethylation is a target of nonselective antidepressive medications.** *Chemistry and Biology* 2006, **13**:563–567.
 24. Sobin LH, Gospodarowicz MK, Wittekind C: *UICC: TNM classification of malignant tumors.* 7th edition. Oxford: Wiley-Blackwell; 2009. ISBN 978-1-4443-3241-4.

doi:10.1186/1472-6890-12-13

Cite this article as: Serce *et al.*: Elevated expression of LSD1 (Lysine-specific demethylase 1) during tumour progression from pre-invasive to invasive ductal carcinoma of the breast. *BMC Clinical Pathology* 2012 **12**:13.

Submit your next manuscript to BioMed Central and take full advantage of:

- Convenient online submission
- Thorough peer review
- No space constraints or color figure charges
- Immediate publication on acceptance
- Inclusion in PubMed, CAS, Scopus and Google Scholar
- Research which is freely available for redistribution

Submit your manuscript at
www.biomedcentral.com/submit

