



Fasciola Hepatica Mimicking Malignancy on ¹⁸F-Fluorodeoxyglucose-Positron Emission Tomography/Computed Tomography

¹⁸F-Florodeoksiglukoz-Pozitron Emisyon Tomografi/Bilgisayarlı Tomografide Maligniteyi Taklit Eden Fasciola Hepatica

Erdem Sürücü¹, Yusuf Demir¹, Ahmet C. Dülger², Abdüssamed Batur³, Şehmus Ölmez², Mehmet T. Kitapçı⁴

¹Yüzüncü Yıl University Faculty of Medicine, Department of Nuclear Medicine, Van, Turkey

²Yüzüncü Yıl University Faculty of Medicine, Department of Gastroenterology, Van, Turkey

³Yüzüncü Yıl University Faculty of Medicine, Department of Radiology, Van, Turkey

⁴Integra Medical Imaging Center, Ankara, Turkey

Abstract

A 48-year-old female with complaints of gastrointestinal symptoms such as abdominal pain, fatigue, vomiting, nausea, and weight loss was diagnosed with neuroendocrine tumor after removal of a 2 mm lesion from the stomach with endoscopic biopsy. Her magnetic resonance imaging that was performed due to on-going symptoms showed multiple linear hypointense lesions in the liver. Positron emission tomography/computed tomography (PET/CT) scan was performed for differential diagnosis, which showed high fluorodeoxyglucose (FDG) uptake in these lesions. Clinical and laboratory findings revealed the final diagnosis as Fasciola hepatica. The imaging features of this case is presented to aid in differentiating this infectious disease from malignancy and avoid misdiagnosis on FDG-PET/CT.

Keywords: Fasciola hepatica, ¹⁸F-fluorodeoxyglucose-positron emission tomography/computed tomography, infection

Öz

Kırk-sekiz yaşında karın ağrısı, yorgunluk, bulantı, kusma ve kilo kaybı şikayetleri ile başvuran kadın hastada midede nöroendokrin tümör saptandı. Şikayetlerinin devam etmesi üzerine yapılan manyetik rezonans görüntüleme karaciğerde multipl odakta lineer hipointens alanlar saptandı. Ayırıcı tanı amacıyla pozitron emisyon tomografisi/bilgisayarlı tomografi (PET/BT) çekimi için kliniğimize refere edilen hastanın PET/BT görüntülerinde multipl odakta yüksek florodeoksiglukoz tutulumu gözlemlendi. Hastaya klinik ve laboratuvar tetkikleri ile Fasciola hepatica tanısı kondu. Bu olgu, enfeksiyöz hastalıkların maligniteden ayrımı ve PET/BT'de yanlış değerlendirilmenin önlenmesi amacıyla bildirilmektedir.

Anahtar kelimeler: Fasciola hepatica, ¹⁸F-florodeoksiglukoz-pozitron emisyon tomografi/bilgisayarlı tomografi, enfeksiyon

Introduction

Fasciola hepatica is a helminth that causes the liver fluke disease called fascioliasis. The disease can lead to liver cirrhosis, liver failure and biliary tract obstruction (1). Fascioliasis is mostly seen in England and Ireland in Europe,

northern Iran, northern Africa, Egypt, Cuba, especially the Peruvian and Bolivian Andes in South America (2).

¹⁸F-fluorodeoxyglucose-positron emission tomography/computed tomography (FDG-PET/CT) is a frequently used imaging tool for the management of oncologic patient and has lead to significant changes (3). In recent

Address for Correspondence: Erdem Sürücü MD, Yüzüncü Yıl University Faculty of Medicine, Department of Nuclear Medicine, Van, Turkey
Phone: +90 553 608 10 95 E-mail: surucuerdem@hotmail.com **Received:** 28.07.2015 **Accepted:** 14.10.2015

©Molecular Imaging and Radionuclide Therapy, Published by Galenos Publishing House.
This article is distributed under the terms of the "Creative Commons Attribution NonCommercial 4.0 International Licence (CC BY-NC 4.0)".

years, applications of ^{18}F -FDG-PET/CT have become popular in non-oncological conditions such as infection and inflammation, central nervous system disorders, and cardiovascular disease (4,5,6). It can be used both for diagnosis and evaluation of therapy response.

Active granulomatous and infectious disease such as tuberculosis and sarcoidosis, infection or recent instrumentation can cause high FDG uptake in involved areas and lead to confounding results (7,8,9). So, the differential diagnosis of malignancy and infection-inflammations in PET/CT is very important for patient management and for avoiding unnecessary invasive procedures. Knowledge on the laboratory findings, clinical and imaging signs of infectious diseases can preclude the interpreter from misdiagnosis, and the patients can be evaluated more effectively. In this case, we aimed to report the PET/CT images of Fasciola hepatica in a patient with neuroendocrine gastric cancer.

Case Report

A 48-year-old female with complaints of gastrointestinal symptoms such as abdominal pain, fatigue, vomiting, nausea, and weight loss was admitted to the gastroenterology clinic in order to perform an endoscopy. The endoscopy revealed multiple polypoid lesions with a diameter of 1-2 mm. The histopathology examination showed grade 1 neuroendocrine tumor and incomplete metaplasia. After polypectomy, since the symptoms of the patient did not relieve completely, she was referred to magnetic resonance imaging (MRI) for detection of possible metastasis or any other etiology. MRI showed multiple linear hypointense lesions in the liver (Figure 1). A PET/CT scan was performed for differential diagnosis, which showed high FDG uptake in these lesions (Figure 2). However, the findings in FDG-PET/CT were not thought to be related to metastasis since it is known that grade 1 neuroendocrine tumor does not have FDG avidity. Thus, this uptake was thought to be associated with either a

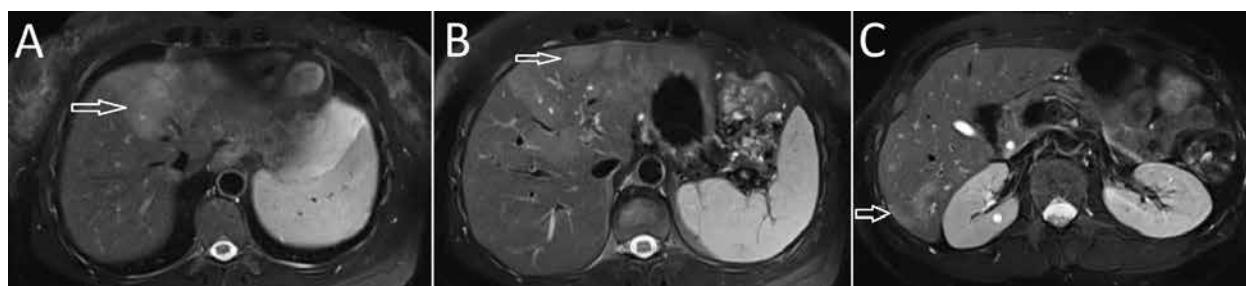

Figure 1. A) Axial T2W magnetic resonance image showing extensive hyper-intense lesions along the portal triads on the left lobe of the liver (arrows), B) A contrast-enhanced T1W magnetic resonance image showing multiple, round, clustered hypo-intense lesions with peripheral contrast enhancement (arrows) in the liver, C) Axial T2W magnetic resonance image showing residual parenchymal hyper-intensity after treatment (arrows)

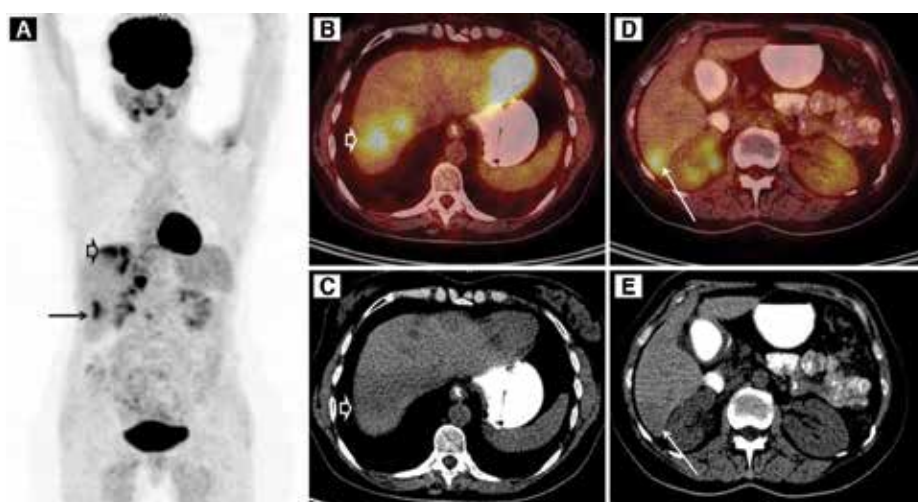

Figure 2. Positron emission tomography/computed tomography (PET/CT) findings of Fasciola hepatica. PET/CT scan was performed 60 min after i.v. injection of 256 MBq of ^{18}F -fluorodeoxyglucose (FDG), using a lutetium oxyorthosilicate crystal equipped PET/CT (mCT20 Siemens, Germany). Maximum intensity projection images (A) show high FDG uptakes in different areas of the liver. Axial CT (C, E) images demonstrate hypodense lesions. FDG uptake (SUV_{max} : 5.8) in the 7th (arrow heads) and (SUV_{max} : 5.2) 6th liver segments (arrows) on axial PET/CT fusion images (B, D)

primary liver malignancy or infectious process. The patient was evaluated in detail with clinical and laboratory analysis. Indirect hemagglutination test for Fasciola hepatica was positive at 1/320. The eosinophil count has elevated to 3×10^3 (normal range: $0-0.4 \times 10^3$) and the EO% was 34.6% (normal range: 0-5%). All other laboratory test results were within normal range. Laboratory analysis indicated Fasciola hepatica. The imaging features of this case is presented to aid in differentiating this infectious disease from malignancy and avoid misdiagnosis on FDG-PET/CT.

Discussion

The gold standard for the diagnosis of Fasciola hepatica is serologic studies. In this case, final diagnosis was confirmed with serologic findings.

There are no pathognomonic imaging findings for fascioliasis. Ultrasound cannot detect fascioliasis. In the acute stage of the disease, CT is the golden standard for imaging. Iron oxide enhanced MR imaging may also be used (10). On CT, the disease usually appears as multiple, small, round, oval, hypodense hepatic lesions with peripheral contrast uptake. On T2-weighted MRI, a capsular hyperintensity is detected in the area where the parasite has penetrated (11). It has been reported that fascioliasis may simulate cholangiocarcinoma on MRI (12).

Firstly, it has been thought that the FDG uptake was related to a malignancy (i.e. hepatocellular cancer?). In this case, the clinician could not decide on the nature of the liver disease (whether metastatic or not) based on the MRI. Thus, he wanted to evaluate the liver further with PET/CT. However, when all the patient's findings were evaluated together, malignancy was excluded based on the final serologic finding.

These misinterpretations have significant impact on patient management. That's why lesions mimicking malignancy, especially on imaging modalities, must be well-known. Clinical suspicion for fascioliasis should be raised in patients who present with non-specific symptoms in endemic areas (13). Imaging modalities prevent patients from unnecessary invasive diagnostic procedures. The interpretation of artifacts, benign causes, and physiologic variants of ¹⁸F-FDG imaging is important for tumor staging. It has been reported that several entities mimic malignancy on PET/CT (7,14,15). Infectious diseases can also be evaluated with PET/CT, with a high clinical impact by providing additional diagnostic information (16). A few cases with mild FDG uptake in small Fasciola lesions have been reported in the literature (10,11). In this case, fascioliasis was detected in large areas. To the best of our knowledge, this is the first case in the literature showing extensive fascioliasis of the liver. Since FDG-PET/CT evaluates metabolic characteristics of the lesions, it also helps to detect treatment response. Currently, serial

serologic testing is being used for evaluating treatment response in our patient along with radiologic evidence. The metabolic characteristics of the lesions on PET/CT can be more helpful in deciding response to therapy in comparison to CT and MRI.

Ethics

Informed Consent: Consent form was filled out by all participants.

Peer-review: Externally peer-reviewed.

Authorship Contributions

Concept: Erdem Sürücü, Yusuf Demir, Design: Erdem Sürücü, Yusuf Demir, Data Collection or Processing: Ahmet C. Dülger, Şehmus Ölmez, Analysis or Interpretation: Mehmet T. Kitapçı, Erdem Sürücü, Yusuf Demir, Abdüssamed Batur, Literature Search: Erdem Sürücü, Writing: Erdem Sürücü, Yusuf Demir.

Conflict of Interest: No conflict of interest was declared by the authors.

Financial Disclosure: The authors declared that this study has received no financial support.

References

- Faridi A, Farahnak A, Golmohammadi T, Eshraghian M, Sharifi Y, Molaei Rad M. Triclabendazole (Anthelmintic Drug) Effects on the Excretory- Secretory Proteome of Fasciola hepatica in Two Dimension Electrophoresis Gel. Iran J Parasitol 2014;9:202-208.
- Cabada MM, Goodrich MR, Graham B, Villanueva-Meyer PG, Lopez M, Arque E, White AC, Jr. Fascioliasis and eosinophilia in the highlands of Cuzco, Peru and their association with water and socioeconomic factors. Am J Trop Med Hyg 2014;91:989-993.
- Hillner BE, Siegel BA, Liu D, Shields AF, Gareen IF, Hanna L, Stine SH, Coleman RE. Impact of positron emission tomography/computed tomography and positron emission tomography (PET) alone on expected management of patients with cancer: initial results from the National Oncologic PET Registry. J Clin Oncol 2008;26:2155-2161.
- Vaidyanathan S, Patel CN, Scarsbrook AF, Chowdhury FU. FDG PET/CT in infection and inflammation—current and emerging clinical applications. Clin Radiol 2015;70:787-800.
- Gholami S, Salavati A, Houshmand S, Werner TJ, Alavi A. Assessment of atherosclerosis in large vessel walls: A comprehensive review of FDG-PET/CT image acquisition protocols and methods for uptake quantification. J Nucl Cardiol 2015;22:468-479.
- Bucerius J, Vijgen GH, Brans B, Bouvy ND, Bauwens M, Rudd JH, Havekes B, Fayad ZA, van Marken Lichtenbelt WD, Mottaghy FM. Impact of bariatric surgery on carotid artery inflammation and the metabolic activity in different adipose tissues. Medicine (Baltimore) 2015;94:e725.
- Surucu E, Canda AE, Kaya GC, Tuna B, Sengoz T, Yorukoglu K, Terzi C. F-18 fluorodeoxyglucose PET in Fournier gangrene. Clin Nucl Med 2010;35:625-627.
- Cook GJ. Pitfalls in PET/CT interpretation. Q J Nucl Med Mol Imaging 2007;51:235-243.
- McDermott S, Skehan SJ. Whole body imaging in the abdominal cancer patient: pitfalls of PET-CT. Abdom Imaging 2010;35:55-69.
- Pilet B, Deckers F, Pouillon M, Parizel P. Fasciola hepatica infection in a 65-year-old woman. J Radiol Case Rep 2010;4:13-19.

11. Losada H, Hirsch M, Guzman P, Fonseca F, Hofmann E, Alanis M. Fascioliasis simulating an intrahepatic cholangiocarcinoma-Case report with imaging and pathology correlation. *Hepatobiliary Surg Nutr* 2015;4:E1-7.
12. Inaba K, Suzuki S, Yokoi Y, Ota S, Nakamura T, Konno H, Baba S, Takehara Y, Nakamura S. Hepatic inflammatory pseudotumor mimicking intrahepatic cholangiocarcinoma: report of a case. *Surg Today* 2003;33:714-717.
13. Behar JM, Winston JS, Borgstein R. Hepatic fascioliasis at a London hospital—the importance of recognising typical radiological features to avoid a delay in diagnosis. *Br J Radiol* 2009;82:e189-193.
14. Lin KH, Wang JH, Peng NJ. Disseminated nontuberculous mycobacterial infection mimic metastases on PET/CT scan. *Clin Nucl Med* 2008;33:276-277.
15. Tan GJ, Berlangieri SU, Lee ST, Scott AM. FDG PET/CT in the liver: lesions mimicking malignancies. *Abdom Imaging* 2014;39:187-195.
16. Kubota K, Nakamoto Y, Tamaki N, Kanegae K, Fukuda H, Kaneda T, Kitajima K, Tateishi U, Morooka M, Ito K, Minamimoto R, Murakami K. FDG-PET for the diagnosis of fever of unknown origin: a Japanese multi-center study. *Ann Nucl Med* 2011;25:355-364.