Check for updates

scientific data

DATA DESCRIPTOR

OPEN FIVES: A Fundus Image Dataset for **Artificial Intelligence based Vessel Segmentation**

Kai Jin^{1,5}, Xingru Huang^{2,5}, Jingxing Zhou^{1,5}, Yunxiang Li³, Yan Yan¹, Yibao Sun², Qianni Zhang², Yaqi Wang^{4,6} 🗠 & Juan Ye^{1,6} 🗠

Retinal vasculature provides an opportunity for direct observation of vessel morphology, which is linked to multiple clinical conditions. However, objective and quantitative interpretation of the retinal vasculature relies on precise vessel segmentation, which is time consuming and labor intensive. Artificial intelligence (AI) has demonstrated great promise in retinal vessel segmentation. The development and evaluation of AI-based models require large numbers of annotated retinal images. However, the public datasets that are usable for this task are scarce. In this paper, we collected a color fundus image vessel segmentation (FIVES) dataset. The FIVES dataset consists of 800 high-resolution multi-disease color fundus photographs with pixelwise manual annotation. The annotation process was standardized through crowdsourcing among medical experts. The quality of each image was also evaluated. To the best of our knowledge, this is the largest retinal vessel segmentation dataset for which we believe this work will be beneficial to the further development of retinal vessel segmentation.

Background & Summary

Retinal vasculature is a reliable reflection of vessel morphologic changes, which have been demonstrated to relate to numerous clinical conditions, including both ophthalmological and systemic diseases. Diabetic retinopathy (DR), age-related macular degeneration (AMD), and glaucoma are major blindness-causing diseases¹. Multiple studies have investigated the relationship between retinal vasculature characteristics and these ocular diseases²⁻⁴. Some life-threatening systemic diseases can also be reflected in fundus images, such as cardiovascular diseases⁵ and neurological disorders⁶. Several retinal vessel morphometrics are thought to be linked to disease risk and progression⁷⁻¹⁰. Retinal vessel segmentation, which means the extraction of visible vasculature from a fundus image (Fig. 1a), is the preliminary step to objectively assessing the fundus image vasculature and quantitatively interpreting the morphometrics.

Retinal vessel segmentation is a challenging task, considering that age, ophthalmic disease, and photograph conditions all have a considerable impact on segmentation. In children, there is a prominent sheen from the retinal nerve fibers near the vessels and macula, blocking the view of the connections between vessels (Fig. 1b). In elderly adults, hypoplasia of the retinal pigment epithelium leaves the choroidal vessels visible, similar to the retinal vasculature (Fig. 1c). Microaneurysms, hemorrhages, and exudates can be seen on fundus images of diabetic retinopathy patients (Fig. 1d). Eye movements and improper operations can result in loss of focus (Fig. 1e) and insufficient exposure (Fig. 1f).

In retinal image analysis, manual segmentation of retinal blood vessels is extremely time consuming and labour intensive, unlike other retinal image preprocessing tasks such as artery-vein classification, which is important but can be done manually while conducting medical studies. Automated and semiautomated vessel segmentation is thus an indispensable process for efficient quantitative interpretation of the retinal vasculature. Many studies have been conducted on retinal vessel segmentation, including conventional algorithms¹¹ and

¹Department of Ophthalmology, the Second Affiliated Hospital of Zhejiang University, College of Medicine, Zhejiang University, Hangzhou, 310009, China. ²School of Electronic Engineering and Computer Science, Queen Mary University of London, London, E1 4NS, United Kingdom. ³College of Computer Science and Technology, Hangzhou Dianzi University, Hangzhou, 310018, China. ⁴College of Media Engineering, Communication University of Zhejiang, Hangzhou, 310018, China. ⁵These authors contributed equally: Kai Jin, Xingru Huang, Jingxing Zhou. ⁶These authors jointly supervised this work: Juan Ye, Yaqi Wang. Se-mail: wangyaqi@cuz.edu.cn; yejuan@zju.edu.cn

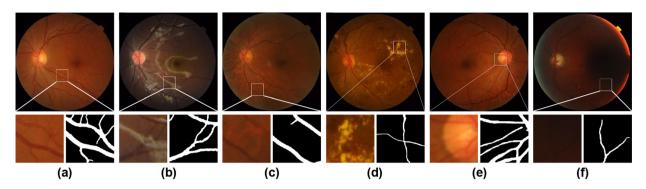

Fig. 1 Illustration of fundus photographs and the challenges of retinal vessel segmentation: (a) A normal highquality fundus image, with the corresponding segmentation result shown in a detailed view. (b) A child's fundus image showing the retinal nerve fibers blocking the view of the connections between vessels. (c) An elderly person's fundus image showing a tessellated retina, which can be misrecognized as vessels. (d) A fundus image showing pathological changes related to diabetic retinopathy. (e) A fundus image with poor focus. (f) A fundus image with insufficient exposure.

Dataset		Year	Number	Resolution	Disease	Annotators
STARE		2000	20	605 imes 700	10 healthy, 10 diseases	2
DRIVE		2004	40	768 imes 584	33 healthy, 7 DR	3
ARIA		2006	161	576 × 768	61 healthy, 59 DR, 23 AMD	2
REVIEW	HRIS		4	3584 imes 2438		3
	VDIS	2008	8	1360 × 1024	16 DR	
	CLRIS		2	2160×1440		
	KPIS		2	$288 \times 119, 170 \times 92$		
CHASEDB1		2011	28	990 × 960	28 healthy	2
FIVES (proposed)		2021	800	2048 imes 2048	200 healthy, 200 AMD, 200 DR, 200 glaucoma	Group

Table 1. Summarization of publicly available retinal vessel segmentation datasets.

artificial intelligence (AI) based segmentation¹². AI based methods have been intensively studied in recent years. The development and evaluation of AI-based methods requires datasets with large amounts of annotated images.

Several retinal vessel segmentation datasets, which are summarized in Table 1, have been established for public use: STARE¹³, DRIVE¹⁴, ARIA¹⁵, REVIEW¹⁶, CHASEDB1¹⁷, HRF¹⁸, etc. Nearly all retinal vessel segmentation work has been carried out on these datasets, including state-of-the-art vessel segmentation algorithms, such as SCS-Net¹⁹, the NFN + model²⁰ and the MS-DRIS-GP model²¹. There are also algorithms that can do a simultaneous segmentation and artery-vein classification developed on these datasets, such as the work of Hemelings et al.²². However, there are some inherent drawbacks of these popular datasets:

- First, the images included in these datasets are small in quantity and imbalanced in disease distribution, and most of them are of low resolution. A small quantity may lead to overfitting when using deep learning. The distribution of disease is rather imbalanced, for which disease-specific analysis cannot be conducted. Some of the most commonly used datasets have resolutions of less than 1000×1000 pixels²³.
- Second, the annotation process has not been standardized by healthcare professionals, so inappropriate annotations may occur. For example, some pathological changes will form a strip-like structure and should not be labelled as retinal vessels, as is shown in Fig. 2.
- Third, image quality, which is an important factor affecting the segmentation performance, is not evaluated. Providing the evaluation of images will be useful for further in-depth research into the question of how the performance of methods is affected by image quality.

Taking all of these factors into consideration, it would be meaningful to establish a public retinal vessel segmentation dataset with pixelwise annotation.

In this paper, we propose a fundus image vessel segmentation (FIVES) dataset consisting of 800 high-resolution color fundus photographs with pixelwise manual annotation through standard crowdsourcing among medical staff. For each image, 3 labels were provided: disease, pixelwise vessel annotation and image quality scores. Our major contributions can be summarized as follows:

- Image: The dataset contains 800 high-resolution images of normal eyes and 3 different eye diseases, with 200 images in each category.
- Annotation: Pixelwise annotation was performed by a group of trained medical staff and verified by experienced ophthalmologists who had been annotating for hundreds of hours. The annotation group was made up

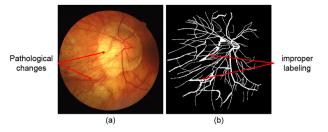

Fig. 2 Example of mislabeling from public dataset: (**a**) the primary fundus photograph from the DRIVE dataset with red arrow referring to strip-like pathological changes, (**b**) the ground truth provided in the dataset with red arrow referring to the improper labeling of strip-like pathological changes as retinal vessels.

.....

of 3 ophthalmic practitioners as senior annotators and 24 medical staff who were knowledgeable regarding retinal anatomy as junior annotators.

• **Evaluation**: The quality of images was evaluated from three perspectives using an automatic algorithm and further corrected by retinal specialists.

We believe that the publication of the FIVES dataset will considerably facilitate computer-aided retinal vessel segmentation research and promote translation from technology to clinical use.

Methods

Data collection. Eight hundred color fundus photographs were collected from 2016 to 2021 in the Ophthalmology Centre at the Second Affiliated Hospital of Zhejiang University (SHAZU) (Fig. 3a). These images are from 573 patients, with ages ranging from 4 to 83 years. Written informed consent complying with the requirement of the Medical Ethics Committee of SHAZU was signed by every participant when it was decided that their photographs would be adopted by scientific research. The study followed the tenets of the Helsinki Declaration and was approved by the Medical Ethics Committee of SAHZU. The study has been registered on ClinicalTrials.gov with trial registration number NCT04718532.

Patients underwent comprehensive systemic and ocular examinations to establish a diagnosis. Before photographing, 2 to 3 drops of 1.0% tropicamide phenylephrine were used for pupil dilation of every examined eye. Pupils with diameters over 7 millimeters were considered fully dilated, and fundus photographs were taken. The images were captured by tabletop TRC-NW8 fundus cameras at a 50° field of view (Topcon Medical Systems, Tokyo, Japan) and centered at the macula. For a 50° field of view, both the macula and the optic disc could be seen in the image. The photographing process was conducted by experienced examiners. For each examined eye, only one photograph was included in the final dataset. For each patient, both eyes were examined. All the images were collected and manually selected to form the final dataset. The manual selection considered both disease diagnosis and image readability. Selection criteria considering disease diagnosis can be found below, and we have intentionally included about 5% images with poor readability assessed by experienced ophthalmic doctors to reflect real clinical situation. Pictures were saved in PNG format with a resolution of 2048×2048 pixels. No image compression was conducted during the image capturing, annotation and dataset uploading processes.

Disease diagnosis. In this study, only patients with a clearly ascertained diagnosis were included. The diagnostic procedure started with first-contact doctors and was further reviewed by experienced ophthalmologic specialists. The diagnosis criteria complied with most updated American Academy of Ophthalmology's guidelines at the time when the picture was taken. Details are described below:

For DR, both type 1 and type 2 diabetes mellitus (DM) patients were considered. The diagnosis of DM was based on the criteria proposed by the American Diabetes Association²⁴. Examinations necessary for the diagnosis of DM were conducted before image capture, including slit-lamp examination, ultrawide fundus photography, optical coherence tomography and fundus florescence angiography, when necessary. Images with laser scars were also included to mimic real clinical practice.

Patients with age-related macular degeneration (AMD) underwent thorough ocular examinations, including slit-lamp examination, fundus photography, optical coherence tomography (OCT) and fundus fluorescein angiography, if necessary. Pathological features in fundus images include drusen, exudate, geographic atrophy or hemorrhage. The diagnostic procedure was conducted according to the AAO's Preferred Practice Pattern for AMD²⁵.

For glaucoma, both open-angle glaucoma and angle-closure glaucoma were included in this study. Patients of this kind often present headache, decreased vision, elevated intraocular pressure (IOP) and optic nerve damage, which can be seen in fundus photographs. The diagnosis of glaucoma is based on clinical complaints, IOP, fundus photography, visual field examination and optical coherence tomography. The detailed diagnostic criteria can be found in AAO's Preferred Practice Pattern of glaucoma^{26,27}.

The exclusion criteria included patients with an uncertain diagnosis, patients with multiple diseases, patients with excessive opacity in refractive media, patients with systemic diseases other than DM that can affect the retina, patients with familial ocular diseases, and patients with ocular trauma.

Vessel annotation. The annotation process started with the recruitment of annotators (Fig. 3b). The recruitment message was posted online and shared via social media, requesting that medical workers who were willing to

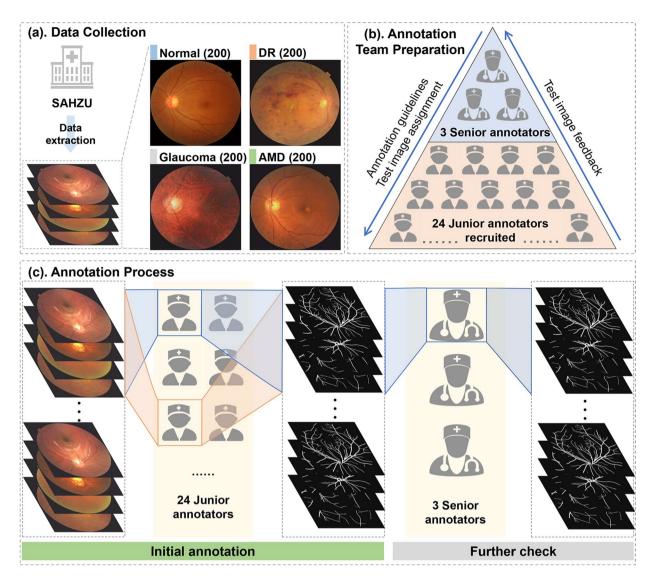

Fig. 3 Workflow of the establishment of the proposed dataset. (**a**) Eight hundred color fundus photographs were collected in the Ophthalmology Center at the Second Affiliated Hospital of Zhejiang University (SHAZU). These photographs comprised 200 images from patients diagnosed with diabetic retinopathy (DR), 200 from patients with glaucoma, 200 from patients with age-related macular degeneration (AMD), and 200 from normal controls. (**b**) The annotation team was made up of 3 senior annotators and 24 junior annotators who had completed guideline-based training and image annotation tests. (**c**) The interface of the specifically designed annotating software used in this study. (**d**) The annotators. Each image was randomly assigned to 2 annotators, and the common pixels annotated by both of them were included as the result of initial annotation.

participate and well aware of the retina anatomy could join in this work. Finally, the annotation group consisted of 3 ophthalmic practitioners with clinical ophthalmic experience and 24 medical staff meeting the recruitment criteria.

The training of annotators was an important part of the annotation process (Fig. 3b). A detailed annotation guideline was made by 3 ophthalmic practitioners of SAHZU. For each annotator, having learned the annotation guidelines, 5 test images, including 1 normal, 2 DR, 1glaucoma and 1 AMD, were assigned and retrieved after their initial annotation. The test images were evaluated by the ophthalmic practitioner one by one. If the annotation result was not satisfiable, the image was sent back to the student for relabeling. If the results of relabeling were still unacceptable, the annotators could not enter the next stage of annotation work. If the test images were thought to be appropriately labeled, more images would be assigned. Annotators were paid differently according to their annotation performance, which was qualitatively evaluated by senior annotators and project managers based on three aspects: false positive pixels, false negative pixels and overall vasculature.

The annotation was achieved using specifically designed annotating software. Figure 3c shows the annotating interface. Annotators were asked to use the pencil tool to color the pixel white if they thought it was a vessel pixel based on the appearance. In some images, the vessels seemed broken due to various reasons. To ensure that the annotated pixels were from vessels and reduce false positive annotation, annotators were told that no modification should be made just to maintain the continuity of the vasculature. The final vessel segmentation ground

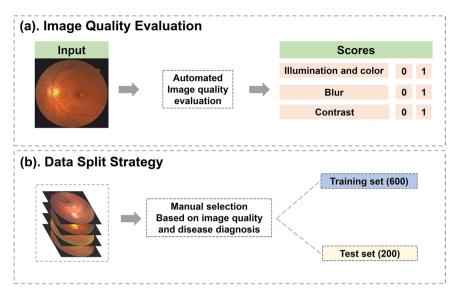

Fig. 4 Image quality assessment and data split. (a) Illustration of image quality evaluation process. (b) Data split strategy.

.....

truth is a two-color image, with white pixels meaning vessel and black for non-vessel pixels. The resolution of the ground truth is 2048×2048 pixels, coordinated with the original fundus image.

In the official annotation stage (Fig. 3d), each annotator was assigned over 30 images. Each image was annotated by 2 annotators. The pixels annotated by the 2 annotators in common were included as the final ground truth of the specific image to reduce the number of false positive pixels. Annotating one image would take approximately 3–5 hours. The overall annotation process began in December 2020 and ended in June 2021. After being annotated by junior annotators, the images were further reviewed by senior annotators to correct errors, such as misidentification of the choroidal vessels as retinal vessels. If there were clear mistakes, the senior annotators would directly correct them when reviewing. If the senior annotators disagreed with the annotation results but were not certain, they would discuss the matter amongst themselves and then make the final decision.

Image quality assessment. Considering that the color fundus image quality was substantially influenced by various factors and to make the dataset usable for different research purposes, each image of the FIVES dataset was evaluated on three image quality aspects: illumination and color distortion, blur, and low contrast distortion. The assessment procedure was realized by previously published automatic algorithms²⁸. For each aspect, a score, either 0 or 1, was given to represent the quality (Fig. 4a). The image quality gradation grants researchers the opportunity to investigate the robustness of the proposed algorithm.

In AI-based image processing, there should be at least 2 subsets, which are the training set used for learning and the test set used for testing. There should be no intersection between the 2 sets. To fully test an algorithm's capacity, the characteristics should be distributed equally between these sets. Therefore, we recommend the data split strategy based on the aforementioned image quality score. This process was realized by manual selection (Fig. 4b).

Data Records

The FIVES dataset has been uploaded to Figshare in the form of a zipped file²⁹. The unzipped file folder contains the original fundus photographs, annotation ground truth images and quality assessment scores. The unzipped file is organized into 2 folders and 1 Microsoft office Excel list, named "train", "test" and "Quality Assessment. xlsx", respectively. The folders contain the images that are recommended for training and testing. The images in these 2 folders are stored, named and arranged in the same way. In the "train" folder, there are 2 subfolders named "Original" and "Ground Truth" that contain original fundus images and corresponding ground truth images, respectively. Images are named "n_A/D/G/N.png", where "n" means the number of images and "A", "D", "G", and "N" stand for "AMD", "DR", "Glaucoma" and "Normal", respectively. In the "Ground Truth" folder, images are named according to the same rule, where a specific image in this folder is the ground truth of the image with the same name in the "Original". "n" is 600 in the training set and 200 in the test set. It should be noted that the current data split strategy is recommended by our team and can be altered for different research purposes. In the file "Quality Assessment.xlsx", there are 2 sheets titled "Train" and "Test", with 5 columns in each sheet. The first column represents the disease diagnosis. The second column contains the number of specific images. The subsequent columns represent the *illumination and color distortion, blur*, and *low contrast* scores. The image assessment score is either 1 or 0, with 1 indicating good quality in this specific aspect and 0 indicating poor quality.

Technical Validation

Dataset characteristics. There are 800 fundus images and their corresponding ground truth images in the FIVES dataset. These pictures are from 573 subjects. The mean age of the subjects was 48 years, with a standard deviation of 19.87 years. There were 469 images from female subjects and 331 from males. All the subjects were Asian. The number and proportion of annotated vessel pixels are summarized in Table 2. The mean image quality

	AMD	DR	Glaucoma	Normal	Total
Amount (Mean)	313671	287402	270192	371171	299561
Proportion (Mean%)	7.48	6.85	6.44	8.85	7.14

Table 2. Amount and proportion of annotated pixels in FIVES dataset.

	Illumination and colour distortion (n,%)	Blur (n,%)	Low contrast (n,%)	
AMD	187 (83.5%)	178 (89.0%)	200 (100.0%)	
DR	172 (86.0%)	154 (77.0%)	198 (99.0%)	
Glaucoma	107 (53.5%)	140 (70.0%)	167 (83.5%)	
Normal	178 (89.0%)	197 (98.5%)	200 (100.0%)	
Overall	644 (78.0%)	669 (83.5%)	765 (95.5%)	

 Table 3.
 Summarization of image quality assessment scores.

.....

scores are summarized in Table 3. Most images were of high quality in terms of the 3 aspects. It is worth noting that images from glaucoma patients tend to have fewer annotated pixels and lower illumination and color distortion scores. We suspect this is because most glaucoma patients are older and may have more opacity in their refractive media, causing insufficient illumination, which would then influence the annotation ratio. The inclusion of some low-quality images can help reflect clinical reality and test the algorithms' robustness.

Intra- and inter-annotator consistency. There are some automatic retinal vessel segmentation algorithms that can be used to segment vessels automatically. However, to the best of our knowledge, the best performance of the proposed algorithms yielded a Dice coefficient of approximately 0.82, the Dice coefficient being a value that reflects the accuracy of segmentation¹⁹. For this specific task, the accuracy is not satisfiable enough to generate a reliable dataset, which is why we opted for manual annotation. In this work, every image was annotated by 2 junior annotators and refined by 1 senior annotator. Therefore, three kinds of consistencies should be investigated: intra-annotator consistency of the same annotator at different times, inter-annotator consistency of the same-level annotators. Corresponding experiments were conducted to investigate these kinds of error.

For intra-annotator consistency of the same annotator at different times, 40 images of the whole dataset were selected and extracted to form an example set based on the disease diagnosis and image quality. The example set consisted of 10 images of each diagnosis category and 5–8 low-quality images of each image quality assessment aspect. Five annotators from the annotation group, 1 senior and 4 junior annotators, were asked to annotate the 40 images 2 times in one month, with at least a 1-week gap between each annotation. The Dice coefficient was calculated between the 1st and 2nd annotations. Mean Dice was computed for all 40 images and 4 annotators. The mean Dice was 0.9679 (0.9602–0.9810), which means the annotators' labeling was stable and the intra-annotator error was small.

For inter-annotator consistency of the same-level annotators, the error was evaluated using Dice between annotations generated by 2 annotators. The original annotation results without refinement were used to investigate this error. The mean Dice was 0.9241 (0.8792–0.9823), which means that the annotation results were close between junior annotators.

For inter-annotator consistency of different-level annotators, the 1st annotations were used for the analysis in this question. The Dice coefficient was calculated between 1 senior annotator's vessel mask and 4 junior annotators' annotations. Mean dice was computed. The mean Dice of the annotators was 0.9608 (0.9564–0.9676), which means that the disagreement among annotators of different levels was small.

Through the analysis of original annotations and the example set, we can conclude that annotations were stable and consistent between one annotator at different times and different annotators, which lays the groundwork for accurate annotation and repeatable retinal vessel segmentation.

Usage Notes

The whole dataset can be downloaded from the link mentioned above. It is worth noting that the data split strategy was made considering the image quality and disease diagnosis. We recommend that users follow this strategy to make the dataset balanced. However, they can always split the strategy according to their study design. For researchers who use traditional algorithms rather than artificial intelligence, the data split is not applicable. Users should cite this paper in their research output and acknowledge the contribution of this dataset in their study.

Code availability

No novel code used in the construction of FIVES dataset.

Received: 16 December 2021; Accepted: 12 July 2022; Published online: 04 August 2022

References

- Ting, D. et al. Deep learning in ophthalmology: The technical and clinical considerations. Progress in Retinal and Eye Research 72, 100759, https://doi.org/10.1016/j.preteyeres.2019.04.003 (2019).
- 2. Wu, R. et al. Retinal vascular geometry and glaucoma: The singapore malay eye study. Ophthalmology 120, 77-83, https://doi. org/10.1016/j.ophtha.2012.07.063 (2013).
- 3. Cheung, C. Y. et al. Retinal vascular geometry and 6 year incidence and progression of diabetic retinopathy. Diabetologia 60, 1770–1781, https://doi.org/10.1007/s00125-017-4333-0 (2017).
- Yu, D. Y., Yu, P. K., Cringle, S. J., Kang, M. H. & Su, E. N. Functional and morphological characteristics of the retinal and choroidal vasculature. *Progress in Retinal and Eye Research* 40, 53–93, https://doi.org/10.1016/j.preteyeres.2014.02.001 (2014).
- 5. Flammer, J. et al. The eye and the heart. European Heart Journal 34, 1270-8, https://doi.org/10.1093/eurheartj/eht023 (2013).
- Kashani, A. *et al.* Past, present and future role of retinal imaging in neurodegenerative disease. *Progress in Retinal and Eye Research* 83, 100938, https://doi.org/10.1016/j.preteyeres.2020.100938 (2021).
- Tapp, R. *et al.* Associations of retinal microvascular diameters and tortuosity with blood pressure and arterial stiffness: United kingdom biobank. *Hypertension* 74, 1383–1390, https://doi.org/10.1161/hypertensionaha.119.13752 (2019).
- Owen, C. et al. Retinal vasculometry associations with cardiometabolic risk factors in the european prospective investigation of cancer-norfolk study. Ophthalmology 126, 96–106, https://doi.org/10.1016/j.ophtha.2018.07.022 (2019).
- 9. Klein, R. *et al.* The relationship of retinal vessel diameter to changes in diabetic nephropathy structural variables in patients with type 1 diabetes. *Diabetologia* **53**, 1638–1646, https://doi.org/10.1007/s00125-010-1763-3 (2010).
- Cheung, C. et al. A deep-learning system for the assessment of cardiovascular disease risk via the measurement of retinal-vessel calibre. *Nature Biomedical Engineering* 5, 498–508, https://doi.org/10.1038/s41551-020-00626-4 (2021).
- Fraz, M. M. et al. Blood vessel segmentation methodologies in retinal images a survey. Computer Methods and Programs in Biomedicine 108, 407-433, https://doi.org/10.1016/j.cmpb.2012.03.009 (2012).
- Mookiah, M. R. K. et al. A review of machine learning methods for retinal blood vessel segmentation and artery/vein classification. Med Image Anal 68, 101905, https://doi.org/10.1016/j.media.2020.101905 (2021).
- Hoover, A., Kouznetsova, V. & Goldbaum, M. Locating blood vessels in retinal images by piecewise threshold probing of a matched filter response. *IEEE Transactions on Medical Imaging* 19, 203–210, https://doi.org/10.1109/42.845178 (2000).
- Staal, J., Abràmoff, M., Niemeijer, M., Viergever, M. & van Ginneken, B. Ridge-based vessel segmentation in color images of the retina. *IEEE Transactions on Medical Imaging* 23, 501–509, https://doi.org/10.1109/tmi.2004.825627 (2004).
- Farnell, D. et al. Enhancement of blood vessels in digital fundus photographs via the application of multiscale line operators. Journal of the Franklin Institute - Engineering and Applied Mathematics 345, 748–765, https://doi.org/10.1016/j.jfranklin.2008.04.009 (2008).
- Al-Diri, B. et al. Review a reference data set for retinal vessel profiles. Annual International Conference of the IEEE Engineering in Medicine and Biology Society 2008, 2262–2265, https://doi.org/10.1109/iembs.2008.4649647 (2008).
- Owen, C. et al. Measuring retinal vessel tortuosity in 10-year-old children: Validation of the computer-assisted image analysis of the retina (caiar) program. Investigative Ophthalmology & Visual Science 50, 2004–2010, https://doi.org/10.1167/iovs.08-3018 (2009).
- Budai, A., Bock, R., Maier, A., Hornegger, J. & Michelson, G. Robust vessel segmentation in fundus images. *International Journal of Biomedical Imaging* 2013, 154860, https://doi.org/10.1155/2013/154860 (2013).
- Wu, H. et al. Scs-net: A scale and context sensitive network for retinal vessel segmentation. Med Image Anal 70, 102025, https://doi. org/10.1016/j.media.2021.102025 (2021).
- Wu, Y., Xia, Y., Song, Y., Zhang, Y. & Cai, W. Nfn: A novel network followed network for retinal vessel segmentation. *Neural Netw* 126, 153–162, https://doi.org/10.1016/j.neunet.2020.02.018 (2020).
- Cherukuri, V., G, V. K. B., Bala, R. & Monga, V. Deep retinal image segmentation with regularization under geometric priors. *IEEE Transactions on Image Processing* 29, 2552–2567, https://doi.org/10.1109/TIP.2019.2946078 (2019).
- Hemelings, R. et al. Artery-vein segmentation in fundus images using a fully convolutional network. Computerized Medical Imaging and Graphics 76, 101636, https://doi.org/10.1016/j.compmedimag.2019.05.004 (2019).
- Mookiah, M., Hogg, S., Macgillivray, T. & Trucco, E. On the quantitative effects of compression of retinal fundus images on morphometric vascular measurements in vampire. *Computer Methods and Programs in Biomedicine* 202, 105969, https://doi. org/10.1016/j.cmpb.2021.105969 (2021).
- 24. American Diabetes Association. 2. Classification and diagnosis of diabetes: Standards of medical care in diabetes-2021. *Diabetes Care* 44, S15–s33, https://doi.org/10.2337/dc21-S002 (2021).
- 25. Flaxel, C. *et al.* Age-related macular degeneration preferred practice pattern[®]. *Ophthalmology* **127**, P1-P65, https://doi. org/10.1016/j.ophtha.2019.09.024 (2020).
- Prum, B. et al. Primary open-angle glaucoma preferred practice pattern([®]) guidelines. Ophthalmology 123, P41–P111, https://doi.org/10.1016/j.ophtha.2015.10.053 (2016).
- Prum, B. E. Jr. et al. Primary angle closure preferred practice pattern([®]) guidelines. Ophthalmology 123, P1-p40, https://doi.org/10.1016/j.ophtha.2015.10.049 (2016).
- Wang, S. et al. Human visual system-based fundus image quality assessment of portable fundus camera photographs. IEEE Transactions on Medical Imaging 35, 1046–1055, https://doi.org/10.1109/TMI.2015.2506902 (2016).
- 29. Jin, K. *et al.* Fives: A fundus image dataset for artificial Intelligence based vessel segmentation, *Figshare*, https://doi.org/10.6084/ m9.figshare.19688169.v1 (2022).

Acknowledgements

This work was financially supported by the National Key Research and Development Program of China (grant number 2019YFC0118401), Zhejiang Provincial Key Research and Development Plan (grant number 2019C03020), Natural Science Foundation of Zhejiang Province (grant number LQ21H120002), and National Natural Science Foundation of China (grant number U20A20386).

Author contributions

Kai Jin: Conceptualization, Project administration, Manual segmentation, Writing, Reviewing. Xingru Huang: Conceptualization, Methodology, Review. Jingxin Zhou: Manual segmentation, Project conduction, Writing, Review, Visualization. Yunxiang Li: Methodology, Validation, Reviewing. Yan Yan: Conceptualization, Formal analysis. Yibao Sun: Methodology, Supervision. Qianni Zhang: Methodology, Supervision, Reviewing. Yaqi Wang: Conceptualization, Methodology, Project administration, Methodology, Visualization, Reviewing. Juan Ye: Conceptualization, Funding acquisition, Project administration, Methodology, Writing, Reviewing.

Competing interests

The authors declare no competing interests.

Additional information

Correspondence and requests for materials should be addressed to Y.W. or J.Y.

Reprints and permissions information is available at www.nature.com/reprints.

Publisher's note Springer Nature remains neutral with regard to jurisdictional claims in published maps and institutional affiliations.

Open Access This article is licensed under a Creative Commons Attribution 4.0 International License, which permits use, sharing, adaptation, distribution and reproduction in any medium or format, as long as you give appropriate credit to the original author(s) and the source, provide a link to the Creative Commons license, and indicate if changes were made. The images or other third party material in this article are included in the article's Creative Commons license, unless indicated otherwise in a credit line to the material. If material is not included in the article's Creative Commons license and your intended use is not permitted by statutory regulation or exceeds the permitted use, you will need to obtain permission directly from the copyright holder. To view a copy of this license, visit http://creativecommons.org/licenses/by/4.0/.

© The Author(s) 2022