

SCIENTIFIC REPORTS



OPEN

Head movement, an important contributor to human cerebrospinal fluid circulation

Received: 19 January 2016

Accepted: 26 July 2016

Published: 19 August 2016

Qiang Xu^{1,2}, Sheng-Bo Yu¹, Nan Zheng¹, Xiao-Ying Yuan¹, Yan-Yan Chi¹, Cong Liu^{1,2}, Xue-Mei Wang³, Xiang-Tao Lin⁴ & Hong-Jin Sui¹

The suboccipital muscles are connected to the upper cervical spinal dura mater via the myodural bridges (MDBs). Recently, it was suggested that they might work as a pump to provide power for cerebrospinal fluid (CSF) circulation. The purpose of this study was to investigate effects of the suboccipital muscles contractions on the CSF flow. Forty healthy adult volunteers were subjected to cine phase-contrast MR imaging. Each volunteer was scanned twice, once before and once after one-minute-head-rotation period. CSF flow waveform parameters at craniocervical junction were analyzed. The results showed that, after the head rotations, the maximum and average CSF flow rates during ventricular diastole were significantly increased, and the CSF stroke volumes during diastole and during entire cardiac cycle were significantly increased. This suggested that the CSF flow was significantly promoted by head movements. Among the muscles related with head movements, only three suboccipital muscles are connected to the upper cervical spinal dura mater via MDBs. It was believed that MDBs might transform powers of the muscles to CSF. The present results suggested that the head movements served as an important contributor to CSF dynamics and the MDBs might be involved in this mechanism.

The suboccipital area consists of complex anatomical structures. The myodural bridge (MDB) as dense soft tissue communication extends from the suboccipital musculatures to the cervical spinal dura mater^{1–15}. Among the suboccipital muscles, the rectus capitis posterior minor (RCPmi)^{1–6}, the rectus capitis posterior major (RCPma), the obliquus capitis inferior (OCI)^{7–11} give off the MDB respectively. The functional significance of the MDB is still a matter of research and debate. Certain studies proposed that MDBs might generally confer a mechanical advantage to the suboccipital muscles by protecting the spinal cord from dural enfolding^{1,3–5,7,8,10}. It was also suggested that the suboccipital muscle's reflexive myostatic response could be involved in placing the dura under tension via the MDB^{7,8,10,11} and that the myodural biofeedback might participate in maintaining the integrity of the subarachnoid space^{7,8}. Based on our recent study, a novel hypothesis on the physiological function of MDBs was proposed that suboccipital muscles might work as a pump via the MDBs to provide power for CSF circulation^{14,15}. In order to provide an evidence supporting this pump hypothesis, CSF flow at craniocervical junction was investigated by using cine phase-contrast (cine-PC) MR imaging before and after one-minute-head-rotation period in this study.

Results

The cardiac cycle-related CSF flow pulsations were depicted as CSF flow waveforms. Based on the waveforms, the CSF flow quantitative parameters of the craniocervical junction were calculated. And the results of both scans and the comparison between them are presented in Tables 1–4 and Fig. 1.

Temporal analysis. The temporal CSF dynamics parameters were presented in the Table 1 and included the mean values measured for the interval ranging from the R wave (peak of positive curve) to the onset of the diastolic CSF flow (R-D), the interval ranging from the R wave to the onset of the systolic CSF (R-S), the duration of the CSF systolic flow (DSF) and the duration of the CSF diastolic flow (DDF) (Fig. 2). No statistically significant

¹Department of Anatomy, Dalian Medical University, Dalian, 116044, China. ²Department of Radiology, The 403 Affiliated Hospital of Chinese PLA General Hospital, Dalian, 116021, China. ³Department of Radiology, Dalian Municipal Central Hospital, Dalian, 116033, China. ⁴Shandong Medical Imaging Research Institute, School of Medicine, Shandong University, Jinan, 250021, China. Correspondence and requests for materials should be addressed to S.-B.Y. (email: ysbdmu@126.com) or H.-J.S. (email: suihj@hotmail.com)

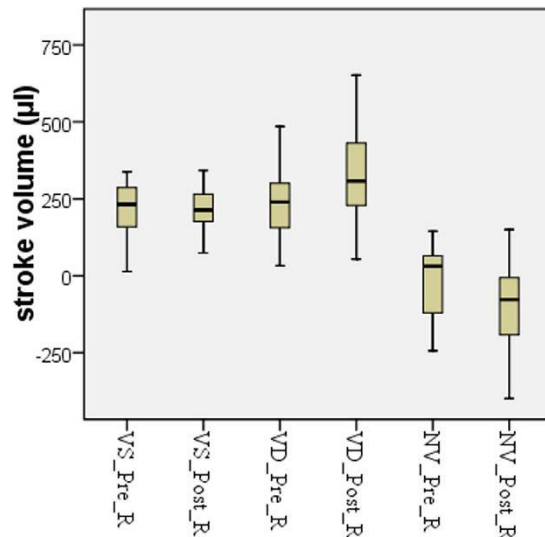

Figure 1. The CSF dynamics volumetric parameters were showed in Box and Whisker plots. Outliers were removed from forty cases. VS_Pre_R (Pre-rotation VS) and VS_Post_R (Post-rotation VS), $n = 38$; VD_Pre_R (Pre-rotation VD) and VD_Post_R (Post-rotation VD), $n = 37$, $p = 0.001$; NV_Pre_R (Pre-rotation NV) and NV_Post_R (Post-rotation NV), $n = 39$, $p = 0.003$.

difference in the temporal parameters was observed between the pre- and post-head rotation measurements (Table 1).

Amplitude analysis. The CSF dynamics amplitude parameters were presented in the Table 2 and included the mean values of the maximum systolic flow rate (MSFR), the maximum diastolic flow rate (MDFR), the average systolic flow rate (ASFR) and the average diastolic flow rate (ADFR) (Fig. 2). The MDFR and the ADFR were significantly increased after the one-minute-head-rotation period, but the MSFR and the ASFR remained unchanged (Table 2).

Volumetric analysis. The CSF dynamics volumetric parameters included the mean values of the systolic CSF flow volume (VS), the diastolic CSF flow volume (VD) and the net-flow volume (CSF stroke volume during the entire cardiac cycle, NV) (Fig. 2) and were presented in the Table 3. The value distribution of these parameters was showed in Fig. 1. The VD was significantly increased after the one-minute head rotation period, but the VS remained unchanged. As a result of the increase in the VD values, the NV was significantly increased in cranial direction after the one-minute head rotation period.

Furthermore, the detailed CSF stroke volume variations after the one-minute-head-rotation period were analyzed and results were presented in Table 4. Before the head rotation period, the orientation of the NV value represented a caudal direction in 22 subjects and a cranial direction in 18 subjects out of the 40 volunteers. In the subgroup with an initial caudal NV direction, the NV values were strengthened in the cranial orientation following the one-minute head rotation period in twenty subjects (20/22), whereas the NV values were strengthened in the caudal orientation in only two subjects (2/22). On the other, in the subgroup with an initial cranial NV direction, the NV values were strengthened in the cranial orientation in seven subjects (7/18) after the one-minute head rotation period, whereas the NV values were strengthened in the caudal orientation in eleven subjects (11/18). The change in the NV after the one-minute-head-rotation period differed significantly between both subgroups (p value, 0.002).

In the above results, among forty cases, a small number of measurements were found as outliers based on Box and Whisker Plots analysis. It was impossible to re-measure the subjects with outliers, so these outliers were not included in T-test. Additionally, the intervals between the one-minute-head-rotation and the second cine-PC scan ranged from 1.0–3.6 minutes, with a mean value of 1.9 ± 0.57 minutes, because of the process of re-positioning MRI scan ahead of the second cine-PC scan. During the scanning procedure, the heart beat of each subject was monitored. The mean heart rate values before and after the head rotation period were 70.7 ± 8.8 and 69.9 ± 7.3 beats per minute, respectively, showing no significant change in heart rate after the head rotation period (p value 0.320).

Discussion

The MDBs are dense connections extending from the suboccipital structures to the cervical dura sac^{1–15}. The functional significance of the MDB is still a matter of research and debate^{1,3–5,7,8,10,11,14,15}. Recently a novel hypothesis on the physiological function of MDBs was proposed that suboccipital muscles might work as a pump via the MDBs to provide power for CSF circulation^{14,15}.

This study assessed various parameters of the CSF flow waveform and provided an analysis of CSF flow pulsations in the entire cross-sectional area of the subarachnoid space at the level of the atlas upper border. Herein, CSF flow parameters were compared before and after one-minute-head-rotation period in 40 healthy volunteers.

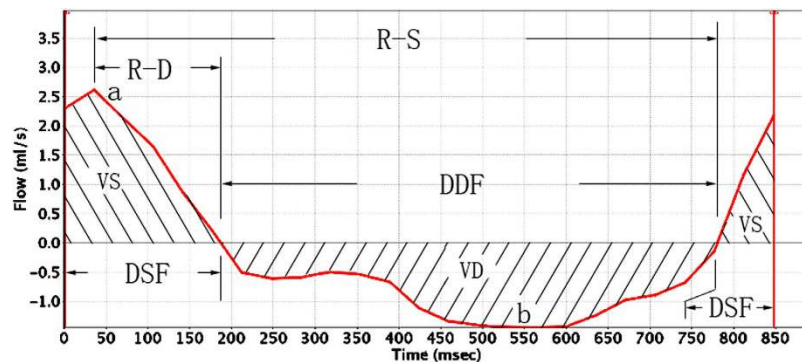

Figure 2. Example of a CSF flow rate waveform from one of the volunteers, with a graphical representation for most parameters analyzed. Positive waveform values correspond to systolic (craniocaudal orientation) CSF flow, whereas negative values correspond to diastolic (caudocranial orientation) CSF flow. R-D, the interval ranging from the R wave to the onset of the diastolic CSF flow; R-S, the interval ranging from the R wave to the onset of the systolic CSF flow; DSF, duration of the CSF systolic flow; DDF, duration of the CSF diastolic flow. a, peak of the systolic curve, representing the maximum systolic flow rate (MSFR); b, trough of the diastolic curve, representing the maximum diastolic flow rate (MDFR); VS, area under the systolic curve, representing the CSF flow volume during the systole; VD, area under the diastolic curve, representing the CSF flow volume during the diastole. In addition, some parameters obtained by calculations, the average systolic flow rate (ASFR) = VS/DSF, the average diastolic flow rate (ADFR) = VD/DDF, and the CSF stroke volume during the entire cardiac cycle (net flow volume, NV) = VS + VD.

Values	R-S		R-D		DSF		DDF	
	Pre-rotation	Post-rotation	Pre-rotation	Post-rotation	Pre-rotation	Post-rotation	Pre-rotation	Post-rotation
N	35		38		38		40	
Range	509.0~972.9	546.6~961.5	60.7~444.6	39.7~375.8	157.8~574.7	174.4~417.5	231.9~781.1	331.2~776.8
Mean ± SD	714.9 ± 110.9	731.5 ± 101.2	234.5 ± 94.6	208.4 ± 73.9	317.3 ± 97.53	288.4 ± 66.84	503.8 ± 107.37	539.5 ± 107.88
t Value	-0.985		1.553		1.745		-1.751	
p Value	0.332		0.129		0.089		0.088	

Table 1. Comparison of the temporal parameters obtained before and after the head rotation period. Note: Temporal values were given in milliseconds. The outliers were removed on the base of Box and Whisker Plots analysis.

Values	MSFR		MDFR		ASFR		ADFR	
	Pre-rotation	Post-rotation	Pre-rotation	Post-rotation	Pre-rotation	Post-rotation	Pre-rotation	Post-rotation
N	39		36		39		34	
Range	0.94~3.40	0.68~3.65	0.27~1.47	0.26~1.75	0.05~1.64	0.11~1.32	0.07~0.89	0.16~1.07
Mean ± SD	2.11 ± 0.60	2.11 ± 0.63	0.81 ± 0.34	0.98 ± 0.36*	0.75 ± 0.33	0.75 ± 0.30	0.43 ± 0.20	0.56 ± 0.24*
t Value	-0.048		-2.400		0.093		-2.654	
p Value	0.962		0.022		0.926		0.012	

Table 2. Comparison of the amplitude parameters obtained before and after the head rotation period. Note: Amplitude values were given in milliliter per second. The outliers were removed on the base of Box and Whisker Plots analysis. Stars show significantly difference.

The results demonstrate that CSF diastolic flow is significantly affected by the one-minute-head-rotation period. After the head rotation period, the MDFR was significantly increased from 0.81 ± 0.34 to 0.98 ± 0.36 ml/s, meanwhile the ADFR was significantly increased from 0.43 ± 0.20 to 0.56 ± 0.24 ml/s (Table 2). As a result of the increased diastolic CSF flow rate, the VD was found significantly increased after the head rotation period, from 232.5 ± 112.7 to 323.6 ± 143.9 μ l, and the NV was found significantly increased from -19.5 ± 118.4 to -113.2 ± 150.1 μ l after the head rotation period (Table 3).

Furthermore, the effects of head rotation on CSF circulation were different according to the initial NV flow direction before the head rotation period. In 90.9% of the subjects with an initial caudal NV flow direction, the NV flows were strengthened in the cranial orientation following the one-minute head-rotation period. In 61.1%

Values	VS		VD		NV	
	Pre-rotation	Post-rotation	Pre-rotation	Post-rotation	Pre-rotation	Post-rotation
N	38		37		39	
Range	13.4~365.7	73.9~342.8	33.0~-485.0	54.2~-651.0	-356.9~145.1	-519.2~150.2
Mean \pm SD	227.5 \pm 81.8	218.7 \pm 63.7	232.5 \pm 112.7	323.6 \pm 143.9*	-19.5 \pm 118.4	-113.2 \pm 150.1*
t Value	0.558		-3.495		3.227	
p Value	0.580		0.001		0.003	

Table 3. Comparison of the volumetric parameters acquired before and after the head rotation period.

Note: Volumetric values are given in microliter. The negative value above means flowing in cranial direction. The outliers were removed on the base of Box and Whisker Plots analysis. Stars show significantly difference.

Pre-rotation	Post-rotation		Total
	Strengthened in cranial orientation	Strengthened in caudal orientation	
Caudal direction	20 (90.9%)	2 (9.1%)	22 (100%)
Cranial direction	7 (38.9%)	11 (61.1%)	18 (100%)
Total	27	13	40

Table 4. Change tendency of CSF stroke volume following the one-minute-head-rotation period in two initial orientation subgroups (n = 40). Note: Chi-Square Test, $\chi^2 = 9.956$ (continuity correction), p value = 0.002.

of the subjects with an initial cranial NV flow direction, however, the NV flows were strengthened in the caudal orientation (Table 4). It meant that the effects of head rotations on the CSF circulation had individual differences, which depended on initial conditions of the CSF circulation before the head rotations.

In addition, above experimental results were detected 1.0–3.6 minutes after the one-minute head-rotation period because of the process of re-positioning MRI scan. These results implied that head rotations had markedly carry-over effect on the CSF circulation probably based on some mechanisms, e.g. motion inertia. The immediate effect of the head rotation might be more remarkable than its carry-over one. In future, it might be detected by recently developed real-time MRI techniques¹⁶.

It is well known that the total CSF volume in the adult is approximately 130 ml, of which about 60 ml is contained within the cranial cavity, and about 70 ml is stored within the vertebral canal¹⁷. A large amount of CSF runs through the craniocervical junction. In present study, we found that the CSF dynamics at craniocervical junction were significantly changed by the one-minute-head-rotation. Especially, the stroke volume during the entire cardiac cycle was increased significantly in cranial direction after the head rotations. Thus it was speculated that head movements could be a significant contributor to CSF dynamics in the craniocervical junction, besides mentioned factors in the past, such as heartbeat^{18,19} and respiration^{20–22}.

There are many muscles in the neck related with head movements. Among these muscles, the RCPmi, RCPma and OCI are connected to the upper cervical spinal dura mater via the MDBs and vertebral dural ligament^{1–15}. During the head rotation, the sub occipital muscles could draw the cervical dural sleeve by the MDB and then head movements might work like a muscle pump which drives CSF based on deformations of the dural sac. The results of this study provided a strong evidence to support the MDB functional hypothesis of Sui¹⁴ and Zheng¹⁵.

Except for the MDB connecting the head movements and the cervical dura mater, many other factors, for example head movement probably induced changes of the heart beat and respiration, etc., would likely be involved. It was well known that the heart beat is an important factor effecting CSF circulation^{18,19}. In the present study the CSF dynamics temporal parameters throughout the cardiac cycle and the amplitude parameters (MSFR, ASFR and VS) during the ventricular systole were found to remain unchanged after the one-minute-head-rotation period (Tables 1–3). Combined that the volunteers' heart beats were 70.7 \pm 8.8 and 69.9 \pm 7.3 bpm before and after the head rotation period respectively with no significant change between them, it was concluded that the effects of the heart beat on the CSF circulation were maintained constantly after the one-minute head-rotation period. As well as heart beats, respiration was found to affect the CSF flow in humans^{20–22}. In present study, each volunteer was required to perform continuous head rotations for a period of 60 seconds, while lying on their back on the MRI bed and their heads against the bed. For this was a light activity and meanwhile the effects of heart on the CSF circulation were maintained constantly after the one-minute head-rotation period, the effect of changes of respiration on the CSF circulation was speculated to be small.

Regarding the current prevailing clinical opinions, the hyperkinetic CSF flow in the Chiari malformation might result in associated signs and symptoms in patients, including syringomyelia, headaches, and other neurological findings^{23,24}. And the clinical relevance of the relationships between myodural bridges and cervicogenic or tension headaches syndromes was also proposed previously^{25–32}. In this regard our results might provide a new explanation for the pathophysiology of cervicogenic headaches based on the relationship of CSF circulation and head movements. Our recent study found that chronic headaches were correlated with the RCPmi. Patients with

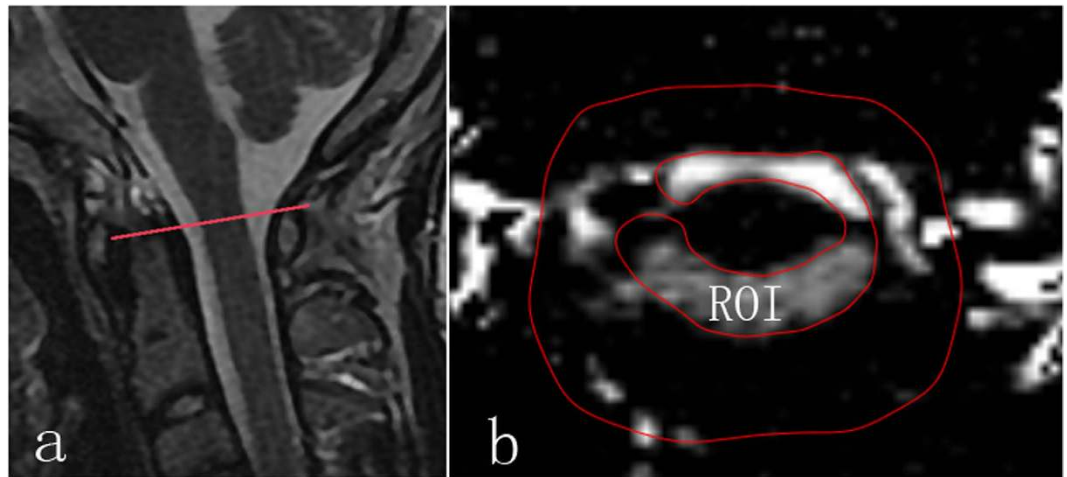

Figure 3. Example of MR images from one of the volunteers. The region of interest was the entire cross-sectional area of the subarachnoid space at the level of the atlas upper border. (a) Showing the level of upper border of the atlas (red line) in the median sagittal plane of head and neck; (b) the region of interesting (ROI, inner closed irregular contour) showing the entire cross-sectional area of the subarachnoid space in the transverse plane at the level of the atlas upper border. And the outer red line served as a guide line.

chronic headaches suffered from more obvious hypertrophy than that of the control group³³. It might be evidence supporting our assumption in the clinical manner.

In conclusion, the present investigation demonstrated that CSF circulation in the craniocervical junction is significantly propelled in cranial orientation by head rotations, and head movement is a novel important contributor to CSF dynamics. The connections between the upper cervical spine dura mater and the suboccipital musculatures, especially the MDBs, might be involved in above mechanism.

Methods

Materials. Approval from the Ethics Committee for Research at the Basic Medical College of Dalian Medical University was obtained for this study. The experimental protocol of this study was carried out in accordance with the approved guidelines. In this study, a group of forty adult volunteers (16 men, 24 women; aged 20–49 years; mean age, 26.2 ± 7.2 years), including most researchers involved in this study, was subjected to MR imaging (1.5T scanner, GE). Informed consent was obtained from all of them and none of them had any history of cardiovascular, neurological, endocrine and cervical disorders.

Cine-PC MR imaging. A cine-PC MR imaging method¹⁶ was used in this study to measure the cardiac-gated CSF flow through the transverse plane, at the level of the atlas upper border with a peripheral pulse trigger (e.g., finger photoplethysmography). Imaging parameters were collected as follows: TR, 33 ms; TE, 10 ms; flip angle, 20°; imaging matrix, 256×192 ; FOV, 240 cm²; section thickness, 5 mm; and 2 signal intensity average. The encoding direction was in the head-to-foot orientation for all volunteers. PC- images were obtained at each time points, for a total of 25 measurements equally distributed over the cardiac cycle. The imaging time duration varied between 2 to 4 minutes, depending on the volunteer's heart rate.

Before the cine-PC scan, sagittal T2 weighted images of head and neck were obtained by a quick MR scan to provide anatomic details. Based on the median sagittal images, a transverse plane for the cine-PC scan was designated at the level of the atlas upper border (Fig. 3a).

Each volunteer was scanned twice. The first scanning was performed after a resting period. After that, each volunteer was required to perform continuous head rotations for a period of 60 seconds, while lying on their back on the MRI bed and their heads against the bed. The head rotation speed was set at around 0.5 cycles per second. One head rotation cycle was counted when the head was rotated from median position to one side and next by another side and then return. Volunteers turned their heads according to the researcher's instructions for normalization of the one-minute-head-rotation. A scan for re-positioning underwent immediately after the one-minute-head-rotation period and then the second cine-PC scan followed.

Cine-PC images were transferred to an independent workstation (aw46mr) for CSF flow analysis using the Analyze (Report Card 4.0) software. Using the region-of-interest function of the Analyze software, an irregular contour was drawn manually to encompass the entire cross-sectional area of the subarachnoid space at the level of the atlas upper border (Fig. 3,b). The region-of-interest statistics output from the Analyze software included the mean velocity values (ml/s) [(the average speed of all pixels in the ROI) * (the area of the ROI)] at each time point during the cardiac cycle. Results were plotted as waveforms with flow rate on the y-axis and cardiac cycle fractions on the x-axis (Fig. 2). On the waveform, positive values corresponded to systolic (craniocaudal orientation) CSF flow and negative values corresponded to diastolic (caudocranial orientation) CSF flow. The CSF flow rate waveforms were analyzed according to the temporal and amplitude parameters (Fig. 2).

Data Analysis. The range, mean, and standard deviation were calculated for each parameter. All parameters were compared between both scans acquired before and after the one-minute head rotation period. Statistical significance was calculated using a paired sample t-test or Chi-Square test. A *p* value of less than 0.05 indicated a statistically significant difference.

References

- Hack, G. D., Koritzer, R. T., Robinson, W. L., Hallgren, R. C. & Greenman, P. E. Anatomic relation between the rectus capitis posterior minor muscle and the dura mater. *Spine (Phila Pa 1976)*. **20**, 2484–2486 (1995).
- Rutten, H. P., Szpak, K., van Mameren, H., Ten Holter, J. & de Jong, J. C. Anatomic relation between the rectus capitis posterior minor muscle and the dura mater. *Spine (Phila Pa 1976)*. **22**, 924–926 (1997).
- Humphreys, B. K., Kenin, S., Hubbard, B. B. & Cramer, G. D. Investigation of connective tissue attachments to the cervical spinal dura mater. *Clin Anat*. **16**, 152–159 (2003).
- Nash, L., Nicholson, H., Lee, A. S., Johnson, G. M. & Zhang, M. Configuration of the connective tissue in the posterior atlanto-occipital interspace: A sheet plastination and confocal microscopy study. *Spine (Phila Pa 1976)*. **30**, 1359–1366 (2005).
- Zumpano, M. P., Hartwell, S. & Jagos, C. S. Soft tissue connection between rectus capitis posterior minor and the posterior atlantooccipital membrane: A cadaveric study. *Clin Anat*. **19**, 522–527 (2006).
- Kahkeshani, K. & Ward, P. J. Connection between the spinal dura mater and suboccipital musculature: Evidence for the myodural bridge and a route for its dissection—A review. *Clin Anat*. **25**, 415–422 (2012).
- Scali, F., Marsili, E. S. & Pontell, M. E. Anatomical connection between the rectus capitis posterior major and the dura mater. *Spine (Phila Pa 1976)*. **36**, E1612–614 (2011).
- Scali, F. *et al.* Magnetic resonance imaging investigation of the atlanto-axial interspace. *Clin Anat*. **26**, 444–449 (2013a).
- Scali, F., Pontell, M. E., Enix, D. E. & Marshall, E. Histological analysis of the rectus capitis posterior major's myodural bridge. *Spine J*. **13**, 558–563 (2013b).
- Pontell, M. E., Scali, F., Marshall, E. & Enix, D. E. The obliquus capitis inferior myodural bridge. *Clin Anat*. **26**, 450–454 (2013a).
- Pontell, M., Scali, F., Enix, D. E., Battaglia, P. J. & Marshall, E. Histological examination of the human obliquus capitis inferior myodural bridge. *Ann Anat*. **195**, 522–526 (2013b).
- Mitchell, B. S., Humphreys, B. K. & O'Sullivan, E. Attachments of the ligamentum nuchae to cervical posterior spinal dura and the lateral part of the occipital bone. *J Manipul Physiol Ther*. **21**, 145–148 (1998).
- Dean, N. A. & Mitchell, B. S. Anatomic relation between the nuchal ligament (ligamentum nuchae) and the spinal dura mater in the craniocervical region. *Clin Anat*. **15**, 182–185 (2002).
- Sui, H. J. *et al.* Anatomical study on the connections between the suboccipital structures and the spinal dura mater. *Chinese journal of clinical anatomy*. **31**, 489–490 (2013).
- Zheng, N. *et al.* Definition of the To Be Named Ligament and Vertebroductal Ligament and Their Possible Effectson the Circulation of CSF. *PLoS One*. **9**, e103451, doi: 10.1371/journal.pone.0103451 (2014).
- Bhadelia, R. A. *et al.* Cough-Associated Changes in CSF Flow in Chiari I Malformation Evaluated by Real-Time MRI. *AJNR Am J Neuroradiol*. **37**, 825–30 (2016).
- Craven, J. Cerebrospinal fluid and its circulation. *Anaesth Intensive Care Med* **11**, 355–356 (2010).
- Hofmann, E., Warmuth-Metz, M., Bendszus, M. & Solymosi, L. Phase-contrast MR imaging of the cervical CSF and spinal cord: volumetric motion analysis in patients with Chiari I malformation. *Am J Neuroradiol*. **21**, 151–158 (2000).
- Quigley, M. F., Iskandar, B., Quigley, M. E., Nicosia, M. & Haughton, V. Cerebrospinal fluid flow in foramen magnum: temporal and spatial patterns at MR imaging in volunteers and in patients with Chiari I malformation. *Radiology*. **232**, 229–236 (2004).
- Bhadelia, R. A. *et al.* Physiology-based MR imaging assessment of CSF flow at the foramen magnum with a valsalva maneuver. *Am J Neuroradiol*. **34**, 1857–1862 (2013).
- Williams, B. Simultaneous cerebral and spinal fluid pressure recordings. I. Technique, physiology, and normal results. *Acta Neurochir (Wien)*. **58**, 167–185 (1981).
- Dreha-Kulaczewski, S. *et al.* Respiration is the major regulator of human CSF flow. *J Neurosci*. **35**, 2485–2491 (2015).
- Hentschel, S., Mardal, K. A., Lovgren, A. E., Linge, S. & Haughton, V. Characterization of cyclic CSF flow in the foramen and upper cervical spinal canal with MR flow imaging and computational fluid dynamics. *Am J Neuroradiol*. **31**, 997–1002 (2010).
- Wolpert, S. M., Bhadelia, R. A., Bogdan, A. R. & Cohen, A. R. Chiari I malformations: assessment with phase-contrast velocity MR. *Am J Neuroradiol*. **15**, 1299–1308 (1994).
- Alix, M. E. & Bates, D. K. A proposed etiology of cervicogenic headache: the neurophysiologic basis and anatomic relationship between the dura mater and the rectus capitis posterior minor muscle. *J Manipulative Physiol Ther*. **22**, 534–539 (1999).
- Tagil, S. M., Ozçakar, L. & Bozkurt, M. C. Insight into understanding the anatomical and clinical aspects of supernumerary rectus capitis posterior muscles. *Clin Anat*. **18**, 373–375 (2005).
- Bogduk, N. Cervicogenic Headache: anatomic basis and pathophysiologic Mechanisms. *Curr Pain Headache Rep*. **5**, 382–386 (2001).
- Haldeman, S. & Dagenais, S. Cervicogenic headaches: a critical review. *Spine J*. **1**, 31–46 (2001).
- Fernandez-De-Las-Penas, C. Clinical evaluation of cervicogenic headache: a clinical perspective. *J Man Manip Ther*. **16**, 81 (2008).
- Fumal, A. & Schoenen, J. Tension-type headache: current research and clinical management. *Lancet Neurol*. **7**, 70–83 (2008).
- Rix, G. D. & Bagust, J. Cervicocephalic kinesthetic sensibility in patients with chronic, nontraumatic cervical spine pain. *Arch Phys Med Rehabil*. **82**, 911–919 (2001).
- Hack, G. D. & Hallgren, R. C. Chronic headache relief after section of suboccipital muscle dural connections: A case report. *Headache*. **44**, 84–89 (2004).
- Yuan, X. D. *et al.* Correlation between chronic headaches and the rectus capitis posterior minor muscle: A comparative analysis of cross-sectional trail. *Cephalalgia*. (accepted 2016).

Acknowledgements

The present work was supported by National Natural Science Foundation of China (NSFC31571234), Natural Science Foundation of Liaoning Province (2014023017), and Liaoning province department of education funds (L2015156). We gratefully acknowledge the forty volunteers, which also include members of our research team, and whose contributions made this study possible.

Author Contributions

H.-J.S., S.-B.Y. and Q.X. conceived and designed the experiments. N.Z., Q.X., S.-B.Y., C.L., X.-M.W. and Y.-Y.C. carried out experiments. S.-B.Y., Q.X., X.-Y.Y., X.-M.W. and H.-J.S. data analysis. Q.X. and S.-B.Y. wrote the manuscript. H.-J.S. and X.-T.L. reviewed the manuscript.

Additional Information

Competing financial interests: The authors declare no competing financial interests.

How to cite this article: Xu, Q. *et al.* Head movement, an important contributor to human cerebrospinal fluid circulation. *Sci. Rep.* **6**, 31787; doi: 10.1038/srep31787 (2016).



This work is licensed under a Creative Commons Attribution 4.0 International License. The images or other third party material in this article are included in the article's Creative Commons license, unless indicated otherwise in the credit line; if the material is not included under the Creative Commons license, users will need to obtain permission from the license holder to reproduce the material. To view a copy of this license, visit <http://creativecommons.org/licenses/by/4.0/>

© The Author(s) 2016