#### Check for updates

#### OPEN ACCESS

EDITED BY Linan Zeng, McMaster University, Canada

REVIEWED BY Jun Arai, Showa University, Japan Jacqueline Brown, Emory University, United States

\*CORRESPONDENCE Zhengsheng Zou, ⋈ zszou302@163.com

<sup>†</sup>These authors have contributed equally to this work

#### SPECIALTY SECTION

This article was submitted to Drugs Outcomes Research and Policies, a section of the journal Frontiers in Pharmacology

RECEIVED 23 October 2022 ACCEPTED 16 December 2022 PUBLISHED 09 January 2023

#### CITATION

Liu Z, Zhu Y, Xie H and Zou Z (2023), Immune-mediated hepatitis induced by immune checkpoint inhibitors: Current updates and future perspectives. *Front. Pharmacol.* 13:1077468. doi: 10.3389/fphar.2022.1077468

#### COPYRIGHT

© 2023 Liu, Zhu, Xie and Zou. This is an open-access article distributed under the terms of the Creative Commons Attribution License (CC BY). The use, distribution or reproduction in other forums is permitted, provided the original author(s) and the copyright owner(s) are credited and that the original publication in this journal is cited, in accordance with accepted academic practice. No use, distribution or reproduction is permitted which does not comply with these terms.

# Immune-mediated hepatitis induced by immune checkpoint inhibitors: Current updates and future perspectives

## Zherui Liu<sup>1,2†</sup>, Yun Zhu<sup>1†</sup>, Huan Xie<sup>1†</sup> and Zhengsheng Zou<sup>1,2,3</sup>\*

<sup>1</sup>Senior Department of Hepatology, the Fifth Medical Center of PLA General Hospital, Beijing, China, <sup>2</sup>Peking University 302 Clinical Medical School, Beijing, China, <sup>3</sup>Medical School of Chinese PLA, Beijing, China

In recent years, cancer immunotherapy has made remarkable achievements. Immune checkpoint inhibitors (ICIs) have been used successfully in several types of cancer in the past decade. However, expanded indication and increased use of Immune checkpoint inhibitors have resulted in increased reports of toxicity called immune-related adverse events (irAEs). Due to the unique immunological characteristics of the liver, a hepatic immune-related adverse events has also been reported, which is usually termed Immunemediated hepatitis (IMH). So far, it is generally considered that the mechanism of IMH induced by Immune checkpoint inhibitors is mainly the overactivation of T cells. It has been reported that the incidence of IMH ranges from 1% to 15%. Because of the lack of specific markers, a diagnosis of exclusion of IMH is critical. Although most IMH is mild and recoverable, several death cases have been reported, which has been increasingly concerned. This review summarizes the current understanding of the pathophysiology, epidemiology, diagnosis, management and prognosis of IMH caused by Immune checkpoint inhibitors. It also discusses the controversial issues in IMH, such as the role of liver biopsy, grading criteria, risk factors, rational treatment strategies with steroids, and the timing of Immune checkpoint inhibitors rechallenging, which may provide helpful information for IMH in future clinical practice.

#### KEYWORDS

cancer, immunotherapy, immune checkpoint inhibitors, immune-related adverse events, drug-induced liver injury, hepatitis

# Introduction

In the past decade, immune checkpoint inhibitors (ICIs) have developed rapidly in the application of advanced malignancies (Bagchi et al., 2021). According to the targets of immune checkpoint molecules which act as negative regulators of T cells function in cancer immunological process, there are three main types of ICIs so far: cytotoxic T-lymphocyte-associated protein 4 (CTLA-4), programmed cell death protein 1 (PD-1) and programmed death-ligand 1 (PD-L1) (Qin et al., 2019; Kotanides et al., 2020). ICIs, the monoclonal antibodies of these molecules, have been exploited to block these immune checkpoint molecules, enhance

T cells function and finally recover anti-tumor activity in the host. Since a CTLA-4 inhibitor, ipilimumab, has been approved by America food and drug administration against advanced-stage melanoma in 2011 (Hodi et al., 2010), ICIs have become a hotspot and have revoluted treatments of various cancers (Table 1).

However, with the wide application of ICIs, several unexpected immunological and inflammatory events, termed immune-related adverse events (irAEs), have been reported (Michot et al., 2016). It has been demonstrated that irAEs result from overactive immune response, which can affect almost any organ, especially skin, liver, endocrine and gastrointestinal tract (Regev et al., 2020). As an essential organ of drug metabolism, liver is one of the frequently affected organs in cancer immunotherapy and its injury caused by ICIs is usually termed immune-mediated hepatitis (IMH). It has been reported that IMH is the third most frequent adverse event (5%–10%), after dermatologic toxicity (44%–68%) and gastrointestinal adverse reactions (35%–50%) (Kroner et al., 2019). In recent years, the incidence of IMH has increased. Although most IMH cases are mild, there is a risk of acute liver failure and even death if the diagnosis or management is not properly (Vozy et al., 2019; Yamamoto et al., 2021), especially in hepatocellular carcinoma (HCC) patients on a background of chronic liver diseases. Furthermore, inappropriate interventions of IMH may cause the failure of cancer immunotherapy. Therefore, IMH has become an increasing concern and a large amount of clinical data has accumulated.

This review aims to discuss the pathophysiology, epidemiology, diagnosis, management and prognosis of IMH caused by ICIs and provide references for the clinical application of ICIs.

# Underlying mechanisms of IMH

The critical step for ICIs in cancer immunotherapy is the activation of T cells. As mentioned above, CTLA-4, PD-1 and

Target	Drug name	Indications	Time to market
CTLA-4	Ipilimumab (Yervoy) <sup>a,b</sup>	Melanoma, advanced RCC, MSI-H or dMMR CRC, HCC, metastatic NSCLC, MPM, esophageal cancer	2011
PD-1	Nivolumab (Opdivo) <sup>a,b</sup>	Melanoma, NSCLC, MPM, advanced RCC, classical hodgkin lymphoma, HNSCC, urothelial carcinoma, MSI-H or dMMR CRC, HCC, esophageal cancer, gastric cancer, gastroesophageal junction cancer, and esophageal adenocarcinoma	2014
PD-1	Pembrolizumab (Keytruda) <sup>a,b</sup>	Melanoma, NSCLC, HNSCC, classical hodgkin lymphoma, PMBCL, urothelial carcinoma, MSI-H or dMMR CRC, gastric cancer, esophageal cancer, cervical cancer, HCC, MCC, RCC, endometrial carcinoma, TMB-H solid tumors, cutaneous squamous cell carcinoma, TNBC	2014
PD-L1	Atezolizumab (Tecentriq) <sup>a,b</sup>	Locally advanced or metastatic urothelial carcinoma, metastatic NSCLC, SCLC, HCC, melanoma	2016
PD-L1	Avelumab (Bavencio) <sup>a</sup>	Metastatic MCC, locally advanced or metastatic urothelial carcinoma, advanced RCC	2017
PD-L1	Durvalumab (Imfinzi) <sup>a,b</sup>	NSCLC, SCLC	2017
PD-1	Toripalimab <sup>b</sup>	Melanoma, metastatic nasopharyngeal carcinoma, metastatic urothelial carcinoma	2018
PD-1	Sintilimab <sup>b</sup>	Classical hodgkin lymphoma, NSCLC, HCC	2018
PD-1	Cemiplimab (Libtayo)ª	Cutaneous squamous cell carcinoma, basal cell carcinoma, NSCLC	2018
PD-1	Camrelizumab <sup>b</sup>	Classical hodgkin lymphoma, advanced HCC, advanced or metastatic esophageal squamous carcinoma, nasopharyngeal carcinoma	2019
PD-1	Tislelizumab <sup>b</sup>	Classical hodgkin lymphoma, metastatic urothelial carcinoma, metastatic NSCLC, HCC, esophageal squamous carcinoma	2019
PD-1	Penpulimab <sup>b</sup>	Classical hodgkin lymphoma	2021
PD-1	Zimberelimab <sup>b</sup>	Classical hodgkin lymphoma	2021
PD-L1	Envafolimab <sup>b</sup>	MSI-H or dMMR CRC	2021
PD-L1	Sugemalimab (Cejemly) <sup>b</sup>	NSCLC	2021

TABLE 1 Immune checkpoint inhibitors and their indications.

<sup>a</sup>Approved by U.S. Food and Drug Adminstration.

<sup>b</sup>Approved by National Medical Products Administration (China).

CTLA-4, cytotoxic T-lymphocyte associated protein four; PD-1, programmed cell death protein 1; PD-L1, programmed death-ligand 1; RCC, renal cell carcinoma; MSI-H, microsatellite instability-high; dMMR, deficient mismatch repair; CRC, colorectal cancer; HCC, hepatocellular carcinoma; NSCLC, non-small cell lung cancer; MPM, malignant pleural mesothelioma; HNSCC, head and neck squamous cell cancer; SCLC, small Cell Lung Cancer; PMBCL, primary mediastinal large B-cell lymphoma; MCC, merkel cell carcinoma; TMB-H, tumor mutational burden-high; TNBC, triple-negative breast cancer.

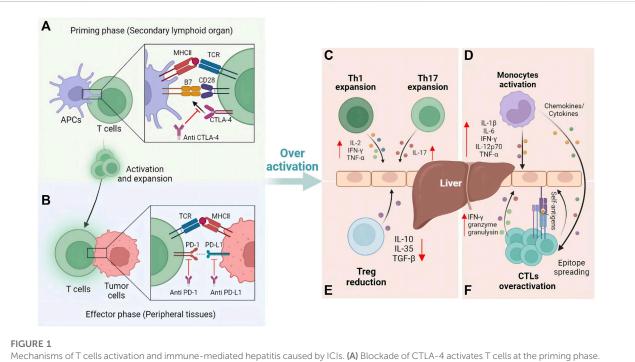

(B) Further anti-tumor effect induced by the blockade of PD-1 and PD-L1 occurs in the effector phase. Once liver self-tolerance impairs, immune cells such as (C) Th cells, (D) Monocytes, (E) Treg cells, and (F) cytotoxic T cells will be involved in the pathophysiological process of immune-mediated hepatitis.

PD-L1 are three current ICIs targets. However, the mechanisms of these ICIs are different. It has been demonstrated that the CTLA-4 inhibitors play a role in the initial phase, while PD-1 and PD-L1 inhibitors are involved in the effector phase (Buchbinder and Desai, 2016). In the initial stage, CTLA-4 on T cells competitively binds with CD28 to B7-1 and B7-2 on antigen presenting cells (APCs), inhibiting the activation of T cells (Figure 1A). CTLA-4 inhibitors can enhance T cell activation by binding to CTLA-4 and increasing CD28 and B7 costimulatory signals (Yang et al., 2020). In the effector phase, binding of PD-1 on T cells and PD-L1 on tumor cells inhibits T cells activation and allows tumor cells to evade immune surveillance (Figure 1B). Similar to CTLA-4 inhibitors, PD-1/PD-L1 inhibitors can block this binding and enhance the anti-tumor effect of T cells (Peeraphatdit et al., 2020).

To date, the mechanism of IMH caused by ICIs has not been fully elucidated. However, the unique immunological features of the liver are crucial to the pathogenesis of IMH. Portal circulation connects the liver to the intestines, thus making the liver the first site to detoxify the blood entering the portal circulation and to process many antigen exposures. Therefore, the liver has evolved specific immune mechanisms to protect the organism from pathogens while maintaining a state of immunotolerance to harmless antigens from the intestine (Crispe, 2014). As one of the key mechanisms of liver immunotolerance, PD-L1 expressed on hepatic non-parenchymal cells including hepatic stellate cells, Kupffer cells and dendritic cells, together with CTLA-4 expressed on CD4<sup>+</sup> Treg cells, protect the liver from autoimmune responses to antigens by downregulating effector T cells (Makarova-Rusher et al., 2015). However, due to the use of ICIs blocking these key modulatory pathways, T cells may be overactive and the immune tolerance of the liver can be broken, making it susceptible to acute inflammatory response, which further induces hepatitis (Gudd and Possamai, 2022).

Current evidence suggests several primary mechanisms of IMH: Firstly, expansion of T helper cells in ICIs therapy such as Th1 and Th17 cells increase the levels of proinflammatory cytokines (IL-2, IFN-y, TNF) production, which can go on to activate cytotoxic T lymphocytes (Figure 1C), as well as innate immune cells such as macrophages and natural killer cells (Gudd et al., 2021). Secondly, ICIs induce the activation of monocytes and lead to formation of an inflammatory environment related to IMH (Figure 1D) (Gudd et al., 2021). Thirdly, reduction of regulatory T cells (Treg) caused by ICIs can reduce anti-inflammatory cytokines such as interleukin (IL) -10, IL-35, TGF-β and modulate the interaction between adaptive-innate immunity (Figure 1E) (Vignali et al., 2008). Additionally, clonal expansion of CD8<sup>+</sup> T cells and epitope spreading is another mechanism of IMH (Vanderlugt and Miller, 2002; Das et al., 2015; Riaz et al., 2017). ICIs could stimulate the proliferation of CD8<sup>+</sup> T cells to overcome immune tolerance, which could further upregulate proliferative and cytotoxic genes such as IFN-y, granzyme and granulysin. At the same time, epitope spreading causes an indiscriminate immune reaction to self-antigens (Figure 1F).

Pathway	Agent	Dose	Indication	Patients, n	Incidence of all grades of IMH, n (%)	Incidence of grade 3/4 of IMH, n (%)	Ref
CTLA-4	Ipilimumab	3 mg/kg every 3 weeks for four dosages	Melanoma	151	4 (2.65)	2 (1.32)	Aamdal et al. (2022)
		3 mg/kg every 3 weeks for four dosages	Melanoma	256	3 (1.17)	1 (0.39)	Robert et al. (2015)
		10 mg/kg every 3 weeks for four dosages	Melanoma	57	8 (14.04)	7 (12.28)	Weber et al. (2009)
		10 mg/kg every 3 weeks for four dosages	Melanoma	71	2 (2.82)	2 (2.82)	Wolchok et al. (2010)
PD-1 PD-L1	Nivolumab	3 mg/kg every 2 weeks	Melanoma	313	1 (0.32)	1 (0.32)	Wolchok et al. (2022)
		240 mg every 2 weeks	Advanced NSCLC	391	5 (1.28)	4 (1.02)	Paz-Ares et al. (2022)
		480 mg every 4 weeks	Melanoma	359	9 (2.51)	4 (1.11)	Tawbi et al. (2022)
	Cemiplimab	350 mg every 3 weeks	Advanced NSCLC with PD- L1 of ≥50%	355	2 (0.56)	2 (0.56)	Sezer et al. (2021)
		350 mg every 3 weeks	Recurrent or metastatic cervical carcinoma	300	0 (0.00)	4 (1.33)	Tewari et al. (2022)
		3 mg/kg every 2 weeks	cSCC with or without metastatic	78	1 (1.28)	1 (1.28)	Migden et al. (2020)
	Pembrolizumab	200 mg every 3 weeks	Melanoma	509	9 (1.77)	7 (1.38)	Eggermont et al. (2018)
		10 mg/kg every 3 weeks for four dosages	Melanoma	277	5 (1.81)	5 (1.81)	Robert et al. (2015)
		200 mg every 3 weeks	HCC	104	3 (2.88)	3 (2.88)	Zhu et al. (2018)
		200 mg every 3 weeks	НСС	279	5 (1.79)	4 (1.43)	Finn et al. (2020a)
	Atezolizumab	1200 mg every 3 weeks	Advanced NSCLC	68	1 (1.47)	1 (1.47)	Cho et al. (2022)
		1200 mg every 3 weeks	Muscle-invasive urothelial carcinoma	390	36 (9.23)	9 (2.31)	Bellmunt et al. (2021)
	Avelumab	10 mg/kg every 2 weeks	Clear-cell renal- cell carcinoma	55	3 (5.45)	2 (3.64)	Choueiri et al. (2018)
	Durvalumab	1500 mg every 4 weeks	Urothelial carcinoma	345	1 (0.29)	1 (0.29)	Powles et al. (2020)
Combination Therapy	Nivolumab plus ipilimumab	1 mg/kg nivolumab plus 3 mg/kg ipilimumab every 3 weeks for four dosages	Melanoma	313	7 (2.23)	5 (1.60)	Hodi et al. (2018)
		1 mg/kg nivolumab plus 3 mg/kg ipilimumab once every 3 weeks for four dosages, followed by nivolumab 3 mg/kg once every 2 weeks	Melanoma	313	1 (0.32)	1 (0.32)	Wolchok et al. (2022)

#### TABLE 2 Incidence of immune-mediated hepatitis according to different treatment regimens with immune checkpoint inhibitors.

(Continued on following page)

Pathway	Agent	Dose	Indication	Patients, n	Incidence of all grades of IMH, n (%)	Incidence of grade 3/4 of IMH, n (%)	Ref
		nivolumab 1 mg/kg plus ipilimumab 3 mg/kg every 3 weeks for four dosages, followed by nivolumab 240 mg every 2 weeks	HCC	49	10 (20.41)	10 (20.41)	Yau et al. (2020)
		Nivolumab3 mg/kg plus ipilimumab 1 mg/kg every 3 weeks for four dosages, followed by nivolumab 240 mg every 2 weeks	HCC	49	6 (12.24)	5 (10.20)	Yau et al. (2020)
		Nivolumab 3 mg/kg every 2 weeks plus ipilimumab 1 mg/kg every 6 weeks	HCC	49	3 (6.12)	3 (6.12)	Yau et al. (2020)
	Pembrolizumab plus ipilimumab	200 mg pembrolizumab every 6 weeks every 3 weeks, followed by ipilimumab 1 mg/kg	Metastatic NSCLC	282	5 (1.77)	4 (1.42)	Boyer et al. (2021)
		2 mg/kg pembrolizumab every 3 weeks, followed by 1 mg/kg ipilimumab every 3 weeks for four dosages, followed by 2 mg/kg pembrolizumab every 3 weeks	Melanoma	153	15 (9.80)	9 (5.88)	Long et al. (2017)

#### TABLE 2 (Continued) Incidence of immune-mediated hepatitis according to different treatment regimens with immune checkpoint inhibitors.

In addition, due to the high exogenous antigens exposure such as LPS in the liver, Kuffer cells and liver sinusoidal endothelial cells (LSECs) express the adhesion molecules intercellular adhesion molecule 1 (ICAM-1) and vascular cell adhesion molecule 1 (VCAM-1). These continuously expressed adhesion molecules and the slow blood flow in the hepatic sinusoids promote the interaction of activated CD8<sup>+</sup> T cells in the systemic circulation with Kuffer and LSECs, leading to the retention of activated CD8+ T cells in the liver (Mehal et al., 1999; John and Crispe, 2004). Upon retention, these cells bind and secrete IFN-y through their FasL molecules and Fas expressed by Kuffer cells, inducing TNF-a secretion by Kuffer cells (Murray and Crispe, 2004), which would induce hepatocytes sensitive and susceptible to Fas-induced and IFN-y-mediated apoptosis (Horras et al., 2011; Faletti et al., 2018), leading to hepatocyte injury. Although this hypothetical mechanism may not answer why IMH occurs in only a subset of patients on ICI treatment and not in most patients, this hypothesis provides a possible mechanism of IMH, further studies are still needed.

# Incidence

The incidence of IMH is mainly counted through the reports of irAEs in clinical trials. Up to date, most trials defined the occurrence and grades of irAEs based on the common criteria for adverse events (CTCAE), which was used by referring to the elevations of aminotransferase (ALT), aspartate transaminase (AST), alkaline phosphatase (ALP) and total bilirubin based on the upper limit of normal (ULN).

The reported incidence of IMH varies according to the different agents, dosages and indications (Regev et al., 2020). It has been described that the incidence of all grades of IMH widely ranges from 1% to 15%, and the incidence of grade 3 or four ranges from 1% to 10% (Table 2). The incidence of IMH caused by CTLA-4 inhibitors (2%-15%) usually demonstrates an increased risk compared to those using PD-1 (0%-3%) or PD-L1 (0%-6%) inhibitors (Weber et al., 2009; Robert et al., 2015; Choueiri et al., 2018; Aamdal et al., 2022). Meanwhile, a higher dose of CTLA-4 inhibitors appears to increase the incidence of ICIs induced IMH. For melanoma patients who received ipilimumab, monotherapy with high doses (10 mg/kg) may cause an increased incidence compared to lower doses (3 mg/kg) (Wolchok et al., 2010; Robert et al., 2015). Furthermore, combination therapy seems more likely to cause IMH than monotherapy. In a phase III clinical trial of CheckMate 067, patients with advanced melanoma who received ipilimumab plus nivolumab were reported a higher incidence of IMH than those who received ipilimumab or nivolumab alone (Wolchok et al., 2022). In another clinical trial, KEYNOTE-598, patients with non-small-cell lung cancer who received pembrolizumab plus ipilimumab reported a approximate incidence of all grades of IMH compared to those who received pembrolizumab alone. However, the incidence of

CTLA-4, cytotoxic T-lymphocyte associated protein four; PD-1, programmed cell death protein 1; PD-L1, programmed death-ligand 1; NSCLC, non-small-cell lung cancer; HCC, hepatocellular carcinoma; cSCC, cutaneous squamous cell carcinoma.

grade 3/4 IMH was higher in the combined treatment group than in the monotherapy group, suggesting that combined therapy of ICIs may be associated with more severe IMH (Boyer et al., 2021). Furthermore, compared to IMH caused by ICIs in other tumors, the incidence of IMH in patients with HCC may be slightly higher (Zhu et al., 2018; Sangro et al., 2020). Similar to other tumors, the incidence of IMH with combined therapy is much higher than those received monotherapy in HCC (Zhu et al., 2018; Finn et al., 2020a; Yau et al., 2020). The background of chronic liver disease and the influence of the primary location of HCC may partly explain the higher incidence of IMH in HCC. However, the incidence of IMH may be overestimated due to causes other than ICIs, such as other drugs, viral reactivation or tumor progression. More rigorous assessment and differential diagnosis need to be developed.

In addition, it is worth noting that there are some commonalities between other irAEs and IMH. The incidence of other irAEs was also associated with different treatment strategies. It has been reported that the incidence of rash, colitis and diarrhea is higher in patients treated with anti-CTLA-4 than in patients treated with PD-1 (33% vs. 26%, 12% vs. 1%, 33% vs. 20%) (Kroner et al., 2019). The risk of non-hepatic irAEs has been demonstrated to be dose dependent in anti-CTLA-4 agents (Ascierto et al., 2017). Meanwhile, compared to monotherapy, combined immunotherapy has higher incidence in most of irAEs and more than 60% of patients treated with combined therapy have been reported to occur severe irAEs (Wolchok et al., 2017; Esfahani et al., 2019). Furthermore, nearly half of IMH patients are reported to have concomitant non-hepatic irAEs such as pneumonia, pituitary inflammation, hyperthyroidism and pancreatitis, which may precede the diagnosis of IMH (De Martin et al., 2018; Huffman et al., 2018).

Although IMH occurs less commonly than some other nonhepatic irAEs, fatal cases have been observed in both clinical trials and post marketing phase. A meta-analysis investigated the fatality rates caused by ICIs, which indicated that in 613 reported fatal cases, 124 were secondary to IMH. Furthermore, in this study, of all fatal cases, 31 (5.1%) in the ipilimumab group, 74 (12.1%) in the anti-PD-1/PD-L1 group and 19 (3.1%) in the combined therapy group were caused by IMH. The study further analyzed the patients with melanoma from seven international academic medical centers and found that 21 fatal cases were reported, of which 5 (23.8%) cases were caused by IMH, followed by myocarditis (28.6%) and colitis/ enteritis (28.6%) (Wang et al., 2018). These studies suggest that IMH accounts for a high proportion of fatal irAEs, which is noteworthy and has important clinical significance.

# **Risk factors**

Although certain risk factors have been associated with irAEs during ICIs therapy, the risk factors associated with IMH have not

been fully elucidated (Yang et al., 2020). There are several risk factors have been demonstrated until now, such as the therapeutic strategy of ICIs, background in chronic liver diseases, and some other factors demonstrated by several clinical reports.

#### Therapeutic strategy

From the perspective of the treatment strategy of ICIs, it has been reported that the incidence of irAEs in monotherapy of anti-CTLA-4 is higher than that in anti-PD-1 or PD-L1, which suggests that the types of ICIs may be a risk factor in IMH. Furthermore, the risk of incidence of IMH is correlated with the dosage of ICIs. In a study of ipilimumab for melanoma, serious hepatic adverse events were more common at 10 mg/kg compared to the dosage of 3 mg/kg (30% vs. 0%) (Wolchok et al., 2010). Additionally, ipilimumab plus nivolumab combination therapy and previous ICI treatment are two independent risk factors for IMH, respectively (Kitagataya et al., 2020; Yamamoto et al., 2021).

As for the drugs other than ICIs, it has been reported that acetaminophen was associated with a 2.1-fold increased risk of all grades of IMH and the use of 3-hydroxy-3-methyl-glutaryl-coenzyme reductase inhibitors was associated with a 4.7-fold increased risk of grade 3 or higher IMH compared with untreated (Cho et al., 2021).

## Chronic liver diseases

For patients with a background in chronic liver diseases, the incidence of IMH is higher than that of patients without liver dysfunction (Sangro et al., 2020). However, a clinical trial has reported no relation between the occurrence of IMH and the background of viral hepatitis in HCC patients who received nivolumab monotherapy (El-Khoueiry et al., 2017). A retrospective study on a total of 135 patients who received PD-1 inhibitors has reported 8 cases occurred IMH, two cases of combined non-alcoholic fatty liver disease (NAFLD) and one case of combined alcoholic liver disease, which suggests that some liver disease other than chronic viral hepatitis may also increase the risk of IMH (Sawada et al., 2020). Further analysis in the study has shown a significant correlation between NAFLD and IMH (hazard ratio [HR] = 29.34, p = 0.003). Furthermore, several studies have demonstrated that patients with autoimmune disorders such as thyroiditis or rheumatological have a higher risk of IMH during ICIs therapy (Johnson et al., 2016; Abdel-Wahab et al., 2018). However, there is still no available data supporting this tendency in autoimmune hepatitis, which needs further investigation.

#### Other factors

For sex, a retrospective study confirmed that male (HR = 1.608, p < 0.05) was an independent risk factor for IMH (Cho

et al., 2021). However, another study has reported that females are significantly associated with higher grade IMH compared to males, which still exists a divergence and further studies are necessary to draw a definite conclusion (Kitagataya et al., 2020). Furthermore, for age, a study by Cho et al. demonstrated that patients younger than 65 years old (HR = 1.527, p < 0.05) was another independent risk factor for IMH (Cho et al., 2021), which may be due to the immunosenescence as people age (Nishijima et al., 2016).

Secondly, as for the types of cancer, a Japanese study reported that malignant melanoma was significantly and independently associated with increased risk of IMH (odd ratio [OR] = 11.6, p = 0.002) (Yamamoto et al., 2021), which suggested that comprehensive and systematic evaluation should be carried out in malignant melanoma patients who received ICIs therapy to reduce the risk of IMH. Additionally, the risk of IMH has been reported to be associated with patients with primary liver cancer. It has shown higher elevations of ALT, AST, total bilirubin, and more severe grade of IMH in patients with primary liver cancer compared to patients with other solid tumors (Fu et al., 2021), which suggests that more concern should be paid to the occurrence of IMH in HCC patients during ICIs administration.

Furthermore, fever over 38°C within 24 h of initial ICI treatment was also identified as another risk factor for IMH (HR = 6.21, p < 0.001) (Mizuno et al., 2020). In sum of these studies, risk factors of IMH need to be further investigated, which may be helpful to reveal the underlying mechanisms of IMH caused by ICIs and to improve the diagnosis and management of IMH in clinical practice in the future.

# Diagnosis

Although most cases of IMH are asymptomatic, a few patients may present with fatigue, abdominal discomfort, fever, rash, and rarely jaundice (Huffman et al., 2018; Riveiro-Barciela et al., 2020). Acute liver failure is also rarely present in the initial stage of IMH. Furthermore, the clinical presentation is demonstrated to vary in different types of ICIs. It has been reported that fever is more prevalent in CTLA-4 inhibitors than in PD-1 and PD-L1 inhibitors (De Martin et al., 2018). The pattern of IMH commonly presents the type of hepatocellular injury, while a cholestatic or mixed liver injury pattern may also be observed, which is more commonly secondary to PD-1 and PD-L1 inhibitors (De Martin et al., 2018; Imoto et al., 2019).

Abnormal elevations of serum liver enzymes in liver function tests are usually indexed in the diagnosis of IMH. Elevations of ALT or AST more than two times ULN should be concerned. Sometimes it should also be concerned mild to moderate elevation of serum ALP >2.5  $\times$  ULN, and abnormal elevation of total bilirubin >1.5  $\times$  ULN. Since the IMH is usually

asymptomatic or has non-specific symptoms, many cases are diagnosed during monitoring during ICI therapy. Furthermore, specific biomarkers of IMH have not been elucidated. Although recent studies have demonstrated that human leukocyte antigen and IL-6 are susceptible to liver injury induced by ICIs, there is no specificity in IMH, which needs more studies to verify (Chowell et al., 2018; Valpione et al., 2018). For time to onset of IMH, it has been reported that the onset time of IMH is between 4 and 12 weeks or after 3 times of ICIs infusion, the onset time of IMH induced by CTLA-4 inhibitors is sooner than that induced by PD-1 and PD-L1 inhibitors (De Martin et al., 2018).

The 2019 European Association for the Study of the Liver (EASL) guideline for drug-induced liver injury (DILI) classified IMH as a special type of DILI (European Association for the Study of the Liver, 2019). Similar to idiosyncratic DILI, IMH is a diagnosis of exclusion and it is essential to assess the causality in patients with abnormal liver function tests to confirm IMH (Regev et al., 2014). The Roussel Ucalf Causality Assessment Method (RUCAM) scale is a well-established tool to assess the likelihood of DILI and is recommended to assist the diagnosis of IMH by some hepatologic experts (Danan and Teschke, 2015), which includes the assessment of onset time after therapy, the course of liver enzymes after drugs cessation, response to drug reexposures, alcohol use, age, and concomitant drugs (Hoofnagle and Bjornsson, 2019). However, the RUCAM scale in IMH diagnosis is less application in the diagnosis of IMH. It should be further verified in clinical practice to evaluate whether RUCAM is suitable for the IMH diagnosis.

### Differential diagnosis

The differential diagnosis of IMH is still challenging as the existing a lot etiologies of abnormally elevated liver enzymes, which mainly include drugs other than ICIs, viral infection, autoimmune and metabolic diseases, tumor-related causes, biliary diseases, musculoskeletal and cardiovascular system diseases (Shantakumar et al., 2016; Ricart, 2017). Therefore, it is important to comprehensively assess other common differentials to avoid the inappropriate interruption of effective anticancer therapy or unnecessary interventions in patients suspected IMH during ICIs therapy.

Identification of the above differential causes of liver injury during ICIs therapy requires a detailed medication history. It is noteworthy that chemotherapeutic drugs combined with ICIs, such as dacarbazine, carboplatin, and bevacizumab, which may also cause liver injury during cancer immunotherapy (Reck et al., 2013; Fashoyin-Aje et al., 2019; Finn et al., 2020b). Furthermore, dietary supplements, herbal, as well as alcohol can also induce a non-immune mediated hepatitis. Another cause of liver injury that deserves mention is liver metastasis as ICIs are usually for patients with

Etiology	Differential diagnosis	Related tests
Drugs other than ICIs	Concomitant anti-tumor medications; Complementary and herbal medications; acetaminophen toxicity	Medication history
Viral infection	a) Hepatic virus infection (HAV, HBV, HCV, HEV); b) Reactivation of HBV; c) CMV infection; d) EBV infection; e) HSV infection	a) anti-HAV IgM, HBsAg, anti-HBc IgG, anti-HBc IgM, HBV DNA, anti-HCV, HCV RNA, anti-HEV IgG, anti-HEV IgM, HEV RNA; b) HBV DNA; c) anti-CMV IgM, CMV DNA; d) anti-EBV IgM, EBV DNA; e) anti-HSV IgM, HSV DNA
Alcohol related	Alcoholic hepatitis	Alcohol intake history
Autoimmune disease	Autoimmune hepatitis	ANA, ASMA, anti-LKM-1, anti-LC-1, anti-SLA/LP, pANCA, serum IgG, IgM, IgA
Metabolic disease	Non-alcoholic fatty liver disease	Metabolic risk factor, imaging of hepatic steatosis
Tumor related	Hepatic metastasis or HCC progression	Hepatic imaging (ultrasonography, CT scan, MRI)
Biliary disease	Biliary obstruction; Gallstones; Cholecystitis; Cholangitis	Hepatobiliary imaging (ultrasonography, CT scan, MRI, MRCP)
Genetic disease	Wilson's disease	Blood ceruloplasmin, serum copper, slit lamp eye examination for Kayser-Fleischer rings, genetic testing
Systemic infection	Sepsis	Blood pressure, complete blood count, procalcitonin, blood or urine cultures
Musculoskeletal system	Muscle injury (mostly myositis); Rhabdomyolysis	Serum CK; CK-MB
Cardiovascular system	Myocarditis; Portal-vein/hepatic vein thrombosis; Ischemic or congestive hepatic injury	Imaging and clinical history (Blood pressure, pulse, electrocardiogram, echocardiogram)

TABLE 3 Differential diagnosis and recommended tests in immune-mediated hepatitis diagnosis.

ICIs, immune checkpoint inhibitors; HAV, hepatitis A virus; HBV, hepatitis B virus; HCV, hepatitis C virus; HEV, hepatitis E virus; CMV, cytomegalovirus; EBV, epstein barr virus; HSV, herpes simplex virus; ANA, anti-nuclear antibody; ASMA, anti-smooth muscle antibody; CK, creatine kinase; CK-MB, creatine kinase-MB; CT, computed tomography; MRI, magnetic resonance imaging; MRCP, magnetic resonance cholangiopancreatography; LKM-1, liver kidney microsomal type 1; LC-1, liver cytosol type 1; SLA, soluble liver antigen; LP, liver pancreas; pANCA, perinuclear anti-neutrophil cytoplasmic antibodies; HCC, hepatocellular carcinoma.

advanced malignancies. A cohort of 491 patients who received pembrolizumab reported 14.3% incidence of liver injury, however, more than half patients were found with liver metastasis, which suggests that liver metastasis may be the cause of the liver injury rather than ICIs (Tsung et al., 2019). Other chronic liver diseases such as hepatic viral infection should also be concerned. Additionally, some extra-hepatic causes of elevation of liver enzymes also need to be considered, such as myocarditis, myositis, and bone or other organ metastasis (Regev et al., 2014; Touat et al., 2018). A detailed differential diagnosis and related tests in IMH diagnosis are listed in Table 3.

# Pathologic diagnosis

Liver biopsy is commonly unnecessary for diagnosis as the feature that IMH is a diagnosis of exclusion and is often reflected on liver tests. At present, it is recommended that a liver biopsy may reserve for patients with more severe than grade 2 (Sangro et al., 2020). As liver biopsy is unnecessary in most patients, there are few histological appearance data during IMH caused by ICIs. Common histopathology findings from reported cases are mainly mononuclear inflammation, including periportal inflammation with or without interface hepatitis, diffuse panlobular inflammation with prominent perivenular infiltrate, confluent necrosis, and rarely cholestatic injury which appears a mononuclear infiltrate in portal tracts that are centered around bile ducts and bile ductular proliferation (Kleiner and Berman, 2012; Kim et al., 2013; Kawakami et al., 2017; Zhang et al., 2020). Immune cells in liver tissues of patients with IMH consist of predominantly CD8<sup>+</sup> T cells and eosinophils, less frequently CD4<sup>+</sup> T cells, B cells, and plasma cells (Johncilla et al., 2015).

Although liver biopsy is not necessary for routine diagnosis of IMH, some studies indicate that it may be helpful in patients with atypical presentation or unusual clinical course, as well as a differential diagnosis in patients with viral hepatitis or autoimmune hepatitis (Haanen et al., 2017). It has been reported that liver biopsy was able to differentiate the hepatitis C virus (HCV) or IMH in HCC patients with untreated HCV, as HCV appears to have lymphocytic infiltration. In contrast, IMH appears to involve a mixed inflammatory infiltrate comprising eosinophils, histiocytes, and lymphocytes (Hsu et al., 2020). Furthermore, IMH shares with several histopathological similarities idiopathic autoimmune hepatitis (iAIH), such as panlobular inflammation, necrosis, and lymphocytic infiltrate. However,

Grade	Common terminology criteria of adverse events version 5.0 (NCI, 2017)	Drug-induced liver injury network (Fontana et al., 2009)		
Grade 1	ALT>3.0 × ULN if baseline is normal; >1.5–3.0 × baseline if baseline was abnormal	Elevated serum ALT and/or ALP; TBil <2.5 mg/dl; INR <1.5; Wii without symptoms (fatigue, weakness, nausea, anorexia, right u		
	AST>3.0 × ULN if baseline is normal; >1.5–3.0 × baseline if baseline was abnormal	abdominal pain, jaundice, pruritus, rash, or weight loss)		
	ALP>2.5 $\times$ ULN if baseline is normal; >2.0–2.5 $\times$ baseline if baseline was abnormal			
	TBil>1.5 $\times$ ULN if baseline is normal; >1.0–1.5 $\times$ baseline if baseline was abnormal			
Grade 2	ALT>3.0–5.0 $\times$ ULN if baseline is normal; >3.0–5.0 $\times$ baseline if baseline was abnormal	Elevated serum ALT and/or ALP; TBil ≥2.5 mg/dl or INR ≥1.5 without Elevated TBil; Symptoms may be aggravated		
	AST>3.0–5.0 $\times$ ULN if baseline is normal; >3.0–5.0 $\times$ baseline if baseline was abnormal	-		
	ALP>2.5–5.0 × ULN if baseline is normal; >2.5–5.0 × baseline if baseline was abnormal			
	TBil>1.5–3.0 $\times$ ULN if baseline is normal; >1.5–3.0 $\times$ baseline if baseline was abnormal			
Grade 3	ALT>5.0-20.0 × ULN if baseline is normal; >5.0-20.0 × baseline if baseline was abnormal	Elevated serum ALT and/or ALP; TBil $\geq$ 5 mg/dl with or witho INR $\geq$ 1.5; Symptoms are further aggravated; Indication for hospitalization or prolonged hospitalization		
	AST>5.0–20.0 $\times$ ULN if baseline is normal; >5.0–20.0 $\times$ baseline if baseline was abnormal			
	ALP>5.0–20.0 $\times$ ULN if baseline is normal; >5.0–20.0 $\times$ baseline if baseline was abnormal			
	TBil>3.0–10.0 $\times$ ULN if baseline is normal; >3.0–10.0 $\times$ baseline if baseline was abnormal			
Grade 4	ALT>20.0 × ULN if baseline is normal; >20.0 × baseline if baseline was abnormal	Elevated serum ALT and/or ALP; TBil $\geq 10$ mg/dl or daily elevation $\geq 1.0$ mg/dl; INR $\geq 1.5$ with ascites, encephalopathy, or other		
	AST>20.0 × ULN if baseline is normal; >20.0 × baseline if baseline was abnormal	organ dysfunction		
	ALP>20.0 × ULN if baseline is normal; >20.0 × baseline if baseline was abnormal			
	TBil>10.0 × ULN if baseline is normal; >10.0 × baseline if baseline was abnormal			

TABLE 4 Grading assessment of immune-mediated hepatitis by common terminology criteria of adverse events and drug-induced liver injury network.

ALT, alanine aminotransferase; AST, aspartate aminotransferase; ALP, alkaline phosphatase; TBil, total bilirubin; INR, international normalized ratio; ULN, upper limit of normal.

there are also exist some significant differences between IMH and iAIH, which has been reported that there is an increased presence of CD8<sup>+</sup> T cells and fewer CD20<sup>+</sup> B cells and CD4<sup>+</sup> T cells in IMH compared to iAIH, and the panlobular inflammation is often confined in zone 3 in IMH (Kim et al., 2013; Zen and Yeh, 2018). Those findings may help differentiate IMH from iAIH.

The concern is that IMH caused by different ICIs has distinct histopathological patterns. Anti-CTLA-4 drugs are mainly characterized by specific patterns of granulomatous hepatitis, fibrin deposits, and central vein endothelialitis. However, histological findings in anti-PD-1/PD-L1 drugs are more heterogenous, of which biopsy mainly shows lobular hepatitis, periportal activity, and centrilobular necrosis (De Martin et al., 2018). Further study of the histopathological characteristics of different ICIs may be helpful in elucidating the underlying mechanisms of IMH and finally benefit the clinical practice.

#### Grading criterion

The criterion of IMH grading is crucial as the severity of IMH corresponds to the management. Currently, two grading criterions, CTCAE and Drug-induced liver injury network (DILIN), are clinically used to evaluate IMH (Table 4). Both grading systems consider the alteration of serum liver enzymes and bilirubin, while most oncology clinical trials prefer to use the

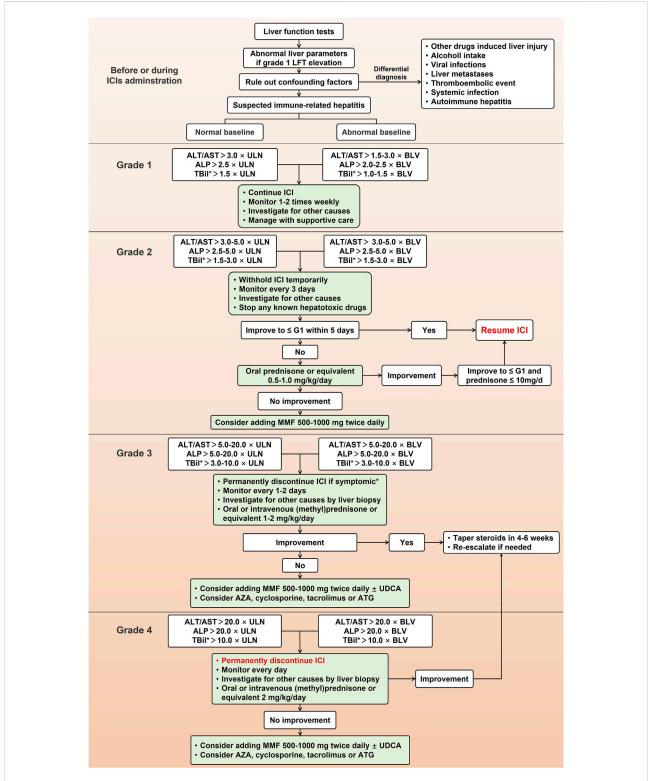

#### FIGURE 2

Management for immune-mediated hepatitis caused by immune checkpoint inhibitors. LFT, liver function test; ICI, immune checkpoint inhibitor; ALT, alanine aminotransferase; AST, aspartate aminotransferase; ALP, alkaline phosphatase; TBil, total bilirubin; ULN, upper limit of normal; BLV, baseline value; MMF, mycophenolate mofetil; UDCA, ursodeoxycholic acid; ATG, antithymocyte globulin; AZA, azathioprine.

CTCAE grading system to evaluate the irAEs caused by ICIs, which classifies the severity as 5 grades and grade 5 refers to fatal IMH. However, it should be noted that this grading system may sometimes be insufficient to reflect the clinical severity of IMH (Personeni et al., 2021). The CTCAE system may overestimate the severity of IMH compared to DILIN. For example, transaminases >20× ULN without coagulation derangement are considered a grade 4 adverse event, which corresponds to a life-threatening event, while a normal coagulation function may not be considered a severe liver injury clinically. Therefore, compared to CTCAE, the DILIN system seems more comprehensive as it considers the international normalized ratio, symptoms, and other organ failures (Fontana et al., 2009). However, neither criteria are formulated explicitly for IMH grading but rather for elevated liver function induced by any treatment. Furthermore, which criterion is more suitable for predicting the prognosis of IMH is also unknown and still needs further exploration.

## Management

Recently, American Society of Clinical Oncology (ASCO), European Society for Medical Oncology (ESMO), Society for Immunotherapy of Cancer (SITC), National Comprehensive Cancer Network (NCCN), and EASL have developed guidelines on irAEs, including IMH, to guide the management of irAEs (Haanen et al., 2017; Thompson et al., 2020; Brahmer et al., 2021; Schneider et al., 2021). Due to the lack of prospective clinical trials evaluating the effects of different treatment options, management guidelines of IMH are currently based on practice in case reports and expert consensus. Currently, most clinical practices follow the guidelines issued by ASCO in 2021, which includes the frequency of liver function tests, timing of hold and resume ICIs and corticosteroids administration. The detailed management based on current guidelines is shown in Figure 2.

Most guidelines recommend that before every ICIs administration, all patients should check liver parameters, especially for patients with a background in chronic viral hepatitis, which is recommended an antiviral therapy before the first time of ICIs therapy. To patients with asymptomatic elevations of liver tests and excluded other suspicious causes, IMH induced by ICIs should be considered. Unlike other DILI, it is not enough to discontinue the suspected culprit drugs in the management of IMH as IMH is usually induced by excessive response of the liver, so initiation of immune immunosuppressive therapy is equally necessary. Currently, all recommended management of IMH suggests using corticosteroids such as prednisone, methylprednisone, or equivalent (Miller et al., 2020). Furthermore, although CTCAE may be insufficient to reflect the clinical severity of IMH and a management algorithm based on DILIN and histopathology severity has been proposed (De Martin et al., 2018), management of IMH in most consensus and clinical trials varies with the severity of hepatitis based on CTCAE grading system. Although current guidelines of irAEs have minor differences in the management of IMH, they all follow a gradual treatment process, including continuing or ceasing ICIs, escalated first-line corticosteroids, further use of secondline mycophenolate mofetil (MMF), and the application of thirdline immunosuppressive treatment (Haanen et al., 2017; Thompson et al., 2020; Brahmer et al., 2021; Schneider et al., 2021).

## Corticosteroids

Although guidelines recommend using a dosage of prednisone from 0.5 to 1 mg/kg/day for grade 2 IMH and initiating methylprednisone 1-2 mg/kg/day in more severe IMH, the timing for corticosteroid administration is still controversial. It has been shown that nearly half of patients with grade 3 or 4 IMH who discontinue ICIs can improve spontaneously without a corticosteroid treatment (Gauci et al., 2018). Another case series also reported that six patients with grade 2 or higher IMH who received no corticosteroid treatment or no escalated dose of steroid showed a sooner resolution of liver injury compared to four patients who received corticosteroids (median time: 4.7 weeks vs. 8.6 weeks) (Gauci et al., 2018), which provide a possible to avoid corticosteroids as an increased risk of severe infections are found in patients received corticosteroids during ICIs therapy (Del Castillo et al., 2016). A recent study demonstrated similar outcomes and reduced risk of corticosteroids-mediated complications of grade 3 or 4 IMH patients who received 1 mg/kg/day methylprednisolone compared to those who received high-dose steroid, which further provides support for the use of lower doses of steroids without compromising the improvement of liver function and a reduced risk of steroid-related complications (Li et al., 2022; Pan and Razumilava, 2022). In addition, budesonide, another corticosteroid used in autoimmune hepatitis, has also been reported to be effective in the treatment of grade 3 IMH and restarting ICI, which has been considered for the treatment of IMH as its metabolism feature and the lower side effects (Ziemer et al., 2017). However, the timing and indication of corticosteroid use need to be clarified further. At present, it is essential to consider an individualized treatment for IMH, and further studies are needed to evaluate the new management strategy for IMH.

### Refractory IMH to steroid

Currently, most society guidelines recommend corticosteroids as a first-line treatment for IMH. However, some cases of refractoriness on steroids were reported to not

Additional treatments	Time for recovery of liver parameters	Ref
MMF 1 g/day for 1 week plus ATG 1.5 mg/kg/day for 2 consecutive days	1 month from the start of the ATG	Chmiel et al. (2011)
MMF 500 mg twice-daily plus intravenous ATG 1.5 mg/kg/day for 2 consecutive days	After 49 days	Motomura et al. (2020)
MMF 1 g/day plus two intravenous doses of ATG of 100 and 50 mg for 2 consecutive days	After 162 days	McGuire et al. (2018)
MMF 1 g twice daily for 2 weeks plus ATG for 2 dosages	After 2 eeks	Ahmed et al. (2015)
ATG 100 mg/day	After 5 days	Spankuch et al. (2017)
MMF 500 mg plus tacrolimus 500 mg twice daily	After 186 days	McIlwaine et al. (2022)
MMF 1 g twice daily plus tacrolimus 5 mg/kg/day	N/A	Cheung et al. (2019)
MMF 1 g plus tacrolimus 1.5 mg/kg twice daily	After 9 weeks	Ziogas et al. (2020)
Cyclosporine 100 mg twice daily	After 40 days	Huffman et al. (2018)
Oral AZA with 100 mg/day	After 1 month	Iwamoto et al. (2017)
UDCA 600 mg/day plus bezafibrate 400 mg/day	After 35 days	Onishi et al. (2020)
Oral MMF 2 g/day plus UDCA	After 56 days	Doherty et al. (2017)
MMF 1.5 g/day plus plasma exchange (1,500 ml of 5% albumin plus 4 units of plasma, every other day)	After 2 weeks	Riveiro-Barciela et al. (2019)

TABLE 5 Additional treatments for steroids-refractory immune-mediated hepatitis from case reports.

MMF, mycophenolate mofetil; ATG, anti-thymocyte globulin; AZA, azathioprine; UDCA, ursodeoxycholic acid.

respond to steroids or failure to normalize liver function. It was recommended that if there is no response with intravenous methylprednisolone, second-line treatment of 500-1000 mg of MMF twice daily can be considered. In addition to MMF, ASCO also proposed that azathioprine (AZA) can be used as the second-line agent for steroidrefractory IMH after ruling out the infectious causes (Schneider et al., 2021), and test for thiopurine methyltransferase deficiency is required to avoid lifethreatening bone marrow suppression (Ziogas et al., 2020). Although some cases reported the successful use of AZA in patients (Iwamoto et al., 2017; Huffman et al., 2018), it should be noted that the immunosuppressive effect of AZA was exerted later than that of MMF. In addition, AZA metabolites may also cause hepatotoxicity. Therefore, using AZA as a second-line treatment for IMH should be cautious.

Although MMF has been successfully used in many patients with refractory IMH to steroids, some cases still show no response after steroid and MMF treatment (McGuire et al., 2018; Motomura et al., 2020; McIlwaine et al., 2022). Therefore, given the mechanisms underlying IMH, ESMO and EASL have proposed third-line immunosuppressive agents targeting T cells, including the calcineurin inhibitors tacrolimus and cyclosporine, as well as anti-thymoglobulin (Haanen et al., 2017; European Association for the Study of the Liver, 2019). The successful use of these agents has been reported in several cases (Huffman et al., 2018; Motomura et al., 2020; McIlwaine et al., 2022). Some other treatments have also been reported to be used in both steroids and MMF refractory IMH, such as tocilizumab (Stroud et al., 2019) and plasma exchange (Riveiro-Barciela et al., 2019). Furthermore, one study suggested that treatment with ursodeoxycholic acid (UDCA) and bezafibrate should be considered in steroidrefractory IMH cholestatic injury, which may reduce the immune response via the proliferator-activated receptor-anuclear factor-kB signal pathway (Onishi et al., 2020). Some case reports showed that anti-TNF inhibitor infliximab improved hepatitis in patients with steroid-refractory IMH (Cheung et al., 2019; Corrigan et al., 2019). However, considering the potential hepatotoxicity, all guidelines do not recommend its use in IMH. A detailed additional treatment for steroid-refractory IMH in case reports showed in Table 5.

## Withhold and resume ICIs

Another controversial point in the treatment of IMH is whether to permanently cease or resume ICIs in patients with grade 3 or 4 IMH. As current guidelines recommend, ICIs should be permanently ceased in patients with more severe IMH (grade 3 or 4). However, according to a systemic review, grade 3 or 4 IMH should be considered to resume ICIs therapy or switch CTLA-4 inhibitors to PD-1/L1 inhibitors when hepatitis severity improves to grade 2 (Peeraphatdit et al., 2020). Furthermore, another study reported that four patients with grade 3 or 4 IMH were successfully given further immunotherapy after improved liver function, which provides the possibility of resuming ICIs in patients with more severe IMH (Cheung et al., 2019). However, a prospective multicenter study reported that retreatment with ICIs in patients with previous grade 3 or 4 IMH led to 8 of 23 recurrences (Riveiro-Barciela et al., 2022). Moreover, the administration of budesonide during resuming ICIs was considered another promising treatment in patients with severe IMH (Ziemer et al., 2017). In summary, some arguments still exist in the management of IMH. With the understanding of IMH evolved over the years, individualized management should be considered, and the underlying mechanisms of IMH should be further explored to set out a more appropriate management guideline.

# Prognosis

Most patients with IMH can recover spontaneously or after corticosteroid administration. For the recovery time, it has been reported that IMH usually resolves in 5-9 weeks (Gauci et al., 2018). However, extended time of ALT levels returned to normal have also been reported in several cases, especially in steroids refractory IMH (Matsubara et al., 2018; McGuire et al., 2018; McIlwaine et al., 2022), which may due to a more severe IMH in these cases. Considering this, a timely diagnosis and management of IMH are critical for prognosis. Nonetheless, there are few studies to validate the recovery time of IMH with different severity and treatments, which may be a direction for selecting treatment and prognosis prediction of patients with IMH in the future. Furthermore, for the mortality of IMH, a retrospective multicenter review showed that the incidence of fatal IMH was 0.01% (5/3345) of all patients treated with ICIs. However, IMH accounted for a high proportion of fatal cases (23.8%, 5/21) (Wang et al., 2018). Moreover, other studies also reported a high mortality rate for IMH (Vozy et al., 2019). These results suggest that attention should be paid to IMH, especially fatal cases, and with the development of diagnosis and management of IMH, the mortality of IMH should be reevaluated.

As to the oncology outcomes, fewer studies have focused on the clinical outcomes of IMH compared with other irAEs. Despite this, a study showed an excellent outcome and overall survival in patients with IMH (Patrinely et al., 2021), which is consistent with the results from studies in extra-hepatic irAEs (Abu-Sbeih et al., 2018; Das and Johnson, 2019; Quach et al., 2019). Although another study indicated that patients with previous IMH showed a lower tumor response and poorer survival outcomes, these results may be due to liver metastases and the administration of other treatments for advanced cancer rather than ICIs (Tsung et al., 2019). A retrospective study reported that IMH was not associated with anti-tumor efficacy and overall survival in patients treated with ICIs (Yamamoto et al., 2021). Moreover, studies have shown no difference in survival outcomes between IMH patients with and without steroid treatment (Gauci et al., 2021). Therefore, given that the oncology outcome of IMH is controversial, more extensive prospective studies are needed to evaluate the prognostic impact of IMH.

# Future prospectives

With the success of ICIs in several types of cancer, more and more patients are being treated with ICIs. However, ICIs therapy also causes a variety of irAEs. Due to the immunological characteristics of the liver, ICIs also cause liver-related adverse events, usually termed "immunemediated hepatitis". Although IMH is not common compared with other irAEs, with the expanded indications of ICIs therapy, an increasing number of cases diagnosed with IMH are reported. IMH has become increasingly concerned about its potential influence on anti-tumor therapy and lethality. However, the diagnosis and management for IMH are based on found in retrospective case series experience, so there is an urgent need for some randomized clinical trials to clarify the current debate in the IMH, such as further exploring the molecular mechanisms and identifying the prediction markers of IMH as well as evaluate the role of liver biopsy in IMH causality and grading assessment. In addition, we need prospective studies investigating steroid and non-steroid based management of IMH to determine the ideal treatment regimen and better delineate the threshold for appropriate treatment rechallenge after initial management.

# Author contributions

ZL writes the original draft; YZ and HX review and edit the manuscript; ZZ is the instructors of this article.

# Funding

This study was supported by grants from the 302 Hospital Foundation (No. YNKTZ2018001), National Natural Science Foundation of China (No. 81670527).

# Conflict of interest

The authors declare that the research was conducted in the absence of any commercial or financial relationships that could be construed as a potential conflict of interest.

# Publisher's note

All claims expressed in this article are solely those of the authors and do not necessarily represent those of their affiliated

## References

Aamdal, E., Jacobsen, K. D., Straume, O., Kersten, C., Herlofsen, O., Karlsen, J., et al. (2022). Ipilimumab in a real-world population: A prospective phase IV trial with long-term follow-up. *Int. J. Cancer* 150, 100–111. doi:10.1002/ijc.33768

Abdel-Wahab, N., Shah, M., Lopez-Olivo, M. A., and Suarez-Almazor, M. E. (2018). Use of immune checkpoint inhibitors in the treatment of patients with cancer and preexisting autoimmune disease: A systematic review. *Ann. Intern Med.* 168, 121–130. doi:10.7326/M17-2073

Abu-Sbeih, H., Tang, T., Ali, F. S., Johnson, D. H., Qiao, W., Diab, A., et al. (2018). The impact of immune checkpoint inhibitor-related adverse events and their immunosuppressive treatment on patients' outcomes. *J. Immunother. Precis. Oncol.* 1, 7–18. doi:10.4103/jipo\_Jipo\_12\_18

Ahmed, T., Pandey, R., Shah, B., and Black, J. (2015). Resolution of ipilimumab induced severe hepatotoxicity with triple immunosuppressants therapy. *BMJ Case Rep.* 2015, bcr2014208102. doi:10.1136/bcr-2014-208102

Ascierto, P. A., Del Vecchio, M., Robert, C., Mackiewicz, A., Chiarion-Sileni, V., Arance, A., et al. (2017). Ipilimumab 10 mg/kg versus ipilimumab 3 mg/kg in patients with unresectable or metastatic melanoma: A randomised, double-blind, multicentre, phase 3 trial. *Lancet Oncol.* 18, 611–622. doi:10.1016/S1470-2045(17) 30231-0

Bagchi, S., Yuan, R., and Engleman, E. G. (2021). Immune checkpoint inhibitors for the treatment of cancer: Clinical impact and mechanisms of response and resistance. *Annu. Rev. Pathol.* 16, 223–249. doi:10.1146/annurev-pathol-042020-042741

Bellmunt, J., Hussain, M., Gschwend, J. E., Albers, P., Oudard, S., Castellano, D., et al. (2021). Adjuvant atezolizumab versus observation in muscle-invasive urothelial carcinoma (IMvigor010): A multicentre, open-label, randomised, phase 3 trial. *Lancet Oncol.* 22, 525–537. doi:10.1016/s1470-2045(21)00004-8

Boyer, M., Sendur, M. a. N., Rodriguez-Abreu, D., Park, K., Lee, D. H., Cicin, I., et al. (2021). Pembrolizumab plus ipilimumab or placebo for metastatic non-small-cell lung cancer with PD-L1 tumor proportion score  $\geq$  50%: Randomized, double-blind phase III KEYNOTE-598 study. *J. Clin. Oncol.* 39, 2327–2338. doi:10.1200/JCO.20.03579

Brahmer, J. R., Abu-Sbeih, H., Ascierto, P. A., Brufsky, J., Cappelli, L. C., Cortazar, F. B., et al. (2021). Society for Immunotherapy of Cancer (SITC) clinical practice guideline on immune checkpoint inhibitor-related adverse events. *J. Immunother. Cancer* 9, e002435. doi:10.1136/jitc-2021-002435

Buchbinder, E. I., and Desai, A. (2016). CTLA-4 and PD-1 pathways: Similarities, differences, and implications of their inhibition. *Am. J. Clin. Oncol.* 39, 98–106. doi:10.1097/COC.00000000000239

Cancer Institute N (2017). Common terminology criteria for adverse events version 5.0. [National Institutes of Health Web site]. Available at: https://ctep.cancer.gov/ protocolDevelopment/electronic\_applications/docs/CTCAE\_v5\_Quick\_ Reference\_8.5x11.pdf.

Cheung, V., Gupta, T., Payne, M., Middleton, M. R., Collier, J. D., Simmons, A., et al. (2019). Immunotherapy-related hepatitis: Real-world experience from a tertiary centre. *Frontline Gastroenterol.* 10, 364–371. doi:10.1136/flgastro-2018-101146

Chmiel, K. D., Suan, D., Liddle, C., Nankivell, B., Ibrahim, R., Bautista, C., et al. (2011). Resolution of severe ipilimumab-induced hepatitis after antithymocyte globulin therapy. *J. Clin. Oncol.* 29, e237–e240. doi:10.1200/JCO.2010.32.2206

Cho, B. C., Abreu, D. R., Hussein, M., Cobo, M., Patel, A. J., Secen, N., et al. (2022). Tiragolumab plus atezolizumab versus placebo plus atezolizumab as a firstline treatment for PD-L1-selected non-small-cell lung cancer (CITYSCAPE): Primary and follow-up analyses of a randomised, double-blind, phase 2 study. *Lancet Oncol.* 23, 781–792. doi:10.1016/s1470-2045(22)00226-1

Cho, Y. A., Han, J. M., Kang, S. Y., Kim, D. C., Youn, Y. J., Choi, K. H., et al. (2021). Analysis of risk factors for hepatotoxicity induced by immune checkpoint inhibitors. *J. Immunother.* 44, 16–21. doi:10.1097/CJI.00000000000347

Choueiri, T. K., Larkin, J., Oya, M., Thistlethwaite, F., Martignoni, M., Nathan, P., et al. (2018). Preliminary results for avelumab plus axitinib as first-line therapy in patients with advanced clear-cell renal-cell carcinoma (JAVELIN renal 100): An

organizations, or those of the publisher, the editors and the reviewers. Any product that may be evaluated in this article, or claim that may be made by its manufacturer, is not guaranteed or endorsed by the publisher.

open-label, dose-finding and dose-expansion, phase 1b trial. Lancet Oncol. 19, 451-460. doi:10.1016/s1470-2045(18)30107-4

Chowell, D., Morris, L. G. T., Grigg, C. M., Weber, J. K., Samstein, R. M., Makarov, V., et al. (2018). Patient HLA class I genotype influences cancer response to checkpoint blockade immunotherapy. *Science* 359, 582–587. doi:10.1126/science. aao4572

Corrigan, M., Haydon, G., Thompson, F., Rajoriya, N., Peplow, C. L., Hubscher, S. G., et al. (2019). Infliximab for the treatment of refractory immune-related hepatitis secondary to checkpoint inhibitors: A case report. *JHEP Rep.* 1, 66–69. doi:10.1016/j.jhepr.2019.02.001

Crispe, I. N. (2014). Immune tolerance in liver disease. *Hepatology* 60, 2109–2117. doi:10.1002/hep.27254

Danan, G., and Teschke, R. (2015). RUCAM in drug and herb induced liver injury: The update. Int. J. Mol. Sci. 17, 14. doi:10.3390/ijms17010014

Das, R., Verma, R., Sznol, M., Boddupalli, C. S., Gettinger, S. N., Kluger, H., et al. (2015). Combination therapy with anti-CTLA-4 and anti-PD-1 leads to distinct immunologic changes *in vivo. J. Immunol.* 194, 950–959. doi:10.4049/jimmunol. 1401686

Das, S., and Johnson, D. B. (2019). Immune-related adverse events and antitumor efficacy of immune checkpoint inhibitors. *J. Immunother. Cancer* 7, 306. doi:10.1186/s40425-019-0805-8

De Martin, E., Michot, J. M., Papouin, B., Champiat, S., Mateus, C., Lambotte, O., et al. (2018). Characterization of liver injury induced by cancer immunotherapy using immune checkpoint inhibitors. *J. Hepatol.* 68, 1181–1190. doi:10.1016/j.jhep. 2018.01.033

Del Castillo, M., Romero, F. A., Arguello, E., Kyi, C., Postow, M. A., and Redelman-Sidi, G. (2016). The spectrum of serious infections among patients receiving immune checkpoint blockade for the treatment of melanoma. *Clin. Infect.* Dis. 63, 1490–1493. doi:10.1093/cid/ciw539

Doherty, G. J., Duckworth, A. M., Davies, S. E., Mells, G. F., Brais, R., Harden, S. V., et al. (2017). Severe steroid-resistant anti-PD1 T-cell checkpoint inhibitorinduced hepatotoxicity driven by biliary injury. *ESMO Open 2*, e000268. doi:10. 1136/esmoopen-2017-000268

Eggermont, A. M. M., Blank, C. U., Mandala, M., Long, G. V., Atkinson, V., Dalle, S., et al. (2018). Adjuvant pembrolizumab versus placebo in resected stage III melanoma. *N. Engl. J. Med.* 378, 1789–1801. doi:10.1056/NEJMoa1802357

El-Khoueiry, A. B., Sangro, B., Yau, T., Crocenzi, T. S., Kudo, M., Hsu, C., et al. (2017). Nivolumab in patients with advanced hepatocellular carcinoma (CheckMate 040): An open-label, non-comparative, phase 1/2 dose escalation and expansion trial. *Lancet* 389, 2492–2502. doi:10.1016/S0140-6736(17)31046-2

Esfahani, K., Meti, N., Miller, W. H., Jr., and Hudson, M. (2019). Adverse events associated with immune checkpoint inhibitor treatment for cancer. *CMAJ* 191, E40–E46. doi:10.1503/cmaj.180870

European Association for the Study of the Liver (2019). EASL clinical practice guidelines: Drug-induced liver injury. *J. Hepatol.* 70, 1222–1261. doi:10.1016/j.jhep. 2019.02.014

Faletti, L., Peintner, L., Neumann, S., Sandler, S., Grabinger, T., Mac Nelly, S., et al. (2018). TNF $\alpha$  sensitizes hepatocytes to FasL-induced apoptosis by NF $\kappa$ B-mediated Fas upregulation. *Cell Death Dis.* 9, 909. doi:10.1038/s41419-018-0935-9

Fashoyin-Aje, L., Donoghue, M., Chen, H., He, K., Veeraraghavan, J., Goldberg, K. B., et al. (2019). FDA approval summary: Pembrolizumab for recurrent locally advanced or metastatic gastric or gastroesophageal junction adenocarcinoma expressing PD-L1. *Oncologist* 24, 103–109. doi:10.1634/theoncologist.2018-0221

Finn, R. S., Qin, S., Ikeda, M., Galle, P. R., Ducreux, M., Kim, T. Y., et al. (2020a). Atezolizumab plus bevacizumab in unresectable hepatocellular carcinoma. *N. Engl. J. Med.* 382, 1894–1905. doi:10.1056/NEJMoa1915745

Finn, R. S., Ryoo, B. Y., Merle, P., Kudo, M., Bouattour, M., Lim, H. Y., et al. (2020b). Pembrolizumab as second-line therapy in patients with advanced hepatocellular carcinoma in KEYNOTE-240: A randomized, double-blind, phase III trial. *J. Clin. Oncol.* 38, 193–202. doi:10.1200/JCO.19.01307

Fontana, R. J., Watkins, P. B., Bonkovsky, H. L., Chalasani, N., Davern, T., Serrano, J., et al. (2009). Drug-induced liver injury network (DILIN) prospective study: Rationale, design and conduct. *Drug Saf.* 32, 55–68. doi:10.2165/00002018-200932010-00005

Fu, J., Li, W. Z., Mcgrath, N. A., Lai, C. W., Brar, G., Xiang, Y. Q., et al. (2021). Immune checkpoint inhibitor associated hepatotoxicity in primary liver cancer versus other cancers: A systematic review and meta-analysis. *Front. Oncol.* 11, 650292. doi:10.3389/fonc.2021.650292

Gauci, M. L., Baroudjian, B., Bederede, U., Zeboulon, C., Delyon, J., Allayous, C., et al. (2021). Severe immune-related hepatitis induced by immune checkpoint inhibitors: Clinical features and management proposal. *Clin. Res. Hepatol. Gastroenterol.* 45, 101491. doi:10.1016/j.clinre.2020.06.016

Gauci, M. L., Baroudjian, B., Zeboulon, C., Pages, C., Pote, N., Roux, O., et al. (2018). Immune-related hepatitis with immunotherapy: Are corticosteroids always needed? *J. Hepatol.* 69, 548–550. doi:10.1016/j.jhep.2018.03.034

Gudd, C. L. C., Au, L., Triantafyllou, E., Shum, B., Liu, T., Nathwani, R., et al. (2021). Activation and transcriptional profile of monocytes and CD8(+) T cells are altered in checkpoint inhibitor-related hepatitis. *J. Hepatol.* 75, 177–189. doi:10. 1016/j.jhep.2021.02.008

Gudd, C. L. C., and Possamai, L. A. (2022). The role of myeloid cells in hepatotoxicity related to cancer immunotherapy. *Cancers (Basel)* 14, 1913. doi:10.3390/cancers14081913

Haanen, J., Carbonnel, F., Robert, C., Kerr, K. M., Peters, S., Larkin, J., et al. (2017). Management of toxicities from immunotherapy: ESMO clinical practice guidelines for diagnosis, treatment and follow-up. *Ann. Oncol.* 28, iv119–iv142. doi:10.1093/annonc/mdx225

Hodi, F. S., Chiarion-Sileni, V., Gonzalez, R., Grob, J-J., Rutkowski, P., Cowey, C. L., et al. (2018). Nivolumab plus ipilimumab or nivolumab alone versus ipilimumab alone in advanced melanoma (CheckMate 067): 4-year outcomes of a multicentre, randomised, phase 3 trial. *Lancet Oncol.* 19, 1480–1492. doi:10.1016/s1470-2045(18)30700-9

Hodi, F. S., O'day, S. J., Mcdermott, D. F., Weber, R. W., Sosman, J. A., Haanen, J. B., et al. (2010). Improved survival with ipilimumab in patients with metastatic melanoma. *N. Engl. J. Med.* 363, 711–723. doi:10.1056/NEJMoa1003466

Hoofnagle, J. H., and Bjornsson, E. S. (2019). Drug-induced liver injury - types and phenotypes. N. Engl. J. Med. 381, 264–273. doi:10.1056/NEJMra1816149

Horras, C. J., Lamb, C. L., and Mitchell, K. A. (2011). Regulation of hepatocyte fate by interferon-γ. *Cytokine Growth Factor Rev.* 22, 35–43. doi:10.1016/j.cytogfr. 2011.01.001

Hsu, C., Marshall, J. L., and He, A. R. (2020). Workup and management of immune-mediated hepatobiliary pancreatic toxicities that develop during immune checkpoint inhibitor treatment. *Oncologist* 25, 105–111. doi:10.1634/theoncologist. 2018-0162

Huffman, B. M., Kottschade, L. A., Kamath, P. S., and Markovic, S. N. (2018). Hepatotoxicity after immune checkpoint inhibitor therapy in melanoma: Natural progression and management. *Am. J. Clin. Oncol.* 41, 760–765. doi:10.1097/COC. 00000000000374

Imoto, K., Kohjima, M., Hioki, T., Kurashige, T., Kurokawa, M., Tashiro, S., et al. (2019). Clinical features of liver injury induced by immune checkpoint inhibitors in Japanese patients. *Can. J. Gastroenterol. Hepatol.* 2019, 6391712. doi:10.1155/2019/6391712

Iwamoto, K., Ishitsuka, Y., Tanaka, R., Sekine, I., and Fujimoto, M. (2017). Azathioprine combination therapy for steroid-refractory hepatic immune systemrelated adverse events. *Eur. J. Dermatol* 27, 301–303. doi:10.1684/ejd.2017.2973

John, B., and Crispe, I. N. (2004). Passive and active mechanisms trap activated CD8+ T cells in the liver. *J. Immunol.* 172, 5222–5229. doi:10.4049/jimmunol.172.9. 5222

Johncilla, M., Misdraji, J., Pratt, D. S., Agoston, A. T., Lauwers, G. Y., Srivastava, A., et al. (2015). Ipilimumab-associated hepatitis: Clinicopathologic characterization in a series of 11 cases. *Am. J. Surg. Pathol.* 39, 1075–1084. doi:10.1097/PAS.00000000000453

Johnson, D. B., Sullivan, R. J., Ott, P. A., Carlino, M. S., Khushalani, N. I., Ye, F., et al. (2016). Ipilimumab therapy in patients with advanced melanoma and preexisting autoimmune disorders. *JAMA Oncol.* 2, 234–240. doi:10.1001/jamaoncol.2015.4368

Kawakami, H., Tanizaki, J., Tanaka, K., Haratani, K., Hayashi, H., Takeda, M., et al. (2017). Imaging and clinicopathological features of nivolumab-related cholangitis in patients with non-small cell lung cancer. *Invest New Drugs* 35, 529–536. doi:10.1007/s10637-017-0453-0

Kim, K. W., Ramaiya, N. H., Krajewski, K. M., Jagannathan, J. P., Tirumani, S. H., Srivastava, A., et al. (2013). Ipilimumab associated hepatitis: Imaging and clinicopathologic findings. *Invest New Drugs* 31, 1071–1077. doi:10.1007/s10637-013-9939-6 Kitagataya, T., Suda, G., Nagashima, K., Katsurada, T., Yamamoto, K., Kimura, M., et al. (2020). Prevalence, clinical course, and predictive factors of immune checkpoint inhibitor monotherapy-associated hepatitis in Japan. *J. Gastroenterol. Hepatol.* 35, 1782–1788. doi:10.1111/jgh.15041

Kleiner, D. E., and Berman, D. (2012). Pathologic changes in ipilimumab-related hepatitis in patients with metastatic melanoma. *Dig. Dis. Sci.* 57, 2233–2240. doi:10. 1007/s10620-012-2140-5

Kotanides, H., Li, Y., Malabunga, M., Carpenito, C., Eastman, S. W., Shen, Y., et al. (2020). Bispecific targeting of PD-1 and PD-L1 enhances T-cell activation and antitumor immunity. *Cancer Immunol. Res.* 8, 1300–1310. doi:10.1158/2326-6066. CIR-20-0304

Kroner, P. T., Mody, K., and Farraye, F. A. (2019). Immune checkpoint inhibitorrelated luminal GI adverse events. *Gastrointest. Endosc.* 90, 881–892. doi:10.1016/j. gie.2019.09.009

Li, M., Wong, D., Vogel, A. S., Sack, J. S., Rahma, O. E., Hodi, F. S., et al. (2022). Effect of corticosteroid dosing on outcomes in high-grade immune checkpoint inhibitor hepatitis. *Hepatology* 75, 531–540. doi:10.1002/hep.32215

Long, G. V., Atkinson, V., Cebon, J. S., Jameson, M. B., Fitzharris, B. M., Mcneil, C. M., et al. (2017). Standard-dose pembrolizumab in combination with reduceddose ipilimumab for patients with advanced melanoma (KEYNOTE-029): An open-label, phase 1b trial. *Lancet Oncol.* 18, 1202–1210. doi:10.1016/s1470-2045(17)30428-x

Makarova-Rusher, O. V., Medina-Echeverz, J., Duffy, A. G., and Greten, T. F. (2015). The yin and yang of evasion and immune activation in HCC. *J. Hepatol.* 62, 1420–1429. doi:10.1016/j.jhep.2015.02.038

Matsubara, T., Nishida, T., Higaki, Y., Tomita, R., Shimakoshi, H., Shimoda, A., et al. (2018). Nivolumab induces sustained liver injury in a patient with malignant melanoma. *Intern Med.* 57, 1789–1792. doi:10.2169/internalmedicine.9851-17

Mcguire, H. M., Shklovskaya, E., Edwards, J., Trevillian, P. R., Mccaughan, G. W., Bertolino, P., et al. (2018). Anti-PD-1-induced high-grade hepatitis associated with corticosteroid-resistant T cells: A case report. *Cancer Immunol. Immunother*. 67, 563–573. doi:10.1007/s00262-017-2107-7

Mcilwaine, S., Cullen, A., Stratton, L., Oladipo, B., Cash, J., Carser, J., et al. (2022). The use of tacrolimus in the management of checkpoint inhibitor immunotherapyinduced hepatitis. *J. R. Coll. Physicians Edinb.* 52, 20–23. doi:10.1177/ 14782715221088911

Mehal, W. Z., Juedes, A. E., and Crispe, I. N. (1999). Selective retention of activated CD8+ T cells by the normal liver. *J. Immunol.* 163, 3202–3210. doi:10. 4049/jimmunol.163.6.3202

Michot, J. M., Bigenwald, C., Champiat, S., Collins, M., Carbonnel, F., Postel-Vinay, S., et al. (2016). Immune-related adverse events with immune checkpoint blockade: A comprehensive review. *Eur. J. Cancer* 54, 139–148. doi:10.1016/j.ejca. 2015.11.016

Migden, M. R., Khushalani, N. I., Chang, A. L. S., Lewis, K. D., Schmults, C. D., Hernandez-Aya, L., et al. (2020). Cemiplimab in locally advanced cutaneous squamous cell carcinoma: Results from an open-label, phase 2, single-arm trial. *Lancet Oncol.* 21, 294–305. doi:10.1016/s1470-2045(19)30728-4

Miller, E. D., Abu-Sbeih, H., Styskel, B., Nogueras Gonzalez, G. M., Blechacz, B., Naing, A., et al. (2020). Clinical characteristics and adverse impact of hepatotoxicity due to immune checkpoint inhibitors. *Am. J. Gastroenterol.* 115, 251–261. doi:10. 14309/ajg.00000000000398

Mizuno, K., Ito, T., Ishigami, M., Ishizu, Y., Kuzuya, T., Honda, T., et al. (2020). Real world data of liver injury induced by immune checkpoint inhibitors in Japanese patients with advanced malignancies. *J. Gastroenterol.* 55, 653–661. doi:10.1007/s00535-020-01677-9

Motomura, D., Baetz, T., Grin, A., and Flemming, J. A. (2020). Severe refractory checkpoint inhibitor-related hepatitis reversed with anti-thymocyte globulin and n-acetylcysteine. *Hepatology* 72, 2235–2238. doi:10.1002/hep.31396

Murray, D. A., and Crispe, I. N. (2004). TNF-A controls intrahepatic T cell apoptosis and peripheral T cell numbers. *J. Immunol.* 173, 2402–2409. doi:10.4049/jimmunol.173.4.2402

Nishijima, T. F., Muss, H. B., Shachar, S. S., and Moschos, S. J. (2016). Comparison of efficacy of immune checkpoint inhibitors (ICIs) between younger and older patients: A systematic review and meta-analysis. *Cancer Treat. Rev.* 45, 30–37. doi:10.1016/j.ctrv.2016.02.006

Onishi, S., Tajika, M., Bando, H., Matsubara, Y., Hosoda, W., Muro, K., et al. (2020). Ursodeoxycholic acid and bezafibrate were useful for steroid-refractory, immune-related hepatitis: A case report. *J. Med. Case Rep.* 14, 230. doi:10.1186/s13256-020-02541-3

Pan, J. J., and Razumilava, N. (2022). Corticosteroids for high-grade immune checkpoint inhibitor-mediated hepatitis: Is less more? *Hepatology* 75, 508–510. doi:10.1002/hep.32330

Patrinely, J. R., Jr., Mcguigan, B., Chandra, S., Fenton, S. E., Chowdhary, A., Kennedy, L. B., et al. (2021). A multicenter characterization of hepatitis associated with immune checkpoint inhibitors. *Oncoimmunology* 10, 1875639. doi:10.1080/2162402X.2021.1875639

Paz-Ares, L. G., Ramalingam, S. S., Ciuleanu, T. E., Lee, J. S., Urban, L., Caro, R. B., et al. (2022). First-line nivolumab plus ipilimumab in advanced NSCLC: 4-Year outcomes from the randomized, open-label, phase 3 CheckMate 227 Part 1 trial. *J. Thorac. Oncol.* 17, 289–308. doi:10.1016/j.jtho.2021.09.010

Peeraphatdit, T. B., Wang, J., Odenwald, M. A., Hu, S., Hart, J., and Charlton, M. R. (2020). Hepatotoxicity from immune checkpoint inhibitors: A systematic review and management recommendation. *Hepatology* 72, 315–329. doi:10.1002/hep. 31227

Personeni, N., Pressiani, T., D'alessio, A., Prete, M. G., Bozzarelli, S., Terracciano, L., et al. (2021). Hepatotoxicity in patients with hepatocellular carcinoma on treatment with immune checkpoint inhibitors. *Cancers (Basel)* 13, 5665. doi:10. 3390/cancers13225665

Powles, T., Van Der Heijden, M. S., Castellano, D., Galsky, M. D., Loriot, Y., Petrylak, D. P., et al. (2020). Durvalumab alone and durvalumab plus tremelimumab versus chemotherapy in previously untreated patients with unresectable, locally advanced or metastatic urothelial carcinoma (DANUBE): A randomised, open-label, multicentre, phase 3 trial. *Lancet Oncol.* 21, 1574–1588. doi:10.1016/s1470-2045(20)30541-6

Qin, S., Xu, L., Yi, M., Yu, S., Wu, K., and Luo, S. (2019). Novel immune checkpoint targets: Moving beyond PD-1 and CTLA-4. *Mol. Cancer* 18, 155. doi:10. 1186/s12943-019-1091-2

Quach, H. T., Dewan, A. K., Davis, E. J., Ancell, K. K., Fan, R., Ye, F., et al. (2019). Association of anti-programmed cell death 1 cutaneous toxic effects with outcomes in patients with advanced melanoma. *JAMA Oncol.* 5, 906–908. doi:10.1001/ jamaoncol.2019.0046

Reck, M., Bondarenko, I., Luft, A., Serwatowski, P., Barlesi, F., Chacko, R., et al. (2013). Ipilimumab in combination with paclitaxel and carboplatin as first-line therapy in extensive-disease-small-cell lung cancer: Results from a randomized, double-blind, multicenter phase 2 trial. *Ann. Oncol.* 24, 75–83. doi:10.1093/annonc/mds213

Regev, A., Avigan, M. I., Kiazand, A., Vierling, J. M., Lewis, J. H., Omokaro, S. O., et al. (2020). Best practices for detection, assessment and management of suspected immune-mediated liver injury caused by immune checkpoint inhibitors during drug development. *J. Autoimmun.* 114, 102514. doi:10.1016/j.jaut.2020.102514

Regev, A., Seeff, L. B., Merz, M., Ormarsdottir, S., Aithal, G. P., Gallivan, J., et al. (2014). Causality assessment for suspected DILI during clinical phases of drug development. *Drug Saf.* 37 (1), S47–S56. doi:10.1007/s40264-014-0185-4

Riaz, N., Havel, J. J., Makarov, V., Desrichard, A., Urba, W. J., Sims, J. S., et al. (2017). Tumor and microenvironment evolution during immunotherapy with nivolumab. *Cell* 171, 934–949. doi:10.1016/j.cell.2017.09.028

Ricart, A. D. (2017). Drug-induced liver injury in Oncology. Ann. Oncol. 28, 2013–2020. doi:10.1093/annonc/mdx158

Riveiro-Barciela, M., Barreira-Diaz, A., Callejo-Perez, A., Munoz-Couselo, E., Diaz-Mejia, N., Diaz-Gonzalez, A., et al. (2022). Retreatment with immune checkpoint inhibitors after a severe immune-related hepatitis: Results from a prospective multicenter study. *Clin. Gastroenterol. Hepatol.* 1, 1. doi:10.1016/j. cgh.2022.03.050

Riveiro-Barciela, M., Barreira-Diaz, A., Vidal-Gonzalez, J., Munoz-Couselo, E., Martinez-Valle, F., Viladomiu, L., et al. (2020). Immune-related hepatitis related to checkpoint inhibitors: Clinical and prognostic factors. *Liver Int.* 40, 1906–1916. doi:10.1111/liv.14489

Riveiro-Barciela, M., Munoz-Couselo, E., Fernandez-Sojo, J., Diaz-Mejia, N., Parra-Lopez, R., and Buti, M. (2019). Acute liver failure due to immune-mediated hepatitis successfully managed with plasma exchange: New settings call for new treatment strategies? *J. Hepatol.* 70, 564–566. doi:10.1016/j.jhep.2018.10.020

Robert, C., Schachter, J., Long, G. V., Arance, A., Grob, J. J., Mortier, L., et al. (2015). Pembrolizumab versus ipilimumab in advanced melanoma. *N. Engl. J. Med.* 372, 2521–2532. doi:10.1056/NEJMoa1503093

Sangro, B., Chan, S. L., Meyer, T., Reig, M., El-Khoueiry, A., and Galle, P. R. (2020). Diagnosis and management of toxicities of immune checkpoint inhibitors in hepatocellular carcinoma. *J. Hepatol.* 72, 320–341. doi:10.1016/j.jhep.2019.10.021

Sawada, K., Hayashi, H., Nakajima, S., Hasebe, T., Fujiya, M., and Okumura, T. (2020). Non-alcoholic fatty liver disease is a potential risk factor for liver injury caused by immune checkpoint inhibitor. *J. Gastroenterol. Hepatol.* 35, 1042–1048. doi:10.1111/jgh.14889

Schneider, B. J., Naidoo, J., Santomasso, B. D., Lacchetti, C., Adkins, S., Anadkat, M., et al. (2021). Management of immune-related adverse events in patients treated with immune checkpoint inhibitor therapy: ASCO guideline update. *J. Clin. Oncol.* 39, 4073–4126. doi:10.1200/JCO.21.01440 Sezer, A., Kilickap, S., Gümüş, M., Bondarenko, I., Özgüroğlu, M., Gogishvili, M., et al. (2021). Cemiplimab monotherapy for first-line treatment of advanced nonsmall-cell lung cancer with PD-L1 of at least 50%: A multicentre, open-label, global, phase 3, randomised, controlled trial. *Lancet* 397, 592–604. doi:10.1016/s0140-6736(21)00228-2

Shantakumar, S., Landis, S., Lawton, A., and Hunt, C. M. (2016). Prevalence and incidence of liver enzyme elevations in a pooled oncology clinical trial cohort. *Regul. Toxicol. Pharmacol.* 77, 257–262. doi:10.1016/j.yrtph.2016.03.019

Spankuch, I., Gassenmaier, M., Tampouri, I., Noor, S., Forschner, A., Garbe, C., et al. (2017). Severe hepatitis under combined immunotherapy: Resolution under corticosteroids plus anti-thymocyte immunoglobulins. *Eur. J. Cancer* 81, 203–205. doi:10.1016/j.ejca.2017.05.018

Stroud, C. R., Hegde, A., Cherry, C., Naqash, A. R., Sharma, N., Addepalli, S., et al. (2019). Tocilizumab for the management of immune mediated adverse events secondary to PD-1 blockade. *J. Oncol. Pharm. Pract.* 25, 551–557. doi:10.1177/1078155217745144

Tawbi, H. A., Schadendorf, D., Lipson, E. J., Ascierto, P. A., Matamala, L., Castillo Gutierrez, E., et al. (2022). Relatlimab and nivolumab versus nivolumab in untreated advanced melanoma. *N. Engl. J. Med.* 386, 24–34. doi:10.1056/ NEJMoa2109970

Tewari, K. S., Monk, B. J., Vergote, I., Miller, A., De Melo, A. C., Kim, H. S., et al. (2022). Survival with cemiplimab in recurrent cervical cancer. *N. Engl. J. Med.* 386, 544–555. doi:10.1056/NEJMoa2112187

Thompson, J. A., Schneider, B. J., Brahmer, J., Andrews, S., Armand, P., Bhatia, S., et al. (2020). NCCN guidelines insights: Management of immunotherapy-related toxicities, version 1.2020. *J. Natl. Compr. Canc Netw.* 18, 230–241. doi:10.6004/jnccn.2020.0012

Touat, M., Maisonobe, T., Knauss, S., Ben Hadj Salem, O., Hervier, B., Aure, K., et al. (2018). Immune checkpoint inhibitor-related myositis and myocarditis in patients with cancer. *Neurology* 91, e985–e994. doi:10.1212/WNL. 000000000006124

Tsung, I., Dolan, R., Lao, C. D., Fecher, L., Riggenbach, K., Yeboah-Korang, A., et al. (2019). Liver injury is most commonly due to hepatic metastases rather than drug hepatotoxicity during pembrolizumab immunotherapy. *Aliment. Pharmacol. Ther.* 50, 800–808. doi:10.1111/apt.15413

Valpione, S., Pasquali, S., Campana, L. G., Piccin, L., Mocellin, S., Pigozzo, J., et al. (2018). Sex and interleukin-6 are prognostic factors for autoimmune toxicity following treatment with anti-CTLA4 blockade. *J. Transl. Med.* 16, 94. doi:10. 1186/s12967-018-1467-x

Vanderlugt, C. L., and Miller, S. D. (2002). Epitope spreading in immunemediated diseases: Implications for immunotherapy. *Nat. Rev. Immunol.* 2, 85–95. doi:10.1038/nri724

Vignali, D. A., Collison, L. W., and Workman, C. J. (2008). How regulatory T cells work. *Nat. Rev. Immunol.* 8, 523–532. doi:10.1038/nri2343

Vozy, A., De Martin, E., Johnson, D. B., Lebrun-Vignes, B., Moslehi, J. J., and Salem, J. E. (2019). Increased reporting of fatal hepatitis associated with immune checkpoint inhibitors. *Eur. J. Cancer* 123, 112–115. doi:10.1016/j.ejca.2019.09.022

Wang, D. Y., Salem, J. E., Cohen, J. V., Chandra, S., Menzer, C., Ye, F., et al. (2018). Fatal toxic effects associated with immune checkpoint inhibitors: A systematic review and meta-analysis. *JAMA Oncol.* 4, 1721–1728. doi:10.1001/jamaoncol.2018.3923

Weber, J., Thompson, J. A., Hamid, O., Minor, D., Amin, A., Ron, I., et al. (2009). A randomized, double-blind, placebo-controlled, phase II study comparing the tolerability and efficacy of ipilimumab administered with or without prophylactic budesonide in patients with unresectable stage III or IV melanoma. *Clin. Cancer Res.* 15, 5591–5598. doi:10.1158/1078-0432.CCR-09-1024

Wolchok, J. D., Chiarion-Sileni, V., Gonzalez, R., Grob, J. J., Rutkowski, P., Lao, C. D., et al. (2022). Long-Term outcomes with nivolumab plus ipilimumab or nivolumab alone versus ipilimumab in patients with advanced melanoma. *J. Clin. Oncol.* 40, 127–137. doi:10.1200/JCO.21.02229

Wolchok, J. D., Chiarion-Sileni, V., Gonzalez, R., Rutkowski, P., Grob, J. J., Cowey, C. L., et al. (2017). Overall survival with combined nivolumab and ipilimumab in advanced melanoma. *N. Engl. J. Med.* 377, 1345–1356. doi:10. 1056/NEJMoa1709684

Wolchok, J. D., Neyns, B., Linette, G., Negrier, S., Lutzky, J., Thomas, L., et al. (2010). Ipilimumab monotherapy in patients with pretreated advanced melanoma: A randomised, double-blind, multicentre, phase 2, dose-ranging study. *Lancet Oncol.* 11, 155–164. doi:10.1016/s1470-2045(09)70334-1

Yamamoto, A., Yano, Y., Ueda, Y., Yasutomi, E., Hatazawa, Y., Hayashi, H., et al. (2021). Clinical features of immune-mediated hepatotoxicity induced by immune checkpoint inhibitors in patients with cancers. *J. Cancer Res. Clin. Oncol.* 147, 1747–1756. doi:10.1007/s00432-020-03448-8

Yang, H., Yao, Z., Zhou, X., Zhang, W., Zhang, X., and Zhang, F. (2020). Immunerelated adverse events of checkpoint inhibitors: Insights into immunological dysregulation. *Clin. Immunol.* 213, 108377. doi:10.1016/j.clim.2020.108377

Yau, T., Kang, Y. K., Kim, T. Y., El-Khoueiry, A. B., Santoro, A., Sangro, B., et al. (2020). Efficacy and safety of nivolumab plus ipilimumab in patients with advanced hepatocellular carcinoma previously treated with sorafenib: The CheckMate 040 randomized clinical trial. *JAMA Oncol.* 6, e204564. doi:10.1001/jamaoncol.2020.4564

Zen, Y., and Yeh, M. M. (2018). Hepatotoxicity of immune checkpoint inhibitors: A histology study of seven cases in comparison with autoimmune hepatitis and idiosyncratic drug-induced liver injury. *Mod. Pathol.* 31, 965–973. doi:10.1038/s41379-018-0013-y

Zhang, D., Hart, J., Ding, X., Zhang, X., Feely, M., Yassan, L., et al. (2020). Histologic patterns of liver injury induced by anti-PD-1 therapy. *Gastroenterol. Rep.* (*Oxf).* 8, 50–55. doi:10.1093/gastro/goz044 Zhu, A. X., Finn, R. S., Edeline, J., Cattan, S., Ogasawara, S., Palmer, D., et al. (2018). Pembrolizumab in patients with advanced hepatocellular carcinoma previously treated with sorafenib (KEYNOTE-224): A non-randomised, open-label phase 2 trial. *Lancet Oncol.* 19, 940–952. doi:10.1016/s1470-2045(18) 30351-6

Ziemer, M., Koukoulioti, E., Beyer, S., Simon, J. C., and Berg, T. (2017). Managing immune checkpoint-inhibitor-induced severe autoimmune-like hepatitis by liver-directed topical steroids. *J. Hepatol.* 66, 657–659. doi:10. 1016/j.jhep.2016.11.015

Ziogas, D. C., Gkoufa, A., Cholongitas, E., Diamantopoulos, P., Anastasopoulou, A., Ascierto, P. A., et al. (2020). When steroids are not enough in immune-related hepatitis: Current clinical challenges discussed on the basis of a case report. *J. Immunother. Cancer* 8, e001322. doi:10.1136/jitc-2020-001322