

Keywords: endometrial cancer; endometrioid; non-endometrioid; L1CAM; immunohistochemistry

L1CAM expression in endometrial carcinomas: an ENITEC collaboration study

Louis JM van der Putten^{*1}, Nicole CM Visser², Koen van de Vijver³, Maria Santacana⁴, Peter Bronsert⁵, Johan Bulten², Marc Hirschfeld^{6,7}, Eva Colas⁸, Antonio Gil-Moreno^{8,9}, Angel Garcia¹⁰, Gemma Mancebo¹¹, Fransesc Alameda¹², Jone Trovik¹³, Reidun K Kopperud^{14,15}, Jutta Huvila¹⁶, Stefanie Schrauwen¹⁷, Martin Koskas¹⁸, Francine Walker¹⁹, Vit Weinberger²⁰, Lubos Minar²⁰, Eva Jandakova²¹, Marc PLM Snijders²², Saskia van den Berg-van Erp²³, Xavier Matias-Guiu⁴, Helga B Salvesen¹³, Frederic Amant¹⁷, Leon FAG Massuger¹ and Johanna MA Pijnenborg²⁴

Background: Identification of aggressive endometrioid endometrial carcinomas (EECs) and non-endometrioid carcinomas (NEECs) is essential to improve outcome. L1 cell adhesion molecule (L1CAM) expression is a strong prognostic marker in stage I EECs, but less is known about L1CAM expression in advanced-stage EECs and NEECs. This study analyses L1CAM expression in a clinically representative cohort of endometrial carcinomas.

Methods: The expression of L1CAM was immunohistochemically determined in 1199 endometrial carcinomas, treated at one of the European Network for Individualized Treatment of Endometrial Cancer (ENITEC) centres. Staining was considered positive when > 10% of the tumour cells expressed L1CAM. The association between L1CAM expression and several clinicopathological characteristics and disease outcome was calculated.

Results: In all, L1CAM was expressed in 10% of the 935 stage I EECs, 18% of the 160 advanced stage EECs, and 75% of the 104 NEECs. The expression of L1CAM was associated with advanced stage, nodal involvement, high tumour grade, non-endometrioid histology, lymphovascular space invasion, and distant recurrences in all cases, and with reduced survival in the EECs, but not in the NEECs.

Conclusions: The expression of L1CAM is a strong predictor of poor outcome in EECs, but not NEECs. It is strongly associated with non-endometrioid histology and distant spread, and could improve the postoperative selection of high-risk endometrial carcinomas. The value of L1CAM expression in the preoperative selection of high-risk endometrial carcinomas should be studied.

Endometrial carcinoma is the most common gynaecological malignancy in developed countries (Siegel *et al*, 2012). These carcinomas can be histologically classified as either endometrioid endometrial carcinomas (EECs) or non-endometrioid endometrial carcinomas (NEECs) (Lax, 2004; Matias-Guiu and Prat, 2013). In general, EECs have a favourable prognosis, and are characterised by expression of the oestrogen and progesterone receptors, microsatellite instability, and *PTEN*, *KRAS*, *PIK3CA*, and *CTNNB1* mutations. The most common NEECs have serous or clear cell histology, and a worse prognosis. They are characterised by *TP53* mutations, and *PTEN* and *PIK3CA* mutations, respectively. Less common carcinomas with non-endometrioid histology are those with undifferentiated histology, characterised by microsatellite

instability, those with mucinous histology, with a prognosis and molecular characterisation similar to EECs, and the carcinosarcomas. However, a substantial number of endometrial carcinomas do not fit within this dualistic model, and have mixed histology or hybrid molecular and histological characteristics, making diagnosis challenging (Matias-Guiu and Prat, 2013). After primary surgery, adjuvant treatment is recommended based on the presence of predictors of poor outcome, most importantly FIGO stage. In addition, the prognosis is related to histological type, tumour grade, myometrial invasion, lymphovascular space invasion (LVSI), and the age of the patient (Amant *et al*, 2015). More recently, a new subdivision into four subgroups, based on the molecular profile, was proposed by The Cancer Genome Atlas

*Correspondence: Dr LJM van der Putten; E-mail: louis.vanderputten@radboudumc.nl

Received 26 April 2016; revised 8 July 2016; accepted 12 July 2016; published online 9 August 2016

© 2016 Cancer Research UK. All rights reserved 0007–0920/16

Research network (Cancer Genome Atlas Research Network *et al*, 2013). However, these data have not been incorporated in clinical practice yet. In addition, several immunohistochemical markers have been shown to be associated with poor outcome. Expression of the transmembrane L1 cell adhesion molecule (L1CAM) seems to be one of the most powerful ones described to date. The L1CAM plays an important role in neurogenesis, but has been associated with poor outcome in various cancer types (Fogel *et al*, 2003; Allory *et al*, 2005; Boo *et al*, 2007; Schroder *et al*, 2009; Tischler *et al*, 2011; Tsutsumi *et al*, 2011; Bondong *et al*, 2012; Schafer and Frotscher, 2012; Wang *et al*, 2013). Two large studies have shown a strong association between L1CAM expression in stage I EEC and poor disease outcome (Zeimet *et al*, 2013; Bosse *et al*, 2014). However, there was a wide variation in both the percentage of cases expressing L1CAM and the strength of the association between L1CAM and disease outcome found by these studies. More recently, several smaller studies have highlighted the association between L1CAM expression and poor disease outcome in advanced-stage EECs and NEECs, as well as a strong association between L1CAM expression and non-endometrioid histology (Dellinger *et al*, 2016; Geels *et al*, 2016; Van Gool *et al*, 2016). However, these studies have limited clinical applicability because neither of these studies analysed the subgroups separately, and the number of included advanced-stage EECs and NEECs is still limited. In addition, Dellinger *et al* (2016) used mRNA L1CAM expression with a different cutoff than the other studies that limits the comparability.

The aim of the current study is therefore to analyse the value of immunohistochemical L1CAM expression in a large, clinically representative cohort of endometrial carcinomas, including substantial numbers of all histological types and FIGO stages.

MATERIALS AND METHODS

Patients. This study was performed within the European Network for Individualized Treatment of Endometrial Cancer (ENITEC), a European Society of Gynecological Oncology (ESGO) consortium aiming to improve and individualise treatment of women with uterine cancers by sharing expertise. All ENITEC members were invited to participate in this study and to include patients treated for stage I EEC (a maximum of 150 cases per centre), stage II–IV EEC, or NEEC. Cases with any non-endometrioid component were included in the NEEC group, except for the mucinous carcinomas that were included in the EEC groups as their characteristics and prognosis are similar to that of endometrioid carcinomas (Lax, 2004). Only cases diagnosed by an expert gynecological pathologist, with complete data on treatment and pathology, and at least 36 months of follow-up were included. Clinical and pathological data were recorded from the patient files into a database, including patient age, date of diagnosis, surgical treatment (including lymphadenectomy and omentectomy), tumour histology and grade, myometrial invasion, cervical invasion, LVSI, FIGO stage, adjuvant treatment (including radiotherapy, chemotherapy and chemoradiation), residual disease, recurrent disease, and death.

Tissue and staining. One representative slide was selected per case. Blank 4 μ m sections, cut from the corresponding formalin-fixed, paraffin-embedded tissue blocks, on Superfrost slides were sent to the Radboud University Medical Center. A haematoxylin and eosin and an immunohistochemically stained L1CAM slide were made for every case. Immunohistochemical staining was performed in semiautomatic staining devices using an optimised version of the previously described staining protocol (Fogel *et al*, 2014). In short, after EDTA antigen retrieval and blocking of endogenous peroxidase with hydrogen peroxide, slides were

incubated with 1:100 diluted L1CAM antibody (purified anti-CD171 (L1) antibody clone 14.10, Biologend, San Diego, CA, USA). They were subsequently incubated with PowerVision + Poly-HRP and visualised with PowerVision DAB substrate solution (Leica Biosystems, Buffalo Grove, IL, USA). Finally, the slides were counterstained with haematoxylin, dehydrated, and mounted. Staining of the nerves was used as internal positive control.

Scoring. All slides were scored twice, by independent pathologists. First by NCM Visser or K van de Vijver, and subsequently by M Santacana, P Bronsert or J Bulten. They were blinded for clinical and pathological data, as well as each other's scores. They were asked to score the number of stained tumour cells as 0%, 1–10%, 11–50%, or 51–100%, and cases were considered to express L1CAM when one or both pathologists considered >10% of the tumour cells to be stained, in accordance with the previously described cutoff (Zeimet *et al*, 2013; Bosse *et al*, 2014; Geels *et al*, 2016). Cohen's κ was calculated for L1CAM expression as a dichotomous variable (either $\leq 10\%$ or $> 10\%$). In case of large discrepancies (i.e., if one pathologist scored 0% and the other 11–100%, or if one pathologist scored 1–10% and the other 51–100%) the slides were reviewed by a third pathologist who did not score the slide initially (either NCM Visser or J Bulten).

Statistical analysis. Clinicopathological differences between L1CAM-positive and -negative cases were compared using the χ^2 and Fisher's exact tests for categorical variables and the Mann–Whitney *U*-test for continuous variables, and corresponding *P*-values are shown in Tables 1–4.

The association between L1CAM expression and other known risk factors expressed as an odds ratio (OR) and corresponding 95% confidence interval (95% CI) was calculated using univariate logistic regression analysis. These risk factors were deep myometrial invasion, patient age over 60 years, LVSI, non-endometrioid (except mucinous) histology, advanced FIGO stage, and nodal involvement.

The Kaplan–Meier curves of 10-year disease-free and overall survival were generated for the stage I EEC, stage II–IV EEC, and NEEC subgroups. The corresponding hazard ratio (HR) and 95% CI was calculated using Cox regression analysis. For stage I EECs a multivariate analysis was performed including covariates that were significantly associated with outcome in the univariate analysis. Sample size calculation accounted only for multivariate Cox regression analysis of the stage I EECs.

Statistical differences were considered significant at a two-sided *P*-value of ≤ 0.05 . SPSS version 22 (SPSS IBM, New York, NY, USA) statistical software was used to perform the statistical analyses.

Ethical approval. The study was approved by the institutional review board (IRB) of all participating centres.

RESULTS

L1CAM in endometrial carcinomas. There were 1199 cases included from 10 European centres, including 935 stage I EECs, 160 stage II–IV EECs, and 104 NEECs. The L1CAM was expressed in 200 (17%) cases, and was scored with a κ of 0.82. Table 1 shows demographic and tumour characteristics of all cases and a comparison between the L1CAM-negative and -positive cases. These two groups were significantly different concerning demographics, treatment, tumour characteristics, and disease outcome.

In univariate regression analysis, L1CAM expression was significantly associated with advanced stage (OR 5.1, 95% CI 3.5–7.3), nodal involvement (OR 5.0, 95% CI 3.2–7.7), and non-endometrioid histology (OR 24.0, 95% CI 14.8–38.8).

Table 1. Comparison of the clinical and pathologic characteristics and disease outcome of all included carcinomas with respect to the L1CAM expression

	All	L1CAM –	L1CAM +	P ^a
Number of patients	1199	999 (83%)	200 (17%)	
Median age (years)	64 (range 31–93)	63 (range 31–93)	69 (range 39–93)	<0.01
Median follow-up ^b (months)	62 (range 0–229)	64 (1–229)	50 (range 0–185)	<0.01
Treatment				
Lymphadenectomy	795 (66%)	645 (65%)	150 (75%)	<0.01
Radiotherapy	563 (47%)	467 (47%)	96 (48%)	0.86
Chemotherapy	123 (10%)	72 (7%)	51 (26%)	<0.01
FIGO stage				
I	965 (80%)	849 (85%)	116 (58%)	<0.01
II	74 (6%)	58 (6%)	16 (8%)	
III	125 (10%)	76 (8%)	49 (25%)	
IV	35 (3%)	16 (2%)	19 (10%)	
Histology				
Endometrioid	1095 (91%)	973 (97%)	122 (61%)	<0.01
Non-endometrioid	104 (9%)	26 (3%)	78 (39%)	
Grade				
1	467 (39%)	441 (44%)	26 (13%)	<0.01
2	474 (40%)	417 (42%)	57 (29%)	
3	258 (22%)	141 (14%)	117 (59%)	
Myometrial invasion				
< 1/2	746 (62%)	656 (66%)	90 (45%)	<0.01
≥ 1/2	453 (38%)	343 (34%)	110 (55%)	
LVSI				
No	813 (68%)	723 (88%)	90 (60%)	<0.01
Yes	162 (14%)	101 (12%)	61 (41%)	
Unknown	224	175	49	
Outcome				
Residual disease	40 (3%)	15 (2%)	25 (12.5%)	<0.01
Recurrence	158 (13%)	100 (10%)	58 (33%)	<0.01
Locoregional	76 (7%)	57 (6%)	19 (11%)	0.02
Distant	98 (8%)	53 (5%)	45 (26%)	<0.01
Deceased	171 (14%)	104 (10%)	67 (34%)	<0.01
Endometrial cancer	99 (8%)	48 (5%)	51 (26%)	<0.01

Abbreviations: FIGO = International Federation of Gynaecology and Obstetrics; L1CAM = L1 cell adhesion molecule; LVSI = lymphovascular space invasion.

^aP-value for the Mann–Whitney U-test for continuous variables, and χ^2 test for categorical variables. Bold values indicate that the differences were considered to be significant.

^bMedian follow-up including deceased patients.

L1CAM in stage I endometrioid endometrial carcinomas.

Patient and tumour characteristics of all stage I EEC cases ($n = 935$, including 4 mucinous carcinomas) with respect to L1CAM expression are shown in Table 2. The L1CAM was expressed in 93 (10%) cases. These patients were older, had a higher tumour grade and LVSI, and more often presented with distant recurrence and disease-related mortality.

In univariate regression analysis, L1CAM expression was significantly associated with grade 3 histology (OR 4.1, 95% CI 2.5–6.8) and LVSI (OR 2.9, 95% CI 1.5–5.6), but not with deep myometrial invasion.

L1CAM in advanced-stage endometrioid endometrial carcinomas.

Patient and tumour characteristics of all advanced-stage EEC cases ($n = 160$, including 5 mucinous carcinomas) with respect to L1CAM expression are shown in Table 3. The expression of L1CAM was present in 28 (18%) cases. These cases had a higher tumour grade, a more advanced FIGO stage, and more often presented with distant recurrence and disease-related mortality.

In univariate regression analysis, L1CAM expression was significantly associated with the presence of nodal disease (OR 4.1, 95% CI 1.5–11.5) and LVSI (OR 3.0, 95% CI 1.1–8.0).

L1CAM in non-endometrioid carcinomas. Patient and tumour characteristics of all NEEC cases ($n = 104$) with respect to L1CAM expression are shown in Table 4. The expression of L1CAM was present in 78 (75%) cases, and varied between the subgroups: 77%

of the serous carcinomas, 82% of the clear cell carcinomas, 64% of the carcinosarcomas, and 57% of the undifferentiated carcinomas expressed L1CAM. Patients with L1CAM expression were older, more often had LVSI, and more often presented with distant recurrences and disease-related mortality.

In univariate regression analysis, L1CAM expression was significantly associated with the presence of LVSI (OR 4.6, 95% CI 1.5–14.1).

L1CAM expression and survival. The 10-year disease-free and overall survival Kaplan–Meier plots are shown in Figure 1. Corresponding HRs are shown in Table 5.

Multivariate analysis of the stage I EEC cases showed that expression of L1CAM is a strong and independent predictor of both reduced disease-free survival and overall survival, along with several known prognostic markers. Patient age of > 60 years was the strongest predictor of reduced overall survival, but not of reduced disease-specific survival (data not shown).

The expression of L1CAM and the presence of LVSI in advanced-stage EEC cases were significantly associated with reduced disease-free, and overall survival in univariate analysis. Grade 3 histology and deep myometrial invasion predicted a reduced overall survival as well, but the myometrial invasion HR had a very wide CI.

Analysis of the NEEC cases showed that L1CAM expression is not associated with reduced disease-free and overall survival. Patient age of > 60 years and advanced FIGO stage were associated

Table 2. Comparison of the clinical and pathologic characteristics as well as disease outcome of stage I endometrioid endometrial carcinomas with respect to L1CAM expression

	All	L1CAM –	L1CAM +	P ^a
Number of patients	935	842 (90%)	93 (10%)	
Median age (years)	63 (range 32–93)	63 (range 32–91)	67 (range 39–93)	<0.01
Median follow-up ^b (months)	64 (range 1–210)	65 (range 1–210)	55 (range 6–185)	<0.01
Treatment				
Lymphadenectomy	586 (63%)	519 (62%)	67 (72%)	0.05
Radiotherapy	400 (43%)	359 (43%)	41 (44%)	0.79
VBT	206 (22%)	189 (23%)	17 (18%)	
EBRT + / – VBT	190 (20%)	166 (20%)	24 (26%)	
Chemotherapy	36 (4%)	31 (4%)	5 (5%)	0.42
Grade				
1	442 (47%)	418 (50%)	24 (26%)	<0.01
2	389 (42%)	348 (41%)	41 (44%)	
3	104 (11%)	76 (9%)	28 (30%)	
Myometrial invasion				
< 1/2	664 (71%)	604 (72%)	60 (65%)	0.15
≥ 1/2	271 (29%)	238 (28%)	33 (36%)	
LVSI				
No	703 (91%)	645 (92%)	58 (81%)	<0.01
Yes	67 (9%)	53 (8%)	14 (19%)	
Unknown	165	144	21	
Outcome				
Recurrence	85 (9%)	66 (8%)	19 (20%)	<0.01
Locoregional	48 (5%)	41 (5%)	7 (8%)	0.27
Distant	42 (5%)	29 (3%)	13 (14%)	<0.01
Deceased	88 (9%)	69 (8%)	19 (20%)	<0.01
Endometrial cancer	37 (4%)	26 (3%)	11 (12%)	<0.01

Abbreviations: EBRT = external beam radiotherapy; L1CAM = L1 cell adhesion molecule; LVSI = lymphovascular space invasion; VBT = vaginal brachytherapy.

^aP-value for the Mann–Whitney U-test for continuous variables, and χ^2 test for categorical variables. Bold values indicate that the differences were considered to be significant.

^bMedian follow-up including deceased patients.

with reduced disease-free survival, and the presence of LVSI and advanced FIGO stage were associated with reduced overall survival.

DISCUSSION

This large, well-documented series of 1199 endometrial carcinomas shows a strong association between L1CAM expression and poor outcome in stage I EECs and advanced-stage EECs, but not in NEECs. Moreover, L1CAM expression was shown to be associated with the presence of nodal disease, grade 3 histology, LVSI, and distant disease recurrences, but especially with non-endometrioid histology.

Prognostic value of L1CAM expression in stage I endometrioid carcinomas. Two large studies have described the prognostic value of L1CAM expression in stage I EECs. Zeimet *et al* (2013) found L1CAM expression in 17% of the cases, with HRs of 16.33 for recurrence and 15.01 for death. The PORTEC group found L1CAM expression in 7%, with HRs of 2.55 for pelvic recurrence, 3.48 for distant recurrence, and 2.05 for death (Bosse *et al*, 2014). In comparison, we found L1CAM expression in 10% of the stage I EECs, with HRs of 2.3 for recurrences, 2.8 for distant recurrences, and 2.4 for death.

The number of lymphadenectomies performed in our study was slightly higher than in the Zeimet study. The PORTEC study does not mention the exact number of lymphadenectomies, but it is described that routine lymphadenectomies were not performed, and only suspicious nodes were removed. Patients in our study received radiotherapy, especially external beam radiotherapy, more often than patients in the Zeimet study, but less often than those in the PORTEC study. Patients in the PORTEC study more often had a low-grade tumour and deep myometrial invasion that was related to the inclusion criteria of the study. In the Zeimet study LVSI was

present in a large number of carcinomas compared with both our study and the PORTEC study.

It was hypothesised that a lower number of included grade 1 cases might explain the higher number of L1CAM-positive cases in the Zeimet study (Bosse *et al*, 2014). Although we show a strong association between L1CAM expression and grade 3 histology, our study included even fewer grade 1 cases, making it unlikely that this explains the difference in L1CAM expression. As we show a strong association between the presence of L1CAM expression and LVSI, it is possible that the high prevalence of LVSI in the Zeimet study is responsible for the high number of L1CAM-positive cases, and the exceptionally strong association between L1CAM expression and poor outcome they describe.

Several smaller studies included stage I EECs in addition to advanced-stage EECs and NEECs. Unfortunately, both Van Gool *et al* (2016) and Geels *et al* (2016) did not analyse the value of L1CAM expression specifically in the stage I EECs, making it impossible to compare our findings with these studies. Interestingly, Dellinger *et al* (2016) included a sizeable amount of stage I EECs and analysed the association between mRNA expression of L1CAM and prognosis, but were not able to validate the strong prognostic value of L1CAM expression. This might be explained by the fact that they considered all cases with an mRNA L1CAM expression above the median to be positive, resulting in a much higher proportion of L1CAM-positive cases in their study compared with other L1CAM studies.

Prognostic value of L1CAM expression in advanced-stage endometrioid carcinomas and non-endometrioid carcinomas.

Several previous studies described the prognostic value of L1CAM expression in advanced-stage EECs and NEECs. Fogel *et al* (2003) described L1CAM expression in all of the 10 included FIGO stage III and IV cases, but the histology was not mentioned, and 3 previous studies described L1CAM expression in 73% of the 15,

Table 3. Comparison of the clinical and pathologic characteristics as well as disease outcome of advanced-stage endometrioid endometrial carcinoma cases with respect to L1CAM expression

	All	L1CAM –	L1CAM +	P ^a
Number of patients	160	131 (82%)	29 (18%)	
Median age (years)	64 (range 37–93)	64 (range 37–93)	68 (range 47–84)	0.40
Median follow-up ^b (months)	55 (range 1–227)	58 (range 3–227)	37 (range 1–106)	< 0.01
Treatment				
Lymphadenectomy	122 (76%)	103 (79%)	19 (65%)	0.13
Radiotherapy	112 (80%)	95 (73%)	17 (59%)	0.14
Chemotherapy	41 (26%)	31 (24%)	10 (36%)	0.23
Chemoradiotherapy	7 (5%)	6 (5%)	1 (4%)	1.00
FIGO stage				
II	59 (37%)	54 (41%)	5 (18%)	0.02
III	83 (52%)	62 (47%)	21 (72%)	0.02
IV	18 (12%)	15 (12%)	3 (11%)	1.00
Grade				
1	25 (16%)	23 (18%)	2 (7%)	0.20
2	82 (51%)	68 (52%)	14 (48%)	
3	53 (33%)	40 (31%)	13 (45%)	
Myometrial invasion				
< 1/2	43 (27%)	39 (30%)	4 (14%)	0.11
≥ 1/2	117 (73%)	92 (70%)	25 (86%)	
LVSI				
No	67 (54%)	60 (59%)	7 (33%)	0.052
Yes	58 (46%)	43 (42%)	15 (68%)	
Unknown	35	28	7	
Outcome				
Residual disease	19 (12%)	13 (10%)	6 (21%)	0.12
Recurrence	41 (26%)	28 (24%)	13 (57%)	< 0.01
Locoregional	15 (9%)	12 (10%)	3 (13%)	0.71
Distant	31 (19%)	20 (17%)	11 (48%)	< 0.01
Deceased	38 (24%)	25 (19%)	13 (45%)	< 0.01
Endometrial cancer	26 (16%)	16 (12%)	10 (35%)	< 0.01

Abbreviations: FIGO = International Federation of Gynaecology and Obstetrics; L1CAM = L1 cell adhesion molecule; LVSI = lymphovascular space invasion.

^aP-value for the Mann–Whitney U-test for continuous variables, and χ^2 test for categorical variables. Bold values indicate that the differences were considered to be significant.

^bMedian follow-up including deceased patients.

58% of the 12, and 55% of the 20 included NEEC cases (Zeimet *et al*, 2013; Bosse *et al*, 2014). We found L1CAM expression in 75% of the 104 NEEC cases.

Three studies included both advanced-stage EECs and NEECs and described the association between L1CAM expression and clinicopathological variables, as well as between L1CAM expression and outcome (Dellinger *et al*, 2016; Geels *et al*, 2016; Van Gool *et al*, 2016). Geels *et al* (2016) found an association between L1CAM expression and high tumour grade and LVSI, Dellinger *et al* (2016) between L1CAM expression and advanced FIGO stage, non-endometrioid histology, high tumour grade, deep myometrial invasion, and nodal spread, and Van Gool *et al* (2016) between L1CAM expression and non-endometrioid histology and high tumour grade, but not FIGO stage, depth of myometrial invasion, and LVSI. In comparison, we found an association between L1CAM expression and advanced FIGO stage, non-endometrioid histology, high tumour grade, LVSI, and nodal spread. We found these associations in all three subgroups, but unfortunately neither of these studies analysed the association between L1CAM and clinicopathological variables within the subgroups.

In addition, neither of these studies analysed the disease-free and overall survival separately in the advanced-stage EECs and NEECs. Our subgroup analyses have shown that there is indeed a strong association between L1CAM expression and poor outcome in the advanced-stage EECs, but not in the NEECs, possibly because the presence of non-endometrioid histology itself is a strong marker of poor prognosis, and the majority were L1CAM positive. The fact that previous studies have combined the advanced-stage EECs and the NEECs in the high-risk carcinoma

group might therefore have influenced their results, and additional studies are required to validate the prognostic value of L1CAM expression separately in the advanced-stage EECs and the NEECs.

This study shows that there is a very strong association between L1CAM expression and the presence of non-endometrioid histology. Up until now, p53 expression has been used to identify NEECs, and whereas p53 is frequently expressed in serous carcinomas, it does not play an important role in other NEECs (Lax, 2004). Previous studies reported p53 expression in 62–67% of all NEECs, whereas we found L1CAM expression in 75% of the NEECs, including 77% of the serous and 82% of the clear cell carcinomas (Engelsen *et al*, 2006; Van Gool *et al*, 2016). Based on these findings L1CAM expression appears to be the most powerful marker to identify NEECs described to date.

Interestingly, Van Gool *et al* (2016) did not find an association between L1CAM expression with a cutoff of 10% and poor outcome in their cohort of high-risk carcinomas, including high-risk stage I EECs, but did find this association when using a cutoff of 50%. We however did find an association between L1CAM expression with a cutoff of 10% and poor outcome in the advanced-stage EECs and NEECs, and preliminary analyses did not show a major advantage of using a higher cutoff (data not shown). Using one cutoff in all subgroups would be preferable, because having to determine the tumour histology, tumour grade, and the depth of myometrial invasion before choosing the L1CAM cutoff would greatly limit the clinical applicability.

It has to be noted that mixed carcinomas were included in the NEEC group of our study, and pure non-endometrioid histology was more common in the L1CAM-positive cases. There is a

Table 4. Comparison of the clinical and pathologic characteristics as well as disease outcome of the non-endometrioid carcinoma cases with respect to L1CAM expression

	All	L1CAM –	L1CAM +	P ^a
Number of patients	104	26 (25%)	78 (75%)	
Median age (years)	69 (range 31–88)	64 (range 31–83)	70 (range 49–88)	<0.01
Median follow-up ^b (months)	46 (range 0–229)	52 (range 2–229)	45 (range 0–129)	0.15
Treatment				
Lymphadenectomy	87 (84%)	23 (89%)	64 (82%)	0.56
Radiotherapy	51 (49%)	13 (50%)	38 (49%)	0.91
Chemotherapy	46 (44%)	10 (39%)	36 (46%)	0.50
FIGO stage				
I	30 (39%)	7 (27%)	23 (30%)	0.73
II	15 (14%)	4 (15%)	11 (14%)	1.00
III	42 (40%)	14 (54%)	28 (36%)	0.11
IV	17 (16%)	1 (4%)	16 (21%)	0.06
Histology				
Pure NEEC	76 (73%)	17 (65%)	59 (76%)	0.32
Mixed EEC/NEEC	28 (27%)	9 (35%)	19 (24%)	
Primary NEEC component				
Serous	61 (59%)	14 (54%)	47 (60%)	0.57
Clear cell	22 (21%)	4 (15%)	18 (23%)	0.58
Carcinosarcoma	14 (14%)	5 (19%)	9 (12%)	0.33
Undifferentiated	7 (7%)	3 (12%)	4 (5%)	0.36
Myometrial invasion				
< 1/2	39 (38%)	13 (50%)	26 (33%)	0.13
≥ 1/2	65 (63%)	13 (50%)	52 (67%)	
LVSI				
No	43 (54%)	18 (78%)	25 (44%)	<0.01
Yes	37 (46%)	5 (22%)	32 (56%)	
Unknown	24	3	21	
Outcome				
Residual disease	21 (20%)	2 (8%)	19 (24%)	0.09
Recurrence	32 (39%)	6 (25%)	26 (44%)	0.14
Locoregional	13 (16%)	4 (17%)	9 (15%)	1.00
Distant	25 (30%)	4 (17%)	21 (36%)	0.12
Deceased	45 (43%)	10 (39%)	35 (45%)	0.57
Endometrial cancer	36 (35%)	6 (23%)	30 (39%)	0.23

Abbreviations: EEC = endometrioid endometrial carcinoma; FIGO = International Federation of Gynaecology and Obstetrics; L1CAM = L1 cell adhesion molecule; LVSI = lymphovascular space invasion; NEEC = non-endometrioid carcinoma.

^aP-value for the Mann-Whitney U-test for continuous variables, and χ^2 test for categorical variables. Bold values indicate that the differences were considered to be significant.

^bMedian follow-up including deceased patients.

possibility that mixed cases with a large endometrioid component were considered L1CAM negative in our study, even though L1CAM was expressed in over 10% of the non-endometrioid component.

Relationship between these findings and the function of L1CAM. The L1CAM was shown to have several extracellular and intracellular functions in cancer, both in an intact and cleaved form, as it has an influence on cell migration, cell survival, angiogenesis, and tumour progression (Mechtersheimer *et al*, 2001; Shtutman *et al*, 2006; Sebens Muerkoster *et al*, 2007; Stoeck *et al*, 2007; Gast *et al*, 2008a, b; Friedli *et al*, 2009). It is known that epithelial-to-mesenchymal transition (EMT) plays an important role in endometrial cancer invasion and metastasis (Colas *et al*, 2012). Several studies suggest that L1CAM expression induces an EMT-like transition that increases the metastatic potential, without altering the invasive capabilities. Comparable to EMT, expression of L1CAM was shown to be TGF β and Slug dependent (Geismann *et al*, 2009; Huszar *et al*, 2010). Moreover, several studies have shown that intracellular L1CAM signalling activates NF- κ B that was shown to be essential for EMT and metastasis of breast cancer (Huber *et al*, 2004; Gavert *et al*, 2010; Kiefel *et al*, 2012). In colorectal cancer cell lines, L1CAM expression was shown to increase cell motility and liver metastasis, without changes in expression of epithelial or mesenchymal markers.

Introduction of major EMT regulators changed expression of epithelial and mesenchymal markers, but did not increase the metastatic potential (Gavert *et al*, 2011). Many clinical studies have shown that there is a strong association between L1CAM expression and metastasis in various cancer types (Allory *et al*, 2005; Boo *et al*, 2007; Schroder *et al*, 2009; Tischler *et al*, 2011; Tsutsumi *et al*, 2011; Bondong *et al*, 2012; Wang *et al*, 2013). The current study shows a comparable association between L1CAM expression and advanced stage, lymph node involvement, and metastasis in both EECs and NEECs. Interestingly, there was no strong association between L1CAM expression and myometrial and cervical invasion, and although it was not scored separately in our study, the pathologists did not notice a clear localisation of L1CAM at the invasive front of the carcinomas. These findings are in accordance with the hypothesis that L1CAM induces EMT-like changes, but only plays a role in metastasis, and not invasion.

However, several previous studies analysing the association between L1CAM expression and clinicopathological variables present conflicting results concerning whether or not there is an association between L1CAM expression and the presence of LVSI, deep myometrial invasion, and cervical invasion (Zeimet *et al*, 2013; Bosse *et al*, 2014; Dellinger *et al*, 2016; Geels *et al*, 2016; Van Gool *et al*, 2016). Future studies focussing on the function of L1CAM will likely provide more insight into the possible association between L1CAM and these processes of invasion and metastasis.

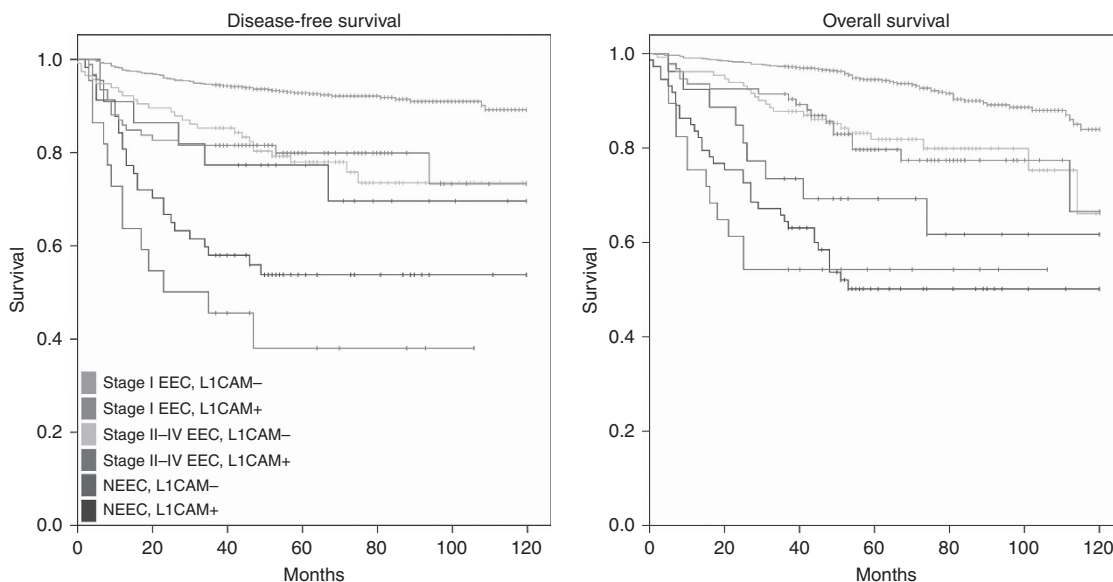

Figure 1. Kaplan–Meier plots of the 10-year disease-free and overall survival of the stage I endometrioid, advanced-stage endometrioid, and non-endometrioid cases with respect to L1CAM expression (a full colour version of this figure appears online).

Table 5. Results of the Cox regression analysis, depicting the association between several risk factors and outcome

	Stage I EEC		Stage II–IV EEC	NEEC
	Univariate HR (95% CI)	Multivariate HR (95% CI)	Univariate HR (95% CI)	Univariate HR (95% CI)
DFS				
L1CAM +	3.1 (1.9–5.1)	2.3 (1.3–4.1)	3.9 (2.0–7.7)	2.0 (0.8–4.8)
Grade 3	2.7 (1.6–4.4)	2.0 (1.1–3.5)	1.3 (0.7–2.5)	—
MI >50%	1.5 (1.0–2.3)	—	1.8 (0.8–4.0)	1.1 (0.6–2.7)
Age >60	2.0 (1.2–3.3)	2.0 (1.1–3.4)	1.3 (0.7–2.6)	4.2 (1.0–17.7)
LVSI	2.9 (1.6–5.1)	2.3 (1.3–4.1)	3.1 (1.5–6.7)	1.8 (0.8–4.1)
FIGO 3/4	—	—	1.6 (0.8–3.2)	2.6 (1.3–5.4)
OS				
L1CAM +	3.1 (1.9–5.2)	2.4 (1.4–4.2)	3.7 (1.9–7.3)	1.6 (0.8–3.3)
Grade 3	2.8 (1.7–4.6)	2.1 (1.1–3.6)	2.7 (1.4–5.1)	—
MI >50%	1.3 (0.8–2.0)	—	7.7 (1.9–32.0)	1.4 (0.8–2.7)
Age >60	2.8 (1.6–4.8)	2.9 (1.6–5.3)	2.0 (0.9–4.2)	1.7 (0.7–4.1)
LVSI	2.4 (1.3–4.4)	1.9 (1.0–3.4)	3.0 (1.4–6.2)	2.3 (1.1–4.7)
FIGO 3/4	—	—	1.6 (0.8–3.4)	3.7 (1.8–7.5)

Abbreviations: CI = confidence interval; DFS = disease-free survival; EEC = endometrioid endometrial carcinoma; FIGO = International Federation of Gynaecology and Obstetrics; HR = hazard ratio; L1CAM = L1 cell adhesion molecule; LVSI = lymphovascular space invasion; MI = myometrial invasion; NEEC = non-endometrioid carcinoma; OS = overall survival. The table shows hazard ratios and corresponding 95% confidence intervals. Bold hazard ratios are significantly associated with the respective outcome variable. For the stage I EEC subgroup, additional multivariate Cox regression analysis was performed, including covariates that were significantly associated with outcome in the univariate analysis.

Future perspectives. Accumulating data associating L1CAM expression in stage I EECs with a poor outcome should have treatment implications. Moreover, this study shows that L1CAM expression in advanced-stage EECs is associated with poor outcome as well, and there was a trend towards more residual disease after treatment, in line with L1CAM expression in ovarian carcinoma that has been associated with restricted tumour resectability (Bondong *et al*, 2012). Although this would seem to support the use of chemotherapy, L1CAM expression in other cancer types has been shown to be associated with chemotherapy resistance (Sebens Muerkoster *et al*, 2007; Stoeck *et al*, 2007; Bondong *et al*, 2012). Given the fact that a substantial number of advanced-stage EECs and the majority of the NEECs are L1CAM positive, and a growing number of these carcinomas are treated with chemotherapy, studying the issue of resistance of L1CAM-positive tumours to chemotherapy has a high priority. In addition,

the use of anti-L1CAM treatment might be an interesting future option (Knogler *et al*, 2007).

This study also found a strong association between L1CAM expression and the presence of other markers of poor prognosis, most notably non-endometrioid histology, grade 3 histology, and nodal disease. Once it is established that L1CAM expression in preoperative biopsies is in accordance with final pathology, incorporation into currently used preoperative prediction models might improve the selection of patients requiring a lymphadenectomy, and help pathologists to identify high-risk carcinomas, especially those with non-endometrioid histology.

In light of the recently proposed subdivision of endometrial carcinomas into four subgroups based on the molecular profile, it would be interesting to analyse the L1CAM expression in these four groups (Cancer Genome Atlas Research Network *et al*, 2013). The studies of both Dellinger *et al* (2016) and Van Gool *et al*

(2016) looked at L1CAM expression in the mRNA data from the TCGA database, but unfortunately they did not describe the expression of L1CAM relative to the four proposed subgroups. If either L1CAM expression or the proposed genetic subdivision are to be used in the future management of endometrial carcinomas, it is imperative to know how these markers are related to each other.

Strengths and weaknesses. This is the largest study to date including all endometrial carcinoma types. Complete surgical staging was performed in the majority of cases, limiting the risk of under diagnosis, and a minimal follow-up of 36 months was required, limiting the risk of missing disease recurrences and deaths. As this was a retrospective study, there has been no standardised treatment protocol, and there is the risk for selection bias. There was no centralised pathology review in this study, but all slides were from large referral hospitals with dedicated gynaecological pathologists. This makes the results of this study applicable to daily practice in such hospitals.

CONCLUSION

In conclusion, this study shows the prognostic value of L1CAM expression in stage I EECs and advanced-stage EECs, but not in NEECs. The expression of L1CAM was associated with the presence of nodal disease, non-endometrioid histology, grade 3 histology, LVSI, and with a high risk of distant disease recurrence. Implementation of L1CAM expression in clinical practice could improve the postoperative selection of high-risk carcinomas. Both the value of L1CAM expression in the preoperative selection of high-risk carcinomas and the consequences of L1CAM expression on the use of and response to chemotherapy should be studied.

CONFLICT OF INTEREST

The authors declare no conflict of interest.

REFERENCES

- Allory Y, Matsuoka Y, Bazille C, Christensen EI, Ronco P, Debiec H (2005) The L1 cell adhesion molecule is induced in renal cancer cells and correlates with metastasis in clear cell carcinomas. *Clin Cancer Res* **11**(3): 1190–1197.
- Amant F, Mirza MR, Koskas M, Creutzberg CL (2015) Cancer of the corpus uteri. *Int J Gynaecol Obstet* **131**(Suppl 2): S96–104.
- Bondong S, Kiefel H, Hielscher T, Zeimet AG, Zeillinger R, Pils D, Schuster E, Castillo-Tong DC, Cadron I, Vergote I, Braicu I, Sehouli J, Mahner S, Fogel M, Altevogt P (2012) Prognostic significance of L1CAM in ovarian cancer and its role in constitutive NF- κ B activation. *Ann Oncol* **23**(7): 1795–1802.
- Boo YJ, Park JM, Kim J, Chae YS, Min BW, Um JW, Moon HY (2007) L1 expression as a marker for poor prognosis, tumor progression, and short survival in patients with colorectal cancer. *Ann Surg Oncol* **14**(5): 1703–1711.
- Bosse T, Nout RA, Stelloo E, Dreef E, Nijman HW, Jurgenliemk-Schulz IM, Jobsen JJ, Creutzberg CL, Smit VT (2014) L1 cell adhesion molecule is a strong predictor for distant recurrence and overall survival in early stage endometrial cancer: pooled PORTEC trial results. *Eur J Cancer* **50**(15): 2602–2610.
- Cancer Genome Atlas Research Network Kandoth C, Schultz N, Cherniack AD, Akbani R, Liu Y, Shen H, Robertson AG, Pashtan I, Shen R, Benz CC, Yau C, Laird PW, Ding L, Zhang W, Mills GB, Kucherlapati R, Mardis ER, Levine DA (2013) Integrated genomic characterization of endometrial carcinoma. *Nature* **497**(7447): 67–73.
- Colas E, Pedrola N, Devis L, Ertekin T, Campoy I, Martinez E, Llaurodo M, Rigau M, Oliván M, Garcia M, Cabrera S, Gil-Moreno A, Xercavins J, Castellvi J, Garcia A, Ramon y Cajal S, Moreno-Bueno G, Dolcet X, Alameda F, Palacios J, Prat J, Doll A, Matias-Guiu X, Abal M, Reventos J (2012) The EMT signaling pathways in endometrial carcinoma. *Clin Transl Oncol* **14**(10): 715–720.
- Dellinger TH, Smith DD, Ouyang C, Warden CD, Williams JC, Han ES (2016) L1CAM is an independent predictor of poor survival in endometrial cancer - an analysis of The Cancer Genome Atlas (TCGA). *Gynecol Oncol* **141**(2): 336–340.
- Engelsen IB, Stefansson I, Akslen LA, Salvesen HB (2006) Pathologic expression of p53 or p16 in preoperative curettage specimens identifies high-risk endometrial carcinomas. *Am J Obstet Gynecol* **195**(4): 979–986.
- Fogel M, Gutwein P, Mechtersheimer S, Riedle S, Stoeck A, Smirnov A, Edler L, Ben-Arie A, Huszar M, Altevogt P (2003) L1 expression as a predictor of progression and survival in patients with uterine and ovarian carcinomas. *Lancet* **362**(9387): 869–875.
- Fogel M, Harari A, Muller-Holzner E, Zeimet AG, Moldenhauer G, Altevogt P (2014) A standardized staining protocol for L1CAM on formalin-fixed, paraffin-embedded tissues using automated platforms. *Int J Biol Markers* **29**(2): e180–e183.
- Friedli A, Fischer E, Novak-Hofer I, Cohrs S, Ballmer-Hofer K, Schubiger PA, Schibli R, Grunberg J (2009) The soluble form of the cancer-associated L1 cell adhesion molecule is a pro-angiogenic factor. *Int J Biochem Cell Biol* **41**(7): 1572–1580.
- Gast D, Riedle S, Issa Y, Pfeifer M, Beckhove P, Sanderson MP, Arlt M, Moldenhauer G, Fogel M, Kruger A, Altevogt P (2008a) The cytoplasmic part of L1-CAM controls growth and gene expression in human tumors that is reversed by therapeutic antibodies. *Oncogene* **27**(9): 1281–1289.
- Gast D, Riedle S, Kiefel H, Muerkoster SS, Schafer H, Schafer MK, Altevogt P (2008b) The RGD integrin binding site in human L1-CAM is important for nuclear signaling. *Exp Cell Res* **314**(13): 2411–2418.
- Gavert N, Ben-Shmuel A, Lemmon V, Brabletz T, Ben-Ze'ev A (2010) Nuclear factor- κ B signaling and ezrin are essential for L1-mediated metastasis of colon cancer cells. *J Cell Sci* **123**(Pt 12): 2135–2143.
- Gavert N, Vivanti A, Hazin J, Brabletz T, Ben-Ze'ev A (2011) L1-mediated colon cancer cell metastasis does not require changes in EMT and cancer stem cell markers. *Mol Cancer Res* **9**(1): 14–24.
- Geels YP, Pijnenborg JM, Gordon BB, Fogel M, Altevogt P, Masadah R, Bulten J, van Kempen LC, Massuger LF (2016) L1CAM expression is related to non-endometrioid histology, and prognostic for poor outcome in endometrioid endometrial carcinoma. *Pathol Oncol Res*. e-pub ahead of print 18 February 2016.
- Geismann C, Morscheck M, Koch D, Bergmann F, Ungefroren H, Arlt A, Tsao MS, Bachem MG, Altevogt P, Sipos B, Folsch UR, Schafer H, Muerkoster SS (2009) Up-regulation of L1CAM in pancreatic duct cells is transforming growth factor beta1- and slug-dependent: role in malignant transformation of pancreatic cancer. *Cancer Res* **69**(10): 4517–4526.
- Huber MA, Azoitei N, Baumann B, Grunert S, Sommer A, Pehamberger H, Kraut N, Beug H, Wirth T (2004) NF- κ B is essential for epithelial-mesenchymal transition and metastasis in a model of breast cancer progression. *J Clin Invest* **114**(4): 569–581.
- Huszar M, Pfeifer M, Schirmer U, Kiefel H, Konecny GE, Ben-Arie A, Edler L, Munch M, Muller-Holzner E, Jerabek-Klestil S, Abdel-Azim S, Marth C, Zeimet AG, Altevogt P, Fogel M (2010) Up-regulation of L1CAM is linked to loss of hormone receptors and E-cadherin in aggressive subtypes of endometrial carcinomas. *J Pathol* **220**(5): 551–561.
- Kiefel H, Bondong S, Pfeifer M, Schirmer U, Erbe-Hoffmann N, Schafer H, Sebels S, Altevogt P (2012) EMT-associated up-regulation of L1CAM provides insights into L1CAM-mediated integrin signalling and NF- κ B activation. *Carcinogenesis* **33**(10): 1919–1929.
- Knogler K, Grunberg J, Zimmermann K, Cohrs S, Honer M, Ametamey S, Altevogt P, Fogel M, Schubiger PA, Novak-Hofer I (2007) Copper-67 radioimmunotherapy and growth inhibition by anti-L1-cell adhesion molecule monoclonal antibodies in a therapy model of ovarian cancer metastasis. *Clin Cancer Res* **13**(2 Pt 1): 603–611.
- Lax SF (2004) Molecular genetic pathways in various types of endometrial carcinoma: from a phenotypical to a molecular-based classification. *Virchows Arch* **444**(3): 213–223.
- Matias-Guiu X, Prat J (2013) Molecular pathology of endometrial carcinoma. *Histopathology* **62**(1): 111–123.
- Mechtersheimer S, Gutwein P, Agmon-Levin N, Stoeck A, Oleszewski M, Riedle S, Postina R, Fahrenholz F, Fogel M, Lemmon V, Altevogt P (2001) Ectodomain shedding of L1 adhesion molecule promotes

- cell migration by autocrine binding to integrins. *J Cell Biol* **155**(4): 661–673.
- Schafer MK, Frotscher M (2012) Role of L1CAM for axon sprouting and branching. *Cell Tissue Res* **349**(1): 39–48.
- Schroder C, Schumacher U, Fogel M, Feuerhake F, Muller V, Wirtz RM, Altevogt P, Krenkel S, Janicke F, Milde-Langosch K (2009) Expression and prognostic value of L1-CAM in breast cancer. *Oncol Rep* **22**(5): 1109–1117.
- Sebens Muerkoster S, Werbing V, Sipos B, Debus MA, Witt M, Grossmann M, Leisner D, Kotteritzsch J, Kappes H, Kloppel G, Altevogt P, Folsch UR, Schafer H (2007) Drug-induced expression of the cellular adhesion molecule L1CAM confers anti-apoptotic protection and chemoresistance in pancreatic ductal adenocarcinoma cells. *Oncogene* **26**(19): 2759–2768.
- Shtutman M, Levina E, Ohouo P, Baig M, Roninson IB (2006) Cell adhesion molecule L1 disrupts E-cadherin-containing adherens junctions and increases scattering and motility of MCF7 breast carcinoma cells. *Cancer Res* **66**(23): 11370–11380.
- Siegel R, Naishadham D, Jemal A (2012) Cancer statistics, 2012. *CA Cancer J Clin* **62**(1): 10–29.
- Stoeck A, Gast D, Sanderson MP, Issa Y, Gutwein P, Altevogt P (2007) L1-CAM in a membrane-bound or soluble form augments protection from apoptosis in ovarian carcinoma cells. *Gynecol Oncol* **104**(2): 461–469.
- Tischler V, Pfeifer M, Hausladen S, Schirmer U, Bonde AK, Kristiansen G, Sos ML, Weder W, Moch H, Altevogt P, Soltermann A (2011) L1CAM protein expression is associated with poor prognosis in non-small cell lung cancer. *Mol Cancer* **10**: 127.
- Tsutsumi S, Morohashi S, Kudo Y, Akasaka H, Ogasawara H, Ono M, Takasugi K, Ishido K, Hakamada K, Kijima H (2011) L1 Cell adhesion molecule (L1CAM) expression at the cancer invasive front is a novel prognostic marker of pancreatic ductal adenocarcinoma. *J Surg Oncol* **103**(7): 669–673.
- Van Gool IC, Stelloo E, Nout RA, Nijman HW, Edmondson RJ, Church DN, MacKay HJ, Leary A, Powell ME, Mileskin L, Creutzberg CL, Smit VT, Bosse T (2016) Prognostic significance of L1CAM expression and its association with mutant p53 expression in high-risk endometrial cancer. *Mod Pathol* **29**(2): 174–181.
- Wang YY, Li L, Zhao ZS, Wang YX, Ye ZY, Tao HQ (2013) L1 and epithelial cell adhesion molecules associated with gastric cancer progression and prognosis in examination of specimens from 601 patients. *J Exp Clin Cancer Res* **32**: 66.
- Zeimet AG, Reimer D, Huszar M, Winterhoff B, Puistola U, Azim SA, Muller-Holzner E, Ben-Arie A, van Kempen LC, Petru E, Jahn S, Geels YP, Massuger LF, Amant F, Polterauer S, Lappi-Blanco E, Bulten J, Meuter A, Tanouye S, Oppelt P, Stroh-Weigert M, Reinhaller A, Mariani A, Hackl W, Netzer M, Schirmer U, Vergote I, Altevogt P, Marth C, Fogel M (2013) L1CAM in early-stage type I endometrial cancer: results of a large multicenter evaluation. *J Natl Cancer Inst* **105**(15): 1142–1150.

This work is published under the standard license to publish agreement. After 12 months the work will become freely available and the license terms will switch to a Creative Commons Attribution-NonCommercial-Share Alike 4.0 Unported License.

¹Department of Obstetrics and Gynaecology, Radboud University Medical Center, Geert Grooteplein 10, Nijmegen 6525GA, The Netherlands; ²Department of Pathology, Radboud University Medical Center, Geert Grooteplein 10, Nijmegen 6525GA, The Netherlands; ³Department of Pathology, Anthoni van Leeuwenhoek Hospital, Plesmanlaan 121, Amsterdam 1066CX, The Netherlands; ⁴Department of Pathology and Molecular Genetics and Research Laboratory, Hospital Universitari Arnau de Vilanova, University of Lleida, IRBLLEIDA, Avenida Alcalde Rovira Roure, 80, Lleida 25198, Spain; ⁵Institute of Pathology, University Medical Center Freiburg, Hugstetter Strasse 55, Freiburg 79106, Germany; ⁶Department of Obstetrics and Gynecology, University Medical Center Freiburg, Hugstetter Strasse 55, Freiburg 79106, Germany; ⁷German Cancer Consortium (DKTK), German Cancer Research Center (DKFZ), Im Neuenheimer Feld 280, Heidelberg D-69120, Germany; ⁸Biomedical Research Group in Gynecology, Vall Hebron Institute of Research (VHIR), Universitat Autònoma de Barcelona, Passeig de la Vall d'Hebron, 119-129, Barcelona 08035, Spain; ⁹Gynecological Department, Vall Hebron University Hospital, Passeig de la Vall d'Hebron, 119-129, Barcelona 08035, Spain; ¹⁰Department of Pathology, Vall Hebron University Hospital, Passeig de la Vall d'Hebron, 119-129, Barcelona 08035, Spain; ¹¹Department of Obstetrics and Gynecology, Hospital del Mar, Passeig Marítim, 25-29, Barcelona 08003, Spain; ¹²Department of Pathology, Hospital del Mar, Passeig Marítim, 25-29, Barcelona 08003, Spain; ¹³Department of Obstetrics and Gynecology, Haukeland University Hospital, Jonas Lies vei 65, Bergen 5021, Norway; ¹⁴Department of Clinical Science, University of Bergen, PO Box 7800, Bergen 5020, Norway; ¹⁵Center for Cancer Biomarkers (CCBIO), University of Bergen, PO Box 7800, Bergen 5020, Norway; ¹⁶Department of Pathology, University of Turku, PO Box 7245, Laskut, Turku 01051, Finland; ¹⁷Department of Obstetrics and Gynecology, Division of Gynecologic Oncology, University Hospital Gasthuisberg, Herestraat 49, Leuven 3000, Belgium; ¹⁸Department of Obstetrics and Gynecology, Bichat-Claude Bernard Hospital, 46 Rue Henri Huchard, Paris 75018, France; ¹⁹Department of Pathology, Bichat-Claude Bernard Hospital, 46 Rue Henri Huchard, Paris 75018, France; ²⁰Department of Gynecology and Obstetrics, Faculty of Medicine, Masaryk University, Kamenice 5, Brno 625 00, Czech Republic; ²¹Institute of Pathology, Faculty of Medicine, Masaryk University, Kamenice 5, Brno 625 00, Czech Republic; ²²Department of Obstetrics and Gynaecology, Canisius-Wilhelmina Hospital, Weg door Jonkerbos 100, Nijmegen 6532SZ, The Netherlands; ²³Department of Pathology, Canisius-Wilhelmina Hospital, Weg door Jonkerbos 100, Nijmegen 6532SZ, The Netherlands and ²⁴Department of Obstetrics and Gynaecology, TweeSteden Hospital, Doctor Deelenlaan 5, Tilburg 5042AD, The Netherlands