




Relationship between brain function (aEEG) and brain structure (MRI) and their predictive value for neurodevelopmental outcome of preterm infants

Britta Hüning¹ · Tobias Storbeck¹  · Nora Bruns¹ · Frauke Dransfeld¹ · Julia Hobrecht¹ · Julia Karpienski¹ · Selma Sirin² · Bernd Schweiger² · Christel Weiss³ · Ursula Felderhoff-Müser¹ · Hanna Müller^{1,4}

Received: 8 January 2018 / Revised: 30 April 2018 / Accepted: 2 May 2018 / Published online: 22 May 2018

© The Author(s) 2018

Abstract

To improve the prediction of neurodevelopmental outcome in very preterm infants, this study used the combination of amplitude-integrated electroencephalography (aEEG) within the first 72 h of life and cranial magnetic resonance imaging (MRI) at term equivalent age. A single-center cohort of 38 infants born before 32 weeks of gestation was subjected to both investigations. Structural measurements were performed on MRI. Multiple regression analysis was used to identify independent factors including functional and structural brain measurements associated with outcome at a corrected age of 24 months. aEEG parameters significantly correlated with MRI measurements. Reduced deep gray matter volume was associated with low Burdjalov Score on day 3 ($p < 0.0001$) and day 1–3 ($p = 0.0012$). The biparietal width and the transcerebellar diameter were related to Burdjalov Score on day 1 ($p = 0.0111$; $p = 0.0002$). The final multiple regression analysis revealed independent predictors of neurodevelopmental outcome: intraventricular hemorrhage ($p = 0.0060$) and interhemispheric distance ($p = 0.0052$) for mental developmental index; Burdjalov Score day 1 ($p = 0.0201$) and interhemispheric distance ($p = 0.0142$) for psychomotor developmental index.

Conclusion: Functional aEEG parameters were associated with altered brain maturation on MRI. The combination of aEEG and MRI contributes to the prediction of outcome at 24 months.

Britta Hüning and Tobias Storbeck equal contribution as first author

Communicated by Patrick Van Reempts

Electronic supplementary material The online version of this article (<https://doi.org/10.1007/s00431-018-3166-2>) contains supplementary material, which is available to authorized users.

✉ Tobias Storbeck
Tobias.Storbeck@uk-essen.de

Britta Hüning
Britta.Huening@uk-essen.de

Nora Bruns
Nora.Bruns@uk-essen.de

Frauke Dransfeld
Frauke.Dransfeld@uk-essen.de

Julia Hobrecht
Julia.Hobrecht@uk-essen.de

Julia Karpienski
Julia.Karpienski@uk-essen.de

Selma Sirin
Selma.Sirin@uk-essen.de

Bernd Schweiger
Bernd.Schweiger@uk-essen.de

Christel Weiss
christel.weiss@medma.uni-heidelberg.de

Ursula Felderhoff-Müser
Ursula.Felderhoff@uk-essen.de

Hanna Müller
Hanna.Mueller@uk-erlangen.de

Extended author information available on the last page of the article

What is Known:

- Prematurity remains a risk factor for impaired neurodevelopment.
- aEEG is used to measure brain activity in preterm infants and cranial MRI is performed to identify structural gray and white matter abnormalities with impact on neurodevelopmental outcome.

What is New:

- aEEG parameters observed within the first 72 h of life were associated with altered deep gray matter volumes, biparietal width, and transcerebellar diameter at term equivalent age.
- The combination of aEEG and MRI contributes to the prediction of neurodevelopmental outcome at 2 years of corrected age in very preterm infants.

Keywords aEEG · MRI · Immature preterm infants · Neurodevelopmental outcome

Abbreviations

aEEG	Amplitude-integrated electroencephalography
BPD	Bronchopulmonary dysplasia
BPW	Biparietal width
BS	Burdjalov Score
BS 1,2,3	Burdjalov Score on day 1, day 2, or day 3
BS 72 h	Burdjalov Score day 1–3 (first 72 h of life)
BSID II	Bayley Scales of Infant Development, 2nd Edition
CBH	Cerebellar hemorrhage (s)
DGM (V)	Deep gray matter (volume)
h	Hours
IHD	Interhemispheric distance
IVH	Intraventricular hemorrhage
LV	Lateral ventricles
M	Mean
MDI	Mental developmental index
MRI	Magnetic resonance imaging
n	Number of patients
NEC	Necrotizing enterocolitis
NICU	Neonatal intensive care unit (s)
PDA	Patent ductus arteriosus
PDI	Psychomotor developmental index
PVL	Periventricular leukomalacia
SD	Standard deviation
TAS	Total abnormality score
TCD	Transcerebellar diameter
TEA	Term equivalent age

normal everyday life. In addition, early predictors might serve as useful biomarkers for clinical interventions.

Both amplitude-integrated electroencephalography (aEEG) and magnetic resonance imaging (MRI) at term equivalent age (TEA) have been independently used for the identification of predictors for prognosis [18, 37]. aEEG proved itself in practice in neonatal intensive care units (NICUs) for continuous monitoring of cerebral function following birth asphyxia. There is growing evidence that early postnatal aEEG in preterm born neonates correlates with neurodevelopmental outcome [15, 21]. In addition, the combination of different classification systems of aEEG patterns [11, 14] to assess outcome seems reasonable [10].

The benefit of MRI at TEA is to reveal subtle injury patterns that are difficult to detect on cranial ultrasound such as white matter injury, cerebellar hemorrhages (CBH), and altered brain maturation [29, 35, 39]. Qualitative MRI analysis and advanced MRI techniques identified structural gray and white matter abnormalities and cerebellar injury with impact on neurodevelopmental outcome [27, 34, 38, 39]. However, most of these methods remain object of research and appear to be too complex for daily routine. Kidokoro et al. suggested a scoring system and simple brain metrics to characterize brain injury and impaired development in very preterm infants [20].

The aim of this single-center study was to investigate the relationship between brain function, maturation, and brain structure of very preterm infants by combining early postnatal aEEG monitoring and MRI at TEA in order to improve prediction of neurodevelopmental outcome at 24 months' corrected age (Fig. 1).

Introduction

Progress in perinatal medicine led to increased survival rates of prematurely born children in recent decades. Nevertheless, the range of up to 50% of former very immature preterm infants with behavioral or neurological impairment persisting into adulthood reveals the potential to improve neurodevelopmental outcome [1, 23, 25, 30]. Next to the development of innovative neuroprotective strategies in postnatal treatment, the identification of children at high risk of later developmental impairment might first of all help the individual but also society to support

Methods**Patients**

All preterm infants enrolled in this retrospective study were born at the University Hospital Essen before 32 weeks of gestation from March 2011 to December 2012 and underwent both aEEG of at least 4 hours (h) of representative quality per day within the first 72 h of life and MRI at TEA. Exclusion criteria were severe abnormalities (congenital malformations,

Fig. 1 Schematic illustration of the study. TEA = term equivalent age



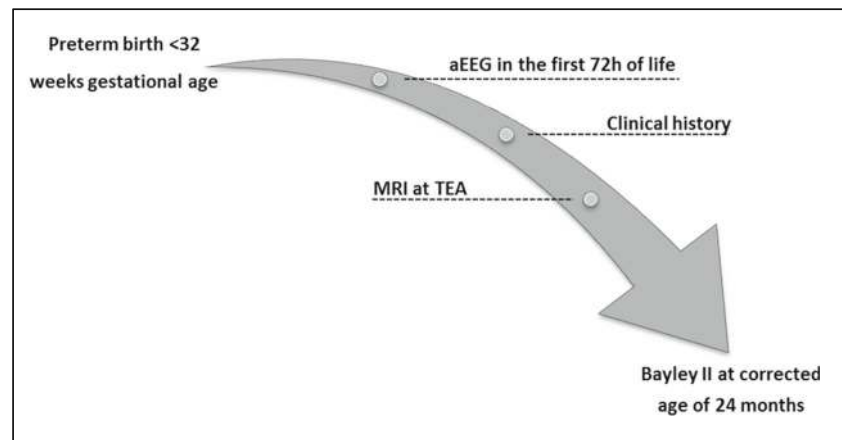

chromosomal abnormalities, and genetic disorders). Ethical approval of the local Ethics committee of the University of Essen was obtained (15-6522-BO; 12-4981-BO).

aEEG recordings

aEEG monitoring was performed within the first 72 h of life using needle electrodes and a two-channel EEG on BRM2/BRM3 monitors (BrainZ Instruments, New Zealand). Electrodes were placed by nursing staff as early as possible after birth corresponding to positions C3, P3, C4, and P4 of the 10–20 system with a reference electrode on the back. aEEGs were interpreted in the single-channel mode by two investigators (N.B. and H.M.) using the Burdjalov scoring system [11]. The first 4 h within each day showing continuously good quality (no artifacts, impedance < 15 k Ω , no sedation or opioids within the last 12 h) were selected for independent analysis. Results were collected for each of the first 3 days of life (Burdjalov Score = BS 1,2,3) and added up to a total Burdjalov Score 1–3 (BS 72 h).

MRI acquisition

MRI scans were performed after parental consent on a 3 Tesla MR scanner (Magnetom Skyra, Siemens Healthcare, Erlangen, Germany) using a MR-compatible incubator with dedicated 8-channel neonatal head coil (LMT Medical Systems nomag IC, Lübeck, Germany) as previously described [31]. A minority of infants (15 in total, 39%) were sedated using chloral hydrate (25- to 50-mg/kg bodyweight). Standard imaging protocols with an average length of 15 min included transversal T2-weighted turbo spin echo, T1-weighted 3D fast low-angle shot (FLASH), susceptibility-weighted (SWI), and diffusion-weighted (gradients: b0, b700, b1000) imaging. Qualitative analysis and scoring was done in consensus by two radiologists (S.S., B.S.) and a neonatologist (B.H.) blinded to the clinical course. Quantitative analysis including volumetry was performed

manually by a pediatrician (T.S.) supervised by the radiologists mentioned above.

MRI analysis

For MRI analysis, we combined and slightly modified the scores previously published by Kidokoro et al. [19, 20] (Supplementary Table 1). These scores for injury and altered brain development were summed up to a single total abnormality score (TAS) with a uniform grading system, 0–4 points/criterion (except gyration); gyration, 0–2 points; and maximum score, 22. In addition, our modification of the Kidokoro score focused on a more detailed description of extra-uterine brain development (myelination, gyration, ventricular dilation). Simple brain measurements (biparietal width (BPW), interhemispheric distance (IHD), transcerebellar diameter (TCD)), and volumetric analysis of the deep gray matter (DGM; basal ganglia and thalami), and lateral ventricles (LV) were used to support interpretation of white matter loss and development of DGM qualitatively, but were also considered separately for an independent analysis of predictive values (Fig. 2).

Clinical factors

Clinical characteristics were collected from hospital records of each infant including gestational age, birth weight, head circumference, gender, multiple birth, courses of antenatal corticosteroids, chorioamnionitis, infection, IVH (intraventricular hemorrhage; including grade), patent ductus arteriosus (PDA; including treatment), bronchopulmonary dysplasia (BPD, divided into mild and severe), and necrotizing enterocolitis (NEC). Infection was defined by CRP (>1 mg/dl) and/or IL6 elevation (> 500 pg/ml), clinical deterioration, and additional pathologic laboratory parameters (e.g., thrombopenia, neutropenia). Ultrasound of the brain was routinely performed on day 1, 3, 5, 7, 14, 21, and 28 of life

Fig. 2 Examples of MRI measurements. **a, b** Measures of growth using brain metrics: interhemispheric distance (I—I; **a**), biparietal width (←→; **a**) and transcerebellar diameter (←→; **b**) on coronal T1-weighted images. These diameters were measured at the level of the 3rd ventricle, cochlea, and basilar artery (**a**) and at maximal width of the cerebellar diameter (**b**). **c, d** Volumetric measures of the lateral ventricles (black line; **c, d**) and the deep gray matter (white line; **d**) on an axial T2-weighted image, performed in every axial slice with lateral ventricles, respective deep gray matter visible



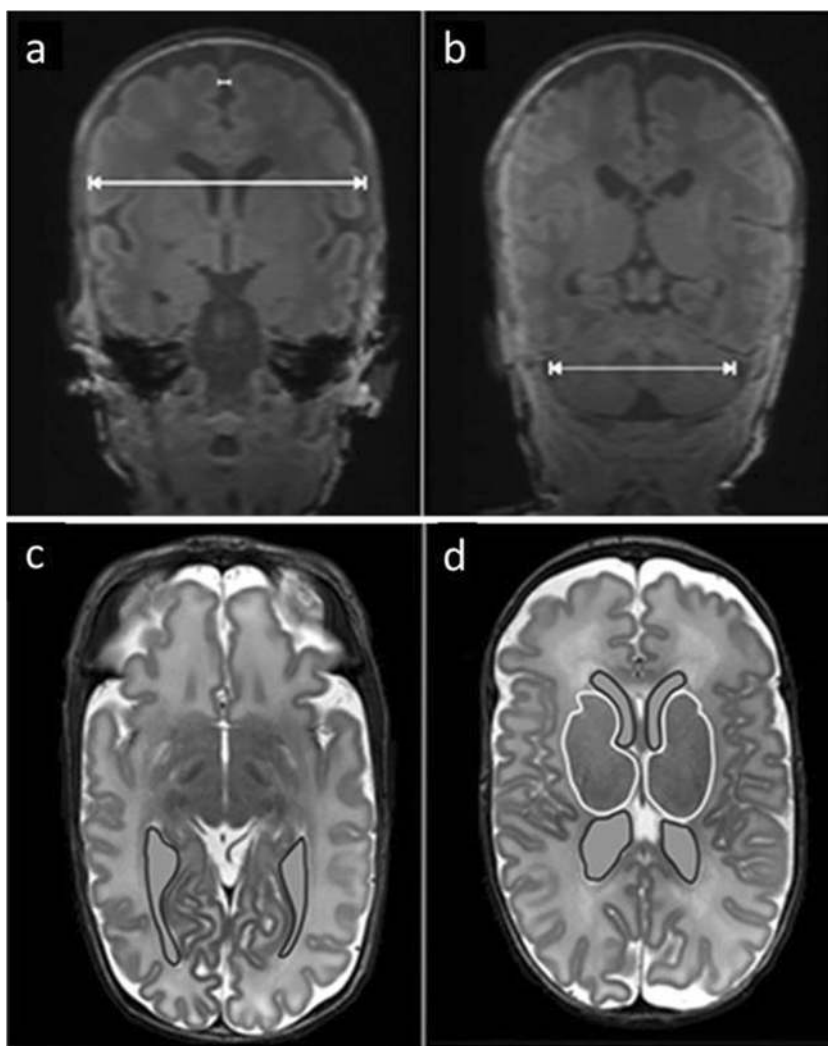

and every 4 weeks until discharge. IVH was graded using Papile's classification system [26].

Neurodevelopmental outcome

Neurodevelopmental outcome was assessed using Bayley Scales of Infant Development, 2nd Edition (BSID II), at a corrected age of 24 months including both mental and psychomotor developmental index [4].

Statistical analysis

Data were analyzed with SAS Software, release 9.4 (SAS Institute Inc., Cary, NC, USA). Quantitative variables approximately normally distributed are presented as mean values (MW) together with standard deviations (SD) and ranges; for ordinally scaled or skewed data, median and range are given. For qualitative factors, absolute and relative frequencies have been assessed. In order to investigate the correlation between score and quantitative variable, Spearman correlation

coefficient has been calculated. For quantitative outcomes, univariable and multiple regression analyses have been performed. The result of a statistical test has been considered as statistically significant for $p < 0.05$.

Results

Patients

We evaluated a total of 100 surviving preterm infants (< 32 weeks gestational age (GA); < 1500-g birth weight) born between January 2011 and December 2012. Sixty-two had to be excluded due to either inadequate quality of aEEG or MRI (for clinical details of the participants and excluded infants (drop-outs) see Supplementary Table 2). The study population consisted of 38 infants with a mean gestational age (GA) of 28.2 ± 2.3 weeks (Mean (M) \pm Standard Deviation (SD); range 23.9–31.6) and a mean birth weight of 1093 ± 404 g (M \pm SD; range 450–2085). Eighteen (47%) infants were

female and 13 were multiples (34%). Seven children (18.4%) were born without any course of antenatal corticosteroids, the others received 1–3 courses of antenatal corticosteroids. Chorioamnionitis was histologically confirmed in nine cases (24%); 18 (47%) infants suffered from neonatal infections. Eight of the 38 patients (21%) and three of the cases with chorioamnionitis (33%) had early onset sepsis. The incidence of IVH (all grades) detected by ultrasound was 18% ($n = 7$) versus 29% ($n = 11$) detected by MRI (SWI-sequence). In none of the infants, CBH was diagnosed on ultrasound in contrast to three cases (8%) on MRI. A patent ductus arteriosus (PDA) was observed in 25 (69%) infants and four (11%) underwent surgical ligation. Twelve (32%) cases suffered from mild BPD (oxygen demand on day 28 of life) and two (5%) from severe BPD (oxygen demand at 36 weeks postmenstrual age). None of the infants showed necrotizing enterocolitis, but two (5.3%) developed focal intestinal perforation. As aEEG can be influenced by pH, blood pressure, analgesic or sedative medication, and mechanical ventilation, we analyzed patients' charts for these parameters: Umbilical pH ranged between 7.13 and 7.54; two infants required low doses of catecholamines because of arterial hypotonia; and one infant benefited from epinephrine boli during reanimation. None of the infants without intubation received analgesic or sedative medication. In exceptional cases, medication was given for the procedure, accordingly aEEG recordings of the following 12 h were not evaluated. Twelve of the 38 patients were mechanically ventilated beyond surfactant application.

aEEG analysis

aEEG tracings of 35 infants were evaluable for the BS on day 1 and 2 and of 30 infants on day 3 (Table 1). In 28 cases, aEEG records were available over the whole period of the first 72 h of life. The median values of the BS were 3.0 on day 1 (BS 1, range 1–8), 4.0 on day 2 (BS 2, range 1–8), and 5.5 on day 3 (BS 3, range 2–9), as well as 12.5 for the BS 72 h (range 5–25).

MRI analysis

Mean gestational age (GA) at scan was 40.0 ± 0.5 (M \pm SD; range: 38.9–41.4) weeks. The median value of the total

Table 1 Results of the aEEG recordings

	BS 1	BS 2	BS 3	BS 72 h
Median	3	4	5.5	12.5
Range	1–8	1–8	2–9	5–25
<i>n</i>	35	35	30	28

n number of patients; BS 1,2,3 Burdjalov Score Day on day 1, 2, 3; BS 72 h Burdjalov Score of the first 72 h

abnormality score (TAS) was 2 (range 0–10). Thirty-seven percent ($n = 14$) scored at least in one item of the injury score (periventricular leukomalacia (PVL), IVH and CBH), and 95% ($n = 36$) in at least one criterion of the altered developmental score (ventricular dilatation, gyration and myelination). Highest scores were obtained for ventricular dilatation (median: 1 point, range 0–3), followed by IVH (median: 0 point, range 0–3). Volumes of deep gray matter (basal ganglia and thalami) and lateral ventricles and measurements of biparietal width, interhemispheric diameter and transcerebellar diameter are shown in Table 2.

Neurodevelopmental outcome

At 2 years' corrected age (23 ± 3.7 completed months (M \pm SD), range: 16–31 months), 27 children were assessed with the Bayley Scales of Infant Development II (BSID II, 71% follow-up rate). The remaining 11 infants were lost to follow-up due to frequent change of address or parental refusal to attend testing. One child did not complete Bayley testing and was only scored for mental developmental index (MDI). Scores of MDI or psychomotor developmental index (PDI) < 50 were considered as 40 to enable statistical analysis. The median value for MDI was 96 (range 62–124) and 95 (range 40–125) for PDI (Table 3).

Relationship between brain function, maturation and brain structure

Predictors for maturation of different brain structures are basal ganglia, thalamus, cerebellum, and global brain growth indicated by BPW. Diffuse white matter injury (dilatation of LV) and the TAS served as indicators for brain injury. Univariable analysis revealed the following predictors for reduced DGM volumes (Fig. 3): reduced BPW ($p < 0.0001$, $r = 0.7206$), low BS 3 ($p < 0.0001$, $r = 0.7216$), and low BS 72 h (summary of scores of day 1–3, $p = 0.0012$, $r = 0.5794$).

BPW represents brain growth. BS 1 ($p = 0.0111$, $r = 0.4241$) significantly correlated with BPW (univariable analysis; Fig. 3). The TCD was significantly associated with BS 1 ($p = 0.0002$, $r = 0.5843$, univariable analysis; Fig. 3).

Predictors for neurodevelopmental outcome at corrected age of 24 months

Following multiple regression analysis, the MDI was significantly affected by the occurrence of IVH ($p = 0.0060$) and by reduced IHD ($p = 0.0052$). The goodness of this model may be quantified by R^2 ($R^2 = 0.5716$): 57% of the MDI variability is explained by the combination of IVH and IHD. PDI was associated with BS 1 ($p = 0.0201$) and IHD ($p = 0.0142$) (Fig. 4). About 36% of the PDI variability is explained by the combination of BS 1 and IHD in this model ($R^2 = 0.3578$).

Table 2 Results of the MRI analysis

	GA MRI [wks]	DGMV [ml]	LV [ml]	BPW [mm]	IHD [mm]	TCD [mm]	TAS
Median	40	19.1	5.6	73.5	3.2	52	2
Range	38.9–41.4	10.9–22.1	2.7–16.9	63.3–82.9	1.6–7.8	38.3–57.8	0–10
<i>n</i>	38	38	38	38	38	38	38

n number of patients, *GA MRI* gestational age at MRI scan in weeks (wks), *DGMV* volume of the deep gray matter in ml, *LV* volume of the lateral ventricles in ml, *BPW* biparietal width in mm, *IHD* interhemispheric distance in mm, *TCD* transcerebellar diameter in mm, *TAS* total abnormality score

The multiple models used for statistical analysis of factors significantly associated ($p < 0.05$) with MDI or PDI at corrected age of 24 months resulted in the following mathematical equations:

- $MDI = 73.3 - 29.7 \cdot \text{factor IVH} + 6.1 \cdot \text{IHD [mm]}$

where factor IVH = 1 (IVH, any grade) and factor IVH = 0 (no IVH). Occurrence of IVH leads to subtraction of 29.7 points.

- $PDI = 54.7 + 5.7 \cdot \text{IHD [mm]} + 5.24 \cdot \text{BS 1}$

Table 3 represents the predictive value of the mathematical equation in anticipating MDI and PDI scores. It is obvious that both scores, but especially PDI, are also dependent from other factors as the prediction is not true in every case.

Discussion

Injurious insults, therapeutic interventions, and stress may alter spontaneous neuronal activity known to be crucial for survival of brain cells, axonal outgrowth, and formation of neuronal circuits [13, 17, 33]. This explains the still existing risk of long-term neurologic impairment following preterm birth. However, biomarkers to identify children at high risk are rare. The present study describes an association between early brain function monitored by amplitude-integrated electroencephalography (aEEG) in the first 72 h

Table 3 Results of the Bayley Scales II testing compared to calculated results following the formulas

	MDI	PDI	caMDI	caPDI
Median	96	95	92	95.5
Range	62–124	40–125	58–111	73–123
<i>n</i>	27	26	27	26

n number of patients, *MDI* mental developmental index, *PDI* psychomotor developmental index, *caMDI* calculated MDI following the formula, *caPDI* calculated PDI following the formula. PDI could not be assessed in 1 case. In addition, BS 1 was not recorded in 1 case, therefore calculation could only be done in 26 cases

of life and altered brain growth on magnet resonance imaging (MRI) at term equivalent age (TEA) and the consequences for neurodevelopmental outcome at 24 months.

Benders et al. found a positive correlation of increased brain activity during the first days of life with brain growth until term age [5], stressing the importance of specifically deep gray matter (DGM) growth on the development of cortical networks [22]. In their analysis, they used volumetric measures and found the total cerebral brain volume (including cerebrospinal fluid) most useful to describe global brain growth [5]. The aberrant development of the DGM is recognized as a remote effect to less neuronal activity resulting in reduced connectivity with other structures [6]. Our results obtained with easy scoring systems for analysis of aEEG and conventional MRI at TEA revealed a reduced biparietal width (BPW), which was influenced by early brain activity. By assessing brain injury Song et al. showed that abnormal aEEG patterns can predict white matter damage and long-term handicap in preterm infants. However, gray matter injury and brain growth were not addressed [32]. To relate aEEG activity to both brain development and injury, we modified the Kidokoro scoring system to a total abnormality score (TAS) by adding more detailed items for maturation and tested its ability to predict outcome.

A high prevalence of either injury (37%) or altered maturation (95%) was detected, severe patterns of injury (IVH > II°, cystic PVL) were less common (11%, 0%), and TAS was rather low with a median of 2 (range 0–10). The levels and distributions of scores are in accordance with Kidokoro et al. [19, 20] where at least 33% of infants showed injury and 97% at least one item of the developmental score when applying the modified score (myelination delay, dilated lateral ventricles, and gyral maturation). TAS had no predictive value, most likely explained by the small sample and an underestimation of subtle alterations by TAS.

In the present study, IVH was an independent predictor of the mental developmental index (MDI, BSID II). Higher rates of intraventricular hemorrhage on MRI than the USA may be explained by the evaluation of hemorrhage with the SWI sequence. SWI is more sensitive in detecting hemoglobin, iron, and small bleedings than ultrasound or conventional MRI sequences [12, 16]. The influence of IVH on neurodevelopmental

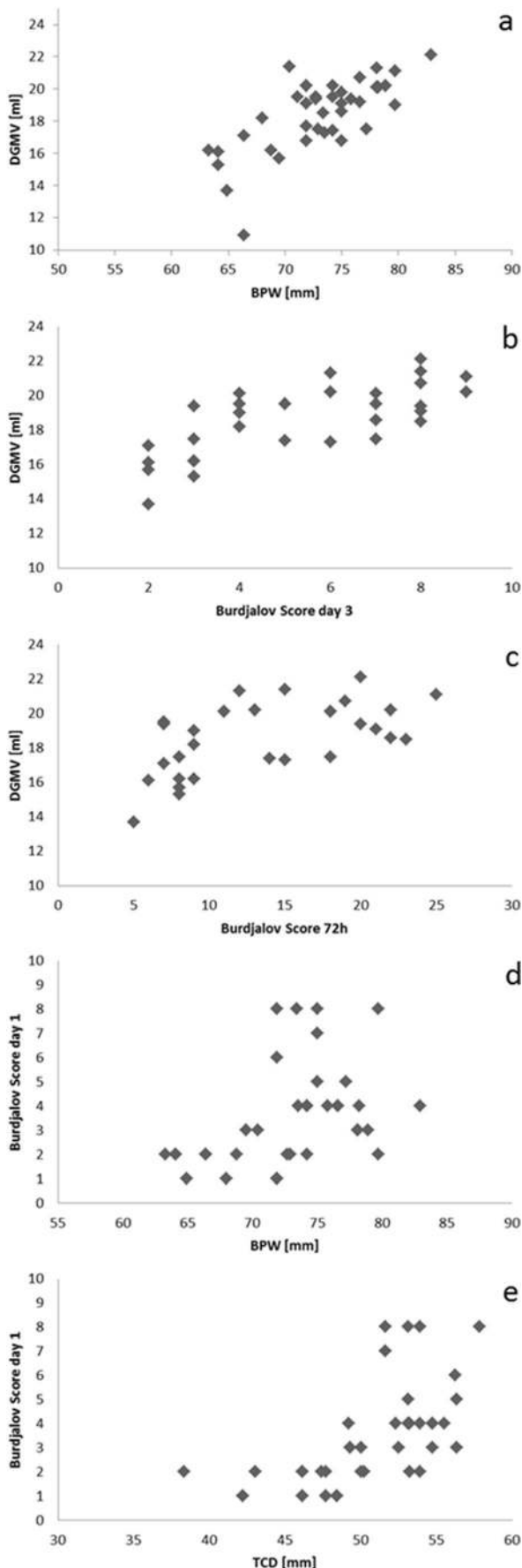

Fig. 3 Significant relationship between brain function, maturation and brain structure. **a** Correlation between volume of deep gray matter (DGMV) and BPW (biparietal width); $p < 0.0001$, $r = 0.7206$. **b** Correlation between DGMV and Burdjalov Score day 3; $p < 0.0001$, $r = 0.7216$. **c** Correlation between DGMV and total Burdjalov Score 72 h; $p = 0.0012$, $r = 0.5794$. **d** Correlation between BPW and Burdjalov Score day 1; $p = 0.0111$, $r = 0.4241$. **e** Correlation between Burdjalov Score day 1 and transcerebellar diameter (TCD) and $p = 0.0002$, $r = 0.5843$. **a-e** Univariable analysis

outcome, predominantly low grade IVH, is controversially discussed. Patra et al. reported lower MDI scores at 20 months' corrected age in extremely low birth weight infants with grade I–II IVH [28] while Ann Wy et al. did not see low-grade IVH as an independent risk factor for poor outcome at 36 months, 8, and 18 years [3]. However, the majority of studies link higher grade IVH with major neurodevelopmental disabilities [2]. Although ventricular dilatation is common and accounts for the majority of scoring points in the qualitative analysis, it is not predictive for outcome. Ventricular dilatation alone does not seem to increase the risk for adverse outcome, but in conjunction with other brain abnormalities, the risk for motor and cognitive impairment is increased [24].

Interhemispheric diameter (IHD) was an independent predictor of psychomotor developmental index (PDI, BSID II) and MDI in our study population potentially indicating altered brain growth while BPW was not predictive. Increased IHD indicates impaired brain growth compared to head/skull as indicated by BPW [20]. However, in this study, multiple regression analysis revealed that small head circumference on MRI was associated with short IHD ($p = 0.0139$), indicating a proportional growth alteration. In contrast, Kidokoro et al. described an independent association between decreased BPW and increased IHD with perinatal risk factors and cognitive outcome in two of three cohorts (New Zealand, Australia, USA) and described IHD as an indicator for disproportional brain growth and reduced BPW for generally impaired growth [20]. Differences in measurement techniques (choice of planes and landmarks) and inhomogeneity of cohorts may account for these contradicting results. The range of postmenstrual age at MRI was smaller in our

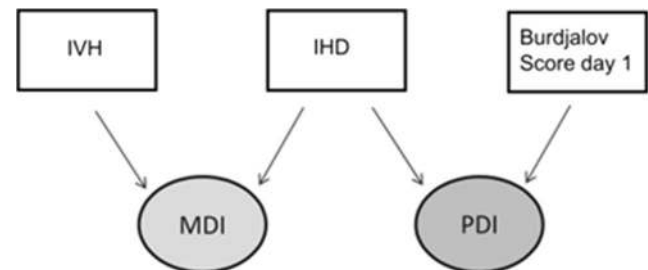

Fig. 4 Independent predictors for MDI and PDI at corrected age of 24 months. IVH, intraventricular hemorrhage; MDI, mental developmental index; IHD, interhemispheric distance; PDI, psychomotor developmental index

cohort (38.9–41.4 weeks) compared to 37–42 weeks in the Kidokoro study, thus correction for age at scan was not performed in our study. The smaller number of cases in the present study and the higher median gestational age at scan may also account for different findings. In a cohort of 239 extremely preterm infants, Brouwers et al. could not underline the prognostic value of the Kidokoro score [9]. Altogether, MRI scoring systems and their validity for neurodevelopmental outcome should be analogously tested in different populations and various departments of neonatology.

In the present study, Burdjalov Score on day 1 was associated with transcerebellar diameter and with biparietal width. On day 3 and in the first 72 h, Burdjalov Score correlated with deep gray matter volumes. This striking association between early brain function and brain maturation at term may be attributed to the co-occurrence of injurious stimuli and ongoing developmental processes of proliferating brain cells (subplate neurons, premyelinating oligodendrocytes, and migrating neurons) resulting in either cell loss or failure to mature [8]. Long-term outcome can be predicted by EEG already in the first postnatal hours in very preterm infants [7, 36, 37]. In the present study, the Burdjalov score of the first day of life is an independent predictor of the PDI. Further, we identified the combination of aEEG and MRI at TEA as a potentially predictive biomarker for neurologic impairment after preterm birth. Nevertheless, their predictive value has to be evaluated in other cohorts and higher numbers of patients.

We conclude that early postnatal aEEG combined with cerebral MRI at TEA contribute to the prediction of neurodevelopmental outcome in preterm infants at 2 years of corrected age. Our study supports a clear relationship between early activity and brain growth processes. Therefore, aEEG monitoring in the first 72 h of life and MRI at TEA can be used to identify preterm infants at high risk for neurodevelopmental impairment.

Authors' contributions TS is corresponding author, designed the study, performed cranial measurements and brain volumetry and wrote the manuscript. HM designed the study, interpreted the aEEGs and wrote the manuscript. BH designed the study, analyzed the MRI at TEA, developed the modified score and wrote the manuscript. UFM designed the study and wrote the manuscript. SS analyzed the MRI at TEA and developed the modified score. BS analyzed the MRI at TEA and developed the modified score. NB interpreted the aEEGs. FD did the Bayley testing. JH did the Bayley testing. JK collected data. CW performed statistical tests. All authors read and approved the manuscript in its current version.

Compliance with ethical standards

The study was approved by the local ethics committee and in accordance with the 1964 Helsinki declaration and its later amendments or comparable ethical standards.

Conflict of interest The authors declare that they have no conflict of interest. No funds were received for this study.


Open Access This article is distributed under the terms of the Creative Commons Attribution 4.0 International License (<http://creativecommons.org/licenses/by/4.0/>), which permits unrestricted use, distribution, and reproduction in any medium, provided you give appropriate credit to the original author(s) and the source, provide a link to the Creative Commons license, and indicate if changes were made.

References

- Allin M, Walshe M, Fern A, Nosarti C, Cuddy M, Rifkin L, Murray R, Rushe T, Wyatt J (2008) Cognitive maturation in preterm and term born adolescents. *J Neurol Neurosurg Psychiatry* 79:381–386
- Ancel PY, Livinec F, Larroque B, Marret S, Arnaud C, Pierrat V, Dehan M, N'Guyen S, Escande B, Burguet A, Thiriez G, Picaud JC, André M, Bréart G, Kaminski M, EPIPAGE Study Group (2006) Cerebral palsy among very preterm children in relation to gestational age and neonatal ultrasound abnormalities: the EPIPAGE cohort study. *Pediatrics* 117:828–835
- Ann Wy P, Rettiganti M, Li J, Yap V, Barrett K, Whiteside-Mansell L, Casey P (2015) Impact of intraventricular hemorrhage on cognitive and behavioral outcomes at 18 years of age in low birth weight preterm infants. *J Perinatol* 35:511–515
- Bayley N (1993) Bayley Scales of Infant Development, 2nd edn. Psychological corporation, San Antonio, pp 374–615
- Benders MJ, Palmu K, Menache C, Borradori-Tolsa C, Lazeyras F, Sizonenko S, Dubois J, Vanhatalo S, Hüppi PS (2015) Early brain activity relates to subsequent brain growth in premature infants. *Cereb Cortex* 25:3014–3024
- Boardman JP, Counsell SJ, Rueckert D, Kapellou O, Bhatia KK, Aljabar P, Hajnal J, Allsop JM, Rutherford MA, Edwards AD (2006) Abnormal deep grey matter development following preterm birth detected using deformation-based morphometry. *NeuroImage* 32:70–78
- Bowen JR, Paradisis M, Shah D (2010) Decreased aEEG continuity and baseline variability in the first 48 hours of life associated with poor short-term outcome in neonates born before 29 weeks gestation. *Pediatr Res* 67:538–544
- Brehmer F, Bendix I, Prager S, van de Looij Y, Reinboth BS, Zimmermanns J, Schlager GW, Brait D, Sifringer M, Endesfelder S, Sizonenko S, Mallard C, Bühner C, Felderhoff-Mueser U, Gerstner B (2012) Interaction of inflammation and hyperoxia in a rat model of neonatal white matter damage. *PLoS One* 7:e49023
- Brouwer MJ, Kersbergen KJ, van Kooij BJM, Benders MJNL, van Haastert IC, Koopman-Esseboom C, Neil JJ, de Vries LS, Kidokoro H, Inder TE, Groenendaal F (2017) Preterm brain injury on term-equivalent age MRI in relation to perinatal factors and neurodevelopmental outcome at two years. *PLoS One* 12(5): e0177128
- Bruns N, Dransfeld F, Hüning B, Hobrecht J, Storbeck T, Weiss C, Felderhoff-Müser U, Müller H (2017) Comparison of two common aEEG classifications for the prediction of neurodevelopmental outcome in preterm infants. *Eur J Pediatr* 176:163–171
- Burdjalov VF, Baumgart S, Spitzer AR (2003) Cerebral function monitoring: a new scoring system for the evaluation of brain maturation in neonates. *Pediatrics* 112:855–861
- Haacke EM, Xu Y, Cheng YC, Reichenbach JR (2004) Susceptibility weighted imaging (SWI). *Magn Reson Med* 52(3): 612–618
- Hanganu-Opatz IL (2010) Between molecules and experience: role of early patterns of coordinated activity for the development of cortical maps and sensory abilities. *Brain Res Rev* 64:160–176

14. Hellstrom-Westas L, Rosen I (2006) Continuous brain-function monitoring: state of the art in clinical practice. *Semin Fetal Neonatal Med* 11:503–511
15. Hellstrom-Westas L, Klette H, Thorngren-Jerneck K, Rosén I (2001) Early prediction of outcome with aEEG in preterm infants with large intraventricular hemorrhages. *Neuropediatrics* 32:319–324
16. Intrapromkul J, Northington F, Huisman TA, Izbudak I, Meoded A, Tekes A (2013) Accuracy of head ultrasound for the detection of intracranial hemorrhage in preterm neonates: comparison with brain MRI and susceptibility-weighted imaging. *J Neuroradiol* 40(2):81–88
17. Iyer KK, Roberts JA, Hellstrom-Westas L et al (2015) Cortical burst dynamics predict clinical outcome early in extremely preterm infants. *Brain* 138(Pt 8):2206–2218
18. Keunen K, Išgum I, van Kooij BJ, Anbeek P, van Haastert IC, Koopman-Esseboom C, Fieret-van Stam PC, Nievelstein RA, Viergever MA, de Vries LS, Groenendaal F, Benders MJ (2016) Brain volumes at term-equivalent age in preterm infants: imaging biomarkers for neurodevelopmental outcome through early school age. *J Pediatr* 172:88–95
19. Kidokoro H, Neil JJ, Inder TE (2013) New MR imaging assessment tool to define brain abnormalities in very preterm infants at term. *AJNR Am J Neuroradiol* 34:2208–2214
20. Kidokoro H, Anderson PJ, Doyle LW, Woodward LJ, Neil JJ, Inder TE (2014) Brain injury and altered brain growth in preterm infants: predictors and prognosis. *Pediatrics* 134:e444–e453
21. Klebermass K, Olischar M, Waldhoer T, Fuiiko R, Pollak A, Weninger M (2011) Amplitude-integrated EEG pattern predicts further outcome in preterm infants. *Pediatr Res* 70:102–108
22. Kostovic I, Judas M (2007) Transient patterns of cortical lamination during prenatal life: do they have implications for treatment? *Neurosci Biobehav Rev* 31:1157–1168
23. Marlow N, Wolke D, Bracewell MA, Samara M (2005) EPICure Study Group. Neurologic and developmental disability at six years of age after extremely preterm birth. *N Engl J Med* 352:9–19
24. Maunu J, Lehtonen L, Lapinleimu H et al (2011) Ventricular dilatation in relation to outcome at 2 years of age in very preterm infants: a prospective Finnish cohort study. *Dev Med Child Neurol* 53:48–54
25. Moster D, Lie RT, Markestad T (2008) Long-term medical and social consequences of preterm birth. *N Engl J Med* 359:262–273
26. Papile L, Burstein J, Burstein R, Incidence KH (1978) Evolution of subependymal and intraventricular hemorrhage. A study of infants with birth weight less than 1500 grams. *J Pediatr* 92:529–534
27. Park HW, Yoon HK, Han SB, Lee BS, Sung IY, Kim KS, Kim EA (2014) Brain MRI measurements at a term-equivalent age and their relationship to neurodevelopmental outcomes. *AJNR Am J Neuroradiol* 35:599–603
28. Patra K, Wilson-Costello D, Taylor HG, Mercuri-Minich N, Hack M (2006) Grades I-II intraventricular hemorrhage in extremely low birth weight infants: effects on neurodevelopment. *J Pediatr* 149:169–173
29. Rutherford MA, Supramaniam V, Ederies A, Chew A, Bassi L, Groppo M, Anjari M, Counsell S, Ramenghi LA (2010) Magnetic resonance imaging of white matter diseases of prematurity. *Neuroradiology* 52:505–521
30. Saigal S, Doyle LW (2008) An overview of mortality and sequelae of preterm birth from infancy to adulthood. *Lancet* 371:261–269
31. Sirin S, Goericke SL, Huening BM, Stein A, Kinner S, Felderhoff-Mueser U, Schweiger B (2015) Evaluation of 100 brain examinations using a 3 Tesla MR-compatible incubator-safety, handling, and image quality. *Neuroradiology* 55:1241–1249
32. Song J, Xu F, Wang L, Gao L, Guo J, Xia L, Zhang Y, Zhou W, Wang X, Zhu C (2015) Early amplitude-integrated electroencephalography predicts brain injury and neurological outcome in very preterm infants. *Sci Rep* 5:13810
33. Tolner EA, Sheikh A, Yukin AY, Kaila K, Kanold PO (2012) Subplate neurons promote spindle bursts and thalamocortical patterning in the neonatal rat somatosensory cortex. *J Neurosci* 32:692–702
34. van Kooij BJ, de Vries LS, Ball G, van Haastert IC, Benders MJ, Groenendaal F, Counsell SJ (2012) Neonatal tract-based spatial statistics findings and outcome in preterm infants. *AJNR Am J Neuroradiol* 33:188–194
35. Van't Hooft J, van der Lee JH, Opmeer BC, Aarnoudse-Moens CS, Leenders AG, Mol BW, de Haan TR (2015) Predicting developmental outcomes in premature infants by term equivalent MRI: systematic review and meta-analysis. *Syst Rev* 4:71
36. Wikstrom S, Ley D, Hansen-Pupp I et al (2008) Early amplitude-integrated EEG correlates with cord TNF-alpha and brain injury in very preterm infants. *Acta Paediatr* 97:915–919
37. Wikström S, Pupp IH, Rosén I, Norman E, Fellman V, Ley D, Hellström-Westas L (2012) Early single-channel aEEG/EEG predicts outcome in very preterm infants. *Acta Paediatr* 101:719–726
38. Woodward LJ, Clark CA, Bora S, Inder TE (2012) Neonatal white matter abnormalities an important predictor of neurocognitive outcome for very preterm children. *PLoS One* 7:e51879
39. Zayek MM, Benjamin JT, Maertens P, Trimm RF, Lal CV, Eyal FG (2012) Cerebellar hemorrhage: a major morbidity in extremely preterm infants. *J Perinatol* 32:699–704

Affiliations

Britta Hüning¹ · Tobias Storbeck¹  · Nora Bruns¹ · Frauke Dransfeld¹ · Julia Hobrecht¹ · Julia Karpienski¹ · Selma Sirin² · Bernd Schweiger² · Christel Weiss³ · Ursula Felderhoff-Müser¹ · Hanna Müller^{1,4}

¹ Department of Pediatrics I, Neonatology, Pediatric Intensive Care, Pediatric Neurology, University Hospital Essen, University Duisburg-Essen, Hufelandstr. 55, 45147 Essen, Germany

² Institute of Diagnostic and Interventional Radiology and Neuroradiology, University Hospital Essen, University Duisburg-Essen, Hufelandstr. 55, 45147 Essen, Germany

³ Department of Medical Statistics and Biomathematics, University Hospital Mannheim, University of Heidelberg, Ludolf-Krehl-Straße 13-17, 68167 Mannheim, Germany

⁴ Division of Neonatology and Pediatric Intensive Care, Department of Pediatrics and Adolescent Medicine, Friedrich-Alexander-University of Erlangen-Nürnberg, Loschgestr. 15, 91054 Erlangen, Germany