Royal Jelly alleviates sperm toxicity and improves in vitro fertilization outcome in Stanozolol-treated mice

Ali Shalizar Jalali¹ Ph.D., Gholamreza Najafi¹ Ph.D., Mohammadreza Hosseinchi² Ph.D., Ashkan Sedighnia² D.V.M.

- 1. Department of Basic Sciences, Faculty of Veterinary Medicine, Urmia University, Urmia, Iran.
- 2. Department of Basic Sciences, Faculty of Veterinary Medicine, Urmia Branch, Islamic Azad University, Urmia, Iran.

Corresponding Author:

Ali Shalizar Jalali, Histology and Embryology Research Laboratories, Department of Basic Sciences, Faculty of Veterinary Medicine, University of Urmia, Urmia, Iran.

Email: ali_shalizar@yahoo.com, a.shalizar@urmia.ac.ir Tel: (+98) 44 32770508

Received: 21 April 2014 Revised: 2 September 2014 Accepted: 14 September 2014

Abstract

Background: Stanozolol (ST) is a synthetic anabolic-androgenic steroid often abused by athletes. An increasing body of evidence points towards the role of ST misuses in the pathogenesis of a wide range of adverse effects including reprotoxicity.

Objective: The aim of this study was to analyze the possible reproprotective effect of royal jelly (RJ) as an efficient antioxidant in ST-treated mice.

Materials and Methods: Adult male mice were divided into four groups (n=5). Two groups of mice received ST (4.6 mg/kg/day) via gavage for 35 days. RJ was given orally to one of these groups at the dose level of 100 mg/kg body weight per day synchronously. Untreated control group and RJ-only treated group were also included. Epididymal sperm characteristics and in vitro fertilizing capacity were evaluated after 35 days.

Results: ST treatment caused a significant (p<0.05) decrease in sperm count and motility and fertilization rate along with poor blastocyst formation and increased sperm DNA damage. Moreover, the incidence of apoptosis and abnormality in spermatozoa was significantly (p<0.05) higher in ST-exposed mice than those of control. The above-mentioned parameters were restored to near normal level by RJ co-administration.

Conclusion: Data from the current study suggest that RJ has a potential reproprotective action against ST-induced reproductive toxicity in mice. However, clinical studies are warranted to investigate such an effect in human subjects.

Key words: Royal jelly, Stanozolol, Embryo development, Sperm, Apoptosis.

Introduction

idespread abuse of anabolicandrogenic steroids (AASs) has caused great concern because of the large adverse systemic and psychological effects of these compounds (1). There is evidence that 3-12% and 1-2% of adolescent males and females living in the Western world admit to the former or present non-medical use of AASs, respectively (2). Despite the use of AASs being prohibited in the organized sports, their abuse is also found in over 50% of positive doping cases (3).

Although, AASs have established their efficacy in treating anemias, osteoporosis, muscle-wasting conditions and AIDS-related cachexia, a growing body of evidence indicates that supraphysiological doses of AASs are associated with psychiatric, cardiovascular, hepatic, endocrine and reproductive disorders (4-11). Consistent with

these reports, it has been proven that stanozolol (ST) as an active nutritional 17α -alkylated AAS causes endocrine system dysfunction and reproductive toxicities in humans and experimental animals (12-14).

On the other hand, accumulating evidence demonstrates the effectiveness of natural remedies with antioxidant and inflammatory activities against drug-induced reproductive toxicities (15-17). Royal jelly (RJ) a secretion product of the cephalic glands of worker honeybees, is a highly efficient antioxidant and possesses prominent free radical scavenging property Moreover, multiple independent studies have emphasized that in addition to the antioxidant action, RJ has pleiotropic effects, including its beneficial antitumor, antibiotic, immunomodulatory and anti-inflammatory activities (20-23).

Although previous reports have indicated that RJ has significant positive effects on the

reproductive system and fertility, less attention has been directed towards disclosing its potential in protection against drug-induced sperm apoptosis and embryo toxicity (24, 25). In line with that, the objective of this study was to elucidate the possible repro-protective effect of RJ against reproductive toxicity caused by ST exposure in mice.

Materials and methods

Animals

In this experimental study, 20 healthy adult male Naval Medical Research Institute (NMRI) mice, weighing 23±1.1 gr, were obtained from the Animal House, Faculty of Veterinary Medicine, Urmia University, Urmia, Iran. The animals were placed in clean polycarbonate cages in a specific pathogen-free and wellventilated room. Animal room temperature and relative humidity controls were set at 22±2°C and 50±10%, respectively. Lighting was controlled to give 12 hr light and dark cycles. The animals were supplied with standard laboratory chow and tap water ad throughout the experiment. experimental procedures were carried out in accordance with international guidelines for care and use of laboratory animals and approved by the Ethical Committee of Urmia University.

Treatment

After 1-week acclimatization, the mice were randomly assigned to four equal groups each comprising five animals and treated orally for 35 days as follows: 1) untreated control, 2) treated with ST (4.6 mg/kg/day), 3) treated with RJ alone (100 mg/kg/day) and 4) treated with RJ (100 mg/kg/day)+ ST (4.6 mg/kg/day). The protocol for this study, including doses and duration of treatment for ST and RJ, were all designed according to previous studies (26, 27).

Sampling

Animals were euthanized following anesthesia with a mixture of ketamine (45 mg/kg; IP) and xylazine (35 mg/kg; IP) 24 hr after the final treatment. A vertical midline lower abdominal incision was made and epididymides were carefully dissected out and cleaned of adhering connective tissue under a 20-time magnification provided by a stereo zoom microscope (Model TL2, Olympus Co., Tokyo, Japan).

Sperm characteristics

Epididymal sperms were collected by chopping one caudal epididymis in 1 ml of human tubular fluid (HTF) solution and incubated for 10 minutes at 37°C in an atmosphere of 5% CO₂ incubator to allow sperm to swim out of the epididymal tubules. In order to assess the sperm motility, one drop of sperm suspension was placed on a microscope slide, and a cover slip was placed over the droplet. At least 10 microscopic fields were observed at 400x magnification using a phase contrast microscope, and immotile sperms percentages were calculated (28).

The epididymal sperm counts were obtained by the standard hemocytometric method as described previously (29). Briefly, after dilution of epididymal sperm to 1:20 in HTF medium, approximately 10 µl of this diluted specimen was transferred to each of the counting chambers of the hemocytometer, which was allowed to stand for 5 minutes in a humid chamber to prevent drying. The cells sedimented during this time and were counted with a light microscope at 400x. The sperm count was expressed as number of sperm per milliliter.

Acridine orange (AO) staining was used to assess the cauda epididymal sperm DNA denaturation. For the analysis of sperm DNA integrity with fluorescence microscopy, thick smears were fixed in Carnoy's fixative (methanol: acetic acid 1: 3) for at least 2 hours. The slides were stained for 5 minutes and gently rinsed with deionized water. 200 sperms were evaluated and sperm heads with denatured chromatin displayed an orange-red fluorescence when compared to those with intact chromatin which emitted fluorescence (30).

Evaluation of sperm abnormalities was performed as described previously (31). Sperm smears were prepared on clean and slides, allowed to air-dry grease free overnight, stained with 1% eosin-Y/5% nigrosin and examined at 400x magnification morphological abnormalities. Teratozoospermia index (TZI) is defined as the number of abnormalities present per abnormal spermatozoon. Each abnormal four spermatozoon can have one to abnormalities, including head, neck/midpiece and tail defects or presence of cytoplasmic residues. The spermatozoa are recorded as normal or abnormal and distributed into specific groups (head, neck/midpiece and tail defects or cytoplasmic residues groups). The total number of abnormalities is then added together and divided by the number of abnormal spermatozoa (32).

Quantification of sperm apoptosis

Phosphatidylserine (PS) externalization following lipid remodeling of the sperm plasma membrane is a primary feature of apoptosis (33). To detect PS translocation, the Annexin-V FITC Apoptosis Detection Kit was used (BD Biosciences, Pharmingen, San Diego, USA). Annexin V, an anticoagulant protein, binds outwardly exposed PS with high affinity in a calcium-dependent manner (34). To perform this assay semen samples containing 1x10⁶ spermatozoa were centrifuged at 5000 rpm for 6 min and resuspended in equal volume of HEPES-buffered saline. Semen suspension was mixed with 100 µl annexin-V/fluorescein isothiocyanate solution and incubated for 15 min at room temperature. Staining with annexin V was checked under fluorescent microscope using 488 nm wave-length filter. Sperm with disordered membrane exhibited green fluorescence, whilst live sperm was unstained. Apoptotic index (AI) was defined as the number of apoptotic annexin V-positive sperm cells per 100 spermatozoa (35)

Ovulation induction and oocyte collection

To induce superovulation, female mice were injected intraperitoneally with 7.5 IU of pregnant mare's serum gonadotropin (PMSG, Folligon, the Netherlands) and 7.5 IU of human chorionic gonadotropin (hCG, Folligon, the Netherlands) 48 hr later (36). 14 hr after hCG administration, females were sacrificed by cervical dislocation following anesthesia with ketamine (75 mg/kg; IP). Their oviducts immediately excised and placed in Petri dishes containing HTF medium. Using a microscope (Model TL2, stereo zoom Olympus Co., Tokyo, Japan), the ampullary portion was found and oocytes were removed.

In vitro fertilization

Spermatozoa were derived from cauda epididymis as described earlier and preincubated for 1 hour in HTF medium at 37°C in an atmosphere of 5% CO₂ to ensure capacitation. A volume of 0.1 mL of sperm suspension was introduced into 0.9 mL

fertilization drop of oocytes-containing HTF medium. For each animal, a total of 20 oocytes were divided into 10 drops. After six hours of incubation at 37°C under 5% CO₂, the cumulus cell free fertilized oocytes were transferred to fresh drops of HTF medium for culture of embryos. All fertilization steps and embryo culture were carried out under detoxified mineral oil (37).

Microscopic evaluations

24 hr after insemination, oocytes were evaluated via an inverted microscope under 200x magnifications and the percentage of oocytes with 2 pronuclei was recorded to determine in vitro fertilization success rate (ISR) (38). Blastulation rate (BD) and hatching rate (HR) were calculated by determining the number of embryos that had reached the blastocyst development stage and the number of fully hatched blastocysts after 72 hr incubation, respectively (39, 40).

Statistical analysis

The data were expressed as mean±SE. The variables were analyzed by one-way analysis of variance followed by Tukey test for post hoc comparisons using Statistical Package for the Social Sciences, version 18.0, SPSS Inc., Chicago, Illinois, USA. The statistical significance level was set at p<0.05.

Results

Epididymal sperm parameters

Table I shows the effect of ST and RJ epididymal treatment on characteristics. As it is clear from the table, epididymal sperm concentration and motility were significantly lower in mice treated with ST in comparison to control and RJ alone animals. Fascinatingly, administration of RJ to ST-treated mice resulted in a nearly complete reversal of the ST-induced decreases in epididymal sperm count and motility to the normal values. The results of AO staining showed that the mean percentage spermatozoa with DNA damage increased significantly in ST-treated mice compared to control mice. Interestingly, administration of RJ in combination with ST markedly impeded the ST-induced increase in the epididymal sperm DNA damage (Table I). In the mice subjected to ST treatment, a statistically significant elevation of TZI value

was observed as compared to control mice, whereas RJ treatment along with ST provided marked normalization in the TZI value when compared to the ST-only treated group (Table I).

Sperm apoptosis

Figure 1 represents data concerning sperm cell apoptosis in all experimental groups. As expected, AI was significantly higher in the ST group versus the control and RJ alone groups, whilst RJ co-administration substantially reduced AI as compared to the ST group non-treated with RJ.

In vitro fertilization outcome

Figure 2 compares ISR among the four experimental groups. The proportion of

fertilized oocytes to inseminated oocytes was significantly lower in ST-only treated mice than in the control group. Co-treatment with RJ resulted in a significant improvement in this parameter compared to the ST alone group. The effects of different treatments on BD are depicted in Figure 3. The proportion of embryos that became blastocysts in ST alone group was significantly lower than that in the control group. Mice treated simultaneously exhibited amelioration of STinduced embryo toxicity. Figure 4 summarizes the effects of ST and RJ on HR. The rate of completely hatched blastocysts significantly smaller in ST-received mice compared to that in the controls, while this ratio was nearly restored to control levels by RJ co-administration.

Table I. Effect of stanozolol and royal jelly treatment on epididymal sperm characteristics

	Control	ST	RJ	ST + RJ
Sperm count (10 ⁶ /ml)	38.06 ± 1.01	23.66 ± 1.45^{a}	42.00 ± 2.30^{b}	34.99 ± 2.15^{b}
Immotile sperms (%)	8.66 ± 0.88	18.66 ± 0.88^{a}	9.00 ± 0.57^{b}	13.00 ± 1.52^{b}
Positive AO staining (%)	16.33 ± 0.88	24.33 ± 0.88^{a}	15.66 ± 0.88^{b}	18.66 ± 0.88^{b}
TZI	1.16 ± 0.07	1.90 ± 0.05^{a}	1.20 ± 0.07^{b}	1.41 ± 0.02^{ab}
ST: Stanozolol	RJ: Royal jelly	AO: Acridine orange	TZI: Teratozoospermia index.	

The values are expressed as mean \pm SEM (n= 5).

^b Significant differences as compared with the stanozolol group at p<0.05.

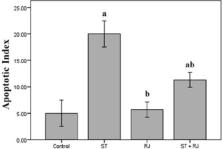

Figure 1. Effect of stanozolol and royal jelly treatment on sperm apoptosis in mature male mice. Histogram represents apoptotic index expressed as apoptotic sperm cells per 100 spermatozoa.

ST, Stanozolol; RJ, Royal jelly. The values are expressed as mean±SEM (n= 5).

^ap<0.05 versus control group. ^bp<0.05 versus stanozolol group.

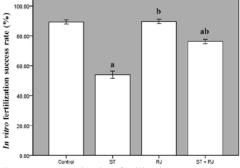

Figure 2. Effect of stanozolol and royal jelly treatment on in vitro fertilization success rate. ST, Stanozolol; RJ, Royal jelly. The values are expressed as mean±SEM (n= 5).

^a p<0.05 versus control group.

^bp<0.05 versus stanozolol group.

^a Significant differences as compared with the control group at p<0.05.

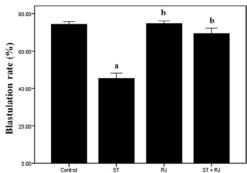

Figure 3. Effect of stanozolol and royal jelly treatment on the rate of blastulation. ST, Stanozolol; RJ, Royal jelly. The values are expressed as mean±SEM (n= 5). ^a p<0.05 versus control group. ^b p<0.05 versus stanozolol group.

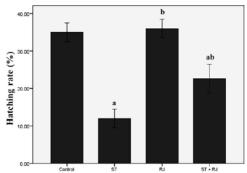

Figure 4. Effect of stanozolol and royal jelly treatment on the rate of blastocyst hatching. ST, Stanozolol; RJ, Royal jelly. The values are expressed as mean \pm SEM (n= 5). ^ap<0.05 versus control group . ^bp<0.05 versus stanozolol group.

Discussion

The abuse of AASs has been the focus of researches worldwide, since these compounds administration is often associated with various dose- and time-dependent side effects including male reproductive health deterioration (41). Although the precise pathological mechanism underlying AASsinduced male reproductive toxicities have not yet been completely elucidated, AASs have been found to induce hypogonadotrophic hypogonadism coupled with decreased total and free testosterone circulating levels via the hypothalamic-pituitaryalterations in gonadal axis (42, 43). In the present study, male mice exposed to ST showed impaired sperm parameters. These results confirm and extend previous data which have demonstrated that AASs induce severe azoospermia and oligospermia and are spermatotoxic (44, 45).

It is well known that spermatogenesis is a highly complicated process in which immature male germ cells (MGCs) differentiate into mature spermatozoa (46). Sertoli cell as a specialized somatic cell play a pivotal role in survival, proliferation and maturation of MGCs (47). Moreover, AASs have been reported to marked depressions of induce serum testosterone and sex hormone-binding globulin through androgenic receptors occupation (48). Therefore, spermiogenesis failure in the ST-treated mice may be explained by the disruption of testosteronedependent attachment of MGCs to Sertoli cells.

On the other hand, it has been clearly described that ST administration provokes mitochondriopathy, resulting in an enhanced generation of reactive oxygen species (ROS) and a state of oxidative stress (OS) (49). There is overwhelming evidence that OS can cause sperm dysfunction through different mechanisms which include lipid peroxidation of the sperm plasma membrane, impairment of sperm motility and morphology and induction of high frequencies of single and double DNA strand breaks (50, 51). Further, the existing literature indicates that OSinduced sperm DNA damage accelerates the process of germ cell apoptosis leading to the in sperm concentrations Supporting these facts, our findings suggest that ST treatment causes high levels of DNA damage and apoptosis in spermatozoa via mechanisms that may be mediated by OS. Previous reports point to the possible relationship between seminal oxidative stress and defective embryo development and retardation of embryo growth (53, 54).

In addition, it has been demonstrated that sperm DNA damage leads to decreased fertilization rates and/or embryo cleavage (55). In light of the fact that structurally abnormal spermatozoa are the major source of ROS production in semen, ISR, BD and HR reduction in ST-administered mice may be attributed to the injurious effects of ROSproducing damaged spermatozoa during in vitro insemination of oocytes (56). Recently, there have been increasing interests in the search of potential compounds that are capable of minimizing the chemical-induced reproductive toxicities. Several reports have revealed that RJ possesses a variety of biological activities, including anti-oxidative, anti-inflammatory and repro-protective effects (22, 57, 58).

In the current study, concomitant administration of RJ to ST receiving mice noticeably improved the ST-induced all the negative changes observed in the sperm parameters and embryo development. The protection offered by RJ against reprotoxicity is likely thanks to its ability to inhibit OS by neutralizing ROS as well as its interaction with androgen receptors that are occupied by ST. Similar to our observations, it has been shown that RJ has high antioxidative activity and scavenging ability against free radicals and can help to prevent cisplatin-induced spermiotoxicity in adult male rats (58). In the same concern, it was also found that RJ counteracts "summer infertility" in male rabbits (59).

Our recent study has also revealed that RJ effectively attenuate AASs-induced oxidative injury in mouse testis through restoration of antioxidant defense system (60). Collectively, in investigating the potential protective effects of RJ in OS- mediated reprotoxicity arising as a result of ST administration in mice, RJ through its antioxidant activity provides a significant protective effect against sperm impairment and embryo toxicity. Further studies will be required to assess the applicability of RJ in clinical trials.

Conflict of interest

The authors declare no potential conflicts of interest with respect to the authorship and publication of this article.

References

- Shahidi NT. A review of the chemistry, biological action, and clinical applications of anabolicandrogenic steroids. Clin Ther 2001; 23: 1355-1390.
- 2. Yesalis CE, Bahrke MS. Doping among adolescent athletes. *Clin Endocrinol Metab* 2000; 14: 25-35.
- 3. Yavari A. Abuse of anabolic androgenic steroids. *J Stress Physiol Biochem* 2009; 5: 22-32.
- Pavlatos AM, Fultz O, Monberg MJ, Vootkur A. Review of oxymetholone: a 17α-alkylated anabolicandrogenic steroid. Clin Ther 2001; 23: 789-801.
- Hengge UR, Stocks K, Wiehler H, Faulkner S, Esser S, Lorenz C, et al. Double-blind, randomized, placebo-controlled phase III trial of oxymetholone for the treatment of HIV wasting. AIDS 2003; 28: 699-710
- Hosseinimehr SJ, Zakaryaee V, Froughizadeh M. Oral oxymetholone reduces mortality induced by gamma irradiation in mice through stimulation of hematopoietic cells. *Mol Cell Biochem* 2006; 287: 193-199.
- Dickerman RD, Pertusi RM, Zachariah NY, Dufour DR, McConathy WJ. Anabolic steroid-induced hepatotoxicity: Is it overstated? Clin J Sport Med 1999; 9: 34-39.
- Fineschi V, Baroldi G, Monciotti F, Paglicci Reattelli L, Turillazzi E. Anabolic steroid abuse and cardiac sudden death: a pathologic study. Arch Pathol Lab Med 2001; 125: 253-255.
- Torres-Calleja J, González-Unzaga M, DeCelis-Carrillo R, Calzada-Sánchez L, Pedrón N. Effect of androgenic anabolic steroids on sperm quality and serum hormone levels in adult male bodybuilders. *Life Sci* 2001; 68: 1769-1774.
- Clark AS, Kelton MC, Whitney AC. Chronic administration of anabolic steroids disrupts pubertal onset and estrous cyclicity in rats. *Biol Reprod* 2003; 68: 465-471.
- 11. Hall RC, Hall RC, Champan MJ. Psychiatric complications of anabolic steroid abuse. *Psychosomatics* 2005; 46: 285-290.
- 12. Small M, Beastall GH, Semple CG, Cowan RA, Forbes CD. Alteration of hormone levels in normal males given the anabolic steroid stanozolol. *Clin Endocrinol (Oxf)* 1984; 21: 49-55.
- 13. Whitney AC, Clark AS. Effects of acute stanozolol treatment on puberty in female rats. *Biol Reprod* 2001; 64: 1460-1465.
- 14. Mutalip SSM, Singh GKS, Shah AM, Mohamad M, Mani V, Hussin SN. Histological changes in testes of rats treated with testosterone, nandrolone, and stanozolol. *Iran J Reprod Med* 2013; 11: 653-658.
- Ergüder IB, Çetin R, Devrim E, Kiliçoğlu B, Avci A, Durak I. Effects of cyclosporine on oxidant/antioxidant status in rat ovary tissues: protective role of black grape extract. *Int* Immunopharmacol 2005; 5: 1311-1315.

- 16. Rezvanfar MA, Sadrkhanlou RA, Ahmadi A, Shojaei-Sadee H, Rezvanfar M, Mohammadirad A, et al. Protection of cyclophosphamide-induced toxicity in reproductive tract histology, sperm characteristics, and DNA damage by an herbal source; evidence for role of free-radical toxic stress. Hum Exp Toxicol 2008; 27: 901-910.
- 17. Sato K, Sueoka K, Tanigaki R, Tajima H, Nakabayashi A, Yoshimura Y, et al. Green tea extracts attenuate doxorubicin-induced spermatogenic disorders in conjunction with higher telomerase activity in mice. J Assist Reprod Genet 2010: 27: 501-508.
- 18. El-Nekeety AA, El-Kholy W, Abbas NF, Ebaid A, Amra HA, Abdel-Wahhab AA. Efficacy of royal jelly against the oxidative stress of fumonisin in rats. *Toxicon* 2007; 50: 256–269.
- Guo H, Ekusa A, Iwai K, Yonekura M, Takahata Y, Morimatsu F. Royal jelly peptides inhibit lipid peroxidation in vitro and in vivo. *J Nutr Sci Vitaminol* (*Tokyo*) 2008; 54: 191-195.
- Sver L, Orsolic N, Tadic Z, Njari B, Valpotic I. A royal jelly as a new potential immunomodulator in rats and mice. Comp Immunol Microbial Infect Dis 1996; 19: 31-38.
- Fujiwara S, Imai J, Fujiwara M, Yaeshima T, Kawashima T, Kobayashi K. A potent antibacterial protein in royal jelly. Purification and determination of the primary structure of royalisin. *Peptides* 2004; 25: 919-928.
- 22. Kohno K, Okamoto I, Sano O, Arai N, Iwaki K, Ikeda M, et al. Royal jelly inhibits the production of proinflammatory cytokines by activated macrophages. *Biosci Biotechnol Biochem* 2004; 68: 138-145.
- 23. Oršolić N, Terzić S, Šver L, Bašić I. Honeybee products in prevention and/or therapy of murine transplantable tumours. *J Sci Food Agric* 2005; 85: 363-370.
- 24. Kato A, Onodera M, Ishijima Y. Effect of royal jelly on development of genital organ in male mice. *J Tokyo Vet Anim Sci* 1988; 35: 1-4.
- 25. Abdelhafiz AT, Muhamad JA. Midcycle pericoital intravaginal bee honey and royal jelly for male factor infertility. *Int J Gynaecol Obstet* 2008; 101: 146-149.
- 26. Lionikas A, Blizard DA. Diverse effects of stanozolol in C57BL/6J and A/J mouse strains. *Eur J Appl Physiol* 2008; 103: 333-341.
- 27. Silici S, Ekmekcioglu O, Eraslan G, Demirtas A. Antioxidative effect of royal jelly in cisplatin-induced testes damage. *Urology* 2009; 74: 545-551.
- 28. Selvakumar E, Prahalathan C, Sudharsan PT, Varalakshmi P. Chemoprotective effect of lipoic acid against cyclophosphamide-induced changes in the rat sperm. *Toxicology* 2006; 217: 71-78.
- 29. Zambrano E, Rodriguez-Gonzalez GL, Guzman C, Garcia-Becerra R, Boeck L, Menjivar M, et al. 2005. A maternal low protein diet during pregnancy and lactation in the rat impairs male reproductive development. J Physiol 2005; 563: 275-284.
- Erenpreiss J, Bars J, Lipatnikova V, Erenpreisa J, Zalkalns J. 2001. Comprative study of cytochemical tests for sperm chromatin integrity. *J Androl* 2001; 22; 45-53.
- 31. Wyrobek AJ, Gordon LA, Burkhart JG, Francis MW, Kapp RW Jr, Letz G, et al. An evaluation of the mouse sperm morphology test and other sperm tests in nonhuman mammals. A report of the US

- environmental protection agency gene-tox program. *Mutat Res* 1983; 115: 1-72.
- 32. Menkveld R, Wong WY, Lombard CJ, Wetzels AM, Thomas CM, Merkus HM, et al. Semen parameters, including WHO and strict criteria morphology, in a fertile and subfertile population: an effort towards standardization of in-vivo thresholds. *Hum Reprod* 2001; 16: 1165-1171.
- 33. Wu Y, Tibrewal N, Birge RB. Phosphatidylserine recognition by phagocytes: a view to a kill. *Trends Cell Biol* 2006; 16: 189-197.
- 34. Van Heerde WL, de Groot PG, Reutelingsperger CP. The complexity of the phospholipid binding protein Annexin V. *Thromb Haemost* 1995; 73: 172-179.
- 35. Mahfouz RZ, Sharma RK, Said TM, Erenpreiss J, Agarwal A. Association of sperm apoptosis and DNA ploidy with sperm chromatin quality in human spermatozoa. Fertil Steril 2009; 91: 1110-1118.
- Byers SL, Payson SJ, Taft RA. Performance of ten inbred mouse strains following assisted reproductive technologies (ARTs). *Theriogenology* 2006; 65: 1716-1726.
- 37. González R, Ruiz-León Y, Gomendio M, Roldan ER. The effect of glucocorticoids on mouse oocyte in vitro maturation and subsequent fertilization and embryo development. *Toxicol In vitro* 2010; 24: 108-115.
- Kaki T, Sofikitis N. Effects of unilateral cryptorchidism on contralateral epididymal sperm quality, quantity and fertilizing capacity. Yonago Acta Med 1999; 42: 79-86.
- 39. Wang X, Falcone T, Attaran M, Goldberg JM, Agarwal A, Sharma RK. Vitamin C and Vitamin E supplementation reduce oxidative stress-induced embryo toxicity and improve the blastocyst development rate. Fertil steril 2002; 78: 1272-1277.
- Chailert C, Sanmee U, Piromlertamorn W, Samchimchom S, Vutyavanich T. Effects of partial or complete laser-assisted hatching on the hatching of mouse blastocysts and their cell numbers. Reprod Biol Endocrinol 2013; 11: 21.
- Bahrke MS, Yesalis CE. Abuse of anabolic androgenic steroids and related substances in sport and exercise. Curr opin pharmacol 2004; 4: 614-620.
- Feinberg MJ, Lumia AR, McGinnis MY. The effect of anabolicandrogenic steroids on sexual behavior and reproductive tissues in male rats. *Physiol Behav* 1997; 62: 23–30.
- 43. Takahashi M, Tatsugi Y, Kohno T. Endocrinological and pathological effects of anabolic-androgenic steroid in male rats. *Endocr J* 2004; 51: 425-434.
- 44. Torres-Calleja J, González-Unzaga M, DeCelis-Carrillo R, Calzada-Sánchez L, Pedrón N. Effect of androgenic anabolic steroids on sperm quality and serum hormone levels in adult male bodybuilders. *Life Sci* 2001; 68: 1769-1774.
- 45. Karila T, Hovatta O, Seppala T. Concomitant abuse of anabolic androgenic steroids and human chorionic gonadotrophin impairs spermatogenesis in power athletes. *Int J Sports Med* 2004; 25: 257-263.
- 46. Hess RA, Cooke PS, Hofmann MC, Murphy KM. Mechanistic insights into the regulation of the spermatogonial stem cell niche. *Cell Cycle* 2006; 5: 1164-1170.
- 47. Mruk, DD, Cheng, CY. Sertoli-Sertoli and Sertoligerm cell interactions and their significance in germ cell movement in the seminiferous epithelium during spermatogenesis. *Endocr Rev* 2004; 25: 747–806.

- 48. Sader MA, Griffiths KA, McCredie RJ, Handelsman DJ, Celermajer DS. Androgenic anabolic steroids and arterial structure and function in male bodybuilders. *J Am Coll Cardiol* 2001; 37: 224-230.
- 49. Pey A, Saborido A, Blazquez I, Delgado J, Megias A. Effects of prolonged stanozolol treatment on antioxidant enzyme activities, oxidative stress markers, and heat shock protein HSP72 levels in rat liver. J Steroid Biochem Mol Biol 2003; 87: 269-277.
- 50. Agarwal A, Makker K, Sharma R. Clinical relevance of oxidative stress in male factor infertility: an update. *Am J Reprod Immunol* 2008; 59: 2-11.
- 51. Agarwal A, Sharma RK, Desai NR, Prabakaran S, Tavares A, Sabanegh E. Role of oxidative stress in pathogenesis of varicocele and infertility. *Urology* 2009; 73: 461-469.
- 52. Agarwal A, Saleh RA, Bedaiwy MA. Role of reactive oxygen species in the pathophysiology of human reproduction. *Fertil Steril* 2003; 79: 829-843.
- 53. Virro MR, Larson-Cook KL, Evenson DP. Sperm chromatin structure assay (SCSA®) related to blastocyst rate, pregnancy rate and spontaneous abortion in IVF and ICSI cycles. Fertil Steril 2004; 8: 1289-1295.

- 54. Agarwal A, Sharma RK, Nallella KP, Thomas AJ Jr, Alvarez JG, Sikka SC. Reactive oxygen species as an independent marker of male factor infertility. *Fertil* Steril 2006: 86: 878-885.
- 55. Collins JA, Barnhart KT, Schlegel PN. Do sperm DNA fragmentation tests predict pregnancy with in vitro fertilization? *Fertil Steril* 2008; 89: 823-831.
- 56. Gil-Guzman E, Ollero M, Lopez MC, Sharma RK, Alvarez JG, Thomas AJ Jr, et al. Differential production of reactive oxygen species by subsets of human spermatozoa at different stages of maturation. *Hum Reprod* 2001; 16: 1922-1930.
- 57. Nagai T, Inoue R. Preparation and the functional properties of water extract and alkaline extract of royal jelly. *Food Chem* 2004; 84: 181-186.
- 58. Silici S, Ekmekcioglu O, Eraslan G, Demirtas A. Antioxidative effect of royal jelly in cisplatin-induced testes damage. *Urology* 2009; 74: 545-551.
- 59. Elnagar SA. Royal jelly counteracts bucks' "summer infertility". *Anim Reprod Sci* 2010; 121: 174-180.
- Najafi G, Nejati V, Jalali AS, Zahmatkesh E. Protective role of royal jelly in oxymetholone-induced oxidative injury in mouse testis. *Iran J Toxicol* 2014; 8: 1073-1080.