

Teaching NeuroImage: Acute Onset Gait Instability and Lateropulsion Secondary to Cerebellar Vermis Stroke

Galina Gheihman, MD, Jacob Yomtoob, MD, and Anand Viswanathan, MD, PhD

Neurology® 2023;100:259-260. doi:10.1212/WNL.0000000000201557

Correspondence

Dr. Gheihman
ggheihman@partners.org

Figure Right Cerebellar Vermis Stroke Causing Acute Onset Gait Instability and Right-Sided Lateropulsion



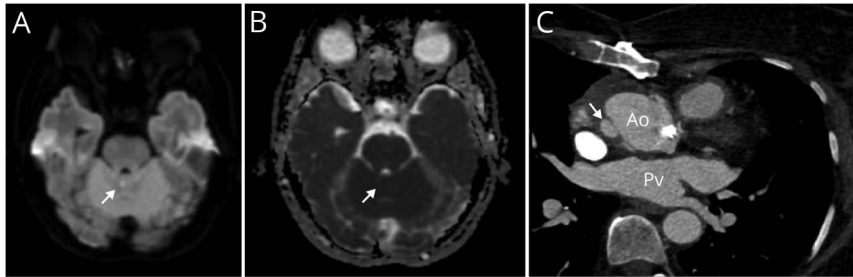

Axial brain MRI demonstrates diffusion restriction (A) with apparent diffusion coefficient correlate (B) in the right superior vermis (arrows), consistent with acute ischemic infarct. Chest CT angiography (C) reveals a 12 × 7 mm contrast outpouching (arrow) arising from the lateral wall of the aorta at the proximal graft anastomosis, consistent with pseudoaneurysm. Ao = ascending aorta; Pv = pulmonary vein.

Case Description

A 65-year-old woman with hypertension, hyperlipidemia, ascending aortic aneurysm repair and valve replacement, and periprocedural atrial fibrillation (not on anticoagulation) presented with sudden-onset imbalance. The patient was on a treadmill when she experienced acute gait instability without vertigo. She held onto the bars to stay midline; otherwise, she leaned rightward. Examination revealed past-pointing and ataxic gait without dysarthria or nystagmus. Brain MRI demonstrated small superior vermis infarct. MRA revealed no significant stenosis. CTA of the chest showed an increase in known aortic pseudoaneurysm (Figure). Such pseudoaneurysms are not known to form thrombi or become embolic sources; she continued aspirin without anticoagulation. Gait instability and vertigo are common presenting signs of cerebellar infarction¹; isolated lateropulsion may be seen in lesions involving the vermis.²

Acknowledgment

We thank the patient for providing consent for us to share this case for teaching purposes.

Study Funding

The authors report no targeted funding.

Disclosure

The authors report no relevant disclosures. Go to [Neurology.org/N](https://www.neurology.org/N) for full disclosures.

Publication History

Received by *Neurology* April 26, 2022. Accepted in final form September 27, 2022. Submitted and externally peer reviewed. The handling editor was Roy Strowd III, MD, Med, MS.

MORE ONLINE

Teaching slides

links.lww.com/WNL/C470

Appendix Authors

Name	Location	Contribution
Galina Gheihman, MD	Department of Neurology, Brigham and Women's Hospital, Boston, MA, USA; Department of Neurology, Massachusetts General Hospital, Boston, MA, USA	Drafting/revision of the manuscript for content, including medical writing for content; major role in the acquisition of data; study concept or design; analysis or interpretation of data
Jacob Yomtoob, MD	Department of Neurology, Brigham and Women's Hospital, Boston, MA, USA; Department of Neurology, Massachusetts General Hospital, Boston, MA, USA	Drafting/revision of the manuscript for content, including medical writing for content; major role in the acquisition of data; study concept or design; analysis or interpretation of data

Appendix (continued)

Name	Location	Contribution
Anand Viswanathan, MD, PhD	Department of Neurology, Massachusetts General Hospital, Boston, MA, USA	Drafting/revision of the manuscript for content, including medical writing for content; major role in the acquisition of data; study concept or design; analysis or interpretation of data

References

1. Wright J, Huang C, Strbian D, Sundararajan S. Diagnosis and management of acute cerebellar infarction. *Stroke*. 2014;45(4):e56-e58.
2. Ye BS, Kim YD, Nam HS, Lee HS, Nam CM, Heo JH. Clinical manifestations of cerebellar infarction according to specific lobular involvement. *Cerebellum*. 2010;9(4):571-579.

Announcing...

Child Neurology: A Case-Based Approach Cases From the Neurology® Resident & Fellow Section

This collaboration between the American Academy of Neurology (AAN) and the Child Neurology Society (CNS) represents a collection of reprinted cases from the past 15 years from the Neurology Resident & Fellow Section.

An invaluable resource for both adult and pediatric neurologists and trainees! FREE download: NPub.org/cnbook

Visit the Neurology® Resident & Fellow Website

Click on Residents & Fellows tab at Neurology.org.

Now offering:

- Neurology Resident & Fellow Editorial team information
- “Search by subcategory” option
- E-Pearl of the Week
- Direct links to Career Planning and AAN Resident & Fellow Pages
- Recently published Resident & Fellow articles
- Commentaries by Editors and Resident & Fellow team members

 Find Neurology Residents & Fellows Section on Facebook: facebook.com/AANResidentsAndFellows

 Follow Neurology on Twitter: @GreenJournal #NeurologyRF

 Find Neurology Residents & Fellows Section on Instagram: @aanbrain #NeurologyRF

Neurology[®]

Teaching NeuroImage: Acute Onset Gait Instability and Lateropulsion Secondary to Cerebellar Vermis Stroke

Galina Gheihman, Jacob Yomtoob and Anand Viswanathan
Neurology 2023;100:259-260 Published Online before print November 4, 2022
DOI 10.1212/WNL.0000000000201557

This information is current as of November 4, 2022

Updated Information & Services	including high resolution figures, can be found at: http://n.neurology.org/content/100/5/259.full
References	This article cites 2 articles, 1 of which you can access for free at: http://n.neurology.org/content/100/5/259.full#ref-list-1
Subspecialty Collections	This article, along with others on similar topics, appears in the following collection(s): All Cerebrovascular disease/Stroke http://n.neurology.org/cgi/collection/all_cerebrovascular_disease_stroke All Education http://n.neurology.org/cgi/collection/all_education Cardiac http://n.neurology.org/cgi/collection/cardiac Embolism http://n.neurology.org/cgi/collection/embolism MRI http://n.neurology.org/cgi/collection/mri
Permissions & Licensing	Information about reproducing this article in parts (figures, tables) or in its entirety can be found online at: http://www.neurology.org/about/about_the_journal#permissions
Reprints	Information about ordering reprints can be found online: http://n.neurology.org/subscribers/advertise

Neurology® is the official journal of the American Academy of Neurology. Published continuously since 1951, it is now a weekly with 48 issues per year. Copyright © 2022 American Academy of Neurology. All rights reserved. Print ISSN: 0028-3878. Online ISSN: 1526-632X.

