

Original Article

The efficacy of preoperative positron emission tomography-computed tomography (PET-CT) for detection of lymph node metastasis in cervical and endometrial cancer: clinical and pathological factors influencing it

Yuya Nogami¹, Kouji Banno^{1,*}, Haruko Irie¹, Miho Iida¹, Iori Kisu¹,
Yohei Masugi², Kyoko Tanaka¹, Eiichiro Tominaga¹, Shigeo Okuda³,
Koji Murakami³, and Daisuke Aoki¹

¹Department of Obstetrics and Gynecology, School of Medicine, Keio University, Tokyo, ²Department of Pathology, School of Medicine, Keio University, Tokyo, and ³Department of Radiology, School of Medicine, Keio University, Tokyo, Japan

*For reprints and all correspondence: Kouji Banno, Department of Obstetrics and Gynecology, School of Medicine, Keio University, Shinanomachi 35 Shinjuku-ku, Tokyo 160-8582, Japan, E-mail: kbanno@z7.keio.jp

Received 31 July 2014; Accepted 24 September 2014

Abstract

Objective: We studied the diagnostic performance of ¹⁸F-fluoro-2-deoxy-D-glucose-positron emission tomography/computed tomography in cervical and endometrial cancers with particular focus on lymph node metastases.

Methods: Seventy patients with cervical cancer and 53 with endometrial cancer were imaged with ¹⁸F-fluoro-2-deoxy-D-glucose-positron emission tomography/computed tomography before lymphadenectomy. We evaluated the diagnostic performance of ¹⁸F-fluoro-2-deoxy-D-glucose-positron emission tomography/computed tomography using the final pathological diagnoses as the golden standard.

Results: We calculated the sensitivity, specificity, positive predictive value and negative predictive value of ¹⁸F-fluoro-2-deoxy-D-glucose-positron emission tomography/computed tomography. In cervical cancer, the results evaluated by cases were 33.3, 92.7, 55.6 and 83.6%, respectively. When evaluated by the area of lymph nodes, the results were 30.6, 98.9, 55.0 and 97.0%, respectively. As for endometrial cancer, the results evaluated by cases were 50.0, 93.9, 40.0 and 95.8%, and by area of lymph nodes, 45.0, 99.4, 64.3 and 98.5%, respectively. The limitation of the efficacy was found out by analyzing it by the region of the lymph node, the size of metastatic node, the historical type of tumor in cervical cancer and the prevalence of lymph node metastasis.

Conclusion: The efficacy of positron emission tomography/computed tomography regarding the detection of lymph node metastasis in cervical and endometrial cancer is not established and has limitations associated with the region of the lymph node, the size of metastasis lesion in lymph node and the pathological type of primary tumor. The indication for the imaging and the interpretation of the results requires consideration for each case by the pretest probability based on the information obtained preoperatively.

Key words: positron-emission tomography, diagnostic imaging, lymphatic metastasis, gynecology, clinical oncology

Introduction

Positron emission tomography (PET) is used in more than 300 institutes in Japan (1) and is becoming common for preoperative examination and diagnosis of recurrence of gynecological cancer. PET-computed tomography (CT), in which PET and CT images are overlaid to improve anatomical accuracy, has also become common. In patients of reproductive age, ¹⁸F-fluoro-2-deoxy-D-glucose (FDG) is taken up by the ureter and ovaries physiologically. PET-CT can discriminate between this uptake and abnormal accumulation in pelvic lymph nodes based on anatomical information in the CT images.

Lymph node metastasis (LNM) is a major factor in treatment planning and prediction of prognosis in gynecological cancer. PET-CT allows precise anatomical and metabolic imaging, but the diagnostic accuracy of PET-CT for LNM has varied among studies (2). For example, Park et al. (3) reported that, the efficacy for endometrial cancer, sensitivity was 69.2% and specificity was 90.3% by region; and Sironi et al. (4) reported that for cervical cancer, sensitivity was 72% and specificity was 99.7% by region. However, in the clinical situation, we could not observe such high efficacies and considered that there would be some factors influencing it.

The efficacy of PET-CT may be overestimated in certain clinical situations, in part because PET evaluates metabolic features of tumor cells and may be influenced by tissue type (5). There may also be differences in diagnostic efficacy among pathological types of cervical cancer. The importance of the amount of tumor tissue in a metastatic lymph node, including micrometastases (MM) and isolated tumor cells (ITCs), is now recognized in many cancers, including gynecological cancer (6). The efficacy of PET-CT may be affected by the size of the target tumor, and thus PET-CT may be limited for the detection of small lesions (4).

In this study, the diagnostic accuracy of PET-CT was examined retrospectively based on the final pathological diagnosis. Clinical information was also used to define approaches that improve preoperative interpretation of PET-CT findings.

Patients and methods

Subjects

The subjects were patients who were diagnosed with cervical or endometrial cancer histopathologically and underwent PET-CT for treatment planning in our department. Data were collected and evaluated retrospectively and sampling was performed consequently. Pelvic and paraaortic systematic lymph node dissection was performed based on the medical indication and the patients' consent. Patients who did not undergo surgery including systemic lymph node dissection in our institute were excluded. In addition, the patients who were included in other clinical trials on LNM were also excluded because the pathological evaluation of LNs was different from usual (6,7).

Since this research was a retrospective study based on existing clinical data, informed consent was not obtained from each participant. Instead, the scheme of our research was disclosed on the website, and by excluding those who refused to participate, the voluntariness of one's participation was guaranteed. The study was conducted with the approval of the ethics committee of our university (approval number: 20130289).

The study included 70 patients with cervical cancer and 53 with endometrial cancer who underwent preoperative PET-CT and surgery including lymph node dissection in the gynecological department of our hospital from September 2012 to March 2014. Patients with a history of sarcoidosis and one patient who could not complete PET-CT due to mental illness were excluded. A flow diagram of the study is shown in Fig. 1. There were no adverse events associated with PET-CT.

The characteristics of the patients are shown in Table 1. For patients with cervical cancer, the mean age was 38.8 ± 8.5 years, the pathological type was mainly squamous cell carcinoma (SCC) (58.6%) and the common FIGO 2008 stage was IB1 (74.3%). For those with endometrial cancer, the mean age was 58.7 ± 11.4 , and the main histological type, grade and stage were endometrioid adenocarcinoma (83.0%), Grades 1 and 2 (30.1% each), and IA (47.2%), respectively.

PET-CT protocol

PET-CT was performed using a Biograph mCT system (Siemens Medical Solutions, Knoxville, TN, USA). The patient received 3.7 MBq/kg FDG and underwent scanning at 60th minute after FDG administration. Data were transferred to an AZE workstation (AZE Ltd, Tokyo, Japan). A PET-CT-positive case was defined as an abnormal FDG uptake in the lymph node region, regardless of the size of the lymph node on CT images, as described in previous studies (8–10). The diagnosis of an abnormal uptake in lymph node region was made by the radiologist, by comparing/observing the higher uptake than the background and the opposite region. With regard to anatomical position, the CT image helped in differentiating peritoneal dissemination from urinary tract or ovary. Regions of positive lymph nodes were recorded to match with dissected tissues, and SUV_{max} was determined in the early and delayed phases. Abnormal FDG uptake in lymph node regions was evaluated by radiologists with experience of >8 years. A retrospective review was performed by a radiologist specialized in nuclear medicine imaging with 28 years' experience and who was blinded to the pathological results.

Surgery

The range of lymph node dissection was based on our institutional criteria. In cervical cancer, cases from Stage IA2–IIB in FIGO clinical staging underwent pelvic lymph node dissection. In endometrial cancer, pelvic and paraaortic lymph node dissection was performed in cases with a high risk of recurrence, >50% myometrial invasion, or a histopathological type of serous, clear cell, Grade 3 endometrioid adenocarcinoma and carcinosarcoma. Intermediate risk cases underwent pelvic lymph node dissection only. Lymph nodes were dissected separately by region (Fig. 2). Pelvic nodes were divided into 13 regions: bilateral common iliac, external iliac, suprainguinal, internal iliac, obturator, parametrial and sacral nodes; and paraaortic nodes were divided into six regions: three columns divided by the right and left edges of the aorta and two rows divided by the height of the inferior mesenteric artery. Matching between dissected tissue and images was performed based on clinical and operative records and images of mapping of dissected nodes, and was reviewed by a certified gynecological oncologist with experience of 21 years.



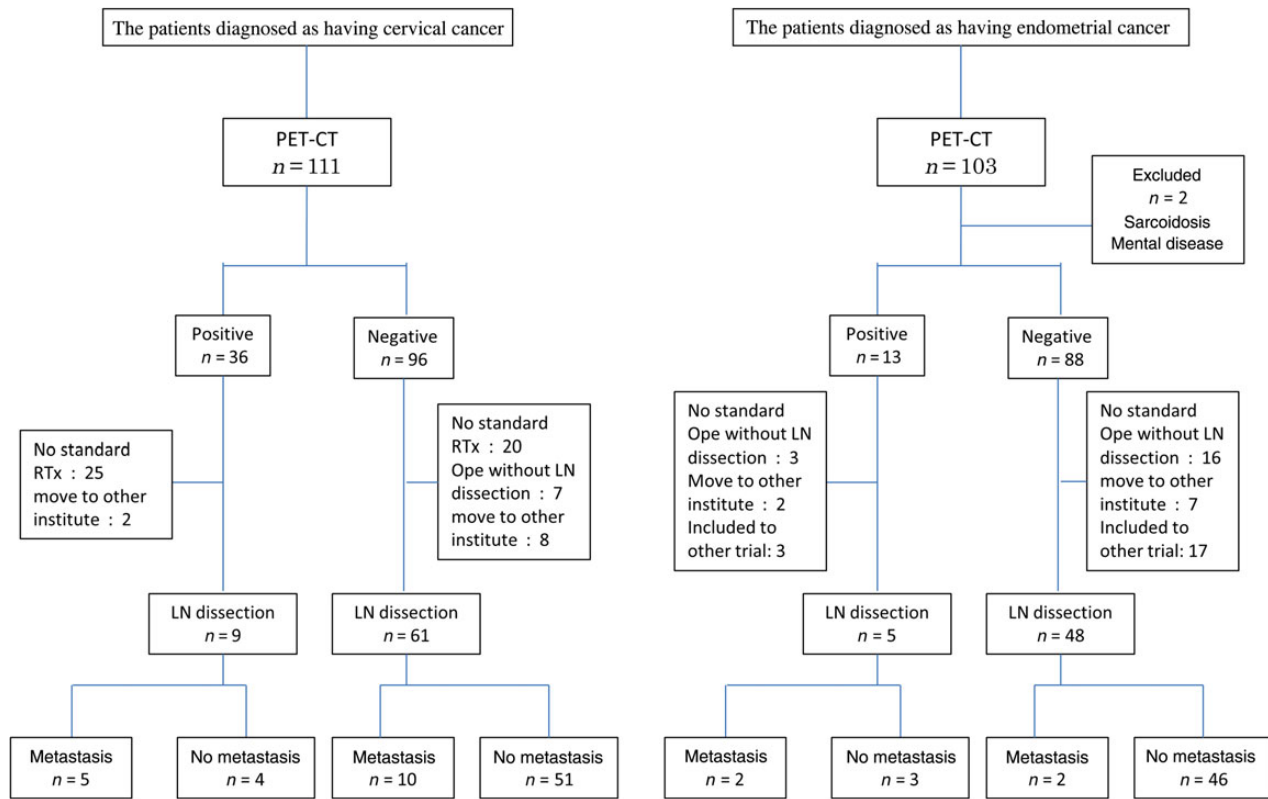

Abbreviation: PET-CT, positron emission tomography – computed tomography / RTx, radiotherapy / Ope, operation / LN, lymph node

Figure 1. The flow diagrams of cases of cervical and endometrial cancers.

Pathological evaluation

Dissected lymph nodes were fixed and stained with hematoxylin and eosin to test for the presence of LNM. Routine pathological evaluation of lymph nodes is usually based on one or two sections (11). Diagnoses were made by two experienced general pathologists and were reviewed retrospectively by one pathologist who was blinded to the PET-CT results with 8 years' experience in gynecological tumor imaging. For each lymph node found to have metastatic tumor, the short axis (SA) of the lymph node and the maximum metastasis diameter (MMD) were measured on the slide. False-positive lymph nodes were also examined to determine the reason for FDG accumulation.

Magnetic resonance imaging (MRI)

MRI findings for myometrial invasion were used to stratify the risk of LNM in endometrial cancer because this information is available to evaluate the PET-CT result preoperatively. MRI is most useful for preoperative depth assessment of MI (12,13). MRI was performed in 38 patients (71.7%) in our hospital and in 14 patients (26.4%) at other institutes. One patient did not undergo MRI. In our institute, pelvic MR examination was performed on a 1.5-T clinical scanner using the following sequence: (i) T_2 -weighted fast spin-echo images (TR/effective TE = 4000/90 msec), (ii) high b -value ($b = 1000 \text{ s/mm}^2$) single-shot echo-planar diffusion-weighted images (TR/TE = 5000/68 ms) and (iii) fat-suppressed 3D- T_1 weighted images (TR/TE = 4.4/2.2 ms) after the administration of gadolinium-based contrast material (0.1 mmol/l per kg of body weight) in cases without contraindication. MRI findings were classified into three groups: (i) no myometrial

invasion, (ii) <50% invasion and (iii) 50% or more invasion. Diagnosis of myometrial invasion was based on disruption or discontinuation of a junctional zone or subendometrial gadolinium enhancement if this procedure was performed. Diagnosis was performed by experienced general radiologists and reviewed retrospectively by one radiologist with 20 years' experience in gynecological imaging, who was blinded to pathological data and PET-CT results.

Statistical analysis

Diagnostic accuracies of PET-CT for detection of LNM were calculated for all cases, for cases of cervical and endometrial cancer, and for different tissue types in cervical cancer. Ninety-five percent confidence intervals were obtained using the Clopper–Pearson (exact) method. Data were analyzed using SPSS (ver. 21, New York, NY, USA).

Results

The MRI findings of myometrial invasion and the periods to surgery from PET-CT are also given in Table 1. The periods did not show significant difference by analysis of variance (ANOVA) between the groups of PET-CT results: true positive, false positive, true negative and false negative.

The diagnostic accuracies of PET-CT for detecting LNM are given in Table 2 by cases and by regions for both cancers, and by tissue type in cervical cancer. We calculated the sensitivity, specificity, accuracy, positive predictive value (PPV), negative predictive value (NPV), likelihood ratio positive (LR+) and likelihood ratio negative (LR-). In the

Table 1. The characteristics of the patients

	Cervical cancer		Endometrial cancer			
Number		70		53		
Age, years mean ± SD		38.8 ± 8.5		58.7 ± 11.4		
Historical type <i>n</i> (%)	Squamous cell carcinoma	41 (58.6%)	Endometrioid adenocarcinoma			
			Grade1	16 (30.1%)		
	Mucinous adenocarcinoma	20 (28.6%)	Grade2	16 (30.1%)		
	Adenosquamous cell carcinoma	2 (2.9%)	Grade3	12 (22.6%)		
	Endometrioid adenocarcinoma	3 (4.3%)	Serous papillary adenocarcinoma	2 (3.8%)		
	Glassy cell carcinoma	2 (2.9%)	Clear cell carcinoma	3 (5.7%)		
	Serous adenocarcinoma	1 (1.4%)	Carcinosarcoma	4 (7.5%)		
	Endometrioid + Undifferentiated	1 (1.4%)				
	Clear cell carcinoma	0 (0%)				
	Undifferentiated	0 (0%)				
FIGO Stage	Included patients	IA1	4 (5.7%)	IA	25 (47.2%)	
		IA2	1 (1.4%)	IB	11 (20.8%)	
		IB1	52 (74.3%)	II	5 (9.4%)	
		IB2	10 (1.4%)	IIIA	4 (7.5%)	
		IIA1	2 (2.9%)	IIIB	2 (3.8%)	
		IIA2	0 (0%)	IIIC1	1 (1.9%)	
		IIB	1 (1.4%)	IIIC2	3 (5.7%)	
				IVA	0 (0%)	
				IVB	2 (3.8%)	
		Excluded patients	IA1	6 (9.7%)		
			IA2	0 (0%)		
			IB1	17 (27.4%)		
			IB2	7 (11.3%)		
			IIA1	7 (11.3%)		
IIA2	2 (3.2%)					
IIB	15 (24.2%)					
IIIA	0 (0%)					
IIIB	5 (8.1%)					
IVA	0 (0%)					
IVB	2 (3.2%)					
Unclassified	1 (1.6%)					
MRI finding of myometrial invasion			a (no invasion)	22 (42.3%)		
			b (1/2>)	11 (21.2%)		
			c (1/2≤)	19 (36.5%)		
Period between PET-CT and surgery (days, mean ± SD)	True positive	37.4 ± 14.9		P = 0.106 by ANOVA		
	False negative	32.7 ± 17.0				
	False positive	43.7 ± 14.7				
	True negative	48.2 ± 23.8				

FIGO, The International Federation of Gynecology and Obstetrics; PET-CT, positron emission tomography-computed tomography; MRI, magnetic resonance imaging.

analysis for cervical cancer, sensitivity and specificity were 33.3 and 92.7% by cases, respectively, and 30.6 and 98.9% by regions. In the analysis for endometrial cancer, sensitivity and specificity were 50.0 and 93.9% by cases, and 45.0 and 99.4% by regions, respectively.

The sensitivities according to pelvic region for both cancers are added and are shown in Fig. 3. No metastatic lymph nodes were detected by PET-CT in the internal iliac and parametrial regions.

The sizes of lymph nodes (short axis) and the MMD according to the PET-CT result are shown in Fig. 4. SA did not show significant difference between PET-CT results, but MMD did. The 14 false-positive lymph nodes showed histiocytic infiltration of sinusoids (*n* = 4),

follicular hyperplasia (*n* = 6), granuloma (*n* = 1), peritoneal dissemination (*n* = 1) and no findings (*n* = 2) (Fig. 5).

Discussion

The efficacy of PET-CT in detecting LNM was less than that reported; therefore, we analyzed the factors that seem to influence this. Considering the theory of PET, first we focused on size and region.

The size of the tumor in the metastatic lymph node, including MM and ITCs, is important in many cancers, including gynecological cancer (6). The efficacy of PET-CT may be affected by the size of the target tumor, as PET cannot detect small lesions. The SA of metastatic lymph

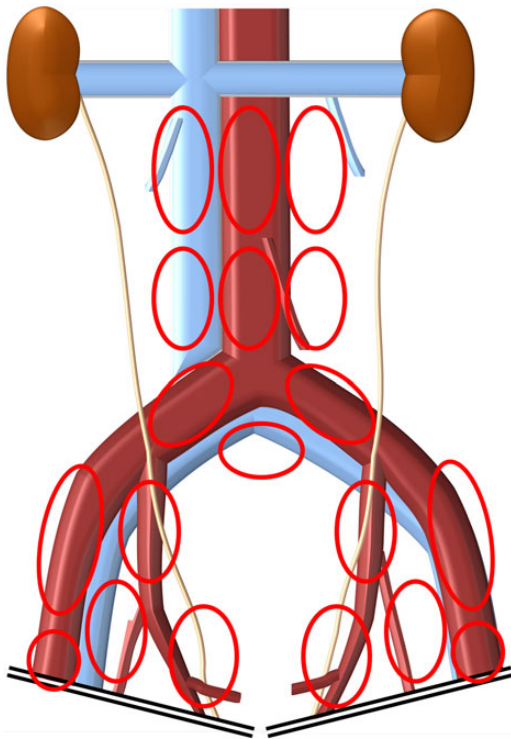

Figure 2. The map of pelvic and paraaortic lymph nodes. Pelvic nodes were divided into 13 regions: bilateral common iliac, external iliac, suprainguinal, internal iliac, obturator, parametrial and sacral nodes; and paraaortic nodes were divided into six regions: three columns divided by the right and left edges of the aorta and two rows divided by the height of the inferior mesenteric artery.

nodes has been used for analysis in cervical cancer (4,14,15), but we focused on the MMD as a measure of tumor size that may be more suitable for PET-CT features. The MMD on the section is not equal to the true maximum diameter of a metastatic lesion but only an approximation; its usefulness has been reported (16). The definitions of MM and ITC are based on the MMD. The MMD of metastasis-positive lymph nodes identified by PET-CT were longer than that of non-identified nodes ($P = 0.017$ by t test). However, the SA did not show a significant difference ($P = 0.17$ by t test). Our study indicates that MMD relates more strongly to PET-CT efficacy than SA.

It seems likely that sensitivity should increase with an increased MMD, but a strong correlation was not found ($OR = 1.091$, $P = 0.024$, by univariate logistic regression). Thus, other factors may also affect the efficacy of PET-CT. The sensitivity was 40.9% in metastatic lymph nodes with MMD >2 mm and 52.9% in those with MMD >5 mm. The sensitivity was 41.7% for metastatic lymph nodes with a short axis >5 mm. The clinical impact of MM or ITCs is unclear in gynecological cancer, but there is a limitation in detecting these lesions by PET-CT.

Differences in the diagnostic sensitivity of PET-CT were observed for lymph nodes in different regions. The sensitivities for the interiliac and parametrial regions were both 0%. These regions are close to the uterus, and thus close to the primary tumor, and FDG accumulation in the primary tumor may hide the abnormal FDG uptake in the LNM. A similar situation was reported in urological cancers (17).

Obturator, interiliac, parametrial and common iliac lymph nodes are frequent regions of cancer metastasis (18,19). In this study also,

these were the frequent regions of metastasis in both cancers. Low sensitivities in these regions would be a problem. The pelvic regions except for the interiliac and parametrial regions showed reasonable sensitivity in endometrial and cervical cancer and the PET-CT result and MMD showed a better correlation (Fig. 3, $OR = 1.194$, $P = 0.011$, by univariate logistic regression). Although these might be classification error of lymph nodes in surgical techniques, these results show that the lymph node region can strongly affect the efficacy of PET-CT.

Next, we analyzed the histopathological tumor type, because the utility of PET is dependent on the metabolic features of tumor cells and might be influenced by the pathological type of the tumor. SUV_{max} of primary tumors differs between SCC and non-SCC (5), but differences in diagnostic efficacy have not been examined. In the current study in a population with a relatively high percentage of non-SCC cases, the diagnostic accuracy tended to be higher in non-SCC cases, despite the previous finding of a tendency for a higher SUV_{max} in SCC cases (5). However, there was no significant difference in logistic regression analysis using variables of pathological type and MMD ($OR = 3.4$, $P = 0.175$).

Compared with the previous studies, Park et al. (3) reported better efficacy for endometrial cancer and Sironi et al. (4) reported better efficacy for cervical cancer. In the report of Park, the pathological evaluation of LNs, that is the standard examination, was performed on only suspected LNs. Because systemic dissection was not performed and they would overlook suspicion on small lesions, sensitivity might be overestimated. Actually, in the report of Kitajima et al. (8), which was performed in a similar setting to the present study, the efficacy was similar. Kitajima et al. mentioned about the size of LNs but did not analyze the region. In the report of Sironi, the protocol was similar and we could not exactly find the reason for the difference in results. There might be the influence of a difference of pathological evaluation and study population.

One of the limitations of this study was the subject population. In this study, the patients with cervical cancer were younger, included a higher percentage of non-SCC cases and had a tendency to be at a lower stage compared with general Japanese epidemiological data (20). These differences may arise from a difference in surgical indication. The cases of endometrial cancer were representative of the general Japanese data. We did not determine the surgical indication based on PET-CT, but more PET-CT-positive cases tended to be chosen for radiotherapy. This might be a limitation of studies due to/depending on the accuracy of the imaging procedure, with the results of the standard examination being unclear in some cases. High-risk cases of cervical cancer with LNM could not be known especially in those that tend to undergo radiotherapy, and this decreased prevalence in the study population, which may cause a bias toward a lower positive-predictive value and a higher negative-predictive value. Speaking about the periods from PET-CT to surgery, they did not differ between the groups based on the PET-CT result. Though a longer period would lead to a false negative in theory, we do not have to think much about the influence from that factor.

Though PET-CT is increasingly used in gynecological cancer preoperatively, the results described above indicate that PET-CT has a relatively low diagnostic efficacy for LNM. Thus, we should consider about the indication of this examination. LNM were relatively rare, especially in low-risk cases. PPV and NPV are influenced by prevalence, which means that they are calculated from prevalence and LR+ and LR-. We limited our study to high-risk cases, cervical cancer of clinical stage IB1 or higher and endometrial cancer with $>50\%$ myometrial invasion in MRI findings. This information can be obtained preoperatively,

Table 2. The diagnostic efficacy of PET-CT for detecting lymph node metastasis in cervical and endometrial cancer, by cases and by regions

	PET-CT	Pathological evaluation			Sensitivity, % (95% CI)	Specificity, % (95% CI)	Accuracy, % (95% CI)	PPV, % (95% CI)	NPV, % (95% CI)	LR+ (95% CI)	LR- (95% CI)
		Lymph node metastasis	No metastasis	Total							
Cervical cancer											
SCC											
By regions	+	2	6	8	16.7 (2.09–48.4)	98.8 (97.3–99.5)	96.8 (94.8–98.2)	25.0 (3.19–65.1)	98.0 (96.3–99.0)		
	–	10	481	491							
	Total	12	487	499							
Non-SCC											
By regions	+	9	3	12	37.5 (18.8–59.4)	99.1 (97.3–99.8)	94.8 (92.0–96.9)	75.0 (42.8–94.5)	95.5 (92.8–97.5)		
	–	15	322	337							
	Total	24	325	349							
All cases											
By cases	+	5	4	9	33.3 (11.8–61.6)	92.7 (82.4–98.0)	80.0 (68.7–88.6)	55.6 (21.2–86.3)	83.6 (71.9–91.8)	4.58 (1.40–15.0)	0.72 (0.50–1.04)
	–	10	51	61							
	Total	15	55	70							
By regions	+	11	9	20	30.6 (16.3–48.1)	98.9 (97.9–99.5)	96.0 (94.4–97.2)	55.0 (31.5–76.9)	97.0 (95.6–98.0)	27.6 (12.2–62.3)	0.70 (0.57–0.87)
	–	25	803	828							
	Total	36	812	848							
Endometrial cancer											
All cases											
By cases	+	2	3	5	50.0 (6.76–93.2)	93.9 (83.1–98.7)	90.6 (79.3–96.9)	40.0 (6.27–85.3)	95.8 (85.7–99.5)	8.17 (1.88–35.5)	0.53 (0.20–1.42)
	–	2	46	48							
	Total	4	49	53							
By regions	+	9	5	14	45.0 (23.1–68.5)	99.4 (98.5–99.8)	98.0 (96.7–98.8)	64.3 (35.1–87.2)	98.6 (97.5–99.3)	69.3 (25.5–188)	0.55 (0.37–0.82)
	–	11	765	776							
	Total	20	770	790							

SCC, squamous cell carcinoma; PPV, positive predictive value; NPV, negative predictive value; LR+ likelihood ratio positive; LR-, likelihood ratio negative.

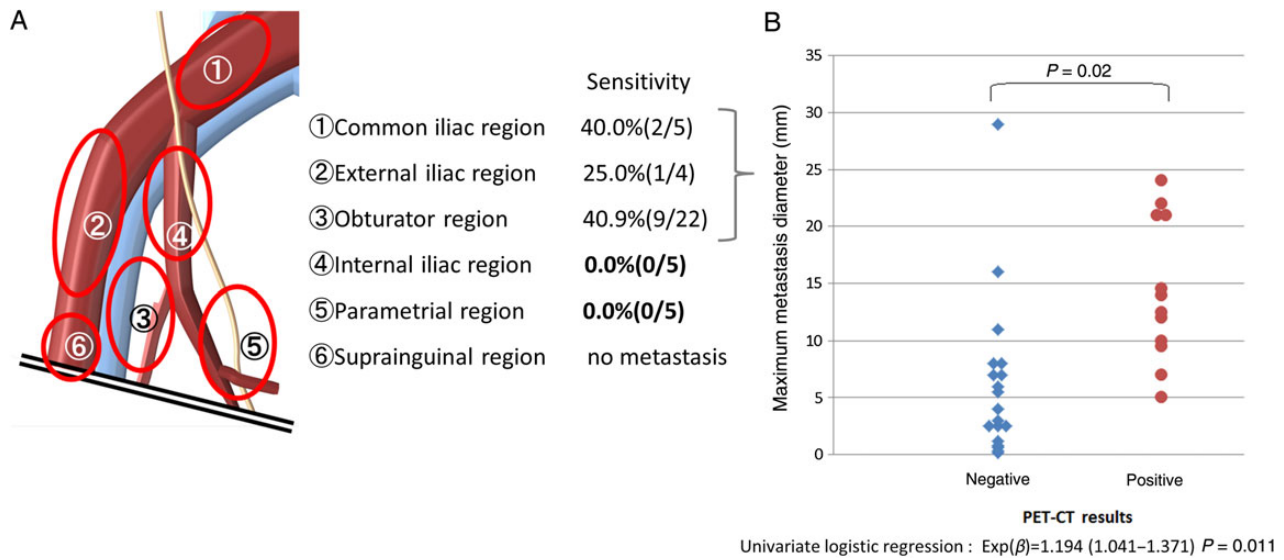

Figure 3. (A) The sensitivity according to the pelvic regions of the lymph node. (B) The comparison of the size of metastatic lymph nodes limited in common iliac, external iliac and obturator regions between PET-CT results.

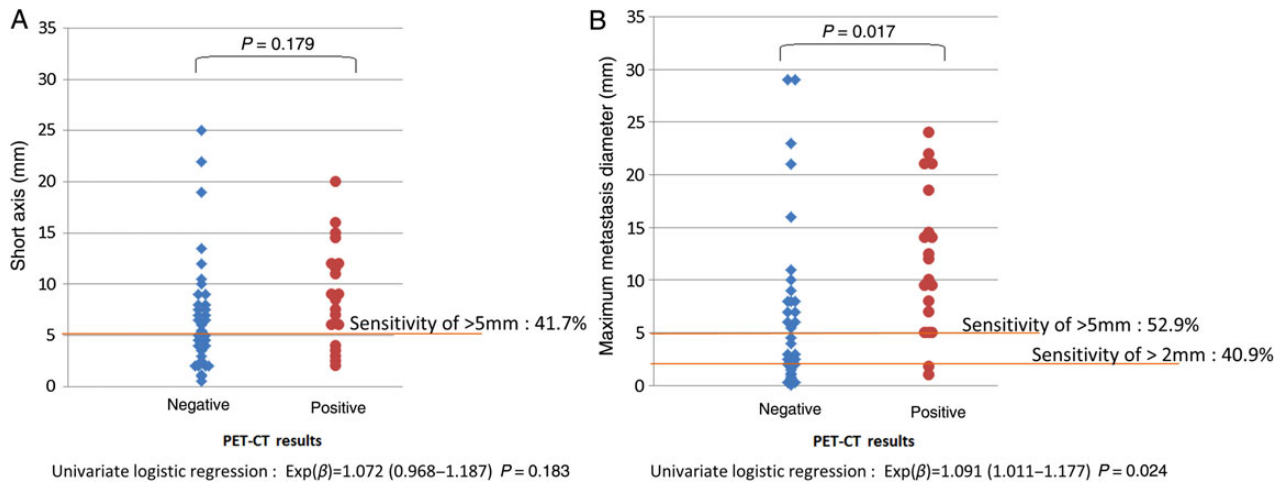

Figure 4. The comparison of the size of metastatic lymph nodes between PET-CT results and the sensitivity according to size: (A) by short axis and (B) by maximum metastasis diameter.

consistent with the goal of using PET-CT for preoperative evaluation. Even when limited to high-risk cases, the frequencies of LNM are 23.1% in cases with cervical cancer and 20.0% in cases with endometrial cancer. Our results indicate that PET-CT is less suitable for low risk cases in detecting LNM, and therefore, should not be performed routinely. We suggest that its indication be carefully considered. Here we discuss only about its use in predicting LNM preoperatively and the accuracies for other measurements such as the malignancy of the primary tumor or distant metastasis have to be discussed separately. This study does not mention about post-operative PET-CT. Generally, resurgery would be performed only in a limited situation when recurrence is indicated by imaging. Then we have no choice but to take the decision based on the most reliable imaging procedure. The diagnostic accuracy of PET-CT is better than preexisting imaging modalities like CT or MRI for detecting recurrence (21–23). Moreover, as PET-CT can detect metabolic change, we could achieve an effect of therapy even when the lesion size did not change (24).

On the other hand, preoperative usefulness of this procedure might increase when considering the therapy of limited high-risk cases. Actually, such a tentative plan was reported (25). When considering the plan in cervical cancer, it would be suitable to analyze by case because the presence of LNM may affect initial treatment. In endometrial cancer, however, our true concern is identification of the region of LNM, because the standard treatment is surgery (26) and systemic lymph node dissection has not been proved to be beneficial for overall survival (27). We require methods for precise preoperative identification of LNM to consider the range of lymph node dissection. Limited to cases who underwent paraaortic lymph node dissection in endometrial cancer, we calculated the diagnostic accuracy for the detection of the presence of paraaortic LNM. The sensitivity was 50.0% (2/4 cases, 6.8–93.2%) and specificity was 100% (26/26 cases 89.1–100%). The sample size became small ($N = 30$) but when limited to a high pretest probability, it seems relatively efficient to consider the indication of paraaortic dissection based on PET-CT results because of a high PPV.

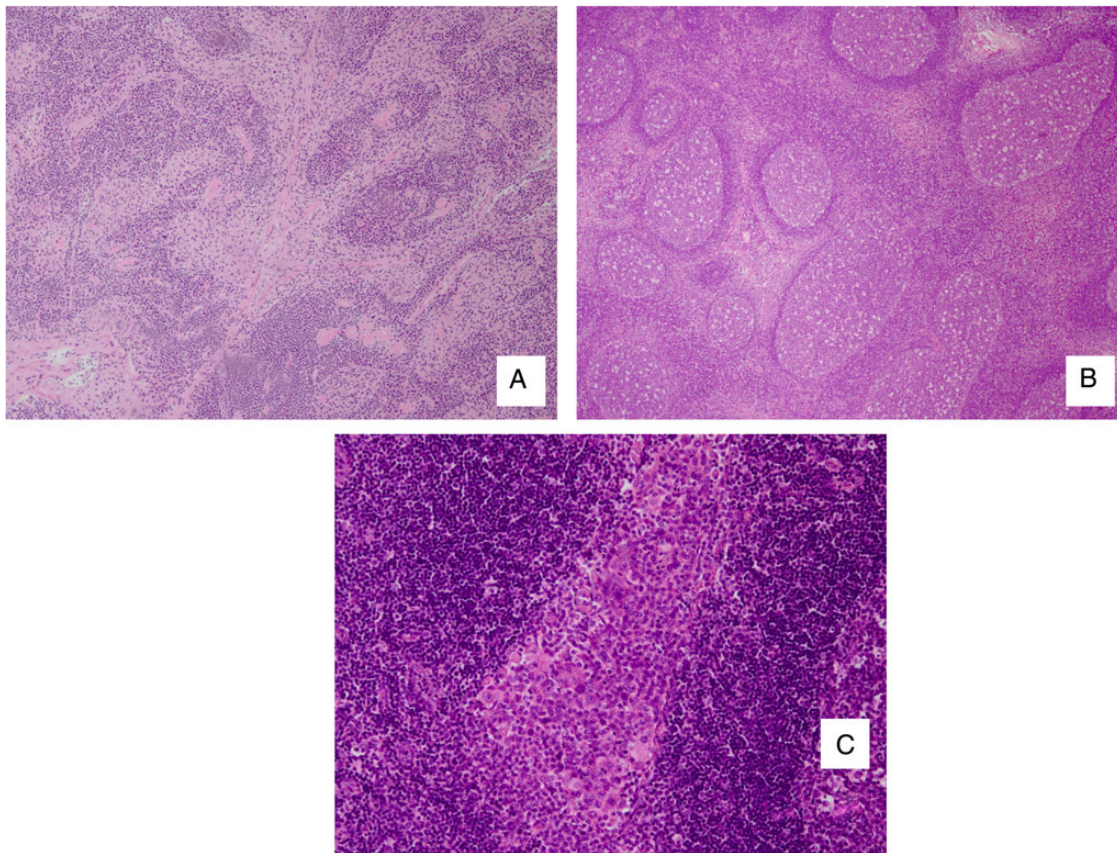

Figure 5. The findings of false-positive lymph nodes. (A) Histiocytic infiltration of sinusoids by hematoxylin and eosin (H&E) $\times 40$ magnification; (B) follicular hyperplasia H&E $\times 40$ magnification; (C) granuloma H&E $\times 200$ magnification.

Our results indicate that the efficacy of PET-CT for detecting LNM have the limitation relating to size and region. The possible methods to improve the sensitivity might be optimizing the dose of FDG and the development of scanning devices or methods and so on. Otherwise, the possible methods to improve the specificity might be evaluation of the sequential change of FDG uptake, the dual time scanning, for example. Further research is required on this issue.

Conclusion

The efficacy of PET-CT regarding the detection of lymph node metastasis in cervical and endometrial cancer is not established and has limitation associated with clinical and pathological factors. The indication for the imaging and the interpretation of the results requires consideration for each case based on the information obtained preoperatively.

Conflict of interest statement

None declared.

References

1. Kumita S, Ishihara K. The future prospects of the examination of PET in Japan. *Shinryo* 2013;40:24–7 (in Japanese).
2. Nogami Y, Iida M, Banno K, et al. Application of FDG-PET in cervical cancer and endometrial cancer: utility and future prospects. *Anticancer Res* 2014;34:585–92.
3. Park JY, Kim EN, Kim DY, et al. Comparison of the validity of magnetic resonance imaging and positron emission tomography/computed tomography in the preoperative evaluation of patients with uterine corpus cancer. *Gynecol Oncol* 2008;108:486–92.
4. Sironi S, Buda A, Picchio M, et al. Lymph node metastasis in patients with clinical early-stage cervical cancer: detection with integrated FDG PET/CT. *Radiology* 2006;238:272–9.
5. Kidd EA, Spencer CR, Huettner PC, et al. Cervical cancer histology and tumor differentiation affect 18F-fluorodeoxyglucose uptake. *Cancer* 2009;115:3548–54.
6. Delpech Y, Coutant C, Darai E, Barranger E. Sentinel lymph node evaluation in endometrial cancer and the importance of micrometastases. *Surg Oncol* 2008;17:237–45.
7. Schmolze D, Awtry CS, Hecht JL. Value of additional level sections in the evaluation of lymph nodes for endometrial carcinoma staging. *Am J Clin Pathol* 2013;140:516–8.
8. Kitajima K, Murakami K, Yamasaki E, et al. Accuracy of 18F-FDG PET/CT in detecting pelvic and paraaortic lymph node metastasis in patients with endometrial cancer. *AJR Am J Roentgenol* 2008;190:1652–8.
9. Chung HH, Park NH, Kim JW, Song YS, Chung JK, Kang SB. Role of integrated PET-CT in pelvic lymph node staging of cervical cancer before radical hysterectomy. *Gynecol Obstet Investig* 2009;67:61–6.
10. Signorelli M, Guerra L, Buda A, et al. Role of the integrated FDG PET/CT in the surgical management of patients with high risk clinical early stage endometrial cancer: detection of pelvic nodal metastases. *Gynecol Oncol* 2009;115:231–5.

11. Lawrence WD. ADASP recommendations for processing and reporting of lymph node specimens submitted for evaluation of metastatic disease. *Virchows Arch* 2001;439:601–3.
12. Koyama T, Tamai K, Togashi K. Staging of carcinoma of the uterine cervix and endometrium. *Eur Radiol* 2007;17:2009–19.
13. Manfredi R, Mirk P, Maresca G, et al. Local-regional staging of endometrial carcinoma: role of MR imaging in surgical planning. *Radiology* 2004; 231:372–8.
14. Song S, Kim JY, Kim YJ, et al. The size of the metastatic lymph node is an independent prognostic factor for the patients with cervical cancer treated by definitive radiotherapy. *Radiother Oncol* 2013;108:168–73.
15. Gouy S, Morice P, Narducci F, et al. Prospective multicenter study evaluating the survival of patients with locally advanced cervical cancer undergoing laparoscopic para-aortic lymphadenectomy before chemoradiotherapy in the era of positron emission tomography imaging. *J Clin Oncol* 2013;31:3026–33.
16. Riber-Hansen R, Hamilton-Dutoit SJ, Steiniche T. Nodal distribution, stage migration due to diameter measurement and the prognostic significance of metastasis volume in melanoma sentinel lymph nodes: a validation study. *APMIS* 2014;122:968–75.
17. Schoder H, Larson SM. Positron emission tomography for prostate, bladder, and renal cancer. *Semin Nucl Med* 2004;34:274–92.
18. Sakuragi N, Satoh C, Takeda N, et al. Incidence and distribution pattern of pelvic and paraaortic lymph node metastasis in patients with Stages IB, IIA, and IIB cervical carcinoma treated with radical hysterectomy. *Cancer* 1999;85:1547–54.
19. Odagiri T, Watari H, Kato T, et al. Distribution of lymph node metastasis sites in endometrial cancer undergoing systematic pelvic and para-aortic lymphadenectomy: a proposal of optimal lymphadenectomy for future clinical trials. *Ann Surg Oncol* 2014;21:2755–61.
20. Aoki D. Annual report of Gynecologic oncology committee, japan society of obstetrics and gynecology, 2013. *J Obstet Gynaecol Res* 2014;40:338–48.
21. Kadkhodayan S, Shahriari S, Treglia G, Yousefi Z, Sadeghi R. Accuracy of 18-F-FDG PET imaging in the follow up of endometrial cancer patients: systematic review and meta-analysis of the literature. *Gynecol Oncol* 2013;128:397–404.
22. Mitra E, El-Maghraby T, Rodriguez CA, et al. Efficacy of 18F-FDG PET/CT in the evaluation of patients with recurrent cervical carcinoma. *Eur J Nucl Med Mol Imaging* 2009;36:1952–9.
23. Yen TC, See LC, Chang TC, et al. Defining the priority of using 18F-FDG PET for recurrent cervical cancer. *J Nucl Med* 2004;45:1632–9.
24. Magne N, Chargari C, Vicenzi L, et al. New trends in the evaluation and treatment of cervix cancer: the role of FDG-PET. *Cancer Treat Rev* 2008;34:671–81.
25. Goyal BK, Singh H, Kapur K, Duggal BS, Jacob MJ. Value of PET-CT in avoiding multimodality therapy in operable cervical cancer. *Int J Gynecol Cancer* 2010;20:1041–5.
26. Berman ML, Ballon SC, Lagasse LD, Watring WG. Prognosis and treatment of endometrial cancer. *Am J Obstet Gynecol* 1980;136:679–88.
27. Kitchener H, Swart AM, Qian Q, Amos C, Parmar MK. Efficacy of systematic pelvic lymphadenectomy in endometrial cancer (MRC ASTEC trial): a randomised study. *Lancet* 2009;373:125–36.