



Published in final edited form as:

Am J Emerg Med. 2013 January ; 31(1): 273.e5–273.e8. doi:10.1016/j.ajem.2012.05.014.

Therapeutic use of omega-3 fatty acids in severe head trauma

Michael Lewis, MD^{1,*}, Parviz Ghassemi, MS², and Joseph Hibbeln, MD³

Parviz Ghassemi: peter@arctelcom.com; Joseph Hibbeln: Joseph.hibbeln@nih.gov

¹Brain Health Education and Research Foundation Arlington, VA

²10150 Akhtamar Drive, Great Falls, VA 22066, (703) 926-8010

³National Institute on Alcohol Abuse and Alcoholism, National Institutes of Health, 5625 Fishers Lane, 3N-07, Rockville, MD 20852

Keywords

Omega-3; Fish Oil; Traumatic Brain Injury (TBI); Essential Fatty Acids

Introduction

Traumatic brain injury (TBI) has long been recognized as a leading cause of traumatic death and disability^{1–3}. Tremendous advances in surgical and intensive care unit (ICU) management of the primary injury, including maintaining adequate oxygenation, controlling intracranial pressure (ICP), and ensuring proper cerebral perfusion, have resulted in reduced mortality^{3–4}. However, the secondary injury phase of TBI is a prolonged pathogenic process is characterized by neuroinflammation, excitatory amino acids, free radicals, and ion imbalance⁵. There are no approved therapies to directly address these underlying processes. Here we present a case that was intentionally treated with substantial amounts of omega-3 fatty acids (n-3FA) to provide the nutritional foundation for the brain to begin the healing process following severe TBI.

Case History

In March 2010, a teenager sustained a severe TBI in a motor vehicle accident. After prolonged extrication, he was resuscitated at the scene and flown to a Level I Trauma Center. His Glasgow Coma Scale score was three. Computerized tomography (CT) revealed panhemispheric right subdural and small temporal epidural hematomas and a three millimeter midline shift (figure one). The patient underwent emergency craniotomy and ICP monitor placement. The patient was rated at Rancho Los Amigos Cognitive Scale Level I and the attending neurosurgeon's impression was that the injury was likely lethal.

On hospital day ten, T2 weighted magnetic resonance imaging (MRI) revealed right cerebral convexity subdural hemorrhage and abnormal FLAIR signals consistent with diffuse axonal injury (figure two). Believed to be in a permanent vegetative state, a tracheotomy and percutaneous endoscopic gastrostomy (PEG) tube were placed for custodial care and enteral feedings were started (Promote; 80ml/hour; 1920 kcal per day). The following day, omega-3 fatty acids were added to enteral feedings.

*Address for Correspondence: 10004 Weatherwood Court, Potomac, MD 20854, (240) 481-2989, dr.michael.lewis@gmail.com.

Use of omega-3 fatty acids

Day ten, it was recommended to the patient's father to procure Nordic Natural brand UltimateOmega from a local retail store. With the cooperation of the attending neurosurgeon and hospital pharmacy, the patient began receiving 15 ml twice a day (30 ml/day) providing 9,756 mg Eicosapentaenoic Acid (EPA), 6,756 mg Docosahexaenoic Acid (DHA), and 19,212 mg total n-3FA daily via his PEG. On day 21, he was weaned off the ventilator and transported to a specialized rehabilitation institute three days later. His level of functioning was measured at Rancho Los Amigos Level III. The patient began therapy which gradually led to cognitive and physical improvements. Notably, the patient was given permission and attended his high school graduation three months after the injury to receive his diploma. He was discharged to home four months after the injury. Over the following year, Nordic Naturals generously donated a steady supply of ProOmega-D (the professional version of UltimateOmega) which also provided Vitamin D3 (6000 International Units). The patient remained on this level of n-3FA for over one year and experienced no side effects. Two years later, the patient is at Rancho Los Amigos Level VIII, but has speech and balance issues consistent with the location and size of the brain damage, and is walking with the aid of a cane due to significant left sided weakness. Currently at home, he is working with an athletic trainer to strengthen his left leg and has started a small, part-time business as a disk jockey.

Discussion

We are aware of only one report where n-3FA were used, that being the survivor of the Sago Mine accident in January 2006 suffering from hypoxia and exposure to toxic gases, dehydration, and rhabdomyolysis⁶. To our knowledge, this is the first report of specific use of substantial amounts of n-3FA following severe TBI.

It is well-recognized that n-3FA are important for proper neurodevelopment and function⁷⁻⁸. However, average Western dietary intakes result in a deficiency of n-3FA and an over-dominant intake of proinflammatory omega-6s (n-6FA). The ratio of n-3:n-6FA in the Western diet can be as low as 1:50. Such imbalance is reflected directly in the composition of neuron membrane phospholipids favoring inflammatory processes⁹. Arachidonic Acid, the primary n-6FA in the brain, is metabolized by cyclooxygenase (COX) and lipoxygenase (LOX) enzymes to pro-inflammatory eicosanoids that enhance vascular permeability, increase local blood flow, increase infiltration of leukocytes, and enhance production of proinflammatory cytokines¹⁰. N-3FA attenuate release of these proinflammatory cytokines, decrease COX activity, inhibit formation of proinflammatory eicosanoids and cytokines, and promote levels of anti-inflammatory decosanoids¹⁰⁻¹¹. DHA, in particular, promotes neuronal survival¹²⁻¹⁴, neurogenesis¹⁵, neurite development¹⁶⁻¹⁷, neuronal cell migration¹⁸, synaptogenesis¹⁷, and modulation of inflammatory cascade¹⁹.

Laboratory animal research shows that n-3FA may help improve clinical outcomes when administered prior to or following TBI²⁰⁻²², spinal cord injury (SCI)²³, and brain ischemia²⁴⁻²⁵. N-3FA²⁶, as well as DHA alone²¹, significantly reduces the number of injured axons²⁰⁻²¹. When DHA was given within an hour of SCI, neuromotor function was maintained but the effect was lost when treatment was delayed four hours²⁷. These findings support the idea that treatment with n-3FA represent a promising therapeutic approach for neurotrauma which would be easy to translate to the emergency patient-care arena considering the well-documented safety and tolerability of these compounds²⁷.

Early nutritional intervention in TBI is underappreciated. Patients not fed within five and seven days after TBI have a two- and four-fold increased likelihood of death, respectively, and decreasing amount of nutrition in the first five days is related to increased mortality rates²⁸. Early enteral nutrition after brain injury can be accomplished by PEG²⁹ or nasogastric tube, even in the Emergency Department. The American Society for Parenteral and Enteral Nutrition (ASPEN) and the Society of Critical Care Medicine (SCCM), published guidelines and only two Grade A recommendations among 49 total recommendations both state that immune enhancing enteral formulations with n-3FA should be used in critically ill surgical patients (including trauma)³⁰.

Conclusion

While further research is needed to establish the true advantage to using n-3FA, our experience suggests that benefits may be possible from aggressively adding substantial amounts of n-3FA to optimize the nutritional foundation of severe TBI patients. An optimal nutritional foundation must be in place if the brain is to be given the best opportunity to repair itself. Administration earlier in the course of treatment, even in the Emergency Department setting, has the potential to improve outcomes from this potentially devastating public health problem.

Acknowledgments

Support: Therapeutic nutritional material as described in this manuscript was provided at no cost by Nordic Naturals, Inc., 111 Jennings Drive, Watsonville, CA 95076

References

1. Selassie A, Zaloshnja E, Langlois J, Miller T, Jones P, Steiner C. Incidence of long-term disability following traumatic brain injury hospitalization, United States, 2003. *J Head Trauma Rehabil.* 2008; 23(2):123–131. [PubMed: 18362766]
2. Zaloshnja E, Miller T, Langlois J, Selassie A. Prevalence of long-term disability from traumatic brain injury in the civilian population of the United States, 2005. *J Head Trauma Rehabil.* 2005; 23(6):394–400. [PubMed: 19033832]
3. Guidelines for the management of severe traumatic brain injury. *J Neurotrauma.* 2007; 24(Suppl 1):S1–106.
4. Ling G, Bandak F, Armonda R, Grant G, Ecklund J. Explosive blast neurotrauma. *J Neurotrauma.* Jun; 2009 26(6):815–825. [PubMed: 19397423]
5. Ling GS, Marshall SA. Management of traumatic brain injury in the intensive care unit. *Neurol Clin.* May; 2008 26(2):409–426. viii. [PubMed: 18514820]
6. Roberts L, Bailes J, Dedhia H, et al. Surviving a mine explosion. *J Am Coll Surg.* Aug; 2008 207(2):276–283. [PubMed: 18656058]
7. Willatts P, Forsyth JS, DiModugno MK, Varma S, Colvin M. Effect of long-chain polyunsaturated fatty acids in infant formula on problem solving at 10 months of age. *Lancet.* Aug 29; 1998 352(9129):688–691. [PubMed: 9728984]
8. Birch EE, Garfield S, Hoffman DR, Uauy R, Birch DG. A randomized controlled trial of early dietary supply of long-chain polyunsaturated fatty acids and mental development in term infants. *Dev Med Child Neurol.* Mar; 2000 42(3):174–181. [PubMed: 10755457]
9. Bistrrian BR. Clinical aspects of essential fatty acid metabolism: Jonathan Rhoads lecture. *Journal of Parenteral and Enteral Nutrition.* May-Jun;2003 27(3):168–175. [PubMed: 12757109]
10. Calder PC. Long-chain n-3 fatty acids and inflammation: potential application in surgical and trauma patients. *Braz J Med Biol Res.* Apr; 2003 36(4):433–446. [PubMed: 12700820]
11. Lonergan PE, Martin DS, Horrobin DF, Lynch MA. Neuroprotective actions of eicosapentaenoic acid on lipopolysaccharide-induced dysfunction in rat hippocampus. *J Neurochem.* Oct; 2004 91(1):20–29. [PubMed: 15379883]

12. Kim HY, Akbar M, Lau A, Edsall L. Inhibition of neuronal apoptosis by docosahexaenoic acid (22:6n-3). Role of phosphatidylserine in antiapoptotic effect. *J Biol Chem*. Nov 10; 2000 275(45): 35215–35223. [PubMed: 10903316]
13. Akbar M, Kim HY. Protective effects of docosahexaenoic acid in staurosporine-induced apoptosis: involvement of phosphatidylinositol-3 kinase pathway. *J Neurochem*. Aug; 2002 82(3):655–665. [PubMed: 12153489]
14. Akbar M, Calderon F, Wen Z, Kim HY. Docosahexaenoic acid: a positive modulator of Akt signaling in neuronal survival. *Proc Natl Acad Sci U S A*. Aug 2; 2005 102(31):10858–10863. [PubMed: 16040805]
15. Kawakita E, Hashimoto M, Shido O. Docosahexaenoic acid promotes neurogenesis in vitro and in vivo. *Neuroscience*. 2006; 139(3):991–997. [PubMed: 16527422]
16. Calderon F, Kim HY. Docosahexaenoic acid promotes neurite growth in hippocampal neurons. *J Neurochem*. Aug; 2004 90(4):979–988. [PubMed: 15287904]
17. Cao D, Kevala K, Kim J, et al. Docosahexaenoic acid promotes hippocampal neuronal development and synaptic function. *J Neurochem*. Oct; 2009 111(2):510–521. [PubMed: 19682204]
18. Yavin E, Himovichi E, Eilam R. Delayed cell migration in the developing rat brain following maternal omega 3 alpha linolenic acid dietary deficiency. *Neuroscience*. Sep 15; 2009 162(4): 1011–1022. [PubMed: 19447164]
19. Babcock AA, Wirenfeldt M, Holm T, et al. Toll-like receptor 2 signaling in response to brain injury: an innate bridge to neuroinflammation. *J Neurosci*. Dec 6; 2006 26(49):12826–12837. [PubMed: 17151286]
20. Mills JD, Bailes JE, Sedney CL, Hutchins H, Sears B. Omega-3 fatty acid supplementation and reduction of traumatic axonal injury in a rodent head injury model. *Journal of Neurosurgery*. Jan; 2011 114(1):77–84. [PubMed: 20635852]
21. Bailes JE, Mills JD. Docosahexaenoic acid reduces traumatic axonal injury in a rodent head injury model. *J Neurotrauma*. Sep; 2010 27(9):1617–1624. [PubMed: 20597639]
22. Wu AG, Ying Z, Gomez-Pinilla F. Omega-3 fatty acids supplementation restores mechanisms that maintain brain Homeostasis in traumatic brain injury. *Journal of Neurotrauma*. Oct; 2007 24(10): 1587–1595. [PubMed: 17970622]
23. Huang WL, King VR, Curran OE, et al. A combination of intravenous and dietary docosahexaenoic acid significantly improves outcome after spinal cord injury. *Brain*. Nov.2007 130:3004–3019. [PubMed: 17901087]
24. Okada M, Amamoto T, Tomonaga M, et al. The chronic administration of docosahexaenoic acid reduces the spatial cognitive deficit following transient forebrain ischemia in rats. *Neuroscience*. Mar; 1996 71(1):17–25. [PubMed: 8834389]
25. Belayev L, Khoutorova L, Atkins KD, Bazan NG. Robust docosahexaenoic acid-mediated neuroprotection in a rat model of transient, focal cerebral ischemia. *Stroke*. Sep; 2009 40(9):3121–3126. [PubMed: 19542051]
26. Mills JD, Bailes JE, Sedney CL, Hutchins H, Sears B. Omega-3 fatty acid supplementation and reduction of traumatic axonal injury in a rodent head injury model. *J Neurosurg*. Jan; 2011 114(1): 77–84. [PubMed: 20635852]
27. Michael-Titus AT. Omega-3 fatty acids: their neuroprotective and regenerative potential in traumatic neurological injury.(Report). *Clinical Lipidology*. 2009; 4(3):343(311).
28. Hartl R, Gerber LM, Ni Q, Ghajar J. Effect of early nutrition on deaths due to severe traumatic brain injury. *J Neurosurg*. Jul; 2008 109(1):50–56. [PubMed: 18590432]
29. Kirby DF, Clifton GL, Turner H, Marion DW, Barrett J, Gruemer HD. Early enteral nutrition after brain injury by percutaneous endoscopic gastrojejunostomy. *JPEN J Parenter Enteral Nutr*. May-Jun;1991 15(3):298–302. [PubMed: 1907678]
30. McClave SA, Martindale RG, Vanek VW, et al. Guidelines for the Provision and Assessment of Nutrition Support Therapy in the Adult Critically Ill Patient: Society of Critical Care Medicine (SCCM) and American Society for Parenteral and Enteral Nutrition (A.S.P.E.N.). *JPEN J Parenter Enteral Nutr*. May-Jun;2009 33(3):277–316. [PubMed: 19398613]

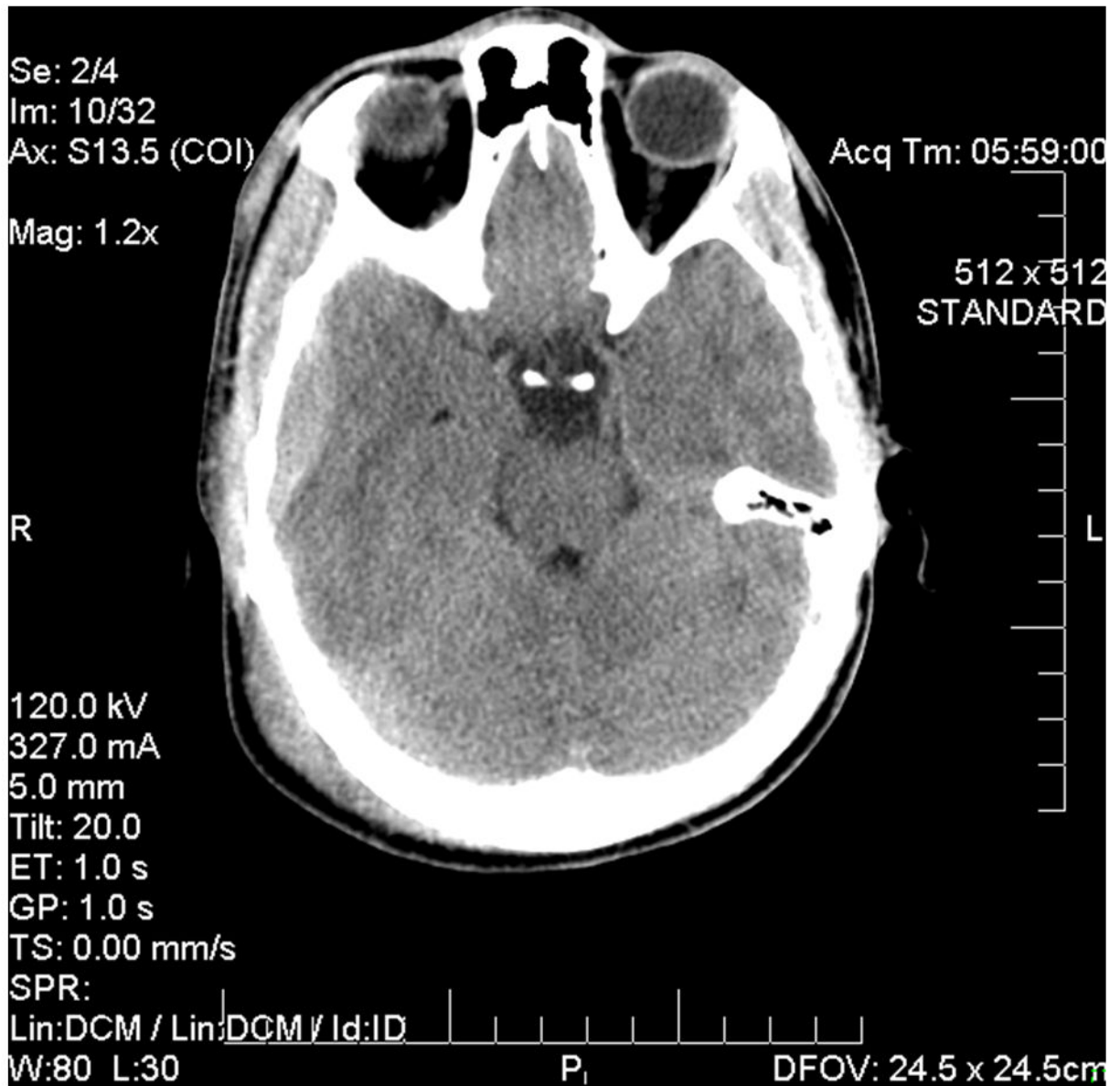

Figure One.

Computerized tomography scan of the patient approximately two hours after the motor vehicle accident and prior to neurosurgery. Note the moderate sized panhemispheric right subdural hematoma, a small right temporal epidural hematoma, subarachnoid hemorrhage, and three millimeter right to left shift of the midline.

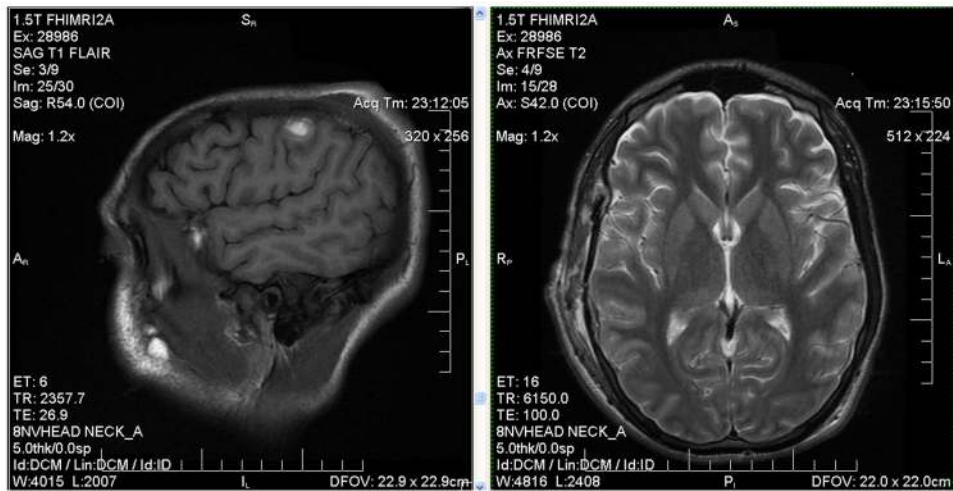

Figure Two.

T2-weighted magnetic resonance imaging on hospital day ten. Note the right cerebral convexity subdural hemorrhage, right postcentral gyrus and left temporal lobe parenchymal petechial hemorrhage, and small superior vermian subarachnoid hemorrhage in the image on the right. Additionally, multiple zones of abnormal FLAIR signal consistent with diffuse axonal injury are present on both images.