

Transorbital Sonographic Evaluation of Normal Optic Nerve Sheath Diameter in Healthy Volunteers in Bangladesh

Rapeephan R. Maude^{1*}, Md Amir Hossain³, Mahtab Uddin Hassan³, Sophie Osbourne¹, Katherine Langan Abu Sayeed^{1,3}, Mohammed Rezaul Karim³, Rasheda Samad³, Shyamanga Borooh⁴, Bal Dhillon⁴, Nicholas P. J. Day^{1,2}, Arjen M. Dondorp^{1,2}, Richard J. Maude^{1,2,4}

1 Mahidol-Oxford Tropical Medicine Research Unit, Rajthewi, Bangkok, Thailand, **2** Centre for Tropical Medicine, Nuffield Department of Medicine, University of Oxford, Oxford, United Kingdom, **3** Chittagong Medical College Hospital, Chittagong, Bangladesh, **4** College of Medicine and Veterinary Medicine, University of Edinburgh, Edinburgh, United Kingdom

Abstract

Introduction: Measurement of optic nerve sheath diameter (ONSD) by ultrasound is increasingly used as a marker to detect raised intracranial pressure (ICP). ONSD varies with age and there is no clear consensus between studies for an upper limit of normal. Knowledge of normal ONSD in a healthy population is essential to interpret this measurement.

Methods: In a prospective observational study, ONSD was measured using a 15 MHz ultrasound probe in healthy volunteers in Chittagong, Bangladesh. The aims were to determine the normal range of ONSD in healthy Bangladeshi adults and children, compare measurements in males and females, horizontal and vertical beam orientations and left and right eyes in the same individual and to determine whether ONSD varies with head circumference independent of age.

Results: 136 subjects were enrolled, 12.5% of whom were age 16 or under. Median ONSD was 4.41 mm with 95% of subjects in the range 4.25–4.75 mm. ONSD was bimodally distributed. There was no relationship between ONSD and age (≥ 4 years), gender, head circumference, and no difference in left vs right eye or horizontal vs vertical beam.

Conclusions: Ultrasonographic ONSD in Bangladeshi healthy volunteers has a narrow bimodal distribution independent of age (≥ 4 years), gender and head circumference. ONSD >4.75 mm in this population should be considered abnormal.

Citation: Maude RR, Hossain MA Hassan MU, Osbourne S, Sayeed KLA, et al. (2013) Transorbital Sonographic Evaluation of Normal Optic Nerve Sheath Diameter in Healthy Volunteers in Bangladesh. PLoS ONE 8(12): e81013. doi:10.1371/journal.pone.0081013

Editor: Friedemann Paul, Charité University Medicine Berlin, Germany

Received: February 7, 2013; **Accepted:** October 14, 2013; **Published:** December 2, 2013

Copyright: © 2013 Maude et al. This is an open-access article distributed under the terms of the Creative Commons Attribution License, which permits unrestricted use, distribution, and reproduction in any medium, provided the original author and source are credited.

Funding: This research was a part of the Wellcome Trust Mahidol University Oxford Tropical Medicine Research Programme, supported by the Wellcome Trust of Great Britain (Major Overseas Programme–Thailand Unit Core Grant). The funders had no role in study design, data collection and analysis, decision to publish, or preparation of the manuscript.

Competing Interests: The authors have declared that no competing interests exist.

* E-mail: rapeephan.maude@gmail.com

Introduction

Identification of elevated intracranial pressure (ICP) is important in the assessment of a range of neurological diseases. It is a predictor of poor prognosis including risk of death from brainstem herniation. ICP is commonly measured by opening pressure on lumbar puncture but this is invasive, unpleasant for the patient, and contraindicated in many cases. Non-invasive detection of raised ICP can be achieved by detection of specific signs e.g. papilloedema on fundoscopy. This requires an experienced examiner with an ophthalmoscope and the changes can appear late requiring a sustained increase in ICP.[1,2] Computed tomography (CT) and magnetic resonance imaging (MRI) of the head can be used to infer ICP and determine the safety or otherwise of lumbar puncture. These require the patient to be moved, are frequently not available in resource-poor settings and can be normal early in the presence of raised ICP.[3,4]_ENREF_2

Ultrasound measurement of the optic nerve sheath diameter (ONSD) is a quick, non-invasive method of detecting raised ICP. It is increasingly being used in emergency departments and intensive care units.[5,6,7] The optic nerve sheath is a membrane covering the optic nerve behind the eye and is continuous with the dura mater over the brain. It distends when ICP is high due to expansion of the underlying subarachnoid space and its' diameter can be reliably measured at its point of maximal distension 3 mm posterior to the globe.

ONSD has been used as a clinical and research tool for a variety of conditions to detect raised ICP. Its sensitivity for detecting raised ICP is high[5,8] and ONSD varies almost concurrently with ICP.[9]_ENREF_7 It is cheap and easy to train operators. Ultrasound is known to be operator dependent. However, ONSD ultrasound has been well evaluated and found to have low intra and inter-operator variability.[10,11]_ENREF_9 ONSD can be measured with the ultrasound beam in the vertical or horizontal orientation and this varies between studies. The degree of normal

intra-individual variation in ONSD between left and right eyes is thought to be minimal.[2,3,12]

There is no consensus as to the cut-off for an abnormal ONSD indicating raised intracranial pressure. There is considerable interindividual variation[9] but no difference between male and female children.[12] Although 5 mm is most commonly used for adults, different studies have used values up to 5.9 mm.[9] In children, ONSD has been shown to increase with age with most of the increase in the first year of life. Threshold values of 4.0 mm under 1 year and 4.5 mm in those 1 to 16 years of age [9,12] or 4 mm under 4 years and 5 mm in older children and adults[2] have been proposed. It is not known whether ONSD increases beyond childhood[12] or how ONSD varies with ethnicity or head circumference.

Knowledge of the normal range of ONSD in a healthy population is essential to interpret this measurement as a marker of intracranial pressure in clinical practice[5,13] and research. Studies are currently underway in Bangladesh using ONSD to detect raised intracranial pressure in adult severe malaria. To date, however, there has been no evaluation of ONSD in a healthy Bangladeshi population.

An observational study was performed to determine the normal range of ONSD in healthy Bangladeshi adults and children, compare measurements in males and females, horizontal and vertical beam orientations and left and right eyes in the same individual and to determine whether ONSD correlates with head circumference independent of age.

Materials and Methods

The study was conducted in Chittagong Medical College Hospital, Chittagong, Bangladesh. Chittagong Medical College Ethical Committee and OXTREC, the University of Oxford Tropical Research Ethics Committee (OXTREC reference 24–12) provided ethical approval for this study. Healthy relatives of patients and hospital staff of all ages and both genders were recruited if they provided written, informed consent. Written informed consent was obtained from the next of kin, caretakers, or guardians on behalf of children participating in the study. Individuals were excluded if they had any chronic diseases, any acute illnesses in the preceding 4 weeks or had taken any medications in the preceding 4 weeks. Upon enrollment, basic demographic data were collected and the head circumference measured by a single observer using a purpose-designed non-stretchable tape around the widest possible occipitofrontal circumference.

ONSD was measured 3 mm behind the retina. A single investigator used a 15 MHz linear ultrasound probe (Accutome B-Scan Plus, Accutome Inc., USA) oriented perpendicularly in the vertical plane and at around 30 degrees in the horizontal plane on the closed eyelids of both eyes of supine subjects. Ultrasound gel was applied to the outside of each eyelid and recordings made in the axial and longitudinal planes of the widest diameter visible. Video of every ultrasound was recorded for later analysis by a single blinded investigator. To determine ONSD, electronic calipers were used to mark 3 mm perpendicularly behind the retina. The ONSD was measured at the depth marker at right angles to the optic nerve. This method has been described and illustrated diagrammatically in detail elsewhere.[14] Each video was played three times and a single measurement made each time from a randomly selected frame, giving 6 measurements of each eye and 12 measurements in total per subject.

The study aimed to include 100 healthy Bangladeshi people. Previous studies in healthy children found ranges of ONSD of 2.5–

4.1 mm in 31 people in Africa[13] and 2.1–4.3 mm in 102 people in the UK with correlation with age.[12] As it was not known to what degree ONSD varies in Bangladeshi people, or how this changes with age or skull size, it was not possible to perform a precise sample size calculation. The UK study was used as a guide to the approximate sample size required. With this sample size, assuming an alpha of 0.05, two groups of equal size and a total population of 158,000,000, a 10% difference in mean ONSD between adults and children can be detected. Results from a second smaller group of different healthy individuals recruited concurrently from the same population for a separate study were also included for comparison. In this group, videos were recorded by a different investigator from the first group using the same methodology except head circumference was not measured and ONSD was recorded only in the horizontal plane. Results of this study will be published separately. The same investigator measured all ONSDs from the videos for both groups.

Statistical analysis was performed using GraphPad Prism 6 (GraphPad Software, Inc., USA). Mann Whitney U test was used to compare unpaired ONSD between genders and observers, Wilcoxon matched pairs signed rank test to compare left and right eyes and horizontal and vertical measurements. Linear regression was used to assess for correlations with age and head circumference. One way analysis of variance and intraclass correlation coefficient (CCI) were used to test for differences between the repeated measures of ONSD within individuals. Mean values of repeated measures were used for correlations and comparison between groups.

Results

ONSD was measured in 106 healthy volunteers by the first observer, and an additional 30 by the second observer. All those asked agree to participate in the study. 17/136 (12.5%) subjects were age 16 or under and 49.3% were male. All patients were of Bangladeshi origin. The median (range) ONSD was 4.41 (4.24–4.83) mm and 95% of individuals had mean ONSD in the range 4.25–4.75 mm (**figure 1**). The distribution of ONSD in this study was bimodal (**figure 1**). There was no difference in the measurements in the two groups [median (range) 4.41 (4.24–4.83) vs 4.33 (4.24–4.75) mm, $p = 0.52$]. There was no difference between the 6 repeated measures of ONSD in each eye (right eye CCI = 0.897, $F(4.432, 465.3) = 1.331$, $p = 0.254$ and left eye CCI = 0.897, $F(4.595, 482.4) = 1.351$, $p = 0.2451$).

There was no relationship between ONSD and age ($R^2 = 0.0093$, $p = 0.27$, **figure 2**) or ONSD and head circumfer-

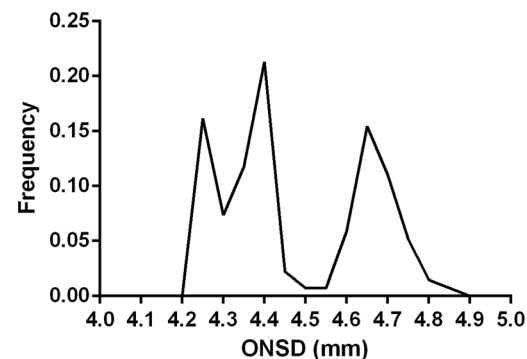

Figure 1. Distribution of mean optic nerve sheath diameter (ONSD) measurements.

doi:10.1371/journal.pone.0081013.g001

ence ($R^2 = 0.011$, $p = 0.31$, **figure 3**), and no difference in ONSD between males and females ($p = 0.47$). There were also no differences in individual's mean measurements taken in the horizontal or vertical planes ($p = 0.99$), or between left and right eyes ($p = 0.12$). The maximum difference between mean measurements in horizontal and vertical planes was 0.093 mm and between left and right eyes 0.13 mm.

The mean (95% CI) difference in individual ONSD measurements from the overall mean for each subject was 0.19 (0.17–0.20) mm. Repeating each measurement three times gave a mean difference of 0.07 (0.06–0.08) mm from the overall mean for each subject. The mean (95%) coefficient of variation of the multiple ONSD readings for each individual was 1.19 (1.09–1.29) % and the typical error of measurement 0.054 (0.049–0.59) mm.

Discussion

This study indicates the cut-off for the upper limit of normal ONSD in Bangladeshi people ≥ 4 years old is 4.75 mm. The normal range of ONSD was independent of age, gender, ultrasound beam orientation, head circumference and observer.

The range of ONSD in this study (4.24–4.83 mm) was higher and narrower than has usually been found previously. Examples from previous studies include 2.5–4.1 mm in 50 UK adults[11], 2.1–4.3 mm in 102 UK children,[12] 2.5–4.1 mm in 31 African children,[13] 2.9–4.3 mm in 20 German adults[15] and 2.2–4.9 mm in 26 Greek adults.[7] A study in Iran found similar values to the present study with a mean of 4.6 mm in normal subjects.[16] The differences in normal range between studies may be due to differences between ethnicities, although it is not possible to exclude subtle differences in methodology as a contributing factor. Examples might include variation in the angle or positioning of the probe or differences in resolution. The precision of measurement increases with increasing power of the ultrasound probe used.[17] This study used a relatively powerful 15 MHz probe which may have partially accounted for the relatively narrow normal range found.

The distribution of ONSDs in this population was bimodal with a cut-off between the two groups of 4.5 mm. This could not be explained by differences between investigators, genders or ethnic origin and warrants further investigation. Possible explanations might include two genetically distinct subpopulations or differences in nutrition in childhood, for example malnutrition causing growth retardation and a smaller ONSD. A consequence of this is that in those with $\text{ONSD} < 4.5$ mm, an increase in ICP could produce an ONSD within the normal distribution of the second peak between 4.5 and 4.75 mm.

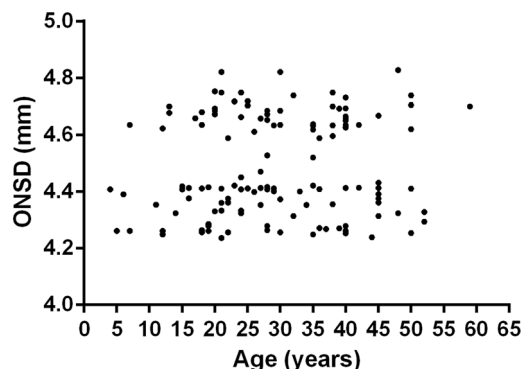

Figure 2. Optic nerve sheath diameter (ONSD) and age.
doi:10.1371/journal.pone.0081013.g002

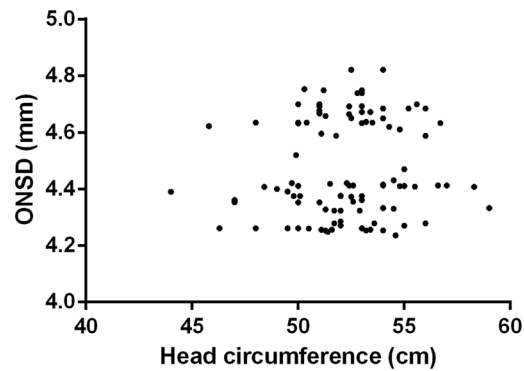

Figure 3. Optic nerve sheath diameter (ONSD) and head circumference.

doi:10.1371/journal.pone.0081013.g003

This study had several limitations. A direct measure of ICP was not included thus it is not known how well ONSD above the derived normal range predicts ICP. Previous studies have shown a reliable linear relationship.[18] The present study did not include any volunteers under 4 years of age. Previously it has been shown that ONSD increases with age under 4 years and most within the first year of life.[2,12] Previous studies have also suggested a much smaller increase in ONSD to the end of childhood, although this was not corroborated by the present study. Each measurement was made three times from the same video by the same observer. This observer was not blinded to the other results from the same video and this may have reduced the variability in these measurements due to observer bias. As the two investigators measuring ONSD did so in different patients, it was not possible to determine interobserver variability in this study. However, there was no difference in the median or range of observations by the two investigators and previous studies have shown inter-observer agreement to be high.[10,11]

Conclusions

Ultrasonographic measurements of ONSD in Bangladeshi healthy volunteers have a narrow bimodal distribution. ONSD is independent of age (≥ 4 years), gender and head circumference. $\text{ONSD} > 4.75$ mm in this population should be considered abnormal.

Acknowledgments

The authors would like to thank Md Hasanur Rahman, Md Safiqul Mostafa Chowdhury, Sanjib Kanti Paul and Sumon Sharma for their assistance in recruiting volunteers, as well as the volunteers themselves. In addition, Dr Sue Lee for her advice regarding the statistical analysis.

Author Contributions

Conceived and designed the experiments: RRM RJM. Performed the experiments: RRM RJM. Analyzed the data: RRM RJM. Contributed reagents/materials/analysis tools: RJM NPJD AMD. Wrote the paper: RRM RJM. Analysed the ultrasound images: RRM. Performed the clinical assessments and data entry: RRM RJM KL SO. Responsible for patient care: MAH MUH MAS MRK RS. Provided advice and assisted with study design: SB BD. Supervised the study: RJM NPJD AMD. Read and approved the final manuscript: RRM MAH MUH SO KL MAS MRK RS SB BD NPJD AMD RJM.

References

1. Stocchetti N (2007) Could intracranial pressure in traumatic brain injury be measured or predicted noninvasively? *Almost*. *Intensive care medicine* 33: 1682–1683.
2. Helmke K, Hansen HC (1996) Fundamentals of transorbital sonographic evaluation of optic nerve sheath expansion under intracranial hypertension II. Patient study. *Pediatric radiology* 26: 706–710.
3. Tasker RC, Matthew DJ, Kendall B (1990) Computed tomography in the assessment of raised intracranial pressure in non-traumatic coma. *Neuropediatrics* 21: 91–94.
4. Holliday PO 3rd, Kelly DL Jr, Ball M (1982) Normal computed tomograms in acute head injury: correlation of intracranial pressure, ventricular size, and outcome. *Neurosurgery* 10: 25–28.
5. Blaivas M, Theodoro D, Sierzenski PR (2003) Elevated intracranial pressure detected by bedside emergency ultrasonography of the optic nerve sheath. *Acad Emerg Med* 10: 376–381.
6. Jang T, Aubin C (2005) The use of serial ocular ultrasonography in the care of patients with head injury. *Annals of emergency medicine* 45: 336–337.
7. Soldatos T, Karakitsos D, Chatzimichail K, Papathanasiou M, Gouliamos A, et al. (2008) Optic nerve sonography in the diagnostic evaluation of adult brain injury. *Critical care* 12: R67.
8. Major R, Girling S, Boyle A (2011) Ultrasound measurement of optic nerve sheath diameter in patients with a clinical suspicion of raised intracranial pressure. *Emergency medicine journal: EMJ* 28: 679–681.
9. Moretti R, Pizzi B (2011) Ultrasonography of the optic nerve in neurocritically ill patients. *Acta anaesthesiologica Scandinavica* 55: 644–652.
10. Bauerle J, Lochner P, Kaps M, Nedelmann M (2012) Intra- and interobserver reliability of sonographic assessment of the optic nerve sheath diameter in healthy adults. *Journal of neuroimaging: official journal of the American Society of Neuroimaging* 22: 42–45.
11. Ballantyne SA, O'Neill G, Hamilton R, Hollman AS (2002) Observer variation in the sonographic measurement of optic nerve sheath diameter in normal adults. *European journal of ultrasound: official journal of the European Federation of Societies for Ultrasound in Medicine and Biology* 15: 145–149.
12. Ballantyne J, Hollman AS, Hamilton R, Bradnam MS, Carachi R, et al. (1999) Transorbital optic nerve sheath ultrasonography in normal children. *Clinical radiology* 54: 740–742.
13. Beare NA, Kampondeni S, Glover SJ, Molyneux E, Taylor TE, et al. (2008) Detection of raised intracranial pressure by ultrasound measurement of optic nerve sheath diameter in African children. *Trop Med Int Health* 13: 1400–1404.
14. Tayal VS, Neulander M, Norton HJ, Foster T, Saunders T, et al. (2007) Emergency department sonographic measurement of optic nerve sheath diameter to detect findings of increased intracranial pressure in adult head injury patients. *Annals of emergency medicine* 49: 508–514.
15. Hansen HC, Helmke K, Kunze K (1994) Optic Nerve Sheath Enlargement in Acute Intracranial Hypertension. *Neuro-Ophthalmology* 14: 345–354.
16. Amini A, Kariman H, Arhami Dolatabadi A, Hatamabadi HR, Derakhshanfar H, et al. (2013) Use of the sonographic diameter of optic nerve sheath to estimate intracranial pressure. *The American journal of emergency medicine* 31: 236–239.
17. Hewick SA, Fairhead AC, Culy JC, Atta HR (2004) A comparison of 10 MHz and 20 MHz ultrasound probes in imaging the eye and orbit. *The British journal of ophthalmology* 88: 551–555.
18. Rosenberg JB, Shiloh AL, Savel RH, Eisen LA (2011) Non-invasive methods of estimating intracranial pressure. *Neurocritical care* 15: 599–608.