

Vascular histopathology and connective tissue ultrastructure in spontaneous coronary artery dissection: pathophysiological and clinical implications

Marios Margaritis MRCP DPhil^{*1}, Francesca Saini PhD^{*1}, Ania A Baranowska-Clarke MRes¹, Sarah Parsons MBBS², Aryan Vink MD PhD³, Charley Budgeon PhD^{1,4}, Natalie Alcock¹, Bart E Wagner BSc⁵, Nilesh J. Samani MD FRCP¹, Jan von der Thüsen MD PhD⁶, Jan Lukas Robertus MD PhD⁷, Mary N Sheppard MD^{#8}, David Adlam DPhil FRCP^{#1}

*Equal author contribution; # Joint corresponding authors

¹ Department of Cardiovascular Sciences and National Institute for Health Research Leicester Biomedical Research Centre, Glenfield Hospital, Leicester, United Kingdom

² Victorian Institute of Forensic Medicine and Department of Forensic Medicine, Monash University, Melbourne Victoria

³ Department of Pathology, University Medical Center Utrecht, Utrecht University, The Netherlands

⁴ Australia & School of Population and Global Health, University of Western Australia, Perth, Western Australia

⁵ Electron Microscopy, Histopathology Department, Royal Hallamshire Hospital, Sheffield Teaching Hospitals UK

⁶ Department of Pathology, Erasmus MC, University Medical Center Rotterdam, Rotterdam, The Netherlands

⁷ Department of Pathology, Royal Brompton Hospital, London, United Kingdom

⁸ CRY Department of Cardiovascular Pathology, Molecular and Clinical Sciences Research Institute, St Georges Medical School, London, United Kingdom

Short title: Micro- and ultra-structural features of SCAD

Category: Original Article

Word count: 7395

Address for Correspondence

David Adlam

Department of Cardiovascular Sciences, NIHR Leicester Biomedical Research Centre, University of Leicester, Glenfield Hospital,

Groby Road, Leicester LE3 9QP, UK

Tel: +441162044751

Fax: +441162875792

Email: da134@le.ac.uk

Mary Sheppard

Department of Cardiovascular Pathology

St George's University of London

Cranmer Terrace, London SW17 0RE

Tel: +442087255112

Fax +442087255139

Email: msheppar@sgul.ac.uk

Abstract

Aims

Spontaneous coronary artery dissection (SCAD) is a cause of acute coronary syndromes and in rare cases sudden cardiac death (SCD). Connective tissue abnormalities, coronary inflammation, increased coronary *vasa vasorum* density and coronary fibromuscular dysplasia have all been implicated in the pathophysiology of SCAD but have not previously been systematically assessed. We designed a study to investigate the coronary histological and dermal collagen ultrastructural findings in SCAD.

Methods and Results

36 autopsy SCAD cases were compared with 359 SCAD survivors. Coronary and myocardial histology and immunohistochemistry were undertaken. Transmission electron microscopy (TEM) of dermal extracellular matrix components (ECM) of n=31 SCAD survivors and n=16 healthy volunteers were compared. Autopsy cases were more likely male (19% versus 5%; $p=0.0004$) with greater proximal left coronary involvement (56 % versus 18%; $p<0.0001$) compared to SCAD survivors. N=24 (66%) of cases showed no myocardial infarction on macro- or microscopic examination consistent with arrhythmogenic death. There was significantly ($p<0.001$) higher inflammation in cases with delayed-onset death vs sudden death and significantly more inflammation surrounding the dissected vs. non-dissected vessel segments. N=17 (47%) cases showed limited intimal fibro-elastic thickening but no features of fibromuscular dysplasia and no endothelial or internal elastic lamina abnormalities. There were no differences in *vasa vasorum* density between SCAD and control cases. TEM revealed no general ultrastructural differences in ECM components or markers of fibroblast metabolic activity.

Conclusions

Assessment of SCD requires careful exclusion of SCAD, particularly in cases without myocardial necrosis. Peri-coronary inflammation in SCAD is distinct from vasculitides and likely a reaction to, rather than a cause for SCAD. Coronary fibromuscular dysplasia or increased *vasa vasorum* density do not appear pathophysiologically important. Dermal connective tissue changes are not common in SCAD survivors.

Translational Perspective

SCAD, especially of distal coronary territories should be carefully assessed at post mortem in SCD cases, even where there are no signs of myocardial infarction. The immediate cause of SCAD is likely to be the development of a spontaneous intramural haematoma rather than an intimal disruption or ‘tear’. This does not seem to be directly related to increased *vasa vasorum* density, coronary fibromuscular dysplasia or local inflammation (except as a response to injury). Although SCAD is rarely associated with hereditary connective tissue disorders, there does not seem to be a more generalizable global connective tissue ultrastructural abnormality in most cases.

Key Words

Spontaneous coronary artery dissection, Autopsy, Inflammation, Collagen, Sudden cardiac death, Vascular, Electron microscopy, Haematoma

Abbreviations

ACS: Acute Coronary Syndrome

ECM: Extracellular Matrix

FMD: Fibromuscular Dysplasia

IEL: Internal Elastic Lamina

IHC: Immunohistochemistry

P-SCAD: Pregnancy Associated Spontaneous Coronary Artery Dissection

SCAD: Spontaneous Coronary Artery Dissection

SCD: Sudden Cardiac Death

TEM: Transmission Electron Microscopy

VV: Vasa Vasorum

Introduction

Spontaneous coronary artery dissection (SCAD) is an uncommon cause of acute coronary syndromes (ACS). Clinical presentation is usually with acute myocardial infarction which may be associated with ventricular arrhythmia in 3-10% of cases^{1,2}. In rare cases, the first clinical manifestation is with sudden cardiac death (SCD). These cases will present at autopsy although diagnosis can be challenging and SCAD may be under-represented in autopsy series of SCD³.

Descriptions of the range of histopathological findings in SCAD have been limited to isolated case reports and small series. SCAD is reportedly characterized by the presence of an intramural thrombus within a false lumen in the tunica media of the affected coronary artery³. This leads to a longitudinal dissection plane causing external compression of the true lumen. Two mechanistic hypotheses have been proposed. The inside-out hypothesis suggests an endothelial-intimal disruption ('dissection flap') as the primary event allowing blood to enter the sub-intimal space, whereas the outside-in hypothesis suggests the primary event is a *de novo* intramural bleed^{1,2,4}. One clinical imaging study reported an increase in vasa vasorum density as a potential source for an intramural bleed⁵, although a subsequent larger study did not replicate this finding⁶. A role for inflammation^{7,8} and abnormalities of connective tissue⁹ in the pathophysiology of SCAD have also been proposed. Indeed, inflammatory cell infiltration of the peri-adventitial tissue surrounding the affected coronary has often been described as a component of the histopathological picture of SCAD in autopsy reports, although the relationship to the SCAD event is unclear¹⁰. Inflammatory disorders and hereditary connective tissue disorders are reported in SCAD survivors, although precise mechanisms are not known¹¹.

In this study we aimed to investigate the spectrum of histological findings of SCAD from the largest reported autopsy series assembled to date and to study the dermal collagen ultrastructure

of SCAD survivors to explore the implications of these findings both for clinical pathology and our understanding of the pathophysiology of this condition.

Methods

Study Population

The study was conducted according to the principles of the Declaration of Helsinki. Autopsy-diagnosed SCAD cases who were referred with SCD were identified retrospectively from international cardiovascular pathology centers: the UK CRY (Cardiac Risk in the Young) database (St George's hospital and Royal Brompton Hospital, London, UK); the Victorian Institute of Forensic Medicine (VIFM, Melbourne, Australia) and the University of Utrecht Medical Center (Utrecht, the Netherlands). Ethical approval for this study was granted in the UK (REC reference is 10/H0724/38), the VIFM (in accordance with section 2.3.5 of the NHMRC National Statement on Ethical Conduct in Research and the conditions set out in the Coroners Act 2008 (Victoria) - reference EC01/2017) and the Netherlands (the study and coding of human material met the criteria of the Netherlands Code of Conduct for the responsible use of human tissue for medical research as approved by the local Biobank Review Committee of the University Medical Center Utrecht (protocol number 15-252)). Age- and sex-matched controls were identified from the CRY archives as individuals who suffered presumed sudden arrhythmic death syndrome (SADS) with a morphologically normal heart at autopsy, without evidence of SCAD or other obvious pathology. All cases underwent either coronial autopsy in accordance with legal practice appropriate to the relevant national jurisdiction or routine autopsy for which consent was given by their next of kin. Permission for further evaluation of material from the autopsies without informed consent was provided by the relevant ethics committee as detailed above and in accordance with relevant national legislation for the handling of human tissue.

Consecutive SCAD cases and healthy volunteers (HV) were recruited to the UK Spontaneous Coronary Artery Dissection (UKSCAD) Study (ISRCTN42661582). Patients with SCAD are recruited from across the UK by self-referral, primary care physician referral and referral from the clinical team at the index presenting hospital. HV were defined as individuals aged 18 and above who have never been diagnosed with any chronic condition and do not take any regular medications (except for hormonal contraception). All participants provided fully informed signed consent. The protocol was approved by the UK Health Research Authority (14/EM/0056).

A visual summary of the study design and different study populations/groups is shown in Supplementary Figure 1.

Patient characteristics

For autopsy cases, demographics, circumstances of death, clinical data and macroscopic findings for each case were obtained from the coroner referral letters and reports. Information was sought on previous cardiac signs/symptoms, history of pregnancy or post-partum at time of death, family history of connective tissue disorders or SCD, drug and other medication use. N=27 autopsy cases had sufficient details regarding the circumstances of death and prior symptoms described by the individual, based on which the time period between onset of symptoms and death could be determined as < 24 hours (defined as “rapid-onset death”) or ≥ 24 hours (“delayed-onset death”). For the SCAD cases and HV population, demographic information, medical history and a detailed history of the SCAD event (if applicable) were obtained from medical records and directly from the subject. Pregnancy-associated SCAD (P-SCAD) was defined as SCAD occurring during gestation or within 12 months of delivery. Hypertension and dyslipidaemia were defined by the need for active treatment prior to SCAD.

Histopathology and immunohistochemistry

Hematoxylin & Eosin (H&E), as well as Elastic Van-Giesson (EVG)-stained sections of culprit and non-culprit coronaries were examined under light microscopy. All cases examined had at least one H&E-stained coronary artery section from the left main stem, as well as one of the proximal and one of the distal part of the three coronary arteries in addition to sections of the site of dissection.

Immunohistochemistry (IHC) was performed in a subset of n=20 SCAD cases, where blocks of the SCAD-affected coronary artery were available. As a comparator control group, we randomly selected N=10 age- and sex-matched SADS cases from the CRY archive. Sections were cut from paraffin-embedded tissue and fixed on SuperFrost slides. IHC was undertaken for the following targets: CD68 (MenaPath monoclonal KP1, Menarini Diagnostics, Berkshire, UK); CD3 (ab5690, Abcam, Cambridge, UK); CD31 (ab28364, Abcam), α -smooth muscle actin (ab7817, Abcam); CD34 (07-3403, ThermoFisher, UK). Staining was conducted on a Ventana Benchmark Ultra autostainer as per manufacturer's guidelines, using the Optiview DAB kit for detection of targets. To quantify vasa vasorum (VV) density in the vasculature, IHC was undertaken for CD31 (Platelet endothelial cell adhesion molecule (PECAM), abundantly present in endothelial cell junctions). VV were quantified by counting the number of CD31+stained vascular structures within the media and adventitia of the coronary sections. Adjustment for vessel size was performed by dividing the number of VV by the maximal diameter of the coronary section studied. Additional analyses were undertaken by quantifying the total CD31+ staining within the tunica media of the coronary¹². Staining for CD34, expressed on the surface of endothelial progenitor cells and mature endothelium, was used as a comparable positive control. All image analyses were performed using ImageJ software¹³.

Electron microscopy

Dermal skin biopsies were collected, after local anaesthesia, through resection of a small ellipse (5-6 mm) on the inner side of the left upper arm. Skin biopsies were collected in 5 ml of cold filtered 2.5% glutaraldehyde solution (Glutaraldehyde 25% EM Grade Agar Scientific, Essex, UK) diluted in phosphate buffer (PB) 0.1 M (Sigma Aldrich, UK). Each fixed tissue was then cut longitudinally into 3 smaller pieces of 1 mm width and further fixed in glutaraldehyde 2.5% solution from 2 hours up to overnight. Tissue sections were then washed in PB 0.1M and secondarily fixed in 1% osmium tetroxide (Agar Scientific, Essex, UK) dissolved in potassium ferricyanide 1.5% (Sigma-Aldrich, UK) for 90 minutes. Sections were then washed in distilled de-ionised water, dehydrated through a series of 70%, 90% and 100% analytical grade ethanol (Sigma-Aldrich, UK) and processed in a gradually increasing concentrations of epoxy resin (Agar Scientific, Essex, UK) dissolved in propylene oxide (Sigma-Alrich, UK). Finally, the specimens were oriented in order to show the full thickness of dermis and embedded in pure resin. Using a Leica UM UC7 microtome, the resin blocks were trimmed to thin sections (70 nm) and placed on copper grids (Agar Ltd, Essex, UK). Sections were counterstained using 2% uranyl acetate (Agar Scientific, Essex, UK), followed by the immersion in a lead citrate solution, an in-house solution obtained by mixing lead nitrate (Agar Ltd, Essex, UK) and sodium citrate (Sigma-Alrich, UK). The sections were viewed with a JEOL JEM-1400 transmission electron microscope (TEM) with an accelerating voltage of 100 kV using an Olympus Megaview III with iTEM software digital camera. Images of collagen fibrils, elastin and fibroblast cells were all taken in the mid-reticular dermis. Collagen fibrils minimum diameter were measured in at least 5-6 images of transversal section orientation in at least 3 different collagen bundles. The measurements were performed by using a macro designed with the ImageJ software that allowed to measure about 2000-3000 fibril diameters per subject. Images of collagen fibrils in transverse sectional orientation were also examined for the presence of irregular fibrils (fibrils with irregular edges) in 8 to 10 different collagen bundles

distributed in 4 to 5 areas of the copper grid. An average of 8 images of elastin and fibroblasts per subject were also taken and the widest diameter in each image, as well as for the diameters of irregular fibrils, were measured by post analysis of the images with ImageJ. Elastin images were qualitatively analysed for the presence of features reported in hereditary connective tissue disorders such as frayed edges, moth eaten edges, calcified microcavities, dense internal spots, thick surface coat and indentations^{14, 15}. A percentage was then calculated for each feature observed in each subject. All analysis was conducted blinded to SCAD and HV status.

Statistical analysis

Summary statistics are provided for all variables, including means \pm standard errors for continuous variables and counts and percentages for categorical variables. Continuous variables were tested for normality using Kolmogorov-Smirnov test, and by visual inspection of the data.

When comparing the UKSCAD cohort with the autopsy cases, as well as in the histology and IHC experiment analyses, differences in continuous and categorical variables were tested using independent sample t-test or Mann-Whitney U-test and Fisher exact tests respectively.

In the electron microscopy experiments, univariate and multivariable regression analyses were carried out to test the impact of the most relevant clinical data (group SCAD vs HV; Beighton score >4 vs <4 ; number of pregnancies $3+$ vs <3 and age) on the quantitative and qualitative variables measured in the collagen fibrils, elastin and fibroblasts. For continuous outcomes linear regression was performed and mean differences presented. For count outcomes Poisson regression was employed and incident rate ratios presented. For binary outcomes, logistic regression was performed and odds ratios presented. All estimates are presented with 95% confidence intervals (CIs) and p-values. A p-value <0.05 was considered statistically

significant. All statistical analyses were performed using SPSS version 20.0 or GraphPad Prism version 8.0.

Results

Characteristics of autopsy cases and the UKSCAD cohort

A total of 36 autopsy cases of SCAD were studied from 1996-2016. None of the cases had a diagnosis of SCAD prior to death. The case series consisted of n=29 females (81%) with an average age of 49.4 ± 2.5 (range 26-78 years). Three of the patients were P-SCAD, accounting for 10% of females in the case series. The prevalence of cardiovascular risk factors is shown in Table 1. None of the cases had a known inflammatory disorder, connective tissue disorder or relevant family history.

The demographics and risk factors were compared with the UKSCAD cohort (Table 1). Although in both groups most patients were female, there was a significantly higher percentage of female individuals in the UKSCAD cohort compared to the autopsy cases (342/359, 95% versus 29/36, 81%; $p=0.0004$). The percentage of P-SCAD cases was similar between the two groups. Autopsy cases had higher BMI ($p=0.0290$), higher prevalence of active smoking ($p=0.0014$) and dyslipidemia ($p=0.0114$).

Macroscopic examination

All autopsy cases involved a single coronary artery (example of typical macroscopic findings in Supplementary Figure 2). Localization of SCAD in the autopsy series was compared with angiographic data from the SCAD-survivor cohort (Table 2). There were a significantly higher proportion of SCAD autopsy cases involving the left main stem (LMS) or proximal coronary artery segments compared to SCAD survivors (autopsy - 20/36, 56% versus survivors 64/359, 18%; $p<0.0001$). These included n=3 cases originating in the LMS but also extending into the left anterior descending (LAD) artery. There were significantly more SCAD cases involving

the LAD, predominantly in the mid-distal vessel (survivors – 221/359, 61% versus autopsy cases - 12/36, 33%; $p=0.003$). In the autopsy case series, the extent of the dissection along the length of the culprit vessel varied from 5 mm to >50 mm.

In two-thirds of the autopsy cases ($n=24$), there was no evidence of necrotic myocardium on either macro- or subsequent microscopic examination. Of the 3 P-SCAD cases in the autopsy series, two originated from the proximal LAD and one from the distal left circumflex (LCx), extending into the posterior descending artery (PDA) and in contrast to non-P-SCAD autopsy cases, all P-SCAD cases were associated with necrosis of the underlying myocardium corresponding to the affected vessel.

Microscopic examination

The microscopy findings are presented systematically from adventitia to intima.

Inflammatory cell infiltrate

There was substantial heterogeneity in the degree of inflammatory cell infiltrate in the sections studied. One-third ($n=12$) of autopsy cases had minimal inflammatory cell infiltrate, whilst two-thirds of the cases ($n=24$) displayed significant infiltration with neutrophils/macrophages, lymphocytes and/or eosinophils in the adventitia with varying degrees of extension into the medial layer. $N=11$ of those cases showed fully organized peri-adventitial fibrous tissue. There were only very rare giant cells around the elastic fibers of the dissected segments. In all cases, the inflammatory cell infiltrate was limited to sections containing the false lumen and was not present in healthy, non-dissected, proximal or distal sections of the culprit and non-culprit coronaries.

To compare the SCAD inflammatory cell infiltrate with the established histopathology of medium- and large-vessel arteritides, we performed IHC for CD68 (surface marker of macrophages) and CD3 (surface marker of T-lymphocytes) and compared with age- and sex-

matched control cases. There was, as expected, significantly higher infiltration of CD68+ and CD3+ cells in the peri-adventitial tissues surrounding a SCAD section compared to control cases (Figure 1A&B and microphotographs 1C-H)). In SCAD cases with significant inflammation, there was abundant CD68+ staining throughout the adventitial infiltrate, extending into the perivascular adipose tissue and in the media surrounding the dissection plane and hematoma. (Figure 1E). Similarly, there was significant, albeit less pronounced staining for CD3, which appeared to be more spatially localized over the adventitial border of the vascular wall, as well as the outer rim of the media and adventitial inflammatory infiltrate (Figure 1G).

We next assessed the association between time elapsed from symptom onset to death and degree of inflammatory infiltrate. Two researchers, both blinded to clinical details, independently analyzed n=27 cases for whom symptom-to-death time was available, semi-quantifying the degree of inflammatory cell infiltrate as “high” or “low/absent”. There was 95% observer concordance. The degree of peri-adventitial inflammatory cell infiltration was significantly associated with a longer time period from symptom onset to death (Figure 2A, p=0.006; example Figures 2B-2C). Similarly, IHC staining for CD68+ (Figure 2D-F) and CD3+ (Figure 2G-I) showed a similar significant link between abundant cellular staining and longer time interval from symptom onset to death.

In addition to this temporal association, we sought to establish a spatial association between inflammation and the dissected media. In the n=18 autopsy cases that exhibited high inflammatory infiltrate, there was a significantly larger surface area of peri-adventitial reactive tissue adjacent to dissected versus non-dissected segments of the coronary sections examined, after adjusting for the percentage of total vascular circumference affected (Figure 3A-B, p<0.001). Furthermore, in H&E sections the number of peri-adventitial inflammatory cells surrounding the dissected segment was significantly higher compared to the non-dissected

segment, adjusted for the percentage of vessel circumference affected by the dissection (Figure 3C-D, $p < 0.0001$). These results were replicated when examining the number of CD68+ macrophages (Figure 3E-F, $P < 0.0001$) and CD3+ T-lymphocytes (Figure 3G-H, $P < 0.0001$) corresponding to the dissected vs. non-dissected segment in IHC analysis.

Vasa vasorum

After adjusting for vessel diameter, no significant differences in the density of vasa vasorum were found between SCAD sections and controls (Figure 4A). Total CD31 staining (Platelet endothelial cell adhesion molecule (PECAM-1), expressed on the surface of endothelial cells) in the media and adventitia also did not differ between the two groups (Figure 4B-D). When comparing SCAD autopsy cases with rapid- versus delayed-onset death, we observed a trend towards denser vasa vasorum (Figure 4E) and more abundant medial and adventitial CD31 staining (Figure 4F-H), although the association did not reach statistical significance. The distribution of CD34 staining was similar, confirming the structures stained as vasa vasorum (Supplementary Figure 3).

Medial dissection and intramural hematoma

In most cases ($n=31$, 86.1%) the dissection event occurred near the outer media, close to the adventitial border. In the remaining cases, the medial intramural hematoma was localized close to the internal elastic lamina (IEL).

The proportion of the total coronary circumference affected varied widely both within and between cases. Some sections displayed a small intramural hematoma accounting for less than 10% of the vessel medial area (example Figure 5A); on the other hand, more proximal sections belonging to the same case displayed a false lumen enveloping almost the entirety of the coronary circumference (Figure 5B).

The appearance and constituents of the false lumen were heterogeneous. Some cases displayed dense red clot with trapped white cell nuclei and minimal fibrin formation (Figure 5C). Other cases had varying degrees of mixed layers of fibrin formation, with almost distinct “compartmentalization” of different segments of the intramural hematoma, giving a “trabeculated” appearance, akin to the so called lines of Zahn seen in fresh thrombus (Figure 5D).

Intimal features & atherosclerotic changes

More than half (n=28, 78%) of the autopsy cases studied displayed some intimal changes. These ranged from mild to moderate thickening (a recognized feature of ageing) but also included changes consistent with underlying atherosclerosis. Approximately half of the cases (n=17, 47%) had mild to moderate atherosclerotic changes in both culprit and non-culprit coronary arteries. These changes were mostly limited to early neo-intima formation, with proliferation of vascular smooth muscle cells and sometimes formation of foam cells in the intima. Only one case displayed significant atheroma (80% stenosis) on macroscopic examination, but in a non-dissected coronary vessel.

No recognized histological features of fibromuscular dysplasia were identified FMD is characterized by thickening and proliferation of the intimal layer and obliteration of the medial layer through extensive, dense, deeply stained collagen deposition, as well as fragmentation of the internal and/or external elastic lamina. These features are prominent in the example provided in Supplementary Figure 4, which displays two internal mammary arteries from UMC archives, showing typical FMD features. These features were absent in the SCAD autopsy cases studied: figure 6 shows a typical SCAD case, displaying a minor degree of intimal thickening and collagen deposition, with intact tunica media in the non-dissected segment and without fragmentation of the elastic laminae. Specifically none of the cases examined

demonstrated the extensive, dense, deeply-stained collagen deposition seen in fibromuscular dysplasia (Example Figure 6A&6B). To further confirm presence of intact endothelial cells, we performed IHC staining for CD31 (Platelet endothelial cell adhesion molecule (PECAM-1)). Staining for this mature endothelial cell marker showed normal presence of endothelial cells in the intima of all histological sections studied (Example Figure 6C). EVG staining also did not reveal evidence of excessive collagen deposition in the intima or the media, which is distinct from the mild fibroelastic intimal thickening seen in some cases (example Figure 6B). In addition, IHC for α -smooth muscle actin showed a normal pattern of staining across the non-dissected segments of the media in SCAD sections (Example Figure 6D).

We did not observe evidence of internal elastic lamina (IEL) degradation or fragmentation in any of the sections studied or differences when compared to control cases (example Figure 6B).

Extra-coronary arterial findings

No FMD in extra-coronary arteries was reported on the autopsy reports of the SCAD cases. Complete non-coronary arterial material was however not available for examination. Non-coronary arteries were examined from 19 autopsy cases. No FMD was identified from 12 renal arteries, 7 renal arterioles, 1 splenic artery, 1 vertebral artery, 1 aorta and 1 cerebral artery examined.

Electron Microscopy

Dermal connective tissue from 31 patients and 16 healthy volunteers was assessed by TEM. Demographic characteristics and cardiovascular risk factors can be found in Table 3. No significant differences were found in the size of the major constituents of extracellular matrix (Figure 7); fibroblasts and their subcellular synthetic organelles (Supplementary Figure 5); or features of elastin damage (Supplementary Figure 6) between SCAD cases and HV.

Univariate and multivariable analyses are presented in Supplementary Tables 1 and 2. This demonstrated a significant effect of age on minimum collagen fibril diameter ($p=0.0011$), the number of irregular fibrils ($P=0.015$) and elastin calcified microcavities ($p=0.0031$). In addition, significant differences between SCAD and HV was found for elastin thick surface coat ($p=0.0285$) and elastin calcified microcavities ($p=0.0491$).

Discussion

We present the largest study to date of SCAD coronary histopathology and the first systematic assessment of dermal collagen ultrastructure in SCAD survivors. We report, firstly, that myocardial necrosis is absent in a majority of autopsy cases suggesting a rapid or arrhythmic death. Secondly, inflammatory infiltration develops over time and likely constitutes a healing response to injury. Thirdly, we find no evidence of endothelial/intimal injury, no coronary histological features of fibromuscular dysplasia, and no evidence of an increased vasa vasorum density in SCAD. Finally, we show no ultra-structural differences in dermal collagen and no evidence of changes in cellular activity of skin fibroblasts in SCAD. Nevertheless, some features of elastin damage do appear to significantly differ between the two groups.

The study findings have important implication for the autopsy assessment of SCD. The presence of more proximal dissections when compared to patients surviving to angiography is consistent with higher risk cases leading to fatality. However, the lack of myocardial infarction in a majority of cases suggests many deaths are arrhythmic and an absence of myocardial necrosis cannot rule out this diagnosis. These findings also suggest some patients with shorter, more distal SCAD presenting with arrhythmic death may be missed at autopsy unless this diagnosis is carefully excluded by systematic assessment of the entire coronary tree, as suggested by a previous smaller case series³. The finding that P-SCAD was associated with more extensive myocardial infarction requires validation but is consistent with a number of

studies reporting P-SCAD is a more extreme phenotype^{16, 17}. This, coupled with the recent demonstration that post-menopausal women with SCAD may have a more benign phenotype than pre-menopausal women¹⁸, suggests changes in female sex hormones may have a role in determining the severity of SCAD at presentation, although the mechanism remains unclear.

A number of hypotheses as to the arterial vulnerability and pathophysiological mechanism underlying SCAD have been proposed, to which our data provide novel insights. Although it was not possible to serially section the entire coronary tree of affected patients, no structural abnormalities of the coronary intimal or the internal elastic lamina were demonstrated, as might be expected for a spontaneous tear to develop (as implied from the inside-out hypothesis). Intracoronary imaging has provided evidence of false lumen pressurisation prior to the development of fenestrations between false and true lumens and angiographic findings have shown these fenestrations occur after the development of intramural haematoma and not as a prerequisite for SCAD^{6, 19}. These findings taken together are supportive of the outside-in hypothesis as the predominant mechanism for SCAD. Additionally coronary microvessels have been proposed as the potential source of intramural bleeding in SCAD. A previous intracoronary imaging study reported an increase in vasa vasorum density in SCAD coronaries⁵ although this was not confirmed in a subsequent larger series⁶. This histological study confirms no evidence for increased vasa vasorum density suggesting that absolute vessel density may be less important than the vulnerability of traversing microvessels and the disrupting forces to which they are subjected. It has been demonstrated that adventitial vasoactive factors play an important role in regulating coronary arterial tone leading to speculation of an additional potential element to the outside-in pathophysiological hypothesis of SCAD²⁰.

A significant proportion of patients with SCAD have been shown to have co-existent remote arteriopathies, particularly the ‘string-of-beads’ sign of radiological fibromuscular dysplasia (FMD)^{1, 2}. The exact proportion of SCAD cases with extra-coronary arteriopathies is unclear

due to variations in the definitions and imaging modalities used in different studies^{1, 21}. One recent study even reported 100% of SCAD cases had radiological arterial “abnormalities” of some sort²². This has led to speculation that SCAD arises primarily as a complication of pre-existent coronary histological FMD²³. In this study the typical histopathological features of FMD were not seen in the coronary artery sections studied, suggesting that changes of localised coronary histological FMD are not a pre-requisite to SCAD in many cases. It is therefore likely that other, more subtle changes in the coronary vessel wall, such as differences in cell-cell adhesion or extracellular matrix function, are responsible for the vulnerability to SCAD. Histological FMD was not found on a limited review of available non-coronary arterial material from the autopsy cases. This may represent incomplete sampling but it remains to be confirmed that the ‘string-of-beads’ appearance of radiological FMD seen in SCAD invariably corresponds to histological changes consistent with the pathological definitions of FMD. The only reported post mortem case presenting the gross pathological appearances of a renal artery ‘string-of-beads’, does not describe the histological findings of this artery²⁴. In this study we are unable to definitively address the question as to whether the coronary histology of patients with SCAD and extra-coronary arteriopathies (including the radiological string-of-beads) differs from SCAD cases without such arteriopathies. A future prospective series with systematic serial sectioning of relevant arterial beds will be required to address these questions definitively. The low rates of atherosclerotic changes seen in the autopsy cases may reflect the low risk profile of this predominantly female population but is also consistent with recent findings suggesting an opposing influence of common genetic variants on SCAD versus ischaemic heart disease risk^{25, 26}.

Previous histopathological case reports have described SCAD as a mono-arteritis because of the density of the reported associated inflammatory infiltrate^{7, 8}. Our study presents the most comprehensive evidence so far supportive that coronary inflammation in SCAD is a time

dependent and localised healing response to the injury rather than a causal vasculitic process. This inflammatory infiltrate is distinct from that of medium- and large-vessel arteritides: There were scarcely any giant cells noted, a predominant feature in giant cell arteritis (GCA)²⁷. The predominant cell type was CD68+ macrophages, as opposed to GCA and Takayasu's arteritis, where the infiltrate is primarily CD3+ T-cell abundant²⁷. Eosinophilic infiltration was not a consistent global feature across the SCAD case series as described in eosinophilic coronary periarteritis²⁸. Our findings are consistent with the fact that, although inflammatory disorders are often reported as a predisposing condition in SCAD¹¹, rates of inflammatory diseases are probably similar to the general population^{29,30}.

SCAD is associated with hereditary connective tissue disorders in a small proportion of cases^{9,31,32}. Features of hypermobility have also been described in a subgroup of SCAD survivors. This has led to speculation that even without a monogenetic cause, abnormalities of connective tissue might be a common mechanism underlying SCAD^{1,2}. Abnormalities of dermal collagen ultrastructure have been shown in a range of established connective tissue disorders¹⁵. We found no generalizable difference in a range of connective tissue ultrastructural features on blinded analysis. Importantly, previously reported effects of age³³ on collagen fibril size and the number of irregular fibrils were confirmed, providing effectively a positive control within the analysis. Some features of elastin damage were different between healthy volunteers and SCAD survivors, suggesting possible underlying predisposition towards more unstable elastin in these patients. These findings are hypothesis-generating and will require further validation but are in keeping with recent genetic studies^{9,34} showing causal connective tissue disorder variants in SCAD affect only <5% of index cases and suggests ultrastructural changes in dermal connective tissue are not a common feature in SCAD. Future assessment in demographic and genetic subgroups will be of interest.

Limitations

;

SCAD leading to SCD is rare, thus making a prospective unbiased design logistically impossible. As a retrospective observational study, we cannot conclude that the associations demonstrated are causative. All SCAD autopsy cases were initially referred for clinical autopsy and as such, it was impossible to employ a uniform methodology or sequential sectioning of the entire length of the coronary tree. Our ethical permissions did not permit genetic analysis of autopsy cases. As most autopsies are initially performed by non-cardiovascular pathologists and the heart (only) is retained for later examination by a cardiovascular pathologist, limited non-coronary arteries were available for assessment. Interpretation of the frequency of non-coronary arteriopathies is therefore limited by incomplete sampling. The numbers of included patients will impact on power meaning small effects in the measured indices may not be demonstrated. Dermal connective ultrastructure was used as a surrogate for coronary connective tissue as TEM could not be undertaken on the dissected coronaries, given that fresh tissue is required.

Conclusions

Care is required during autopsy for SCD to exclude SCAD, particularly when affecting more distal coronary locations and presenting without myocardial necrosis. This study found no supporting evidence for a causal role for peri-coronary inflammation, which is more likely an evolving response to injury than a coronary mono-arteritis triggering a SCAD event. We also found no evidence to support the inside-out hypothesis, no features of coronary fibromuscular dysplasia, and no evidence for an increased vasa vasorum density as the primary source for intramural bleeding. Finally, we find no generalized changes in dermal collagen ultrastructure, suggesting these changes may not be a prime pathophysiological driver in most patients.

Data availability statement

The data underlying this article will be shared on reasonable request to the corresponding author.

Funding

This work was supported by BeatSCAD, the British Heart Foundation (BHF) [PG/13/96/3060], the National Institute for Health Research (NIHR) rare disease translational collaboration and the Leicester NIHR Biomedical Research Centre. We also acknowledge Cardiac Risk in the Young (CRY) UK, the charity which supports MNS' laboratory.

Author Contribution Statement

All authors contributed to the design of the work, interpretation of the data and the final writing of the manuscript. M.M., FS and AB additionally contributed to acquisition and analysis of the data and CB to the statistical analysis of the data. D.A. & M.S. are accountable for all aspects of the work and undertake to ensure that questions related to the accuracy or integrity of any part of the work are appropriately investigated and resolved.

Acknowledgments

We are grateful for the support of SCAD survivors, the families of deceased SCAD victims and our non-SCAD and healthy controls. We thank our clinical and pathology colleagues who have referred SCAD cases to our research study. We specifically acknowledge the support of Jenny Middleton, Jane Plume, Donna Alexander, Sue Sterland, Daniel Lawday, Emma Beeston, Tara Maitland, Andrea Marshall for all their support for SCAD research. We acknowledge the leadership of the ESC-ACCA SCAD Study Group.

Conflict of Interest

Dr Adlam has received funding to support a clinical research fellow from Abbott vascular. He has also received funding from Astra Zeneca inc. for unrelated research and has conducted unrelated consultancy for GE inc. All other authors have reported that they have no relationships relevant to the contents of this paper to disclose.

References

1. Adlam D, Alfonso F, Maas A, Vrints C, Writing C. European Society of Cardiology, acute cardiovascular care association, SCAD study group: a position paper on spontaneous coronary artery dissection. *Eur Heart J* 2018;**39**:3353-3368.
2. Hayes SN, Kim ESH, Saw J, Adlam D, Arslanian-Engoren C, Economy KE, Ganesh SK, Gulati R, Lindsay ME, Mieres JH, Naderi S, Shah S, Thaler DE, Tweet MS, Wood MJ, American Heart Association Council on Peripheral Vascular D, Council on Clinical C, Council on C, Stroke N, Council on G, Precision M, Stroke C. Spontaneous Coronary Artery Dissection: Current State of the Science: A Scientific Statement From the American Heart Association. *Circulation* 2018;**137**:e523-e557.
3. Desai S, Sheppard MN. Sudden cardiac death: look closely at the coronaries for spontaneous dissection which can be missed. A study of 9 cases. *The American journal of forensic medicine and pathology* 2012;**33**:26-29.
4. Vrints CJ. Spontaneous coronary artery dissection. *Heart* 2010;**96**:801-808.
5. Kwon TG, Gulati R, Matsuzawa Y, Aoki T, Guddeti RR, Herrmann J, Lennon RJ, Ritman EL, Lerman LO, Lerman A. Proliferation of Coronary Adventitial Vasa Vasorum in Patients With Spontaneous Coronary Artery Dissection. *JACC Cardiovascular imaging* 2016;**9**:891-892.
6. Jackson R, Al-Hussaini A, Joseph S, van Soest G, Wood A, Macaya F, Gonzalo N, Cade J, Caixeta A, Hlinomaz O, Leinveber P, O'Kane P, Garcia-Guimaraes M, Cortese B, Samani NJ, Escaned J, Alfonso F, Johnson T, Adlam D. Spontaneous Coronary Artery Dissection: Pathophysiological Insights From Optical Coherence Tomography. *JACC Cardiovascular imaging* 2019;**12**:2475-2488.
7. Carreon CK, Esposito MJ. Eosinophilic coronary monoarteritis. *Archives of pathology & laboratory medicine* 2014;**138**:979-981.
8. Mandal R, Brooks EG, Corliss RF. Eosinophilic Coronary Periarteritis with Arterial Dissection: The Mast Cell Hypothesis. *Journal of forensic sciences* 2015;**60**:1088-1092.
9. Henkin S, Negrotto SM, Tweet MS, Kirmani S, Deyle DR, Gulati R, Olson TM, Hayes SN. Spontaneous coronary artery dissection and its association with heritable connective tissue disorders. *Heart* 2016;**102**:876-881.
10. Buja LM, Butany J. Cardiovascular Pathology. Elsevier, 4th ed. 2016.
11. Saw J, Starovoytov A, Humphries K, Sheth T, So D, Minhas K, Brass N, Lavoie A, Bishop H, Lavi S, Pearce C, Renner S, Madan M, Welsh RC, Lutchmedial S, Vijayaraghavan R, Aymong E, Har B, Ibrahim R, Gornik HL, Ganesh S, Buller C, Matteau A, Martucci G, Ko D, Mancini GBJ. Canadian spontaneous coronary artery dissection cohort study: in-hospital and 30-day outcomes. *Eur Heart J* 2019;**40**:1188-1197.
12. Billaud M, Donnenberg VS, Ellis BW, Meyer EM, Donnenberg AD, Hill JC, Richards TD, Gleason TG, Phillippi JA. Classification and Functional Characterization of Vasa Vasorum-Associated Perivascular Progenitor Cells in Human Aorta. *Stem Cell Reports* 2017;**9**:292-303.

13. Schneider CA, Rasband WS, Eliceiri KW. NIH Image to ImageJ: 25 years of image analysis. *Nat Methods* 2012;**9**:671-675.
14. Kobayashi T. Dermal elastic fibres in the inherited hypermobile disorders. *J Dermatol Sci* 2006;**41**:175-185.
15. Hermanns-Le T, Pierard GE. Ultrastructural alterations of elastic fibers and other dermal components in ehlers-danlos syndrome of the hypermobile type. *Am J Dermatopathol* 2007;**29**:370-373.
16. Tweet MS, Hayes SN, Codsí E, Gulati R, Rose CH, Best PJM. Spontaneous Coronary Artery Dissection Associated With Pregnancy. *Journal of the American College of Cardiology* 2017;**70**:426-435.
17. Havakuk O, Golland S, Mehra A, Elkayam U. Pregnancy and the Risk of Spontaneous Coronary Artery Dissection: An Analysis of 120 Contemporary Cases. *Circulation Cardiovascular interventions* 2017;**10**:e004941.
18. Díez-Villanueva P, García-Guimaraes MM, Macaya F, Masotti M, Nogales JM, Jiménez-Kockar M, Velázquez M, Lozano I, Moreu J, Avanzas P, Salamanca J, Alfonso F. Spontaneous Coronary Artery Dissection and Menopause. *Am J Cardiol* 2021;S0002-9149(21)00147-8. doi: 10.1016/j.amjcard.2021.02.007
19. Waterbury TM, Tweet MS, Hayes SN, Eleid MF, Bell MR, Lerman A, Singh M, Best PJM, Lewis BR, Rihal CS, Gersh BJ, Gulati R. Early Natural History of Spontaneous Coronary Artery Dissection. *Circulation Cardiovascular interventions* 2018;**11**:e006772.
20. Meyer MR, Barton M. Role of Perivascular Adipose Tissue for Sex Differences in Coronary Artery Disease and Spontaneous Coronary Artery Dissection (SCAD). *Endocrine and Metabolic Science* 2021;**2**:100068.
21. Gornik HL, Persu A, Adlam D, Aparicio LS, Azizi M, Boulanger M, Bruno RM, de Leeuw P, Fendrikova-Mahlay N, Froehlich J, Ganesh SK, Gray BH, Jamison C, Januszewicz A, Jeunemaitre X, Kadian-Dodov D, Kim ES, Kovacic JC, Mace P, Morganti A, Sharma A, Southerland AM, Touze E, van der Niepen P, Wang J, Weinberg I, Wilson S, Olin JW, Plouin PF. First International Consensus on the diagnosis and management of fibromuscular dysplasia. *Vasc Med* 2019;**24**:164-189.
22. Sharma S, Kadan MI, Duran JM, Ponzini F, Mishra S, Tsiaras SV, Scott NS, Weinberg I, Ghoshhajra B, Lindsay M, Gibson CM, Chi G, Michalak N, Wood MJ. Risk Factors, Imaging Findings, and Sex Differences in Spontaneous Coronary Artery Dissection. *Am J Cardiol* 2019;**123**:1783-1787.
23. Saw J, Bezerra H, Gornik HL, Machan L, Mancini GB. Angiographic and Intracoronary Manifestations of Coronary Fibromuscular Dysplasia. *Circulation* 2016;**133**:1548-1559.
24. Moulson N, Kelly J, Iqbal MB, Saw J. Histopathology of Coronary Fibromuscular Dysplasia Causing Spontaneous Coronary Artery Dissection. *JACC Cardiovascular interventions* 2018;**11**:909-910.
25. Adlam D, Olson TM, Combaret N, Kovacic JC, Iismaa SE, Al-Hussaini A, O'Byrne MM, Bouajila S, Georges A, Mishra K, Braund PS, d'Escamard V, Huang S, Margaritis M, Nelson CP, de Andrade M, Kadian-Dodov D, Welch CA, Mazurkiewicz S, Jeunemaitre X, Consortium D, Wong CMY, Giannoulatou E, Sweeting M, Muller D, Wood A, McGrath-Cadell L, Fatkin D, Dunwoodie SL, Harvey R, Holloway C, Empana JP, Jouven X, Group CADS, Olin JW, Gulati R, Tweet MS, Hayes SN, Samani NJ, Graham RM, Motreff P, Bouatia-Naji N. Association of the PHACTR1/EDN1 Genetic Locus With Spontaneous Coronary Artery Dissection. *Journal of the American College of Cardiology* 2019;**73**:58-66.
26. Saw J, Yang M-L, Trinder M, Tcheandjieu C, Xu C, Starovoytov A, Birt I, Mathis MR, Hunker KL, Schmidt EM, Jackson L, Fendrikova-Mahlay N, Zawistowski M, Brummett CM, Zoellner S, Katz A, Coleman DM, Swan K, O'Donnell CJ, Assimes TL, O'Donnell CJ, Zhou X, Li JZ, Gornik HL, Assimes TL, Stanley JC, Brunham LR, Ganesh SK, Million Veteran P. Chromosome 1q21.2

- and additional loci influence risk of spontaneous coronary artery dissection and myocardial infarction. *Nature Communications* 2020;**11**:4432.
27. Kurata A, Saito A, Hashimoto H, Fujita K, Ohno SI, Kamma H, Nagao T, Kobayashi S, Yamashina A, Kuroda M. Difference in immunohistochemical characteristics between Takayasu arteritis and giant cell arteritis: It may be better to distinguish them in the same age. *Modern rheumatology* 2019;**29**:992-1001.
 28. Kajihara H, Tachiyama Y, Hirose T, Takada A, Saito K, Murai T, Yasui W. Eosinophilic coronary periarteritis (vasospastic angina and sudden death), a new type of coronary arteritis: report of seven autopsy cases and a review of the literature. *Virchows Archiv : an international journal of pathology* 2013;**462**:239-248.
 29. Kronzer VL, Tarabochia AD, Lobo Romero AS, Tan NY, O'Byrne TJ, Crowson CS, Turley TN, Myasoedova E, Davis JM, 3rd, Raphael CE, Gulati R, Hayes SN, Tweet MS. Lack of Association of Spontaneous Coronary Artery Dissection With Autoimmune Disease. *Journal of the American College of Cardiology* 2020;**76**:2226-2234.
 30. Adlam D, Cortese B, Kadziela J. Autoimmune Disease and Spontaneous Coronary Artery Dissection: Causation Versus Coexistence. *Journal of the American College of Cardiology* 2020;**76**:2235-2237.
 31. Kadian-Dodov D, Gornik HL, Gu X, Froehlich J, Bacharach JM, Chi YW, Gray BH, Jaff MR, Kim ES, Mace P, Sharma A, Kline-Rogers E, White C, Olin JW. Dissection and Aneurysm in Patients With Fibromuscular Dysplasia: Findings From the U.S. Registry for FMD. *Journal of the American College of Cardiology* 2016;**68**:176-185.
 32. Carss KJ, Baranowska AA, Armisen J, Webb TR, Hamby SE, Premawardhana D, Al-Hussaini A, Wood A, Wang Q, Deevi SVV, Vitsios D, Lewis SH, Kotecha D, Bouatia-Naji N, Hesselton S, Iismaa SE, Tarr I, McGrath-Cadell L, Muller DW, Dunwoodie SL, Fatkin D, Graham RM, Giannoulatou E, Samani NJ, Petrovski S, Haefliger C, Adlam D. Spontaneous Coronary Artery Dissection: Insights on Rare Genetic Variation From Genome Sequencing. *Circ Genom Precis Med* 2020;**13**:e003030.
 33. Breiteneder-Geleff S, Mallinger R, Bock P. Quantitation of collagen fibril cross-section profiles in aging human veins. *Human pathology* 1990;**21**:1031-1035.
 34. Kaadan MI, MacDonald C, Ponzini F, Duran J, Newell K, Pitler L, Lin A, Weinberg I, Wood MJ, Lindsay ME. Prospective Cardiovascular Genetics Evaluation in Spontaneous Coronary Artery Dissection. *Circ Genom Precis Med* 2018;**11**:e001933.

Figure legends

Figure 1: Composition of peri-adventitial inflammatory cell infiltrate in SCAD

Compared to age- and sex-matched control cases (n=10), SCAD autopsy cases (n=20) showed significantly higher infiltration with CD68+ macrophages (A, $p < 0.001$) and CD3+ T-cells (B, $p < 0.001$). This infiltrate comprising lymphocytes, macrophages and eosinophils was visualised in H&E staining (C) and spatially analysed with immunohistochemistry. CD68+ cells were abundant throughout (D), whereas CD3+ T-cells were less numerous and localised to the

adventitial border (E). Control sections did not feature these findings (F-H). All comparisons between groups were made using unpaired t-test on log-transformed values.

Figure 2. Association between degree of peri-adventitial inflammatory infiltrate and time interval from SCAD symptom onset to death

Increased degree of peri-adventitial inflammatory cell infiltration was significantly associated with increased time from symptom onset to death (Panel A, n=27, p=0.006, chi-square test). CD68+ and CD3+ staining showing a higher macrophage (Panel B, CD68+, p<0.001, n=17) and T-cell infiltrate (Panel B, CD3+, P=0.03, n=17) in cases with more than 24 hours delay between onset of SCAD-related symptoms and death. Comparisons made using unpaired t-test on log-transformed values.

Panels C-I provide examples of autopsy cases belonging to the delayed-onset (C-F) versus rapid-onset (G-I) death groups.

Figure 3. Association between degree of periadventitial inflammatory infiltrate and proximity to dissected portion of medial layer

In SCAD cases, we observed significantly higher inflammatory area (A, P<0.0001; n=20) and denser peri-adventitial inflammatory cell infiltrate (B, P<0.0001, n=20) adjacent to dissected segments versus non-dissected coronary segments. In a typical SCAD section (C), there is denser reactive adventitial tissue (green arrows) surrounding the intramural hematoma (IH) versus areas adjacent to healthy, non-dissected portions of the medial layer (black arrows). Similarly, IHC showed that the number of CD68+ macrophages (D, P<0.0001, n=20) and CD3+ T-lymphocytes (E, P=0.016, n=20) was higher in the adventitia surrounding the dissected vs. non-dissected coronary circumference. All comparisons between dissected and non-dissected segments were made using paired t-test.

Figure 4. Vasa vasorum density in SCAD

Vasa vasorum (VV) in SCAD coronary sections (n=20) versus control cases (n=10), (Panel A, p=0.47) or total CD31+ optical density in the vascular media adjusted for maximal vessel diameter (Panel B, p=0.09). Panels C&D are representative SCAD and control microphotographs of CD31-stained sections respectively. VV density comparing rapid-onset (<24h from symptom to death) to delayed-onset (>24 h) SCAD fatalities (Panels E&F, G&H representative microphotographs for <24h and >24h groups respectively. P=NS). All comparisons between groups were made using unpaired t-test on log-transformed values.

Figure 5. Intramural haematoma features from the SCAD autopsy case series

Panels A&B: Sequential H&E sections from the same autopsy case. Distally only a small proportion of the total vessel circumference is affected (A), leaving the true lumen (TL) relatively patent, whereas proximally the false lumen envelops almost the entire vessel causing significant luminal compression (B).

Panel C: Intramural hematoma (purple arrow) displaying dense red clot with minimal fibrin formation.

Panel D: Intramural hematoma (purple arrows) showing varying degrees of maturation with fibrin formation, with almost distinct “compartmentalization” of segments within. Yellow arrows: intramural haematoma; TL: true lumen.

Figure 6. Intimal and medial layer features in SCAD

Panel A: H&E staining of SCAD lesion with medial dissection & intramural haematoma (IH) leading to compression true lumen (TL) compression (black arrows). Moderate fibro-elastic

thickening of the endothelial layer (red arrows) but no abnormalities in structure or orientation of medial smooth muscle cells (yellow arrows).

Panel B: Elastic Van-Giesson (EVG) staining. Fibro-elastic intimal thickening is well-delineated (red arrows); the internal elastic lamina clearly visualised and smooth muscle cell medial layer distinguished from intima and adventitia (yellow arrows).

Panel C: CD31 staining shows mature endothelial cells on the intimal surface (green arrows).

Panel D: α SMA showing normal pattern of staining in the non-dissected segment of the media (blue arrows).

Figure 7. Ultrastructural analysis of the main extracellular matrix (ECM) components in SCAD patients versus healthy volunteers (HV).

Elastin diameter (Panel A), collagen fibril minimum length (Panel B) and irregular fibril diameter (Panel C) distributions in SCAD (n=31) versus HV (n=16). Representative images of elastin (D), collagen fibrils (E), and irregular fibrils (F and G). T-test between the averages, standard deviations, minimum and maximum values and ranges of these parameters was performed between SCAD and HV. No significance differences were observed.

Table 1. Demographics & cardiovascular risk factors of autopsy cases and UKSCAD Cohort

	Autopsy cases n=36	UKSCAD cohort n=359	P-value
Female, n (%)	29 (81%)	342 (95%)	p=0.0004
Post-partum [^] , n (%)	3 (10%)	30 (9%)	p=0.7223
Age (years)	49.4±2.5	47.0±0.5	p=0.3491
Body Mass Index (Kg/m ²)	29.6±1.5	26.2±0.3	p=0.0290
Active smoking, n (%)	5 (14%)	14 (4%)	p=0.0014
Hypertension, n (%)	7 (19%)	85 (24%)	p=0.6311
Dyslipidemia, n (%)	7 (19%)	33 (9%)	p=0.0114
Diabetes mellitus, n (%)	1 (3%)	7 (2%)	p=0.4433

[^]Females only. Data presented as N (%) or mean ± standard error.

Table 2. Anatomic localization of culprit lesions in autopsy cases and UKSCAD Cohort

	Autopsy cases n=36	UKSCAD cohort n=359	P-value
LMS (n, % total)	6 (17%)	16 (4%)	p=0.0095
LAD (n, % total)	14 (33%)	234 (65%)	p=0.0033
<i>Proximal (n, % LAD)</i>	9 (75%)	29 (13%)	p<0.001
<i>Mid-Distal (n, % LAD)</i>	3 (25%)	192 (87%)	
LCx (n, % total)	6 (17%)	104 (29%)	p=0.1706
<i>Proximal (n, % LCx)</i>	2 (33%)	13 (14%)	
<i>Mid-Distal (n, % LCx)</i>	4 (67%)	81 (86%)	
RCA (n, % total)	12 (33%)	68 (19%)	p=0.0501
<i>Proximal (n, % RCA)</i>	3 (25%)	6 (9%)	
<i>Mid-Distal (n, % RCA)</i>	9 (75%)	61 (91%)	
Multi-vessel (n, % total)	0	33 (9%)	
<i>Triple vessel (n, %)</i>		6 (1.7%)	

LMS: Left Main Stem; LAD: Left Anterior Descending artery; LCx: Left Circumflex artery; RCA: Right Coronary Artery; mv: multi-vessel.

LMS cases include cases where extension into the LAD was noted. LAD, LCx and RCA cases include all cases where the origin of SCAD lesion was noted within the vessel, including multi-vessel cases.

Table 3. Demographics, cardiovascular risk factors and SCAD event details of SCAD cases & Healthy Volunteers recruited in the electron microscopy studies

	SCAD cases n=31	Healthy Volunteers n=16
Age at biopsy (years)	45.8±1.34	44.0±1.49
Body Mass Index (Kg/m ²)	27.15±1.13	26.37±01.82
Active smoking, n (%)	1 (3.1%)	0
Hypertension, n (%)	8 (25%)	0
Dyslipidemia, n (%)	1 (3.1%)	0
Diabetes mellitus, n (%)	0	0
<hr/>		
P-SCAD, n (%)	5 (15.6%)	N/A
Age at SCAD event (years)	42.4±1.39	N/A
Multivessel SCAD, n (%)	5 (15.6%)	N/A
Recurrent SCAD, n (%)	4 (12.5%)	N/A

Continuous variable values presented as mean±SEM. SCAD: Spontaneous Coronary Artery Dissection; P-SCAD: Pregnancy-associated SCAD.



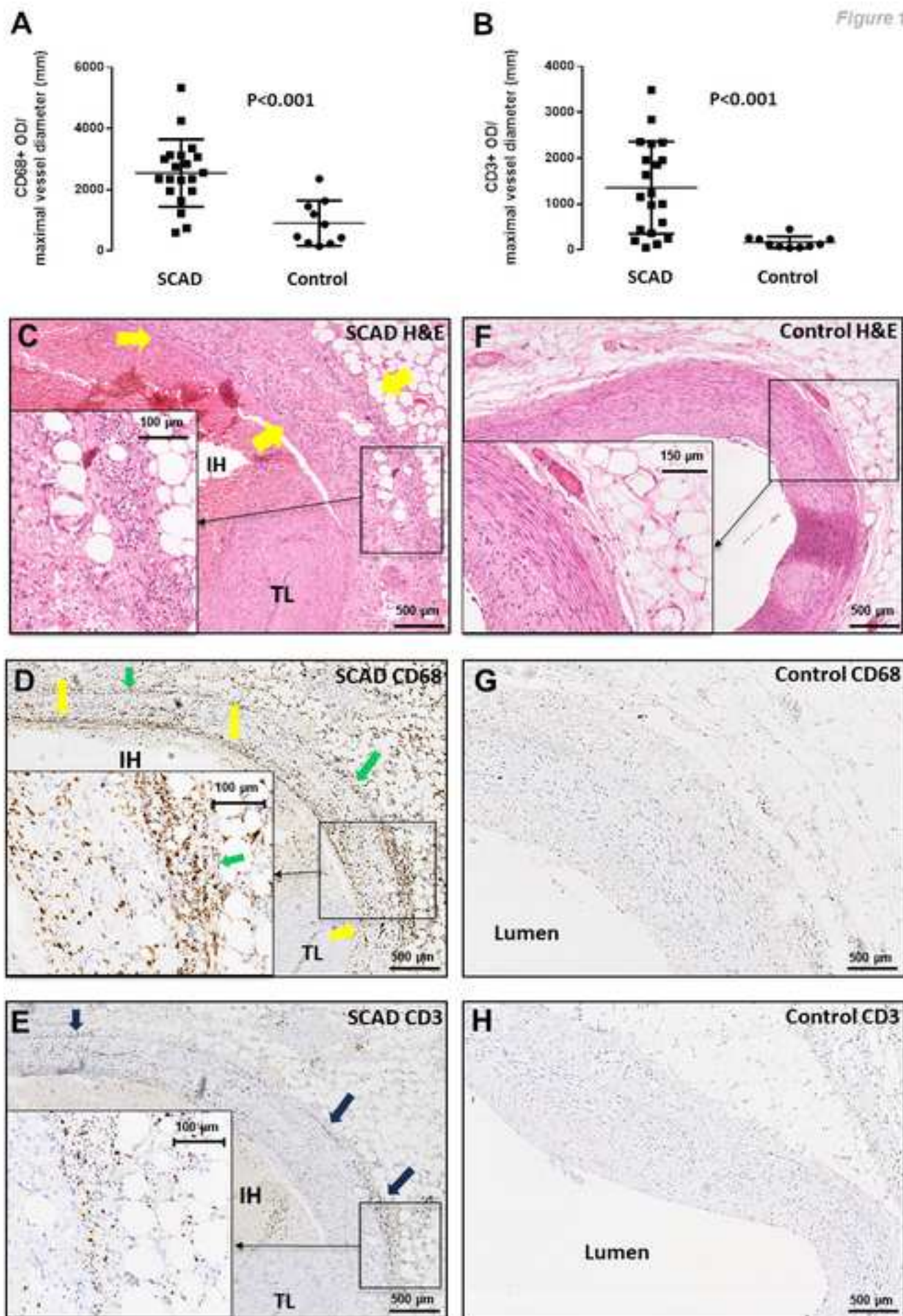

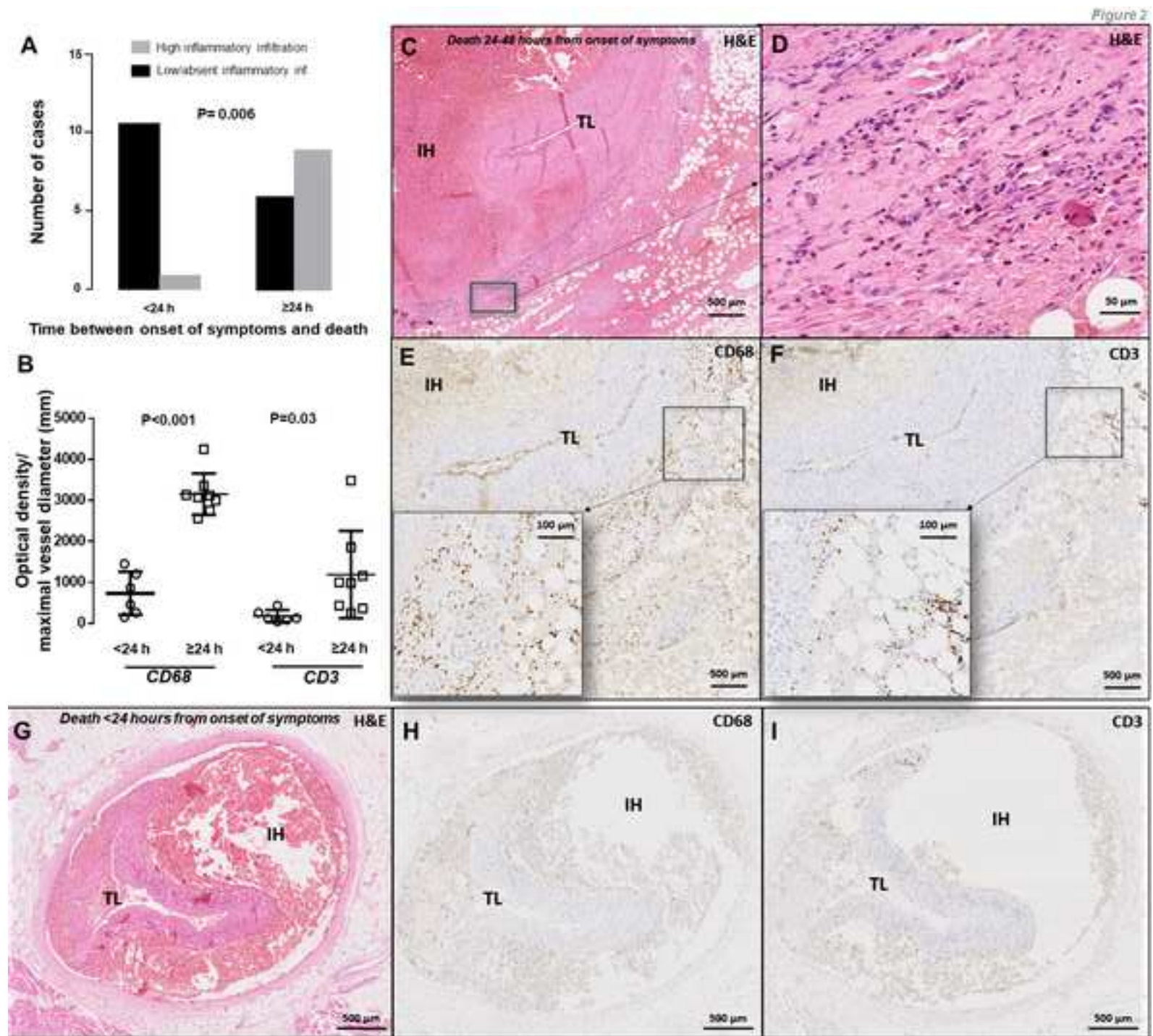

Figure 3

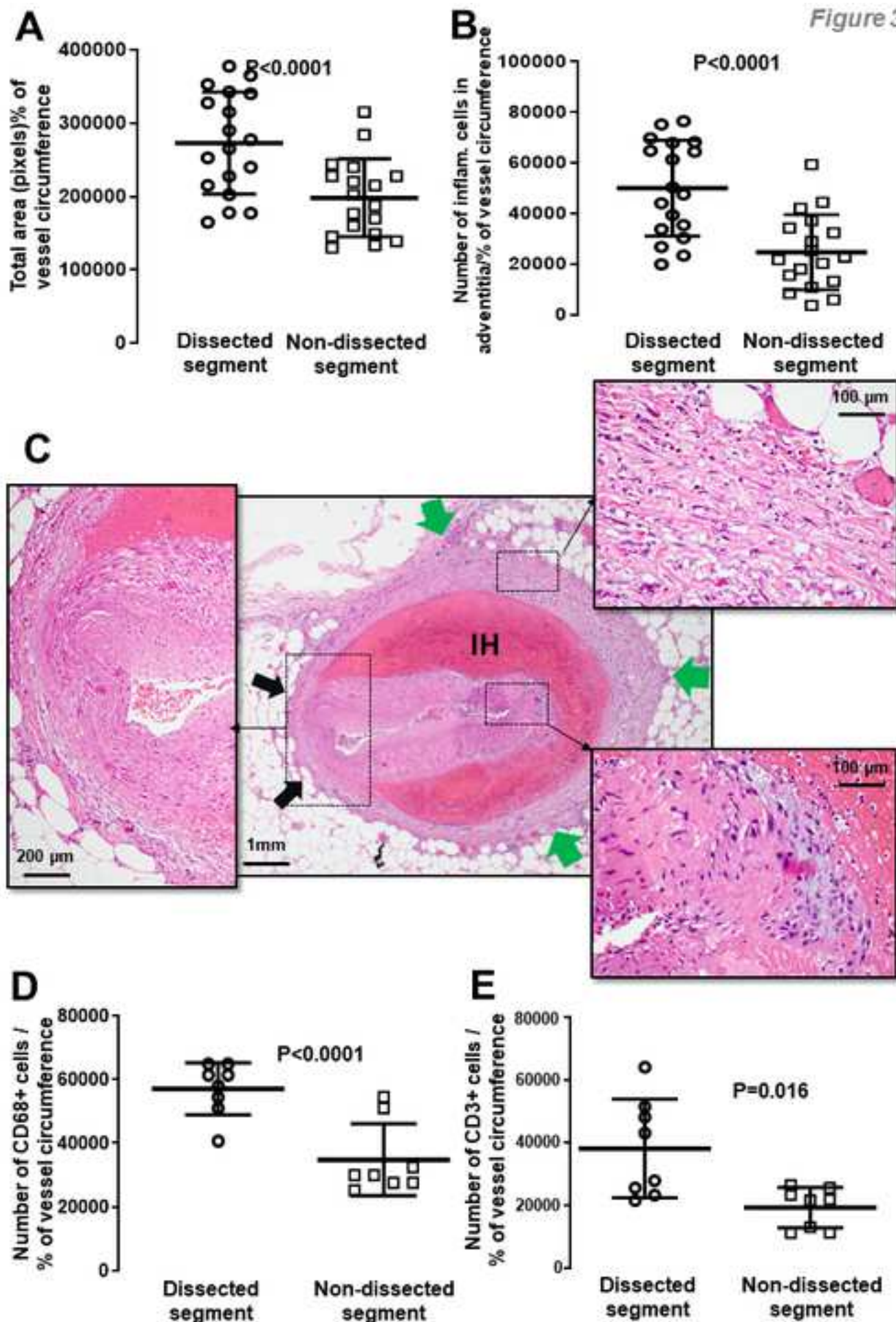

Figure 4

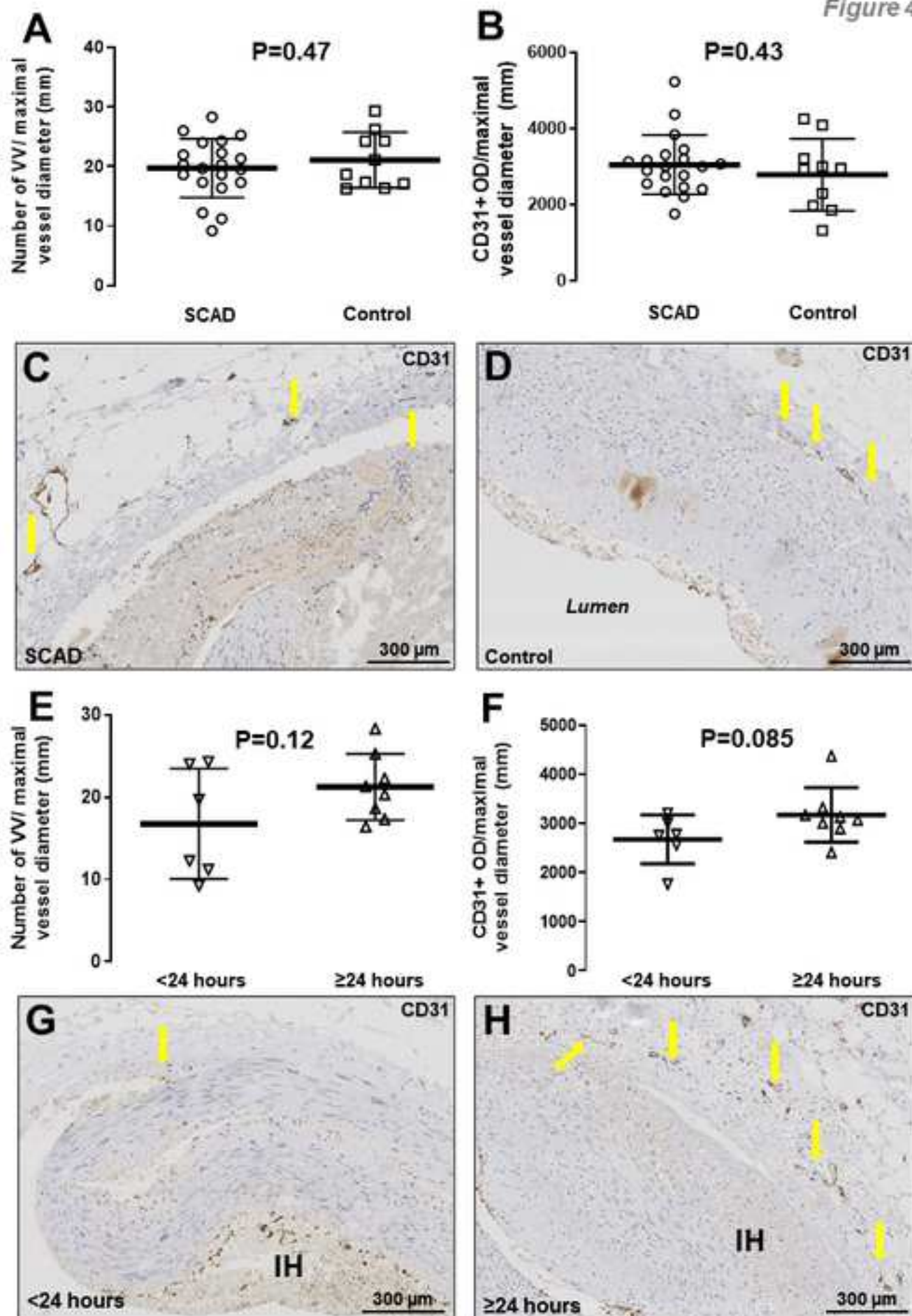

Figure 5

